

strategies for reducing background signal in ^{18}F -FES imaging

Author: BenchChem Technical Support Team. **Date:** December 2025

Compound of Interest

Compound Name: Fluoroestradiol F-18

Cat. No.: B1248494

[Get Quote](#)

Technical Support Center: ^{18}F -FES PET Imaging

This technical support center provides troubleshooting guides and frequently asked questions (FAQs) to help researchers, scientists, and drug development professionals reduce background signals in ^{18}F -Fluoroestradiol (^{18}F -FES) PET imaging.

Troubleshooting Guides

High background signal in ^{18}F -FES PET imaging can obscure target lesions and compromise quantitative analysis. This guide addresses common causes of high background and provides strategies for mitigation.

Issue 1: High Physiological Uptake in the Abdomen

Question: We are observing high background signal in the liver, gallbladder, and gastrointestinal (GI) tract, which is interfering with the assessment of lesions in the abdomen. What can we do to reduce this?

Answer: High abdominal background is a known limitation of ^{18}F -FES due to its rapid metabolism in the liver and subsequent excretion through the biliary system.^{[1][2]} Here are several strategies to mitigate this issue:

- **Patient Dietary Preparation:** Modifying the patient's diet before the scan can significantly impact tracer distribution.

- Fatty Meal Administration: Consuming a fatty meal, such as a chocolate bar, between the tracer injection and the scan can stimulate gallbladder contraction, leading to faster excretion of the tracer and reduced signal in the gallbladder and stomach.[1]
- Fasting: Conversely, fasting before imaging has been shown to result in higher ^{18}F -FES uptake in the gallbladder and stomach.[1] Therefore, avoiding a prolonged fasting state is recommended when abdominal imaging is critical.
- Dynamic Whole-Body (D-WB) PET Imaging: This advanced imaging technique can help differentiate tumor uptake from physiological background.
 - Parametric Imaging: D-WB PET allows for the generation of parametric images (e.g., K_i images) based on the kinetic modeling of tracer uptake. These images have been shown to have a higher target-to-background ratio (TBR) and contrast-to-noise ratio (CNR) compared to conventional static SUV images, effectively reducing background activity.[3]

Experimental Protocol: Dietary Intervention for Abdominal Background Reduction

- Patient Groups:
 - Fatty Meal Group: Patients consume a standardized fatty meal (e.g., a chocolate bar) approximately 30-60 minutes after ^{18}F -FES injection.
 - Fasting Group: Patients fast for a minimum of 6 hours before the scan.
 - Control Group: Patients have no dietary restrictions.
- Tracer Injection: Administer a standard dose of ^{18}F -FES (e.g., 111–222 MBq or 3–6 mCi) intravenously.[4]
- Uptake Period: Allow for a 60-minute uptake period.
- Imaging: Perform a standard whole-body PET/CT scan.
- Data Analysis:
 - Draw regions of interest (ROIs) on the gallbladder, stomach lumen, and liver.

- Calculate the mean standardized uptake value (SUVmean) for each ROI.
- Compare the SUVmean values between the different dietary groups.

Quantitative Data: Effect of Diet on Abdominal ^{18}F -FES Uptake

Organ	Fasting Group (SUVmean)	Chocolate (Fatty Meal) Group (SUVmean)	p-value
Gallbladder	Highest	Lowest	0.015
Stomach Lumen	Highest	Lowest	0.011

Data synthesized from a study comparing different dietary protocols.[1]

Issue 2: High Background Signal in Non-Abdominal Regions

Question: We are observing diffuse background signal in non-abdominal tissues, which is making it difficult to delineate small or low-avidity lesions. What could be the cause, and how can we address it?

Answer: Diffuse background in non-abdominal regions can be influenced by several factors, including tracer metabolism, plasma protein binding, and image acquisition/reconstruction parameters.

- Tracer Metabolism: ^{18}F -FES is rapidly metabolized, and by 20 minutes post-injection, only about 20% of the circulating radioactivity is the unmetabolized parent tracer.[5] These labeled metabolites can contribute to background signal.
 - Optimal Imaging Time: Imaging between 20 to 30 minutes post-injection may provide good visualization as the parent tracer has cleared from the blood, and the metabolite background is relatively constant.[5] However, a common clinical protocol involves imaging 60 minutes after injection.[3]
- Plasma Protein Binding: ^{18}F -FES binds to plasma proteins, primarily sex hormone-binding globulin (SHBG) and albumin.[6] This binding can affect the amount of free tracer available

to target tissues and can contribute to the blood pool background.

- Quantitative Correction: For quantitative studies, it is important to account for plasma protein binding when modeling tracer kinetics.
- Image Reconstruction: The choice of reconstruction algorithm can impact image noise and background levels.
 - Advanced Reconstruction Algorithms: Newer reconstruction algorithms, such as those incorporating point spread function (PSF) modeling and time-of-flight (TOF), can improve image quality and reduce noise compared to standard ordered subset expectation maximization (OSEM) algorithms.[\[7\]](#)[\[8\]](#)[\[9\]](#) Deep learning-based reconstruction (DLR) methods have also shown promise in reducing noise and potentially allowing for lower injected doses.[\[4\]](#)

Experimental Protocol: Dynamic Whole-Body PET/CT for Improved Lesion Visibility

- Patient Preparation: Follow standard patient preparation guidelines. A 6-hour fast is common, though its effect on non-abdominal background is less clear.[\[3\]](#)
- Tracer Injection: Administer ~200 MBq of ^{18}F -FES as a 1-2 minute infusion, followed by a saline flush.[\[3\]](#)
- Dynamic Acquisition: Start a dynamic whole-body PET scan immediately after injection. The protocol may consist of multiple whole-body passes over a period of 60-90 minutes.[\[1\]](#)[\[3\]](#)
- Image Reconstruction:
 - Reconstruct the dynamic data into multiple time frames.
 - Use an appropriate reconstruction algorithm (e.g., OSEM with TOF and PSF).
- Kinetic Modeling:
 - Generate an image-derived input function (IDIF) from a large blood pool (e.g., aorta).
 - Correct the IDIF for tracer metabolism.

- Apply a suitable kinetic model (e.g., the irreversible two-tissue compartment model) to generate parametric images (K_i).[\[3\]](#)
- Data Analysis:
 - Compare the target-to-background ratio (TBR) and contrast-to-noise ratio (CNR) of lesions in the parametric (K_i) images versus conventional static SUV images.

Quantitative Data: Improvement in Image Quality with Dynamic PET

Parameter	Conventional SUV Images	Parametric K_i Images	Improvement Factor
Target-to-Background Ratio (TBR)	Lower	Higher	2.45 times higher
Contrast-to-Noise Ratio (CNR)	Lower	Higher	1.17 times higher

Data from a study comparing conventional SUV images with parametric K_i images from dynamic whole-body PET.[\[3\]](#)

Frequently Asked Questions (FAQs)

Q1: What is the optimal uptake time for ^{18}F -FES PET imaging to minimize background?

A1: The optimal uptake time can be a trade-off. While imaging earlier (20-30 minutes post-injection) can take advantage of rapid clearance of the parent tracer from the blood, a 60-minute uptake time is common in clinical practice and allows for sufficient tumor uptake.[\[3\]](#)[\[5\]](#) For studies utilizing dynamic imaging and kinetic modeling, the acquisition starts immediately after injection.

Q2: Can concomitant medications affect ^{18}F -FES uptake and background?

A2: Yes. Endocrine therapies that block the estrogen receptor, such as tamoxifen and fulvestrant, will interfere with ^{18}F -FES binding and should be discontinued for an adequate period before imaging (e.g., 5 weeks for tamoxifen).[\[10\]](#) Aromatase inhibitors, which do not directly bind to the estrogen receptor, do not need to be stopped.

Q3: Are there any situations where increased background is expected and not necessarily an experimental artifact?

A3: Yes. For example, radiation therapy to the thoracic area can lead to increased ^{18}F -FES uptake in the lungs due to radiation-induced fibrosis, which should not be misinterpreted as pathological uptake.[\[11\]](#)

Q4: How does plasma protein binding of ^{18}F -FES affect background signal?

A4: ^{18}F -FES binds to SHBG and albumin, which keeps a portion of the tracer in the bloodstream, contributing to the blood pool background.[\[6\]](#) The concentration of these proteins can vary between individuals, potentially influencing the background signal.[\[12\]](#) While this is a physiological phenomenon, it is important to be aware of its contribution to the overall background.

Visualizations

Experimental Workflow for ^{18}F -FES Background Reduction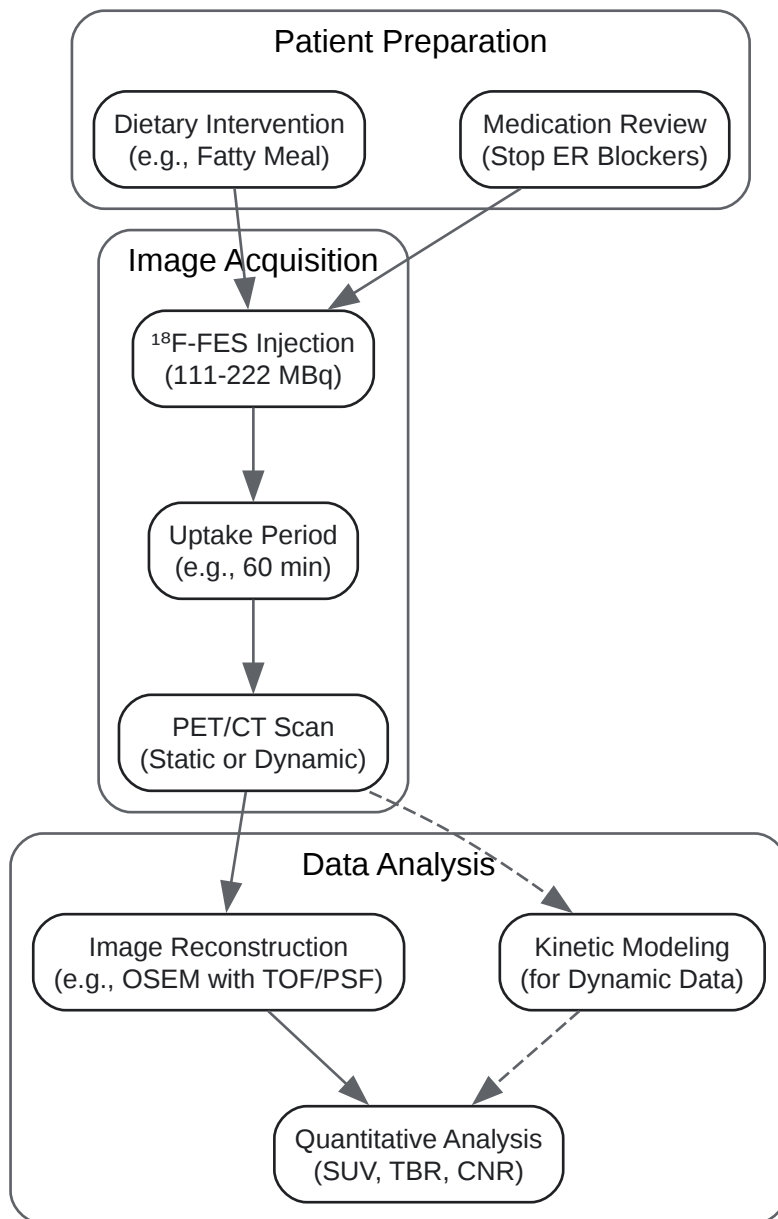 [Click to download full resolution via product page](#)Caption: Workflow for reducing background in ^{18}F -FES imaging.



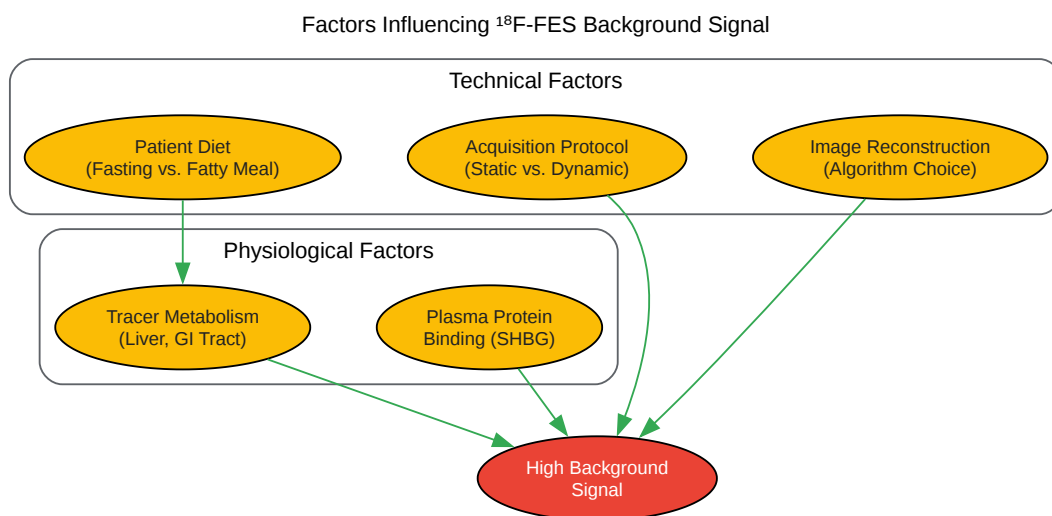

[Click to download full resolution via product page](#)

Caption: Key factors contributing to ^{18}F -FES background.

Need Custom Synthesis?

BenchChem offers custom synthesis for rare earth carbides and specific isotopic labeling.

Email: info@benchchem.com or [Request Quote Online](#).

References

- 1. Total-body PET Imaging for Cancer · Info for Participants · Clinical Trial 2025 | Power | Power [withpower.com]
- 2. [18 F]-Fluoroestradiol PET (FES-PET) and [18 F] Flurodeoxyglucose PET (FDG-PET) Imaging May Aid in Managing Therapy in Patients with Metastatic Lobular Breast Cancer - PMC [pmc.ncbi.nlm.nih.gov]

- 3. Dynamic whole-body [18F]FES PET/CT increases lesion visibility in patients with metastatic breast cancer - PMC [pmc.ncbi.nlm.nih.gov]
- 4. tech.snmjournals.org [tech.snmjournals.org]
- 5. Dynamic whole-body [18F]FES PET/CT increases lesion visibility in patients with metastatic breast cancer [ouci.dntb.gov.ua]
- 6. 18F-FES Whole-Body Imaging Protocol for Evaluating Tumor Estrogen Receptor Status in Patients with Recurrent or Metastatic Breast Cancer - PubMed [pubmed.ncbi.nlm.nih.gov]
- 7. Making sure you're not a bot! [gupea.ub.gu.se]
- 8. rahmimlab.wordpress.com [rahmimlab.wordpress.com]
- 9. researchgate.net [researchgate.net]
- 10. sites.ualberta.ca [sites.ualberta.ca]
- 11. Image Quality and Interpretation of [18F]-FES-PET: Is There any Effect of Food Intake? - PubMed [pubmed.ncbi.nlm.nih.gov]
- 12. ascopubs.org [ascopubs.org]
- To cite this document: BenchChem. [strategies for reducing background signal in ¹⁸F-FES imaging]. BenchChem, [2025]. [Online PDF]. Available at: [https://www.benchchem.com/product/b1248494#strategies-for-reducing-background-signal-in-f-fes-imaging]

Disclaimer & Data Validity:

The information provided in this document is for Research Use Only (RUO) and is strictly not intended for diagnostic or therapeutic procedures. While BenchChem strives to provide accurate protocols, we make no warranties, express or implied, regarding the fitness of this product for every specific experimental setup.

Technical Support: The protocols provided are for reference purposes. Unsure if this reagent suits your experiment? [[Contact our Ph.D. Support Team for a compatibility check](#)]

Need Industrial/Bulk Grade? [Request Custom Synthesis Quote](#)

BenchChem

Our mission is to be the trusted global source of essential and advanced chemicals, empowering scientists and researchers to drive progress in science and industry.

Contact

Address: 3281 E Guasti Rd

Ontario, CA 91761, United States

Phone: (601) 213-4426

Email: info@benchchem.com