

potential for ovarian cysts with long-term Ormeloxifene use

Author: BenchChem Technical Support Team. **Date:** December 2025

Compound of Interest

Compound Name: Ormeloxifene

Cat. No.: B1675178

[Get Quote](#)

Technical Support Center: Ormeloxifene and Ovarian Cysts

This technical support center provides researchers, scientists, and drug development professionals with comprehensive information regarding the potential for ovarian cyst formation with long-term **Ormeloxifene** use.

Frequently Asked Questions (FAQs)

Q1: Is there a known association between long-term **Ormeloxifene** use and the development of ovarian cysts?

A1: Yes, several clinical studies have reported the development of ovarian cysts as a side effect of **Ormeloxifene** treatment. The incidence of ovarian cyst formation in women treated with **Ormeloxifene** for abnormal uterine bleeding has been reported to be between 7.1% and 28%.^[1] These cysts are often described as "functional" in nature.^[2]

Q2: What is the proposed mechanism by which **Ormeloxifene** may lead to the formation of ovarian cysts?

A2: **Ormeloxifene** is a Selective Estrogen Receptor Modulator (SERM) with tissue-specific estrogenic and anti-estrogenic effects.^[3] While its primary contraceptive and therapeutic actions in dysfunctional uterine bleeding are attributed to its anti-estrogenic effects on the

endometrium, its influence on the ovary is more complex.[3][4] One study indicated that **Ormeloxifene** does not appear to prevent ovulation.[5] The development of functional ovarian cysts may be related to alterations in follicular development or atresia. As a SERM, **Ormeloxifene** could potentially interfere with the normal feedback mechanisms of the hypothalamic-pituitary-ovarian (HPO) axis, although it is reported not to interfere with the HPO axis significantly.[4] Altered local estrogen signaling within the ovary could affect the maturation and regression of follicles, potentially leading to the persistence of follicular or corpus luteum cysts.

Q3: What are the typical characteristics of ovarian cysts associated with **Ormeloxifene** use?

A3: The available literature suggests that ovarian cysts associated with **Ormeloxifene** are generally simple, functional cysts.[2] These are typically fluid-filled sacs that can develop on the ovary. In many cases, these cysts are asymptomatic and may resolve spontaneously over subsequent menstrual cycles.

Q4: How are **Ormeloxifene**-associated ovarian cysts typically diagnosed and monitored?

A4: Diagnosis and monitoring are primarily conducted through pelvic ultrasound, specifically transvaginal sonography (TVS). This imaging technique allows for the assessment of cyst size, location, and characteristics (e.g., simple vs. complex). Follow-up ultrasounds are often recommended to monitor for any changes in the cyst, such as an increase in size or the development of complex features, and to confirm spontaneous resolution.

Q5: What is the recommended management for a patient who develops an ovarian cyst while on long-term **Ormeloxifene** therapy?

A5: Management depends on the characteristics of the cyst and the patient's symptoms. For asymptomatic, simple cysts, a period of watchful waiting with follow-up ultrasound is a common approach. If a cyst persists, grows, or becomes complex or symptomatic, further evaluation by a gynecologist is warranted to determine the need for further intervention.

Troubleshooting Guide

Issue	Possible Cause	Recommended Action
Incidental finding of an ovarian cyst on imaging in an asymptomatic patient on Ormeloxifene.	Formation of a functional ovarian cyst, a known side effect.	- Characterize the cyst using transvaginal ultrasound. - For simple cysts, follow up with a repeat ultrasound in a few menstrual cycles to monitor for resolution.
Patient on Ormeloxifene presents with pelvic pain and a diagnosed ovarian cyst.	Cyst may be enlarging, hemorrhagic, or undergoing torsion.	- Immediate clinical evaluation is necessary. - Transvaginal ultrasound to assess cyst characteristics and blood flow to the ovary. - Consider discontinuation of Ormeloxifene in consultation with the prescribing physician.
A simple ovarian cyst persists for several cycles in a patient on Ormeloxifene.	The cyst may not be resolving spontaneously.	- Continued monitoring with serial transvaginal ultrasounds. - Consultation with a gynecologist to discuss further management options, which may include surgical evaluation if the cyst is large, symptomatic, or develops complex features.

Data Presentation

Table 1: Incidence of Ovarian Cysts in Clinical Studies of **Ormeloxifene** for Abnormal Uterine Bleeding

Study	Dosage Regimen	Duration of Treatment	Incidence of Ovarian Cysts (%)
Kriplani A, et al. (2009)	60 mg twice a week for 3 months, then once a week for 1 month	4 months	7.1
Grover S, et al. (2013)	60 mg twice a week for 12 weeks, then once a week	Not specified	27.3

Experimental Protocols

Protocol: Preclinical Assessment of Ovarian Effects of Long-Term Ormeloxifene Administration in a Rodent Model

- Animal Model: Female Sprague-Dawley rats (8-10 weeks old) with regular estrous cycles.
- Groups:
 - Control Group: Vehicle administration.
 - **Ormeloxifene** Group: Administration of **Ormeloxifene** at a clinically relevant dose, adjusted for animal body weight.
- Dosing: Oral gavage, once weekly for a period of 6 months to simulate long-term use.
- Monitoring:
 - Estrous Cyclicity: Daily vaginal smears to monitor for any disruptions in the estrous cycle.
 - Hormone Levels: Blood samples collected at regular intervals for analysis of serum levels of Luteinizing Hormone (LH), Follicle-Stimulating Hormone (FSH), Estradiol, and Progesterone.

- Ovarian Morphology: High-resolution ultrasound imaging of the ovaries at baseline and at specified time points throughout the study to detect the presence and characteristics of any cystic structures.
- Terminal Procedures:
 - At the end of the study period, animals are euthanized.
 - Ovaries are collected, weighed, and processed for histopathological examination.
- Histopathology: Ovarian tissues are fixed, sectioned, and stained with Hematoxylin and Eosin (H&E). A veterinary pathologist examines the sections to identify and characterize any follicular cysts, corpus luteum cysts, or other ovarian abnormalities.

Protocol: Histopathological Examination of Ovarian Cysts

- Gross Examination:
 - Record the dimensions and weight of the ovarian specimen.
 - Describe the external surface of the ovary.
 - Section the ovary and describe the cyst's location, size, and whether it is unilocular or multilocular.
 - Describe the cyst contents (e.g., serous, mucinous, hemorrhagic).
 - Examine the inner lining of the cyst for any irregularities or solid areas.
- Tissue Processing:
 - Representative sections of the cyst wall, including any solid or papillary areas, are taken.
 - Tissues are fixed in 10% neutral buffered formalin.
 - Standard tissue processing is performed, followed by embedding in paraffin wax.

- Microscopic Examination:
 - Sections of 4-5 micrometers are cut and stained with Hematoxylin and Eosin (H&E).
 - A pathologist examines the slides to determine the cellular lining of the cyst (e.g., granulosa cells for a follicular cyst, luteinized granulosa cells for a corpus luteum cyst) and to rule out any signs of malignancy.

Visualizations

Signaling Pathways and Logical Relationships



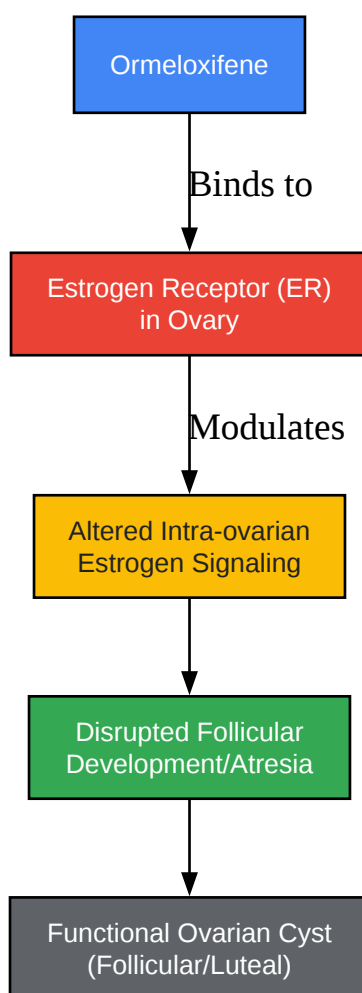

[Click to download full resolution via product page](#)

Caption: Proposed mechanism of **Ormeloxifene**-induced functional ovarian cyst formation.

Experimental Workflow



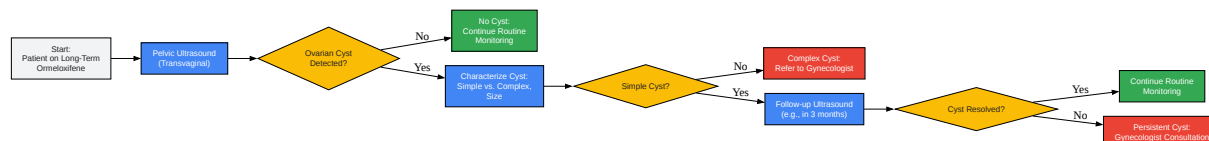

[Click to download full resolution via product page](#)

Caption: Clinical workflow for monitoring ovarian cysts in **Ormeloxifene** users.

Need Custom Synthesis?

BenchChem offers custom synthesis for rare earth carbides and specific isotopic labeling.

Email: info@benchchem.com or [Request Quote Online](#).

References

1. Efficacy and safety of ormeloxifene in management of menorrhagia: a pilot study - PubMed [pubmed.ncbi.nlm.nih.gov]
 2. Ovary, Benign | Gross Pathology Manual [voices.uchicago.edu]
 3. What is Ormeloxifene used for? [synapse.patsnap.com]
 4. What is the mechanism of Ormeloxifene? [synapse.patsnap.com]
 5. Effect of ormeloxifene, a selective estrogen receptor modulator, on biomarkers of endometrial receptivity and pinopode development and its relation to fertility and infertility in Indian subjects - PubMed [pubmed.ncbi.nlm.nih.gov]
- To cite this document: BenchChem. [potential for ovarian cysts with long-term Ormeloxifene use]. BenchChem, [2025]. [Online PDF]. Available at: [https://www.benchchem.com/product/b1675178#potential-for-ovarian-cysts-with-long-term-ormeloxifene-use]

Disclaimer & Data Validity:

The information provided in this document is for Research Use Only (RUO) and is strictly not intended for diagnostic or therapeutic procedures. While BenchChem strives to provide accurate protocols, we make no warranties, express or implied, regarding the fitness of this product for every specific experimental setup.

Technical Support: The protocols provided are for reference purposes. Unsure if this reagent suits your experiment? [[Contact our Ph.D. Support Team for a compatibility check](#)]

Need Industrial/Bulk Grade? [Request Custom Synthesis Quote](#)

BenchChem

Our mission is to be the trusted global source of essential and advanced chemicals, empowering scientists and researchers to drive progress in science and industry.

Contact

Address: 3281 E Guasti Rd
Ontario, CA 91761, United States
Phone: (601) 213-4426
Email: info@benchchem.com