

enhancing the signal-to-noise ratio in iodocholesterol imaging

Author: BenchChem Technical Support Team. **Date:** December 2025

Compound of Interest

Compound Name: 19-Iodocholesterol 3-acetate

Cat. No.: B1208695

[Get Quote](#)

Technical Support Center: Iodocholesterol Imaging

Welcome to the technical support center for iodocholesterol imaging. This resource is designed for researchers, scientists, and drug development professionals to provide guidance on enhancing the signal-to-noise ratio (SNR) and troubleshooting common issues during your experiments.

Frequently Asked Questions (FAQs)

Q1: What is the primary purpose of using iodocholesterol imaging?

A1: Iodocholesterol imaging, primarily using ^{131}I -6 β -iodomethyl-19-norcholesterol (NP-59), is a functional imaging technique used to visualize and assess the function of adrenocortical tissue. [1][2][3] It is particularly valuable for localizing and characterizing adrenal lesions, such as adenomas and hyperplasia, by imaging the uptake of a radiolabeled cholesterol analog. [1][4][5] This technique helps in the differential diagnosis of various adrenal disorders, including primary aldosteronism and Cushing's syndrome. [4][6]

Q2: Why is the signal-to-noise ratio (SNR) critical in iodocholesterol imaging?

A2: A high signal-to-noise ratio (SNR) is crucial for obtaining clear and diagnostically valuable images. [7][8] It ensures that the "signal" from the targeted adrenal tissue is significantly

stronger than the random background "noise." [7] A low SNR can result in grainy images, making it difficult to accurately identify and quantify tracer uptake in small or low-avidity lesions. [9] Enhancing the SNR improves the ability to distinguish adrenal tissue from surrounding structures like the liver, gallbladder, and colon, which can also show physiologic tracer accumulation. [10]

Q3: What is dexamethasone suppression, and why is it used in iodocholesterol imaging protocols?

A3: Dexamethasone suppression is a pharmacological intervention used to improve the specificity of iodocholesterol imaging. [5][11] Dexamethasone, a synthetic glucocorticoid, suppresses the pituitary's production of adrenocorticotrophic hormone (ACTH). [11] This, in turn, reduces the uptake of iodocholesterol in normal and hyperplastic ACTH-dependent adrenal tissue (zona fasciculata and reticularis). [5] This suppression enhances the functional contrast, making it easier to identify aldosterone-producing adenomas or other ACTH-independent adrenal lesions. [5][11] The regimen typically starts before the tracer injection and continues for several days during the imaging period. [9][12]

Q4: How can Single-Photon Emission Computed Tomography (SPECT/CT) improve my results?

A4: SPECT/CT is a hybrid imaging technique that combines the functional information from SPECT with the anatomical detail of Computed Tomography (CT). [13] This approach significantly enhances the diagnostic accuracy of iodocholesterol imaging compared to planar scintigraphy alone. [13][14] SPECT provides a better target-to-background ratio, and the co-registered CT images allow for precise anatomical localization of tracer uptake. [10][15] This is particularly useful for identifying small lesions and differentiating adrenal uptake from activity in adjacent organs like the liver and bowel. [10][12]

Troubleshooting Guide

Problem 1: Low or no discernible tracer uptake in the adrenal glands.

- Question: I've performed the scan, but the adrenal glands are not visible. What could be the issue?
- Answer:

- Incorrect Tracer Formulation or Dose: Verify the radiochemical purity and the administered dose of the iodocholesterol tracer.
- Suppressed Adrenal Function: In patients with cortisol-secreting carcinomas, both the tumor and the contralateral adrenal gland may fail to visualize due to suppression of pituitary ACTH.[\[16\]](#)[\[17\]](#)
- Timing of Imaging: Diagnostic information with NP-59 is often best obtained between 48 hours and 5 days post-injection.[\[4\]](#)[\[11\]](#) Imaging too early may not allow for sufficient tracer accumulation.
- Small Lesions: Small adenomas, for instance, those less than 1.5 cm, may not be visualized, resulting in a false-negative scan.[\[1\]](#) The use of SPECT/CT can improve the detection of smaller lesions.[\[13\]](#)

Problem 2: High background noise and poor image contrast.

- Question: My images are very grainy, and it's difficult to distinguish the adrenal glands from the background. How can I reduce the noise?
- Answer:
 - Increase Acquisition Time: Acquiring images for a longer duration (e.g., preset time of 600 seconds per scan) can increase the photon count from the target tissue, thereby improving the signal-to-noise ratio.[\[18\]](#)[\[19\]](#)
 - Optimize Imaging Parameters: Ensure the correct energy window is centered on the ^{131}I photopeak (364 keV) with an appropriate window width (e.g., 20%).[\[18\]](#)
 - Use of SPECT/CT: As mentioned, SPECT imaging inherently provides a better target-to-background ratio compared to planar imaging.[\[10\]](#)
 - Bowel Preparation: To reduce interfering background activity from the colon, a mild laxative can be administered before imaging.[\[18\]](#)
 - Image Processing: Post-processing techniques, such as applying appropriate filters, can help to reduce noise, but care must be taken not to obscure small details.[\[20\]](#)

Problem 3: Ambiguous uptake in the adrenal region.

- Question: There is tracer activity in the upper abdomen, but I'm unsure if it's in the adrenal gland or an adjacent structure. How can I confirm the location?
- Answer:
 - Anatomical Correlation with SPECT/CT: This is the most effective method to fuse the functional scintigraphic data with high-resolution anatomical images from CT, allowing for precise localization of the uptake.[\[13\]](#)[\[15\]](#)
 - Repeat Imaging: Imaging at different time points can help differentiate adrenal uptake from transient physiological accumulation in the gallbladder or bowel.
 - Patient Positioning: Acquiring images from both anterior and posterior views can help in localizing the source of uptake.[\[11\]](#)

Experimental Protocols & Data

Protocol: Dexamethasone Suppression NP-59 Scintigraphy

This protocol is a standard procedure for enhancing the visualization of aldosterone-producing adenomas.

- Patient Preparation:
 - Seven days prior to tracer injection, begin dexamethasone administration (e.g., 1 mg orally, four times daily).[\[9\]](#)[\[12\]](#) This regimen should continue throughout the imaging period.[\[9\]](#)
 - One day before tracer injection, start thyroid blockade to prevent uptake of free ^{131}I . A saturated solution of potassium iodide or Lugol's solution can be used and should be continued for at least 8 days.[\[12\]](#)[\[18\]](#)
 - Administer a mild laxative two days before the first imaging session to minimize bowel activity.[\[18\]](#)

- Tracer Administration:
 - Administer approximately 37 MBq (1 mCi) of ¹³¹I-NP-59 via a slow intravenous injection. [\[11\]](#)[\[13\]](#)
- Image Acquisition:
 - Perform planar imaging of the adrenal glands at 3, 4, and 5 days post-injection.[\[11\]](#)
 - Acquire both anterior and posterior views.[\[11\]](#)
 - Use a large field-of-view gamma camera equipped with a high-energy collimator.[\[18\]](#)
 - Set the energy window at 364 keV with a 20% width.[\[18\]](#)
 - If available, perform SPECT/CT for improved localization and characterization, especially if focal uptake is noted on planar images.[\[11\]](#)[\[13\]](#)

Data Presentation: Quantitative Analysis

Semiquantitative analysis can provide objective measures of tracer uptake, aiding in the differentiation of adrenal pathologies.

Table 1: Semiquantitative Parameters in NP-59 Imaging

Parameter	Calculation	Typical Application	Reference
Adrenal-to-Liver Ratio (ALR)	(Maximal count of the adrenal lesion) / (Mean count of the liver)	Predicting KCNJ5 mutation status in primary aldosteronism.	[21]
Contralateral Suppression Index (CON)	(Maximal count of adrenal lesion) / (Maximal count of contralateral adrenal gland)	Assessing the degree of unilateral function and contralateral suppression.	[21]
Pathologic Adrenal Relative Uptake (UPT%)	A measure of uptake in the target adrenal tissue normalized to a reference region.	Differentiating preclinical and subclinical functioning adrenal incidentalomas.	[10][22]

Table 2: Diagnostic Accuracy of NP-59 Scintigraphy

Condition	Sensitivity	Specificity	Positive Predictive Value	Reference
Aldosterone-Producing Adenoma (APA)	83.3%	44.4%	92.3%	[11][14]
APA with SPECT/CT	85.0%	60.0%	89.5%	[11][14]
Cushing's Syndrome	100%	-	-	[6]
Primary Aldosteronism	71%	-	-	[6]

Visual Guides

Logical Workflow for Troubleshooting Poor Image Quality



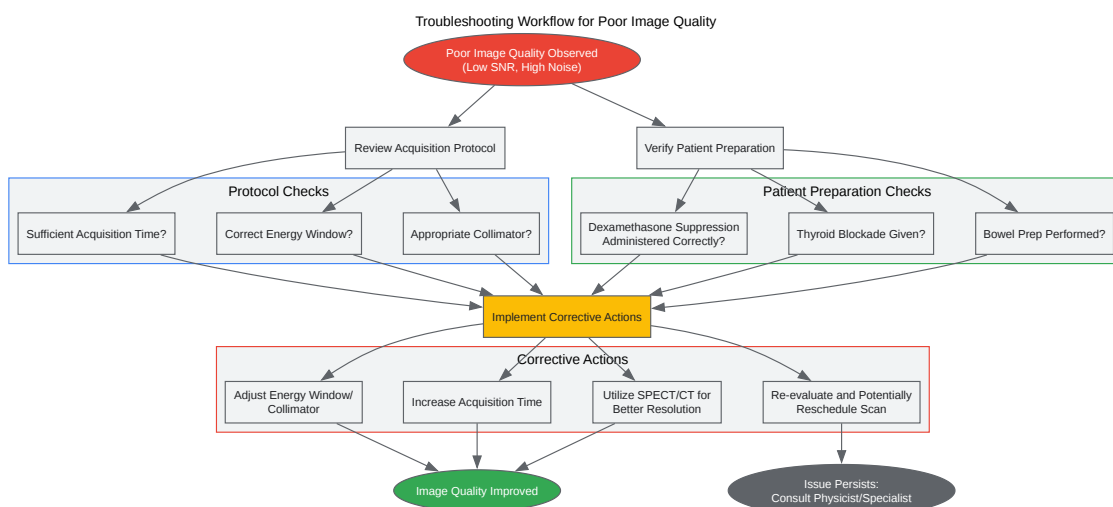

Iodocholesterol (NP-59) Uptake and Imaging Logic

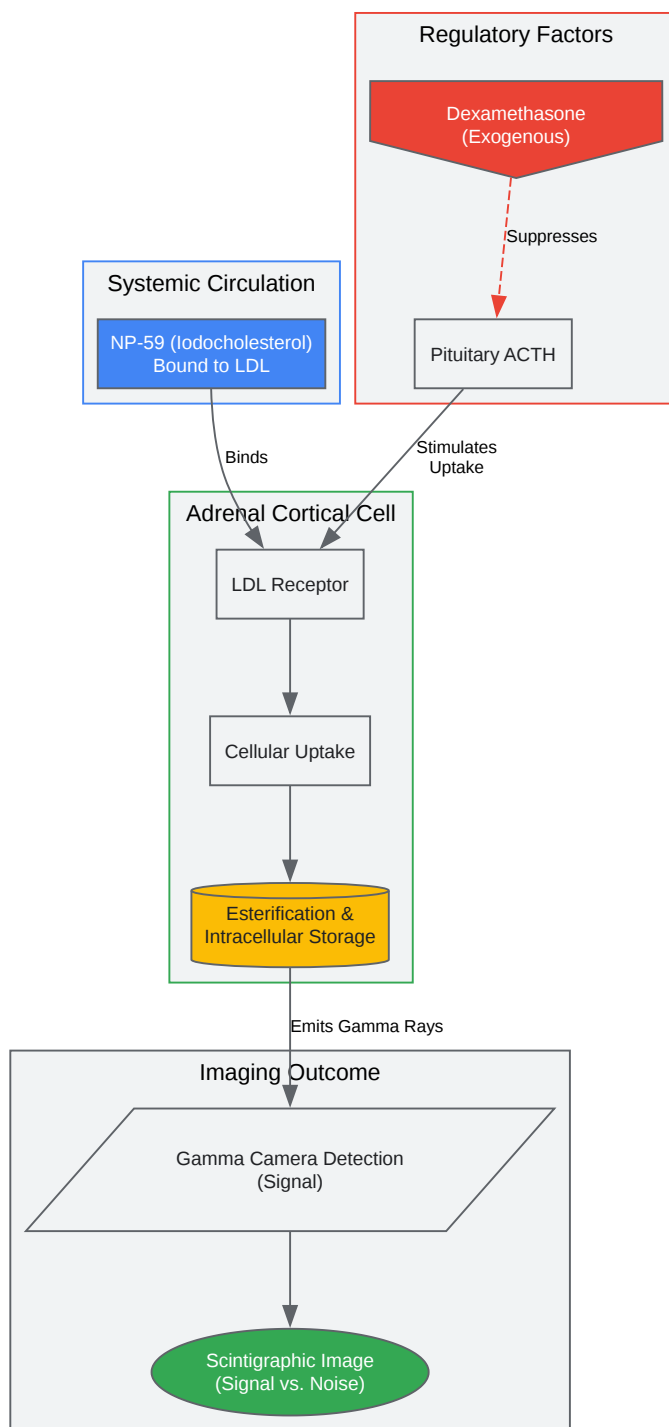

[Click to download full resolution via product page](#)

Need Custom Synthesis?

BenchChem offers custom synthesis for rare earth carbides and specific isotopic labeling.

Email: info@benchchem.com or [Request Quote Online](#).

References

- 1. 131I-iodocholesterol (NP-59) scintigraphy in adrenocortical diseases - PubMed [pubmed.ncbi.nlm.nih.gov]
- 2. Adrenal imaging with radioiodocholesterol in the diagnosis of adrenal disorders - PubMed [pubmed.ncbi.nlm.nih.gov]
- 3. [Adrenal scintigraphy with 131I-6beta-iodomethyl-19-norcholesterol: good practice guideline] - PubMed [pubmed.ncbi.nlm.nih.gov]
- 4. Adrenal scintiscanning with NP-59, a new radioiodinated cholesterol agent - PubMed [pubmed.ncbi.nlm.nih.gov]
- 5. auntminnie.com [auntminnie.com]
- 6. Diagnostic accuracy and pitfalls of [iodine-131]6-beta-iodomethyl-19-norcholesterol (NP-59) imaging - PubMed [pubmed.ncbi.nlm.nih.gov]
- 7. radiopaedia.org [radiopaedia.org]
- 8. Enhancing the signal-to-noise ratio and generating contrast for cryo-EM images with convolutional neural networks - PubMed [pubmed.ncbi.nlm.nih.gov]
- 9. Diagnostic Value of I-131 NP-59 SPECT/CT Scintigraphy in Patients with Subclinical or Atypical Features of Primary Aldosteronism - PMC [pmc.ncbi.nlm.nih.gov]
- 10. jnm.snmjournals.org [jnm.snmjournals.org]
- 11. Diagnostic value of adrenal iodine-131 6-beta-iodomethyl-19-norcholesterol scintigraphy for primary aldosteronism: a retrospective study at a medical center in North Taiwan - PMC [pmc.ncbi.nlm.nih.gov]
- 12. hkjr.org [hkjr.org]
- 13. jnm.snmjournals.org [jnm.snmjournals.org]
- 14. Diagnostic value of adrenal iodine-131 6-beta-iodomethyl-19-norcholesterol scintigraphy for primary aldosteronism: a retrospective study at a medical center in North Taiwan - PubMed [pubmed.ncbi.nlm.nih.gov]
- 15. researchgate.net [researchgate.net]

- 16. Iodocholesterol adrenal tissue uptake and imaging adrenal neoplasms - PubMed [pubmed.ncbi.nlm.nih.gov]
- 17. academic.oup.com [academic.oup.com]
- 18. Nuclear imaging to characterize adrenal tumors: Comparison with MRI - PMC [pmc.ncbi.nlm.nih.gov]
- 19. European Nuclear Medicine Guide [nucmed-guide.app]
- 20. researchgate.net [researchgate.net]
- 21. NP-59 Adrenal Scintigraphy as an Imaging Biomarker to Predict KCNJ5 Mutation in Primary Aldosteronism Patients - PMC [pmc.ncbi.nlm.nih.gov]
- 22. jnm.snmjournals.org [jnm.snmjournals.org]
- To cite this document: BenchChem. [enhancing the signal-to-noise ratio in iodocholesterol imaging]. BenchChem, [2025]. [Online PDF]. Available at: [https://www.benchchem.com/product/b1208695#enhancing-the-signal-to-noise-ratio-in-iodocholesterol-imaging]

Disclaimer & Data Validity:

The information provided in this document is for Research Use Only (RUO) and is strictly not intended for diagnostic or therapeutic procedures. While BenchChem strives to provide accurate protocols, we make no warranties, express or implied, regarding the fitness of this product for every specific experimental setup.

Technical Support: The protocols provided are for reference purposes. Unsure if this reagent suits your experiment? [[Contact our Ph.D. Support Team for a compatibility check](#)]

Need Industrial/Bulk Grade? [Request Custom Synthesis Quote](#)

BenchChem

Our mission is to be the trusted global source of essential and advanced chemicals, empowering scientists and researchers to drive progress in science and industry.

Contact

Address: 3281 E Guasti Rd
Ontario, CA 91761, United States
Phone: (601) 213-4426
Email: info@benchchem.com

