

a overcoming limitations of Altoprane imaging in atypical parkinsonism

Author: BenchChem Technical Support Team. **Date:** December 2025

Compound of Interest

Compound Name: Altoprane

Cat. No.: B1664806

[Get Quote](#)

Technical Support Center: Altoprane Imaging in Atypical Parkinsonism

This technical support center provides troubleshooting guides, frequently asked questions (FAQs), and experimental protocols for researchers, scientists, and drug development professionals utilizing **Altoprane** imaging to study atypical parkinsonism.

I. Troubleshooting Guides & FAQs

This section addresses common issues encountered during **Altoprane** imaging experiments in a question-and-answer format.

Issue 1: Image Quality and Artifacts

Q: Our **Altoprane** SPECT images show a "semicolon sign" where the caudate and putamen appear disconnected. Is this indicative of severe putaminal dopamine transporter (DAT) loss?

A: Not necessarily. The "semicolon sign" is a common artifact caused by improper patient positioning, specifically a forward head tilt.^{[1][2][3]} This tilt can cause the caudate and putamen, which are small structures, to appear on separate axial slices, giving the false impression of reduced or absent putaminal activity.^{[1][2][3]}

- Troubleshooting Steps:

- Review Image Slices: Carefully scroll through the entire image dataset to see if normal putaminal activity is visible on adjacent slices.
- Verify Patient Positioning: Ensure the technologist has followed a strict protocol for optimal head positioning to minimize tilt. The head should be carefully aligned with the scanner's axis.
- Use Quantitative Software with Caution: Be aware that automated quantitative software may misinterpret this artifact, leading to erroneously low calculations of putaminal uptake. [1][2][3] Manual review and region-of-interest (ROI) placement may be necessary.

Q: We are observing high background noise and poor striatal definition in our images. What could be the cause?

A: High background noise and poor striatal definition can stem from several factors:

- Patient-related factors: Patient movement during the scan is a primary cause of image degradation.[4] Ensuring patient comfort and using head restraints can minimize motion.
- Technical factors: Incorrect image reconstruction parameters or insufficient acquisition time can lead to noisy images. The acquisition time for **Altropane** SPECT is typically around 30 minutes.[5]
- Tracer-related issues: While **Altropane** is known for its rapid and selective accumulation in the striatum, issues with radiolabeling purity or dose could theoretically affect image quality. [6]

Issue 2: Confounding Variables

Q: Can patient medications interfere with **Altropane** binding and affect our results?

A: Yes, several medications can interfere with dopamine transporter binding, potentially leading to false-positive or false-negative results.[7]

- Drugs with high affinity for DAT: Central nervous system stimulants like amphetamines and methylphenidate directly compete with **Altropane** for binding to the dopamine transporter and can cause a "false-positive" result (appearing as reduced uptake).[7]

- Serotonin-reuptake inhibitors (SSRIs): While **Altropane** has high selectivity for DAT over serotonin transporters, some DAT tracers have cross-reactivity.[8] SSRIs may also indirectly upregulate or downregulate DAT expression, potentially confounding results.[9]
- Dopaminergic agents: Levodopa and dopamine agonists used to treat parkinsonian symptoms can also influence DAT binding.
- Recommendation: It is crucial to obtain a detailed medication history from all subjects. A washout period for potentially interfering drugs is often required before imaging. The specific duration should be determined based on the drug's half-life, but a temporary discontinuation is standard practice.[9]

Q: We are seeing a wide range of striatal uptake values within our healthy control group. Is this normal?

A: Some variability is expected. Dopamine transporter concentration in the striatum naturally decreases with age, at a rate of approximately 6-8% per decade.[6][7] This age-related decline should be accounted for in your analysis, typically by using age-matched control groups or applying age-correction formulas to your quantitative data.

II. Quantitative Data Summary

Dopamine transporter imaging provides quantitative measures of striatal function. The most common metric is the Binding Potential (BP), which reflects the density of available dopamine transporters.

Note: Specific quantitative data for **Altropane** in atypical parkinsonian syndromes (APS) are not widely published. The table below includes **Altropane** data for Healthy Controls and Parkinson's Disease (PD) and provides data for other common DAT SPECT tracers in APS to indicate the expected patterns of DAT reduction. These values should be considered illustrative.

Group	Tracer	Region	Binding Potential (BP) / Striatal Binding Ratio (SBR) (Mean \pm SD)	Key Findings
Healthy Controls	[123I]Altropane	Total Striatum	1.83 \pm 0.22 (Method 1) / 2.09 \pm 0.20 (Method 2) [6]	High striatal uptake, clear "comma" shape.
Parkinson's Disease (PD)	[123I]Altropane	Total Striatum	0.83 \pm 0.06 (Method 1) / 0.84 \pm 0.07 (Method 2) [6]	Significant reduction in striatal uptake, especially in the posterior putamen.
Multiple System Atrophy (MSA-P)	[123I]Ioflupane	Striatum	0.70 \pm 0.33 [10] [11]	Reduced uptake, often more severe than PD, but can be indistinguishable.
Progressive Supranuclear Palsy (PSP)	[123I]Ioflupane	Striatum	0.51 \pm 0.39 [10] [11]	Typically shows a more severe and uniform reduction in both caudate and putamen compared to PD. [10] [11]

Corticobasal Degeneration (CBD)	[123I]Ioflupane	Striatum	Mildly reduced; Mean Striatum BSI >2.11 showed 100% specificity vs. PD in one study. [12]	Often shows asymmetric and more variable reduction; some cases may even have normal scans.
---------------------------------------	-----------------	----------	--	--

III. Experimental Protocols

This section provides a detailed methodology for a typical **Altropane** SPECT imaging experiment.

1. Subject Preparation

- **Inclusion/Exclusion Criteria:** Define clear criteria for subject enrollment. For atypical parkinsonism studies, diagnosis should be made by a movement disorder specialist based on established clinical criteria.
- **Informed Consent:** Obtain written informed consent from all participants.
- **Medication Review:** Conduct a thorough review of all current medications. Discontinue drugs known to interfere with the dopamine transporter (e.g., cocaine, amphetamines, methylphenidate) for an appropriate washout period (typically at least 5 half-lives) prior to imaging.
- **Thyroid Blockade:** To minimize radiation exposure to the thyroid from free [123I], administer a thyroid-blocking agent (e.g., potassium iodide) before the **Altropane** injection.

2. Radiotracer Administration

- **Dosage:** A typical intravenous (IV) dose of [123I]**Altropane** is 5 millicuries (mCi) or 185 megabecquerels (MBq).[\[5\]](#)
- **Administration:** Administer the dose via a slow intravenous injection.

3. Image Acquisition

- Timing: **Altropane** exhibits rapid uptake in the striatum. SPECT images can be acquired starting 15 to 20 minutes after the injection.[5]
- Patient Positioning: The patient should be in a supine position with their head comfortably placed in a head holder to minimize motion. Careful alignment of the head to the scanner's axis is critical to avoid artifacts.[1]
- Scanner & Parameters: Use a SPECT gamma camera equipped with high-resolution collimators.
- Acquisition Duration: Acquire images for approximately 30 minutes.[5]

4. Image Processing and Analysis

- Reconstruction: Reconstruct transverse images using an appropriate algorithm (e.g., filtered back-projection or iterative reconstruction) with attenuation correction.
- Region of Interest (ROI) Analysis:
 - Define ROIs for the striatum (caudate and putamen) and a reference region with negligible DAT density (e.g., occipital cortex).
 - Calculate the specific striatal uptake.
- Calculation of Binding Potential (BP):
 - One common method for calculating BP for reversible ligands like **Altropane** involves analyzing tissue time-activity curves and metabolite-corrected arterial input functions.[1]
 - A simpler approach uses a reference region: $BP = (Activity\ in\ Striatum - Activity\ in\ Occipital\ Cortex) / Activity\ in\ Occipital\ Cortex$.
 - Specialized software can automate ROI placement and BP calculation.

IV. Visualizations (Graphviz)

.dot

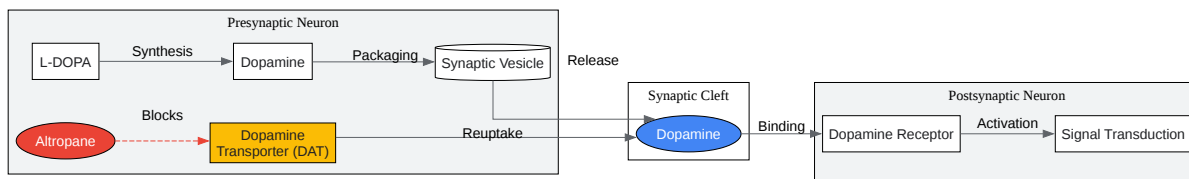

[Click to download full resolution via product page](#)

Caption: Dopamine signaling pathway and **Altoprane**'s mechanism of action.

.dot





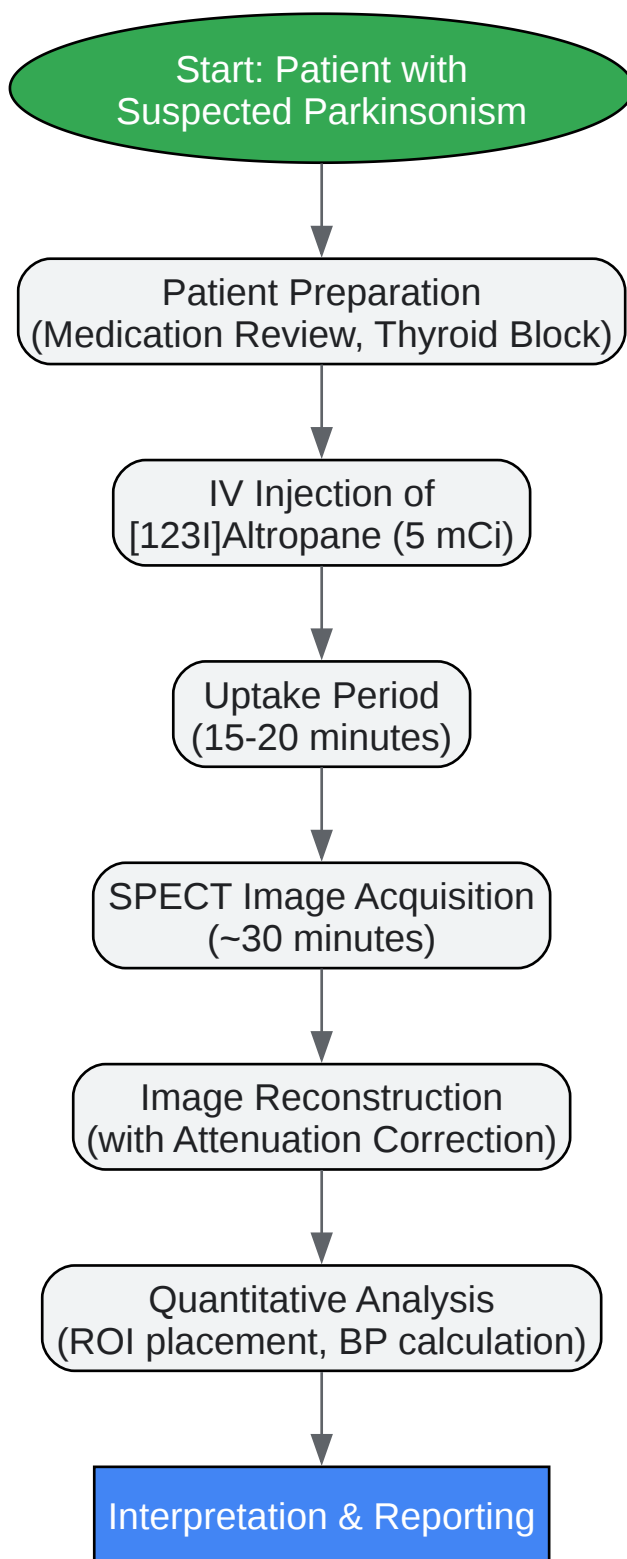

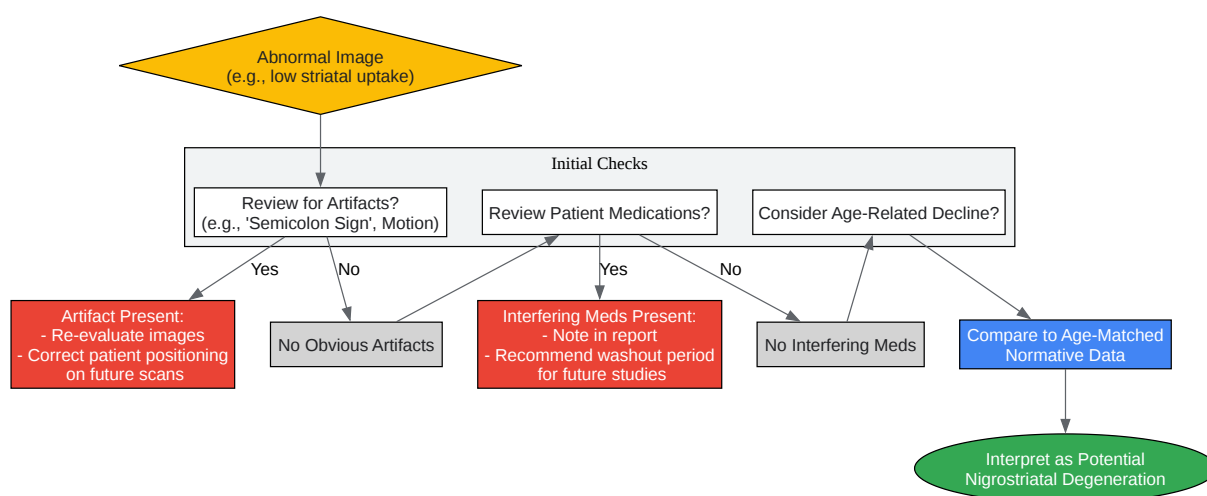

[Click to download full resolution via product page](#)

Need Custom Synthesis?

BenchChem offers custom synthesis for rare earth carbides and specific isotopic labeling.

Email: info@benchchem.com or [Request Quote Online](#).

References

- 1. Rapid detection of Parkinson's disease by SPECT with altropane: a selective ligand for dopamine transporters - PubMed [pubmed.ncbi.nlm.nih.gov]
- 2. Altropane, a SPECT or PET imaging probe for dopamine neurons: I. Dopamine transporter binding in primate brain - PubMed [pubmed.ncbi.nlm.nih.gov]

- 3. researchgate.net [researchgate.net]
- 4. Parkinson's disease and levodopa-induced dyskinesias: a quantitative analysis through 99mTc-TRODAT-1 SPECT imaging of the brain - PMC [pmc.ncbi.nlm.nih.gov]
- 5. Imaging-Pathologic Correlation in Corticobasal Degeneration - PMC [pmc.ncbi.nlm.nih.gov]
- 6. Striatal and extrastriatal dopamine transporter levels relate to cognition in Lewy body diseases: an 11C altropane positron emission tomography study - PMC [pmc.ncbi.nlm.nih.gov]
- 7. Dopamine transporter SPECT imaging in Parkinson's disease and parkinsonian disorders - PMC [pmc.ncbi.nlm.nih.gov]
- 8. Altropane, a SPECT or PET imaging probe for dopamine neurons: III. Human dopamine transporter in postmortem normal and Parkinson's diseased brain - PubMed [pubmed.ncbi.nlm.nih.gov]
- 9. 123I-Ioflupane/SPECT binding to striatal dopamine transporter (DAT) uptake in patients with Parkinson's disease, multiple system atrophy, and progressive supranuclear palsy - PubMed [pubmed.ncbi.nlm.nih.gov]
- 10. pub.dzne.de [pub.dzne.de]
- 11. Dopamine transporter SPECT imaging in Parkinson's disease and atypical Parkinsonism: a study of 137 patients - PubMed [pubmed.ncbi.nlm.nih.gov]
- 12. Dopamine Transporter SPECT Imaging in Corticobasal Syndrome | PLOS One [journals.plos.org]
- To cite this document: BenchChem. [a overcoming limitations of Altropane imaging in atypical parkinsonism]. BenchChem, [2025]. [Online PDF]. Available at: [https://www.benchchem.com/product/b1664806#a-overcoming-limitations-of-altropane-imaging-in-atypical-parkinsonism]

Disclaimer & Data Validity:

The information provided in this document is for Research Use Only (RUO) and is strictly not intended for diagnostic or therapeutic procedures. While BenchChem strives to provide accurate protocols, we make no warranties, express or implied, regarding the fitness of this product for every specific experimental setup.

Technical Support: The protocols provided are for reference purposes. Unsure if this reagent suits your experiment? [[Contact our Ph.D. Support Team for a compatibility check](#)]

Need Industrial/Bulk Grade? [Request Custom Synthesis Quote](#)

BenchChem

Our mission is to be the trusted global source of essential and advanced chemicals, empowering scientists and researchers to drive progress in science and industry.

Contact

Address: 3281 E Guasti Rd
Ontario, CA 91761, United States
Phone: (601) 213-4426
Email: info@benchchem.com