

Unveiling the Cellular Secrets: Correlating Sestamibi Uptake with Histopathological Findings

Author: BenchChem Technical Support Team. **Date:** December 2025

Compound of Interest

Compound Name: *TECHNETIUM SESTAMIBI*

Cat. No.: *B1142544*

[Get Quote](#)

A deep dive into the relationship between Technetium-99m Sestamibi imaging and the underlying cellular characteristics of tissues reveals a strong correlation that is pivotal for diagnostic accuracy in oncology and endocrinology. This guide provides a comparative analysis of Sestamibi uptake across different pathologies, supported by experimental data and detailed protocols, offering researchers, scientists, and drug development professionals a comprehensive resource for understanding and leveraging this powerful imaging technique.

Technetium-99m Sestamibi (Sestamibi), a lipophilic cationic radiopharmaceutical, preferentially accumulates in tissues with high mitochondrial content and metabolic activity.[1][2] This property makes it an invaluable tool for imaging hyperfunctioning parathyroid glands, breast malignancies, and certain thyroid nodules. The intensity of Sestamibi uptake and its washout kinetics are influenced by a variety of histopathological factors, including cell type, mitochondrial density, tumor grade, and the expression of efflux pumps like P-glycoprotein (P-gp).[3][4][5] Understanding these correlations is crucial for accurate image interpretation and clinical decision-making.

Parathyroid Glands: Adenoma vs. Hyperplasia

Sestamibi scintigraphy is a cornerstone in the preoperative localization of hyperactive parathyroid tissue in patients with primary hyperparathyroidism. The differential uptake and retention of Sestamibi in parathyroid adenomas versus hyperplastic glands are key to its diagnostic utility.

Parathyroid adenomas, particularly those rich in mitochondria-laden oxyphil cells, typically demonstrate avid Sestamibi uptake with delayed washout.[5] In contrast, hyperplastic glands may show less intense or more variable uptake.[6] Several studies have demonstrated a correlation between the degree of Sestamibi uptake and gland weight, as well as preoperative parathyroid hormone (PTH) levels.[7]

The expression of P-glycoprotein, a product of the multidrug resistance gene (MDR1), has been identified as a significant factor influencing Sestamibi washout.[3][4] Higher P-gp expression is associated with more rapid washout of the tracer, which can lead to false-negative scans, particularly in smaller adenomas or in cases of multiglandular disease.[3][8]

Histopathological Feature	Sestamibi Scan Finding	Reference
Parathyroid Adenoma		
High Mitochondrial Content (Oxyphil cells)	High initial uptake, delayed washout	[5]
Low P-glycoprotein Expression	Delayed washout	[4]
Larger Gland Size/Weight	Higher uptake intensity	[7][8]
Parathyroid Hyperplasia		
Variable Mitochondrial Content	Variable and often lower uptake	[6]
Higher P-glycoprotein Expression	More rapid washout	[9]
Smaller Gland Size	Lower uptake intensity	[6]
Diagnostic Accuracy of Sestamibi for Parathyroid Adenoma		
Sensitivity	90%	[10]
Positive Predictive Value	96%	[10]
Overall Accuracy	86%	[10]

Experimental Protocol: Dual-Phase Parathyroid Scintigraphy

A common protocol for parathyroid imaging involves a dual-phase technique to assess both uptake and washout of Sestamibi.

- **Patient Preparation:** Patients are typically advised to be well-hydrated. No specific fasting is usually required.
- **Radiopharmaceutical Administration:** An intravenous injection of 740 MBq (20 mCi) of Technetium-99m Sestamibi is administered.^[1]
- **Early Imaging:** Planar and single-photon emission computed tomography (SPECT) or SPECT/CT images of the neck and mediastinum are acquired 15 minutes post-injection.^[1]
- **Delayed Imaging:** A second set of planar and SPECT/CT images are acquired 2 hours post-injection.^[1]
- **Image Interpretation:** Parathyroid adenomas are typically identified as areas of focal uptake that persist or show increased intensity on the delayed images compared to the surrounding thyroid tissue, which tends to wash out the tracer more rapidly.^[11]



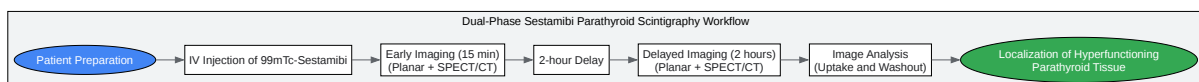

[Click to download full resolution via product page](#)

Dual-Phase Parathyroid Scintigraphy Workflow.

Breast Cancer: Differentiating Malignant from Benign Lesions

Scintimammography with Sestamibi is a functional imaging technique that can complement conventional mammography, particularly in cases with dense breast tissue or equivocal findings. The uptake of Sestamibi in breast lesions is correlated with several histopathological markers of malignancy.

Studies have shown a significant correlation between the intensity of Sestamibi uptake and the histological grade of invasive breast carcinoma.[12] More aggressive, higher-grade tumors tend to exhibit greater Sestamibi accumulation.[13] Furthermore, Sestamibi uptake has been positively correlated with tumor size and the presence of axillary lymph node involvement, both of which are important prognostic factors.[13] Conversely, a negative correlation has been observed with the expression of estrogen and progesterone receptors, suggesting that hormone-receptor-negative tumors, which are often more aggressive, may show higher Sestamibi uptake.[13]

Histopathological Feature	Sestamibi Scan Finding	Reference
Malignant Breast Lesions		
High Histological Grade	Higher uptake intensity	[12]
Larger Tumor Size	Higher uptake intensity	[13]
Axillary Node Involvement	Higher uptake intensity	[13]
Negative Estrogen/Progesterone Receptor Status	Higher uptake intensity	[13]
Diagnostic Accuracy of Scintimammography		
Sensitivity	89%	[14]
Specificity	89%	[14]
Positive Predictive Value	95%	[14]
Negative Predictive Value	78%	[14]
Accuracy	89%	[14]

Experimental Protocol: Scintimammography

The protocol for scintimammography is designed to optimize the detection of malignant breast tissue.

- **Patient Preparation:** No specific preparation is required. Patients are positioned to ensure comfort and minimize motion artifacts.
- **Radiopharmaceutical Administration:** An intravenous injection of 740 MBq of Technetium-99m Sestamibi is administered into a vein in the arm contralateral to the suspected breast lesion.[\[12\]](#)
- **Imaging:** Planar imaging is typically performed 5-10 minutes post-injection.[\[13\]](#) Prone lateral and anterior supine views are commonly acquired.[\[12\]](#) SPECT or SPECT/CT may also be performed for better lesion localization.
- **Image Interpretation:** Focal areas of increased radiotracer uptake within the breast are considered suspicious for malignancy.[\[12\]](#) The intensity of uptake is often compared to the contralateral breast or surrounding normal breast tissue.



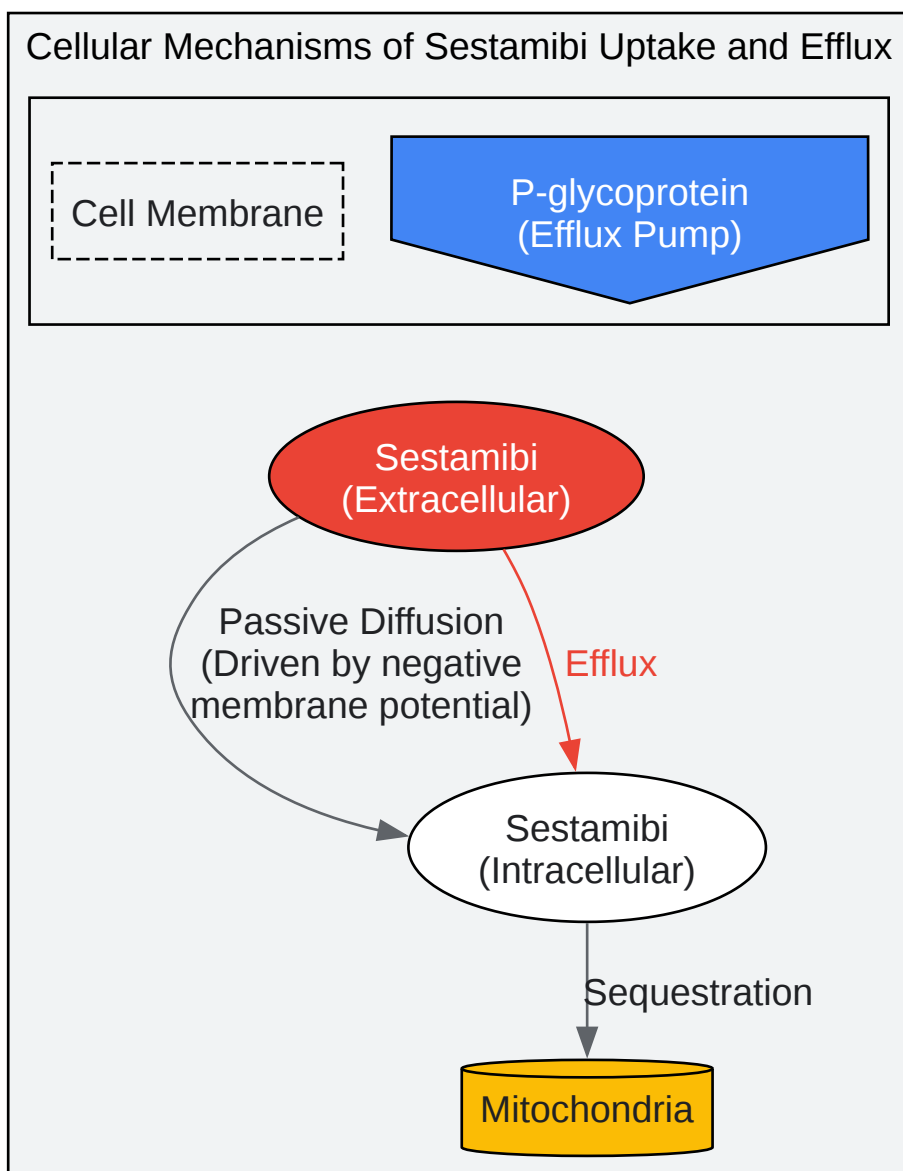

[Click to download full resolution via product page](#)

Cellular Uptake and Efflux of Sestamibi.

Thyroid Nodules: Aiding in Malignancy Risk Stratification

Sestamibi scintigraphy can also be a useful adjunct in the evaluation of thyroid nodules, particularly those that are "cold" on a standard iodine or pertechnetate scan and have indeterminate or non-diagnostic cytology.[15][16] The uptake of Sestamibi in thyroid nodules is primarily linked to their cellularity and mitochondrial content.

Malignant thyroid nodules, such as papillary and follicular carcinomas, often demonstrate increased Sestamibi uptake due to their higher metabolic activity and cellular density compared to benign nodules.[15] A high negative predictive value (NPV) is a key strength of Sestamibi imaging in this context; a negative scan can confidently rule out malignancy in a significant proportion of cases, potentially avoiding unnecessary surgery.[15][16]

Histopathological Feature	Sestamibi Scan Finding	Reference
Malignant Thyroid Nodules		
Increased Cellularity and Metabolic Activity	Increased uptake	[15]
Diagnostic Performance of Sestamibi for Thyroid Nodules with Nondiagnostic Cytology		
Sensitivity	100%	[16]
Specificity	88%	[16]
Positive Predictive Value (PPV)	27%	[16]
Negative Predictive Value (NPV)	100%	[16]
Accuracy	89%	[16]

Experimental Protocol: Dual-Phase Thyroid Scintigraphy

Similar to parathyroid imaging, a dual-phase protocol is often employed for the evaluation of thyroid nodules.

- Patient Preparation: No specific preparation is typically required.
- Radiopharmaceutical Administration: An intravenous injection of Technetium-99m Sestamibi is administered.

- Early and Delayed Imaging: Images of the neck are acquired at early (e.g., 30 minutes) and late (e.g., 120 minutes) time points post-injection.[16]
- Image Interpretation: Nodules that demonstrate focal uptake, particularly if it persists or increases on delayed images, are considered suspicious for malignancy.[15] The uptake is often compared to the surrounding normal thyroid tissue.

In conclusion, the correlation between Sestamibi uptake and histopathological findings is well-established and provides the basis for its clinical utility in various diagnostic scenarios. By understanding the underlying cellular mechanisms that govern Sestamibi accumulation and washout, researchers and clinicians can better interpret imaging findings and contribute to improved patient management.

Need Custom Synthesis?

BenchChem offers custom synthesis for rare earth carbides and specific isotopic labeling.

Email: info@benchchem.com or [Request Quote Online](#).

References

- 1. radiopaedia.org [radiopaedia.org]
- 2. Technetium 99m Sestamibi - StatPearls - NCBI Bookshelf [ncbi.nlm.nih.gov]
- 3. P-glycoprotein expression is associated with sestamibi washout in primary hyperparathyroidism - PubMed [pubmed.ncbi.nlm.nih.gov]
- 4. Mechanism of technetium 99m sestamibi parathyroid imaging and the possible role of p-glycoprotein - PubMed [pubmed.ncbi.nlm.nih.gov]
- 5. Sestamibi parathyroid scan - Wikipedia [en.wikipedia.org]
- 6. radiopaedia.org [radiopaedia.org]
- 7. Relationship between sestamibi uptake, parathyroid hormone assay, and nuclear morphology in primary hyperparathyroidism - PubMed [pubmed.ncbi.nlm.nih.gov]
- 8. False-negative 99mTc-sestamibi scans: factors and outcomes in primary hyperparathyroidism - PMC [pmc.ncbi.nlm.nih.gov]
- 9. Parathyroid Pathology - PMC [pmc.ncbi.nlm.nih.gov]

- 10. Diagnostic accuracy of ultrasonography and 99m-Techneium Sestamibi scintigraphy for the preoperative localization of Parathyroid Adenoma keeping histopathological findings as reference standard - PMC [pmc.ncbi.nlm.nih.gov]
- 11. Early-phase technetium-99m sestamibi scintigraphy can improve preoperative localization in primary hyperparathyroidism - PMC [pmc.ncbi.nlm.nih.gov]
- 12. 99mTc-sestamibi uptake and histological malignancy grade in invasive breast carcinoma - PubMed [pubmed.ncbi.nlm.nih.gov]
- 13. Correlation between uptake of Tc-99m sestaMIBI and prognostic factors of breast cancer - PubMed [pubmed.ncbi.nlm.nih.gov]
- 14. Accuracy of 99mTc-sestamibi scintimammography for breast cancer diagnosis - PMC [pmc.ncbi.nlm.nih.gov]
- 15. Diagnostic accuracy of [99mTc]Tc-Sestamibi in the assessment of thyroid nodules - PMC [pmc.ncbi.nlm.nih.gov]
- 16. researchgate.net [researchgate.net]
- To cite this document: BenchChem. [Unveiling the Cellular Secrets: Correlating Sestamibi Uptake with Histopathological Findings]. BenchChem, [2025]. [Online PDF]. Available at: [https://www.benchchem.com/product/b1142544#correlating-sestamibi-uptake-with-histopathological-findings]

Disclaimer & Data Validity:

The information provided in this document is for Research Use Only (RUO) and is strictly not intended for diagnostic or therapeutic procedures. While BenchChem strives to provide accurate protocols, we make no warranties, express or implied, regarding the fitness of this product for every specific experimental setup.

Technical Support: The protocols provided are for reference purposes. Unsure if this reagent suits your experiment? [[Contact our Ph.D. Support Team for a compatibility check](#)]

Need Industrial/Bulk Grade? [Request Custom Synthesis Quote](#)

BenchChem

Our mission is to be the trusted global source of essential and advanced chemicals, empowering scientists and researchers to drive progress in science and industry.

Contact

Address: 3281 E Guasti Rd

Ontario, CA 91761, United States

Phone: (601) 213-4426

Email: info@benchchem.com