# Technical Support Center: Understanding the Limitations of ¹¹C-PiB PET Imaging

**Author**: BenchChem Technical Support Team. **Date**: December 2025

| Compound of Interest | |
|---|---|
| Compound Name: | 11C-PiB |
| Cat. No.: | B1226564 |

Get Quote

This technical support guide provides researchers, scientists, and drug development professionals with detailed information regarding the limitations of Carbon-11 labeled Pittsburgh Compound B (¹¹C-PiB) for the in vivo detection of amyloid-β (Aβ) plaques. The following sections address common questions and troubleshooting scenarios encountered during experimental design and data interpretation.

## Frequently Asked Questions (FAQs)

Q1: Why might a ¹¹C-PiB PET scan be negative in a patient with a strong clinical suspicion of Alzheimer's Disease (AD)?

A negative ¹¹C-PiB scan in a symptomatic patient can be perplexing. While a negative result has a high predictive value for the absence of significant fibrillar amyloid pathology, several factors can lead to a discordant result[1]:

- Presence of Atypical Plaque Morphologies: ¹¹C-PiB binds effectively to the β-pleated sheet structure of fibrillar, dense-core plaques but shows limited or no binding to other Aβ aggregate forms.[2][3] This is particularly relevant in certain genetic forms of AD. For instance, individuals with Familial AD (FAD) due to PSEN1 mutations often have abundant "cotton wool plaques," which lack a dense core and bind PiB poorly, leading to an underestimation of the total Aβ plaque burden.[3]

- Specific Genetic Mutations: Certain mutations in the Amyloid Precursor Protein (APP) gene, such as the Arctic (E693G) or D678N variants, can lead to the formation of non-fibrillar Aβ

aggregates or protofibrils. Patients with these mutations may present with significant cognitive decline and AD pathology but yield a negative ^{11}C-PiB PET scan because the tracer has low affinity for these specific Aβ structures.

- Low Plaque Density: The amyloid deposition may be below the detection threshold of current PET imaging technology. The pathology may be present, but not widespread enough to produce a positive signal.

- Non-AD Dementia: The clinical symptoms may be caused by another underlying pathology that does not involve Aβ plaque deposition, such as frontotemporal dementia (FTD), which ^{11}C-PiB PET can help differentiate from AD.

Q2: Does ^{11}C-PiB bind exclusively to dense-core amyloid plaques?

No. While ^{11}C-PiB was initially thought to be highly specific for the fibrillar Aβ in classical dense-core plaques, subsequent research has revealed a more complex binding profile.[4][5] In vitro and post-mortem studies have demonstrated that ^{11}C-PiB also binds to:

- Diffuse Plaques: ^{11}C-PiB can delineate diffuse plaques, which are more common in areas like the striatum.[3][4] However, the binding intensity is generally lower compared to cored plaques.[5]

- Cerebral Amyloid Angiopathy (CAA): The tracer binds to Aβ deposits in the walls of cerebral blood vessels.[4]

- Neurofibrillary Tangles (NFTs): A very low level of binding to NFTs has been reported, though it is markedly lower than the binding to Aβ pathology.[4][6]

This lack of absolute specificity means ^{11}C-PiB is better described as a general marker of cerebral amyloidosis rather than a specific marker for classical AD plaques.[4]

Q3: Is ^{11}C-PiB a reliable tool for monitoring changes in amyloid load after therapeutic intervention?

This is a significant limitation. The ^{11}C-PiB PET signal can become saturated relatively early in the disease course.[2] A 2-year follow-up study showed that the amyloid load measured by ^{11}C-PiB remained stable despite clinical progression.[4] This "plateau effect" suggests that once a

Tech Support

certain threshold of fibrillar amyloid has been deposited, the scan may not be sensitive enough to detect subsequent, more subtle changes or reductions in plaque load following therapy.[2] Therapies that target more soluble or diffuse forms of Aβ may not produce a corresponding change in the ^{11}C-PiB signal.[2][7]

# Troubleshooting Guide

## Scenario 1: Discordant Results Between ^{11}C-PiB PET and CSF Aβ$_{42}$

You observe a PiB-negative PET scan but the patient's cerebrospinal fluid (CSF) analysis shows low Aβ$_{42}$ levels, which is indicative of AD pathology.

- Possible Cause: ^{11}C-PiB PET primarily measures insoluble, fibrillar Aβ deposited in plaques, whereas CSF Aβ$_{42}$ levels are thought to reflect the sequestration of soluble Aβ from the CSF into plaques.[8] A discordance can arise if the patient has significant diffuse or non-fibrillar plaque pathology that avidly sequesters Aβ$_{42}$ from the CSF but is not readily detected by PiB PET.[3][9]

- Recommended Action:

  - Genetic Screening: Consider screening for mutations known to be associated with PiB-negative AD, such as in the APP or PSEN1 genes, especially in cases with early onset or a strong family history.[3][9]

  - Alternative Tracers: If available, consider imaging with newer generation amyloid tracers that may have different binding profiles, or antibody-based PET ligands designed to target non-fibrillar Aβ aggregates.[2]

  - Longitudinal Follow-up: Continue to monitor the patient clinically and with other biomarkers. A positive CSF profile may predate widespread fibrillar plaque deposition that is detectable by PET.

# Data Summary Tables

Table 1: Binding Characteristics of ^{11}C-PiB to Various Neuropathological Features

| Pathological Feature | $^{11}$C-PiB Binding Affinity | Implication for Imaging | Source |
|---|---|---|---|
| Dense-Core (Neuritic) Plaques | High | Strong signal in typical AD; considered the primary target. | [4][5] |
| Diffuse Plaques | Moderate to Low | Can contribute to signal, especially in regions like the striatum. | [3][4] |
| Cotton Wool Plaques | Very Low / Negligible | Leads to significant underestimation of total Aβ burden in FAD (PSEN1). | [3] |
| Non-Fibrillar / Oligomeric Aβ | Negligible | Not detected; a major limitation for tracking early pathology. | [2] |
| Cerebral Amyloid Angiopathy (CAA) | High | Contributes to the overall amyloid signal; not specific to parenchymal plaques. | [4] |
| Neurofibrillary Tangles (NFTs) | Very Low | Generally not considered a significant confounding factor at tracer concentrations. | [4][6] |

Table 2: Comparison of Amyloid PET Tracer Performance

Tech Support

| Tracer | Advantage over ¹¹C-PiB | Disadvantage compared to ¹¹C-PiB | Source |
|---|---|---|---|
| [18F]-Florbetapir, [18F]-Flutemetamol, [18F]-Florbetaben | Longer half-life (~110 min vs. 20 min) allows for centralized production and wider clinical use. | Higher non-specific white matter retention, which can complicate interpretation, especially for low amyloid levels. | [10] |
| [18F]-AZD4694 (NAV4694) | Higher effect size for differentiating between AD and healthy controls. Longer half-life. | Less widely studied than other [18F] tracers. | [10][11] |
| Antibody-based Ligands (e.g., [124I]-RmAb158) | Can be designed to target specific Aβ species, including non-fibrillar protofibrils not detected by PiB. | Limited blood-brain barrier penetration requires engineering (e.g., bispecific antibodies); different pharmacokinetic profile. | [2][12] |

# Experimental Protocols & Methodologies

## Protocol 1: In Vitro Autoradiography with ¹¹C-PiB on Human Brain Tissue

This method is used to correlate in vivo PET findings with post-mortem tissue analysis.
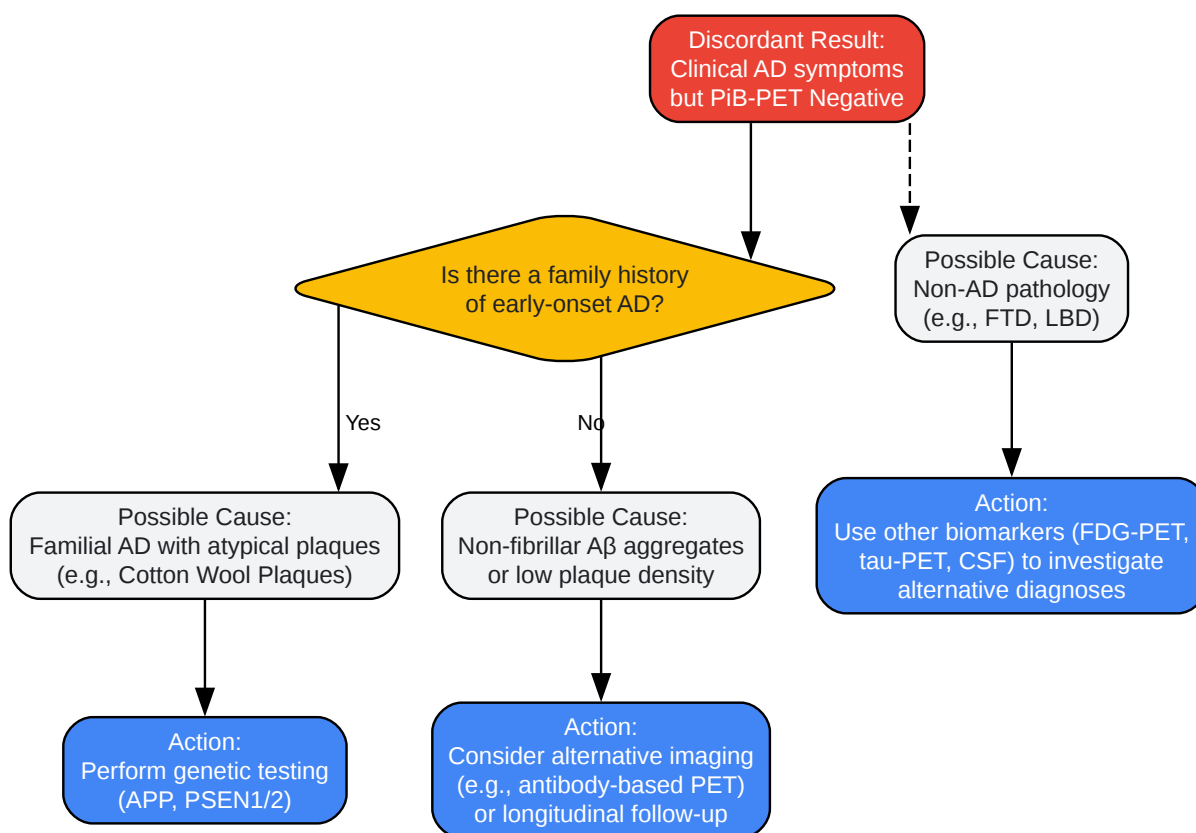
- Tissue Preparation:

  - Obtain post-mortem human brain tissue blocks from regions of interest (e.g., frontal cortex, hippocampus, cerebellum).

  - Snap-freeze the tissue and section it using a cryostat at a thickness of 10-20 μm.[13]
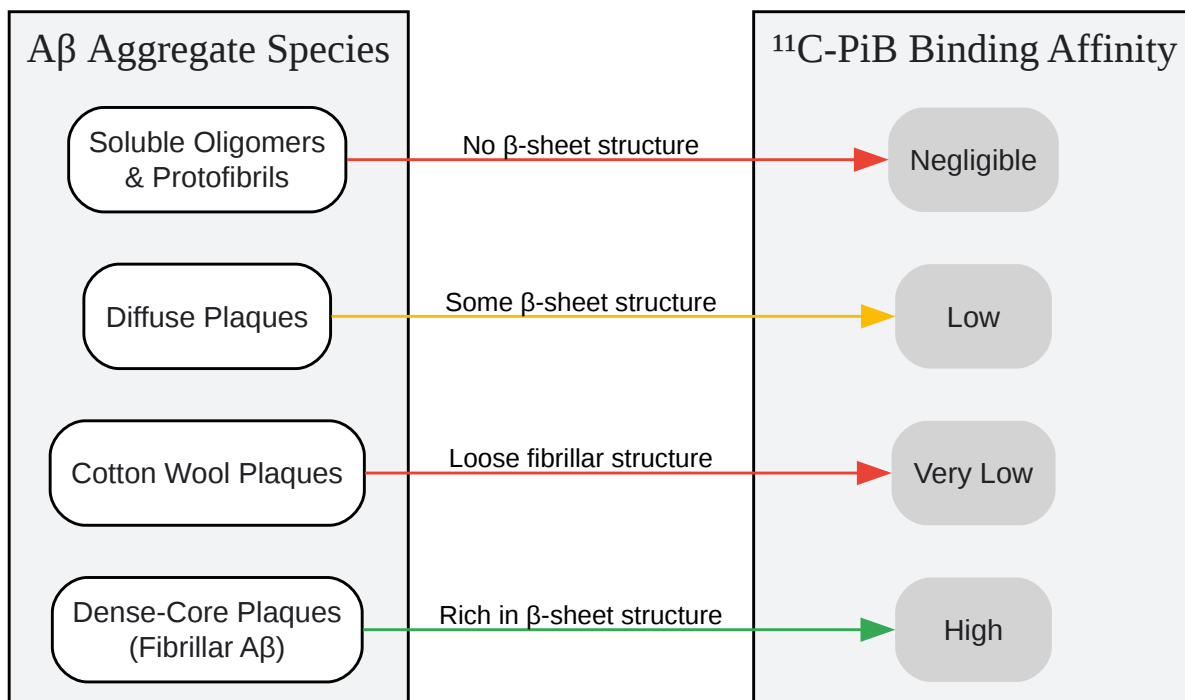
Tech Support

- Mount the sections onto microscope slides.

- Incubation:

  - Pre-incubation: Wash slides in a buffer (e.g., phosphate-buffered saline, PBS) to remove endogenous ligands.[13]

  - Total Binding: Incubate a set of slides in a solution containing $^{11}$C-PiB (at tracer concentrations, typically low nanomolar) in a suitable buffer for 40-60 minutes at room temperature.

  - Non-specific Binding: Incubate an adjacent set of slides in the same $^{11}$C-PiB solution that also contains a high concentration of a non-radioactive competing compound (e.g., unlabeled PiB) to block specific binding sites.[13]

- Washing and Drying:

  - Wash the slides in ice-cold buffer to remove unbound radioligand.[13]

  - Perform a rapid rinse in ice-cold distilled water to remove buffer salts.[13]

  - Dry the slides quickly using a stream of cold, dry air.

- Imaging and Analysis:

  - Expose the dried slides to a phosphor imaging plate or autoradiographic film for a duration determined by the radioactivity.[13]

  - Scan the imaging plate or film to generate a digital autoradiogram.

  - Quantify the signal intensity in specific regions of interest (ROIs).

  - Calculate specific binding by subtracting the non-specific binding signal from the total binding signal.[13]

  - Correlate these findings with adjacent sections stained via immunohistochemistry for specific Aβ isoforms (e.g., $A\beta_{42}$, $A\beta_{40}$) or plaque types.

# Protocol 2: Standard ¹¹C-PiB PET Image Acquisition and Analysis

- Radiotracer Administration:

  - Administer ¹¹C-PiB intravenously as a bolus injection (typically ~370 MBq or 10 mCi).

- PET Scan Acquisition:

  - Acquire dynamic PET data for 60-90 minutes post-injection.[7][14]

  - For quantitative analysis, the later frames are most critical. A common analysis window is 40-60 minutes post-injection, when tracer distribution is relatively stable.[7][14]

- Image Processing and Analysis:

  - Co-register the PET images to a corresponding structural MRI scan from the same subject to allow for accurate anatomical delineation of ROIs.[6]

  - Define target ROIs (e.g., prefrontal cortex, precuneus, cingulate gyrus) and a reference region.

  - The cerebellar cortex is typically used as the reference region because it is relatively spared from fibrillar Aβ pathology in sporadic AD.[5]

  - Calculate the Standardized Uptake Value Ratio (SUVR) for each target ROI by dividing the mean tracer uptake in the target region by the mean uptake in the reference region.[15]

  - An SUVR above a pre-defined threshold is considered "PiB-positive," indicating significant amyloid deposition.

# Visualizations and Workflows

Discordant Result:
Clinical AD symptoms
but PiB-PET Negative

Is there a family history
of early-onset AD?

Possible Cause:
Non-AD pathology
(e.g., FTD, LBD)

Yes

No

Possible Cause:
Familial AD with atypical plaques
(e.g., Cotton Wool Plaques)

Possible Cause:
Non-fibrillar Aβ aggregates
or low plaque density

Action:
Use other biomarkers (FDG-PET,
tau-PET, CSF) to investigate
alternative diagnoses

Action:
Perform genetic testing
(APP, PSEN1/2)

Action:
Consider alternative imaging
(e.g., antibody-based PET)
or longitudinal follow-up

| Aβ Aggregate Species | | $^{11}$C-PiB Binding Affinity |
|---|---|---|
| Soluble Oligomers & Protofibrils | No β-sheet structure → | Negligible |
| Diffuse Plaques | Some β-sheet structure → | Low |
| Cotton Wool Plaques | Loose fibrillar structure → | Very Low |
| Dense-Core Plaques (Fibrillar Aβ) | Rich in β-sheet structure → | High |

Click to download full resolution via product page

**Need Custom Synthesis?**

*BenchChem offers custom synthesis for rare earth carbides and specific isotopiclabeling.*

*Email: info@benchchem.com or Request Quote Online.*

# References

- 1. Negative 11C-PIB PET Predicts Lack of Alzheimer's Disease Pathology in Postmortem Examination - PubMed [pubmed.ncbi.nlm.nih.gov]
- 2. 11C-PiB and 124I-Antibody PET Provide Differing Estimates of Brain Amyloid-β After Therapeutic Intervention - PMC [pmc.ncbi.nlm.nih.gov]

- 3. 11C-PiB PET can underestimate brain amyloid-β burden when cotton wool plaques are numerous - PMC [pmc.ncbi.nlm.nih.gov]

- 4. academic.oup.com [academic.oup.com]

- 5. academic.oup.com [academic.oup.com]

- 6. Correspondence between in vivo 11C-PiB PET amyloid imaging and post-mortem, region-matched assessment of plaques - PMC [pmc.ncbi.nlm.nih.gov]

- 7. jnm.snmjournals.org [jnm.snmjournals.org]

- 8. Discordant Amyloid Status Diagnosis in Alzheimer's Disease - PMC [pmc.ncbi.nlm.nih.gov]

- 9. neurology.org [neurology.org]

- 10. Autoradiographic comparison between [11C]PiB and [18F]AZD4694 in human brain tissue - PMC [pmc.ncbi.nlm.nih.gov]

- 11. researchgate.net [researchgate.net]

- 12. biorxiv.org [biorxiv.org]

- 13. Autoradiography [fz-juelich.de]

- 14. Frontiers | Identifying Mild Alzheimer's Disease With First 30-Min 11C-PiB PET Scan [frontiersin.org]

- 15. researchgate.net [researchgate.net]

- To cite this document: BenchChem. [Technical Support Center: Understanding the Limitations of ^{11}C-PiB PET Imaging]. BenchChem, [2025]. [Online PDF]. Available at: [https://www.benchchem.com/product/b1226564#limitations-of-11c-pib-for-detecting-certain-amyloid-plaque-types]

---

**Disclaimer & Data Validity:**

**Technical Support:** The protocols provided are for reference purposes. Unsure if this reagent suits your experiment? [Contact our Ph.D. Support Team for a compatibility check]

**Need Industrial/Bulk Grade?**  Request Custom Synthesis Quote

# BenchChem

Our mission is to be the trusted global source of essential and advanced chemicals, empowering scientists and researchers to drive progress in science and industry.

Contact

Address: 3281 E Guasti Rd

Ontario, CA 91761, United States

Phone: (601) 213-4426

Email: info@benchchem.com

**Need Industrial/Bulk Grade?**  Request Custom Synthesis Quote