

Technical Support Center: Troubleshooting Non-Visualization of the Gallbladder with EHIDA

Author: BenchChem Technical Support Team. **Date:** December 2025

Compound of Interest

Compound Name: *Ehida*

Cat. No.: *B1195364*

[Get Quote](#)

This guide provides troubleshooting steps and frequently asked questions for researchers, scientists, and drug development professionals encountering non-visualization of the gallbladder during Ethylenediaminetetraacetic acid (**EHIDA**) or Hepatobiliary Iminodiacetic Acid (HIDA) scans.

Frequently Asked Questions (FAQs)

Q1: What is the primary significance of gallbladder non-visualization during an **EHIDA** scan?

Non-visualization of the gallbladder on an **EHIDA** scan is a strong indicator of gallbladder dysfunction or disease. The most common reason is acute cholecystitis, where an obstruction in the cystic duct (often by a gallstone) prevents the radiotracer from entering the gallbladder. [1][2][3] However, it can also suggest severe chronic cholecystitis or functional issues. [1][4]

Q2: What are the potential causes for a false-positive result (non-visualization without acute cholecystitis)?

Several factors can lead to a false-positive scan, where the gallbladder doesn't visualize despite the absence of acute cholecystitis. These include:

- **Prolonged Fasting:** Fasting for over 24 hours can cause the gallbladder to become filled with thick, sludgy bile, which can prevent the radiotracer from entering. [5][6][7]

- **Insufficient Fasting:** If the patient has eaten within 2-4 hours of the scan, their gallbladder may have contracted, leading to non-visualization.[6][8]
- **Severe Liver Disease:** Impaired liver function can result in poor uptake and excretion of the radiotracer, leading to inadequate visualization of the biliary system.[6][9]
- **High-Grade Biliary Obstruction:** A blockage in the common bile duct can prevent the radiotracer from reaching the gallbladder.[6][10]
- **Interfering Medications:** Certain drugs, particularly opiates like morphine, can cause the sphincter of Oddi to contract, increasing pressure in the biliary system and preventing gallbladder filling.[5][11][12]
- **Severe Chronic Cholecystitis:** Long-standing inflammation can lead to a fibrotic, non-functioning gallbladder that doesn't fill with the tracer.[6][13]

Q3: A researcher's experiment shows non-visualization at 60 minutes. What is the immediate troubleshooting step?

If the gallbladder is not visualized within 60 minutes but the radiotracer is seen in the common bile duct and small intestine, the standard next step is to either obtain delayed images or use morphine augmentation.[6][9] Delayed imaging up to 3-4 hours can help differentiate between acute cholecystitis and delayed filling seen in chronic cholecystitis.[8] Morphine augmentation can significantly shorten the diagnostic time.[6][14]

Q4: How does morphine augmentation work, and when is it indicated?

Morphine is indicated when the gallbladder is not seen within 30-60 minutes, but there is radiotracer activity in the small bowel.[6] Morphine causes a temporary spasm of the sphincter of Oddi, which increases pressure within the common bile duct. This increased pressure facilitates the flow of the radiotracer into the gallbladder if the cystic duct is patent (not blocked).[6][8] If the gallbladder visualizes within 30 minutes after morphine administration, acute cholecystitis is unlikely. Persistent non-visualization after morphine is highly indicative of acute cholecystitis.[6][8]

Q5: What is the role of cholecystikinin (CCK) or sincalide in **EHIDA** scans?

Cholecystokinin (CCK), or its synthetic analog sincalide, is used in two main scenarios:

- **Pre-treatment for Prolonged Fasting:** In patients who have been fasting for more than 24 hours, sincalide can be administered before the radiotracer to empty the gallbladder of viscous bile, which helps prevent a false-positive result.[\[5\]](#)[\[6\]](#)[\[15\]](#)
- **Gallbladder Ejection Fraction (GBEF) Measurement:** After the gallbladder is filled with the radiotracer, CCK is administered to stimulate gallbladder contraction. By measuring the amount of tracer ejected, the GBEF can be calculated to assess gallbladder function, which is useful for diagnosing chronic acalculous cholecystitis or biliary dyskinesia.[\[15\]](#)[\[16\]](#)[\[17\]](#)

Data Presentation

Table 1: Diagnostic Accuracy of EHIDA Scan for Acute Cholecystitis

Study Parameter	EHIDA Scan	Morphine-Augmented EHIDA	Ultrasonography
Sensitivity	86% - 87% [1]	93% - 96% [5] [18]	26% - 48% [1]
Specificity	79% [1]	83% - 95% [5] [18]	80% [1]
Accuracy	-	95% [18]	-
Positive Predictive Value	-	81% [18]	-
Negative Predictive Value	-	98% [18]	-

Table 2: Interpretation of Gallbladder Ejection Fraction (GBEF)

GBEF Value	Interpretation	Potential Diagnosis
> 35%	Normal	Normal gallbladder function
< 35%	Abnormally Low	Chronic cholecystitis, biliary dyskinesia, or sphincter of Oddi dysfunction. [15] [16]

Experimental Protocols

Protocol 1: Standard EHIDA Scan (Cholescintigraphy)

- Patient Preparation: The subject must be fasting for at least 4-6 hours but no more than 24 hours prior to the scan.[\[5\]](#)[\[19\]](#) Opiate medications should be withheld for at least 6 hours.[\[5\]](#)
- Radiopharmaceutical Administration: Inject the appropriate dose of a ^{99m}Tc-labeled HIDA agent (e.g., mebrofenin or disofenin) intravenously.[\[5\]](#)
- Imaging Acquisition:
 - Position the subject supine under a gamma camera.
 - Begin dynamic imaging immediately after injection, acquiring anterior images at 1-minute intervals for 60 minutes.[\[5\]](#)
 - At 60 minutes, acquire right lateral and left anterior oblique views to differentiate the gallbladder from the common bile duct and duodenum.[\[5\]](#)
- Interpretation:
 - Normal: The liver, gallbladder, common bile duct, and small intestine are visualized within 60 minutes.[\[9\]](#)
 - Non-Visualization of Gallbladder: If the gallbladder is not seen by 60 minutes but activity is present in the small bowel, proceed to delayed imaging or morphine augmentation.[\[6\]](#)
 - Non-Visualization of Bowel: If no tracer is seen in the bowel by 60 minutes, this may indicate a common bile duct obstruction or sphincter of Oddi dysfunction.[\[5\]](#)[\[20\]](#)

Protocol 2: Morphine-Augmented Cholescintigraphy

- Indication: This protocol is initiated if the gallbladder is not visualized at 60 minutes during a standard **EHIDA** scan, but radiotracer is present in the common bile duct and small intestine.
[6]
- Morphine Administration: Administer 0.04 mg/kg of morphine sulfate or a standard 2 mg dose intravenously over 2-3 minutes.[6]
- Imaging Acquisition: Continue acquiring images for an additional 30-60 minutes post-morphine administration.[6]
- Interpretation:
 - Gallbladder Visualized: Cystic duct is patent. Acute cholecystitis is ruled out.[5] This finding may be consistent with chronic cholecystitis.[8]
 - Gallbladder Not Visualized: Persistent non-visualization is highly specific for cystic duct obstruction and confirms a diagnosis of acute cholecystitis.[5][6]

Protocol 3: EHIDA Scan with Sincalide (CCK)

Pretreatment

- Indication: This protocol is used for subjects who have been fasting for more than 24 hours or are receiving total parenteral nutrition (TPN) to prevent false-positive results.[5][6]
- Sincalide Administration: Infuse 0.02 µg/kg of sincalide intravenously over 60 minutes.[6] This empties the gallbladder of sludge and concentrated bile.
- Waiting Period: Wait at least 30 minutes after the sincalide infusion is complete to allow for gallbladder relaxation.[5][6]
- **EHIDA** Scan: Proceed with the Standard **EHIDA** Scan protocol as described above.

Diagrams



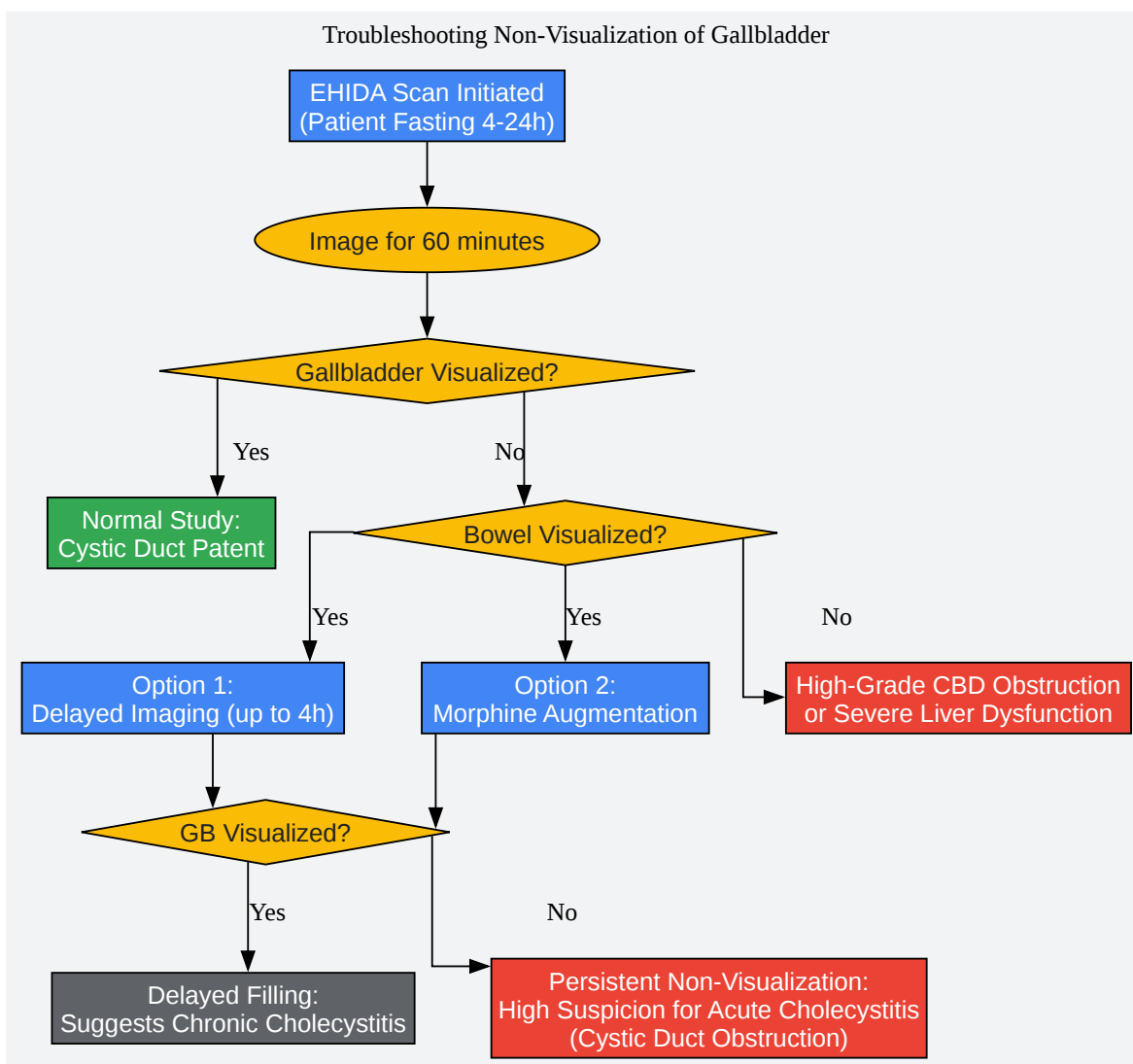

[Click to download full resolution via product page](#)

Caption: Troubleshooting workflow for gallbladder non-visualization.

Mechanism of Morphine Augmentation



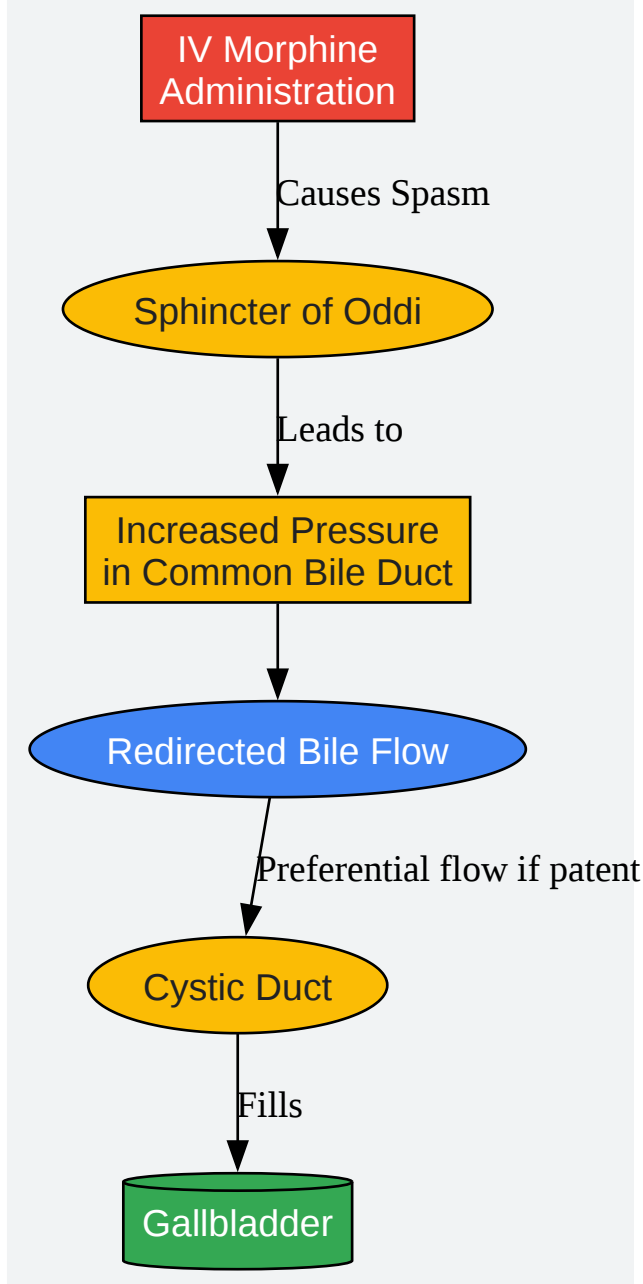

[Click to download full resolution via product page](#)

Need Custom Synthesis?

BenchChem offers custom synthesis for rare earth carbides and specific isotopic labeling.

Email: info@benchchem.com or [Request Quote Online](#).

References

- 1. droracle.ai [droracle.ai]
- 2. HIDA scan - Mayo Clinic [mayoclinic.org]
- 3. Nonvisualization of the gallbladder by 99mTc-HIDA cholescintigraphy as evidence of cholecystitis - PMC [pmc.ncbi.nlm.nih.gov]
- 4. healthtap.com [healthtap.com]
- 5. Hepatobiliary Scintigraphy - StatPearls - NCBI Bookshelf [ncbi.nlm.nih.gov]
- 6. tech.snmjournals.org [tech.snmjournals.org]
- 7. The effect of prolonged fasting and total parenteral nutrition on hepatobiliary imaging with technetium-99m DISIDA - PubMed [pubmed.ncbi.nlm.nih.gov]
- 8. tech.snmjournals.org [tech.snmjournals.org]
- 9. RiT radiology: Nonvisualization of the Gallbladder with HIDA Scan [radiologyinthaiblogspot.com]
- 10. google.com [google.com]
- 11. HIDA Scan for Gallbladder: Purpose, Prep, Risks, and Results [webmd.com]
- 12. pdfs.semanticscholar.org [pdfs.semanticscholar.org]
- 13. jnm.snmjournals.org [jnm.snmjournals.org]
- 14. ajronline.org [ajronline.org]
- 15. Cholecystokinin Test - StatPearls - NCBI Bookshelf [ncbi.nlm.nih.gov]
- 16. my.clevelandclinic.org [my.clevelandclinic.org]
- 17. HIDA Scan: Results, Side Effects, (+ Procedure Preparation) [hoag.org]
- 18. Morphine-Modified Hepatobiliary Scanning Protocol for the Diagnosis of Acute Cholecystitis - PubMed [pubmed.ncbi.nlm.nih.gov]
- 19. medfordradiology.com [medfordradiology.com]
- 20. Diagnosis and Treatment of Sphincter of Oddi Dysfunction - PMC [pmc.ncbi.nlm.nih.gov]
- To cite this document: BenchChem. [Technical Support Center: Troubleshooting Non-Visualization of the Gallbladder with EHIDA]. BenchChem, [2025]. [Online PDF]. Available at: [https://www.benchchem.com/product/b1195364#troubleshooting-non-visualization-of-the-gallbladder-with-ehida]

Disclaimer & Data Validity:

The information provided in this document is for Research Use Only (RUO) and is strictly not intended for diagnostic or therapeutic procedures. While BenchChem strives to provide accurate protocols, we make no warranties, express or implied, regarding the fitness of this product for every specific experimental setup.

Technical Support: The protocols provided are for reference purposes. Unsure if this reagent suits your experiment? [[Contact our Ph.D. Support Team for a compatibility check](#)]

Need Industrial/Bulk Grade? [Request Custom Synthesis Quote](#)

BenchChem

Our mission is to be the trusted global source of essential and advanced chemicals, empowering scientists and researchers to drive progress in science and industry.

Contact

Address: 3281 E Guasti Rd
Ontario, CA 91761, United States
Phone: (601) 213-4426
Email: info@benchchem.com