

# Technical Support Center: Technetium-99m Sestamibi Myocardial Perfusion Imaging

**Author:** BenchChem Technical Support Team. **Date:** December 2025

## Compound of Interest

Compound Name: *TECHNETIUM SESTAMIBI*

Cat. No.: *B1142544*

[Get Quote](#)

This technical support center provides troubleshooting guides and frequently asked questions (FAQs) to address common artifacts encountered during Technetium-99m (Tc-99m) Sestamibi Myocardial Perfusion Imaging (MPI).

## Troubleshooting Guides

This section provides detailed solutions to specific artifacts that researchers and clinicians may encounter.

### Issue 1: Apparent Perfusion Defect in the Inferior Wall

1. What is this artifact? An apparent reduction in radiotracer uptake in the inferior wall of the left ventricle, which may mimic a true perfusion defect.
2. What causes it? This is often an attenuation artifact caused by the diaphragm, the muscular structure below the heart.<sup>[1]</sup> This is more common in male patients.<sup>[2]</sup> High uptake of the radiotracer in the liver or gastrointestinal (GI) tract, known as subdiaphragmatic activity, can also interfere with the imaging of the inferior wall.<sup>[3][4]</sup>
3. How can I identify it?
  - Review Raw Data: Examine the raw data in cine mode to visualize the position of the diaphragm relative to the heart.
  - Patient Position: The artifact is typically seen in the supine (lying on the back) position.

- Gated SPECT: On gated SPECT images, normal wall motion and thickening in the area of the apparent defect suggest an artifact rather than an infarct.
- Fixed vs. Reversible: The defect is often "fixed," meaning it appears on both rest and stress images.[1]

#### 4. What are the troubleshooting steps/solutions?

- Prone Imaging: Re-imaging the patient in the prone (lying on the stomach) position can displace the diaphragm and abdominal organs away from the heart, often resolving the artifact.[2][3]
- Patient Preparation: To reduce subdiaphragmatic uptake, patients can be given water to drink to help clear activity from the stomach.[2] For pharmacologic stress tests, adding low-level exercise can decrease blood flow to the splanchnic region, reducing liver and GI uptake.[2][3]
- Attenuation Correction: Using SPECT/CT systems with attenuation correction can help correct for the effects of diaphragmatic attenuation.[3]
- Reconstruction Methods: Iterative reconstruction methods are generally preferred over filtered back-projection as they can better handle extracardiac activity.[3]

## Issue 2: Apparent Perfusion Defect in the Anterior or Anterolateral Wall

1. What is this artifact? A perceived reduction in radiotracer uptake in the anterior or anterolateral walls of the left ventricle.
2. What causes it? This is typically a soft tissue attenuation artifact caused by breast tissue, most commonly seen in female patients.[1] The size and density of the breast tissue can affect the severity of the artifact.[1] In some cases, lateral chest wall fat can also cause attenuation.[2]
3. How can I identify it?

- Review Raw Data: Cine review of the raw data can show the shadow of the breast over the anterior wall of the heart.[2]
- Patient Habitus: Observe the patient's body habitus and breast size.
- Fixed vs. Reversible: Usually, this presents as a fixed defect.[2] However, if the breast position changes between rest and stress imaging, it can mimic a reversible defect, suggesting ischemia.[1][2]
- Gated SPECT: Normal wall motion and thickening in the affected area are indicators of an artifact.[2]
- Non-conforming Defect: The apparent defect may not align with a specific coronary artery territory.[2][5]

#### 4. What are the troubleshooting steps/solutions?

- Prone Imaging: Similar to diaphragmatic attenuation, imaging in the prone position can change the relative position of the breast and the heart, reducing the artifact.[6]
- Patient Positioning: Ensure consistent patient and breast positioning for both rest and stress scans.
- Attenuation Correction: The use of CT-based attenuation correction is effective in minimizing breast attenuation artifacts.[5]
- Breast Binders/Displacement: In some cases, gentle binding or displacement of the breast tissue may be employed.

## Issue 3: Blurry Images with Distorted Ventricular Shape

1. What is this artifact? The reconstructed images of the heart appear blurred, and the shape of the left ventricle may be distorted, sometimes with an "opposite wall" artifact where activity appears outside the expected myocardial wall.

2. What causes it? Patient motion during the image acquisition is a common cause of this artifact.[2] Movement of even a couple of pixels can introduce significant artifacts.[2] Another

potential cause is "cardiac creep," where the heart's position in the chest changes after strenuous exercise.[2]

### 3. How can I identify it?

- **Review Raw Data:** A cine review of the raw projection images is the best way to detect patient motion.[2][7] The heart will appear to shift its position during the acquisition.
- **Sinogram Analysis:** A sinogram (a display of the raw data) will show misalignments or breaks in the sinusoidal pattern of the heart's activity.
- **Reconstructed Images:** The reconstructed images may show a "hurricane sign" with streaks emanating from the heart.[8]

### 4. What are the troubleshooting steps/solutions?

- **Patient Comfort and Instruction:** Ensure the patient is comfortable and understands the importance of remaining still during the scan.[2][5]
- **Motion Correction Software:** Most modern imaging systems have software that can correct for minor patient motion detected in the raw data.[2]
- **Repeat Acquisition:** If significant motion is detected before the patient leaves, the acquisition should be repeated.[9]
- **Avoiding Cardiac Creep:** For stress studies involving exercise, it is recommended to wait 15-30 minutes after exercise before starting the scan to allow the heart's position to stabilize.[2]

## Frequently Asked Questions (FAQs)

Q1: What is the importance of radiopharmaceutical quality control? A1: Ensuring the radiochemical purity (RCP) of Tc-99m Sestamibi is critical for diagnostic accuracy.[10][11] Impurities can lead to poor image quality and altered biodistribution of the tracer.[12] The recommended RCP for clinical use is typically  $\geq 90\%$ . [12] Quality control procedures, such as thin-layer chromatography (TLC), should be performed to verify the RCP before patient administration.[12][13]

Q2: How does Left Bundle Branch Block (LBBB) affect MPI results? A2: LBBB can cause a reversible or fixed perfusion defect in the interventricular septum, even in the absence of coronary artery disease.[2][4] This is a physiological artifact due to abnormal septal motion and reduced blood flow during stress. Pharmacologic stress with a vasodilator is often preferred over exercise stress in patients with LBBB to reduce the likelihood of this artifact.[7]

Q3: Can an infiltrated injection of the radiotracer cause artifacts? A3: Yes, an infiltrated or extravasated injection can lead to several issues. It results in lower counts and a noisier image. [2] Intense residual activity at the injection site, especially if it's in the chest area, can interfere with image reconstruction.[2] It can also lead to uptake in lymph nodes, which could be misinterpreted.[2] It's recommended to obtain a static image of the injection site if an infiltration is suspected.[2]

Q4: What are the common sources of artifacts in MPI? A4: Artifacts in MPI can be broadly categorized into three sources: patient-related (e.g., soft tissue attenuation, patient motion, subdiaphragmatic activity), technical (e.g., equipment malfunction, incorrect processing parameters), and physiological (e.g., LBBB).[2][4]

## Quantitative Data Summary

Artifact Type	Prevalence/Incidence	Key Findings
Soft Tissue Attenuation (Breast)	Can be present in up to 40% of studies in women.[1][6]	Prone imaging can significantly reduce breast attenuation artifacts.[6]
Soft Tissue Attenuation (Diaphragm)	Estimated to occur in up to 25% of myocardial perfusion studies.[1]	More common in men and affects the inferior wall.[2]
Patient Motion	A common source of artifacts.[2]	Movement of 2 or more pixels can cause clinically significant artifacts.[2]
Subdiaphragmatic Activity	Interferes with inferior wall evaluation in 10-50% of cases.[3]	Can be reduced by low-level exercise with pharmacologic stress.[3]
Reverse Distribution Pattern (RDP)	Observed in 15.3% of patients with a low likelihood of coronary artery disease.[14]	More frequent in obese patients and can be caused by soft tissue attenuation.[14]

## Experimental Protocols

### Protocol 1: Quality Control of Tc-99m Sestamibi Radiochemical Purity

Objective: To ensure the radiochemical purity (RCP) of the prepared Tc-99m Sestamibi is above the acceptable limit (typically >90%) before patient administration.

Methodology (Thin-Layer Chromatography - TLC):

- Preparation: Prepare the Tc-99m Sestamibi according to the manufacturer's instructions.[15]
- Spotting: Apply a small spot of the prepared radiopharmaceutical onto an aluminum oxide-coated TLC plate.[12]
- Development: Place the TLC plate in a chromatography chamber containing a suitable solvent, such as ethanol.[12]

- Analysis: Allow the solvent to migrate up the plate. The Tc-99m Sestamibi complex will travel with the solvent front, while impurities like free pertechnetate and hydrolyzed-reduced technetium will remain at the origin.[\[12\]](#)
- Calculation: After development, the plate is cut in half and the radioactivity of each section is measured in a dose calibrator. The RCP is calculated as:  $(\text{Activity of Sestamibi portion} / \text{Total Activity of both portions}) \times 100\%$ .

## Protocol 2: Imaging Protocol to Minimize Attenuation and Motion Artifacts

Objective: To acquire high-quality MPI images by minimizing common artifacts.

Methodology:

- Patient Preparation: Instruct the patient on the procedure, emphasizing the need to remain still. Ensure the patient is comfortable on the imaging table to minimize motion.[\[5\]](#)
- Radiopharmaceutical Administration: Administer the correct weight-based dose of Tc-99m Sestamibi. Ensure a clean intravenous injection to prevent infiltration.[\[2\]](#)
- Post-Exercise Delay (for stress test): Wait 15-30 minutes after exercise before beginning image acquisition to prevent "cardiac creep".[\[2\]](#)
- Initial Acquisition (Supine): Perform the standard SPECT acquisition with the patient in the supine position.
- Quality Control Check (Raw Data Review): Immediately after the acquisition, review the raw data in a cine loop to check for patient motion or significant soft tissue attenuation.[\[7\]](#)
- Troubleshooting Acquisition (Prone): If significant diaphragmatic or breast attenuation is suspected in the inferior or anterior walls, respectively, perform an additional acquisition with the patient in the prone position.[\[2\]](#)[\[3\]](#)
- Motion Correction: If minor patient motion is detected, apply validated motion correction software. If motion is severe, the acquisition should be repeated.[\[2\]](#)

- Attenuation Correction: If available, use a SPECT/CT system to acquire a CT scan for attenuation correction of the emission data.[\[3\]](#)

## Visualizations





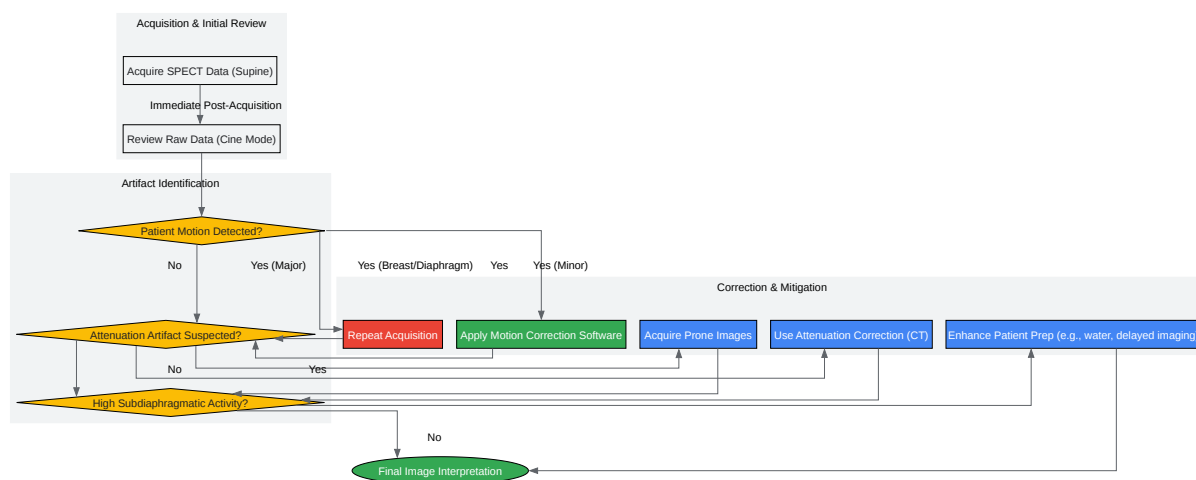

[Click to download full resolution via product page](#)

Caption: Workflow for identifying and troubleshooting common MPI artifacts.



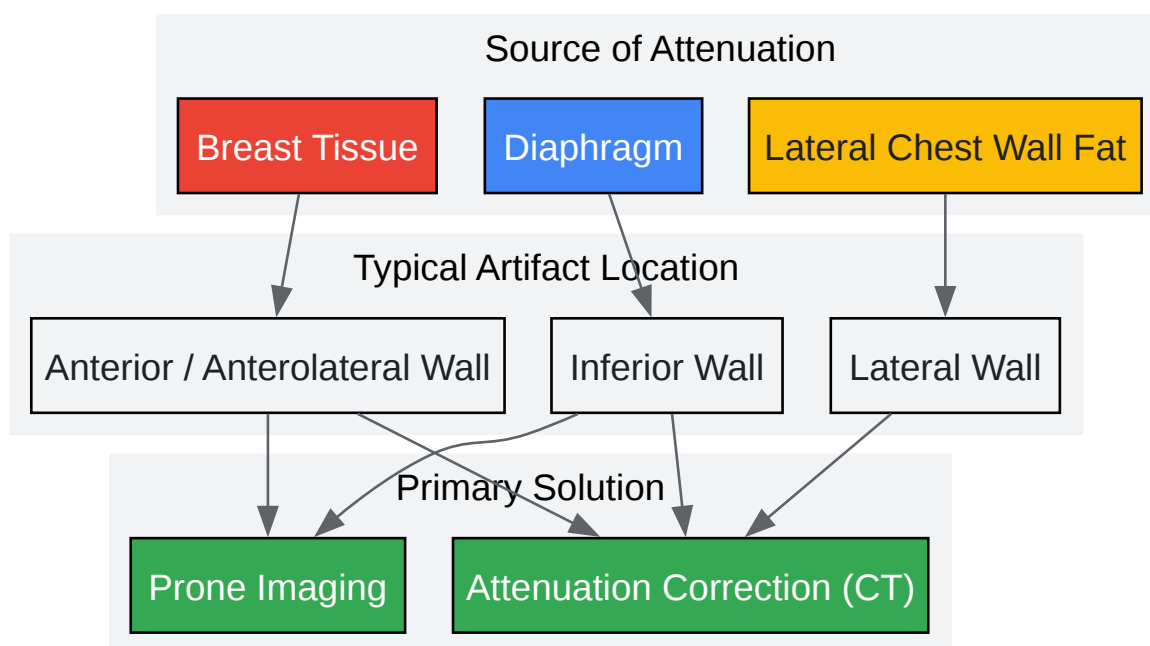

[Click to download full resolution via product page](#)

Caption: Logical relationships between attenuation sources, artifact locations, and solutions.

#### Need Custom Synthesis?

BenchChem offers custom synthesis for rare earth carbides and specific isotopic labeling.

Email: [info@benchchem.com](mailto:info@benchchem.com) or [Request Quote Online](#).

## References

- 1. UpToDate 2018 [sniv3r2.github.io]
- 2. tech.snmjournals.org [tech.snmjournals.org]
- 3. Subdiaphragmatic activity-related artifacts in myocardial perfusion scintigraphy - PMC [pmc.ncbi.nlm.nih.gov]
- 4. revistamedicinamilitara.ro [revistamedicinamilitara.ro]
- 5. Recognizing and preventing artifacts with SPECT and PET imaging | Radiology Key [radiologykey.com]

- 6. Prone Myocardial Perfusion Imaging and Breast Attenuation: A Phantom Study - PubMed [pubmed.ncbi.nlm.nih.gov]
- 7. med.emory.edu [med.emory.edu]
- 8. static1.squarespace.com [static1.squarespace.com]
- 9. m.youtube.com [m.youtube.com]
- 10. Optimizing the Assessment of [99mTc]-SestaMIBI Radiochemical Purity: A Study on Stability in Syringe Storage [journal.iha.org.ir]
- 11. journal.iha.org.ir [journal.iha.org.ir]
- 12. tech.snmjournals.org [tech.snmjournals.org]
- 13. Rapid preparation and quality control method for technetium-99m-2-methoxy isobutyl isonitrile (technetium-99m-sestamibi) - PubMed [pubmed.ncbi.nlm.nih.gov]
- 14. Artifactual reverse distribution pattern in myocardial perfusion SPECT with technetium-99m sestamibi - PubMed [pubmed.ncbi.nlm.nih.gov]
- 15. jnm.snmjournals.org [jnm.snmjournals.org]
- To cite this document: BenchChem. [Technical Support Center: Technetium-99m Sestamibi Myocardial Perfusion Imaging]. BenchChem, [2025]. [Online PDF]. Available at: [https://www.benchchem.com/product/b1142544#artifacts-in-technetium-sestamibi-myocardial-perfusion-imaging]

---

#### Disclaimer & Data Validity:

The information provided in this document is for Research Use Only (RUO) and is strictly not intended for diagnostic or therapeutic procedures. While BenchChem strives to provide accurate protocols, we make no warranties, express or implied, regarding the fitness of this product for every specific experimental setup.

**Technical Support:** The protocols provided are for reference purposes. Unsure if this reagent suits your experiment? [[Contact our Ph.D. Support Team for a compatibility check](#)]

**Need Industrial/Bulk Grade?** [Request Custom Synthesis Quote](#)

# BenchChem

Our mission is to be the trusted global source of essential and advanced chemicals, empowering scientists and researchers to drive progress in science and industry.

## Contact

Address: 3281 E Guasti Rd

Ontario, CA 91761, United States

Phone: (601) 213-4426

Email: [info@benchchem.com](mailto:info@benchchem.com)