

Technical Support Center: Preventing Non-Union in Surgically Treated Distal Fibula Fractures

Author: BenchChem Technical Support Team. **Date:** December 2025

Compound of Interest

Compound Name: SQ 27786

Cat. No.: B1681082

[Get Quote](#)

This technical support center provides troubleshooting guides and frequently asked questions (FAQs) for researchers, scientists, and drug development professionals investigating the prevention of non-union in surgically treated distal fibula fractures.

Troubleshooting Guides

Issue: Persistent Fracture Gap and Lack of Callus Formation Post-Fixation

Question: Our in-vivo model of a surgically fixed distal fibula fracture shows a persistent fracture gap and minimal callus formation on radiographs at 6 weeks post-operation. What are the potential causes and how can we troubleshoot this?

Answer:

This scenario suggests impaired bone healing, potentially leading to a delayed union or non-union. The causes can be multifactorial, involving mechanical and biological aspects.

Potential Causes & Troubleshooting Steps:

- **Inadequate Mechanical Stability:** Excessive motion at the fracture site can disrupt the formation of the initial hematoma and subsequent callus.
 - **Troubleshooting:**

- **Review Surgical Technique:** Ensure the fixation method provides adequate stability for the specific fracture pattern being studied. For instance, in clinical settings, intramedullary nailing of a tibial fracture can sometimes lead to fibular non-union due to micromotion.[\[1\]](#)[\[2\]](#)[\[3\]](#)
- **Biomechanical Testing:** In a preclinical setting, consider performing biomechanical testing on a subset of your experimental models to quantify the stability of the fixation construct.
- **Implant Selection:** For comminuted or complex fractures, a locking plate may provide more robust fixation than a conventional one-third tubular plate.[\[4\]](#)
- **Compromised Biological Environment:** A poor local biological environment can severely hamper bone regeneration.
 - **Troubleshooting:**
 - **Assess Vascularity:** The distal fibula has a more tenuous blood supply compared to the proximal end, which can be a contributing factor to non-union.[\[1\]](#)[\[2\]](#) Atrophic non-unions, the most common type in some studies, are often associated with a disrupted blood supply.[\[2\]](#)[\[5\]](#)[\[6\]](#)
 - **Evaluate Soft Tissue Management:** Extensive soft tissue stripping during the surgical approach can damage the periosteal blood supply, which is crucial for healing. A minimally invasive approach may be beneficial.[\[4\]](#)
 - **Consider Biological Augmentation:** If the experimental model involves a critical-sized defect or a biologically compromised host (e.g., aged or diabetic animal model), the addition of bone grafts or other orthobiologics may be necessary.[\[7\]](#)[\[8\]](#)[\[9\]](#)
- **Systemic Factors:** Underlying systemic conditions can inhibit fracture healing.
 - **Troubleshooting:**
 - **Review Animal Model Health:** Ensure the animals in your study are free from infections or other comorbidities that could affect bone healing.

- Control for Confounding Factors: Factors like smoking have been shown to significantly increase the risk of non-union in clinical studies.[\[5\]](#)[\[6\]](#) If applicable to your model (e.g., exposure to nicotine), this should be a controlled variable.

Frequently Asked Questions (FAQs)

Q1: What are the key risk factors for non-union in surgically treated distal fibula fractures?

A1: Several factors can increase the risk of non-union. These can be broadly categorized into patient-related and fracture-related factors. Key risk factors identified in clinical studies include:

- Fracture Characteristics:
 - Open fractures[\[5\]](#)[\[6\]](#)
 - Danis-Weber type C fractures[\[5\]](#)[\[6\]](#)
 - Presence of a concomitant ipsilateral tibia shaft fracture[\[5\]](#)[\[6\]](#)
 - Fracture comminution and displacement[\[1\]](#)
 - Location in the distal third of the fibula[\[1\]](#)
- Patient-Related Factors:
 - Smoking[\[5\]](#)[\[6\]](#)
 - Diabetes Mellitus (though not always statistically significant in all studies)[\[5\]](#)[\[10\]](#)
 - Male gender (a higher male-to-female ratio has been observed in some studies)[\[1\]](#)

Q2: What is the typical incidence of non-union in distal fibula fractures?

A2: The overall incidence of fibular non-union is reported to be between 0.3% and 5.4%.[\[1\]](#)[\[2\]](#)

The incidence can be higher in specific situations, such as when a concomitant tibial fracture is treated with an intramedullary nail (up to 5.5%).[\[1\]](#)

Q3: Are there specific surgical techniques that can help prevent non-union?

A3: Yes, the surgical approach and fixation method are critical.

- **Stable Fixation:** Open reduction and internal fixation (ORIF) with plates and screws is a common treatment for unstable ankle fractures.[4] The goal is to achieve anatomical reduction and provide stable fixation to allow for primary bone healing.
- **Minimally Invasive Techniques:** Minimally invasive plate osteosynthesis (MIPO) can be considered to preserve the periosteal blood supply.[4]
- **Intramedullary Fixation:** Fibular nailing is another option that utilizes a minimally invasive approach.[4][11]
- **Bone Grafting:** In cases of significant bone loss or in atrophic non-unions, autologous bone grafting is often used to provide an osteoconductive scaffold and osteoinductive growth factors.[7][8][12]

Q4: What is the role of orthobiologics in preventing non-union?

A4: Orthobiologics are used to enhance the biological environment for bone healing, particularly in high-risk fractures or established non-unions.[7][8][9] These include:

- **Bone Grafts:** Autologous bone grafts are considered the "gold standard" as they are osteoinductive, osteoconductive, and osteogenic.[7][8]
- **Bone Morphogenetic Proteins (BMPs):** BMPs are potent osteoinductive growth factors that can stimulate bone formation.[7][9]
- **Platelet-Rich Plasma (PRP):** PRP is a concentration of platelets that release various growth factors to promote healing.[9]
- **Mesenchymal Stem Cells (MSCs):** MSCs have the potential to differentiate into osteoblasts and can be delivered to the fracture site to promote regeneration.[9][13]

Data Presentation

Table 1: Summary of Risk Factors for Non-Union in Distal Fibula Fractures

Risk Factor	Associated Finding	Statistical Significance (p-value)	Reference
Fracture Characteristics			
Open Fracture	Significantly associated with non-union	p = 0.011	[5][6]
Danis-Weber Type C	Significantly associated with non-union	p = 0.023	[5][6]
Concomitant Tibia Shaft Fracture	Significantly associated with non-union	p = 0.015	[5][6]
Fracture Location	Distal third is the most common site (86.5%)	-	[1]
Patient-Related Factors			
Smoking	Significantly associated with non-union	p = 0.023	[5][6]
Diabetes Mellitus	Not statistically significant in one study	-	[5][6]
Gender	Male to female ratio of 2.9:1 in some reports	-	[1]

Table 2: Incidence of Fibular Non-Union in Different Clinical Scenarios

Clinical Scenario	Incidence of Non-Union	Reference
Overall Incidence	0.3% to 5.4%	[1][2]
With Concomitant Tibial Fracture (Intramedullary Nail Fixation)	5.5%	[1]
With Concomitant Tibial Fracture (Plate Fixation)	4.14%	[1]
Ankle Fractures Involving Medial Malleolus	0.7%	[1]
Ankle Fractures Not Involving Medial Malleolus	0.1%	[1]

Experimental Protocols

Protocol 1: Creation of a Critical-Sized Defect Model in the Rat Fibula to Study Non-Union

Objective: To create a standardized and reproducible model of atrophic non-union in the rat fibula for testing novel therapeutic interventions.

Methodology:

- **Animal Model:** Use skeletally mature male Sprague-Dawley rats (350-400g).
- **Anesthesia and Analgesia:** Anesthetize the animals using isoflurane inhalation. Administer pre-operative and post-operative analgesia (e.g., buprenorphine) as per institutional guidelines.
- **Surgical Procedure:**
 - Place the rat in a lateral decubitus position and shave and sterilize the surgical site on the hindlimb.
 - Make a longitudinal incision over the lateral aspect of the lower leg.

- Carefully dissect through the muscle layers to expose the mid-diaphysis of the fibula, taking care to minimize soft tissue stripping to preserve the periosteal blood supply.
- Create a 5mm segmental defect in the mid-diaphysis of the fibula using a Gigli saw or a high-speed burr under constant saline irrigation. This defect size is generally considered critical in the rat fibula.
- Remove the bone segment and any debris from the site.
- To prevent healing from the surrounding soft tissues, a silastic membrane can be placed around the defect.
- Close the muscle layers and skin with sutures.
- Post-Operative Care:
 - Monitor the animals for signs of pain or infection.
 - Allow for unrestricted weight-bearing as the tibia provides primary support.
- Outcome Assessment:
 - Radiographic Analysis: Perform weekly or bi-weekly X-rays to assess for callus formation and bridging of the defect.
 - Micro-CT Analysis: At the study endpoint, harvest the fibulae and perform micro-CT analysis to quantify bone volume, trabecular thickness, and other morphometric parameters.
 - Histological Analysis: Decalcify the bone specimens and perform histological staining (e.g., Hematoxylin and Eosin, Safranin O/Fast Green) to evaluate tissue composition within the defect site.
 - Biomechanical Testing: Perform three-point or four-point bending tests on the harvested fibulae to determine the mechanical properties of the healed or non-healed bone.

Mandatory Visualizations



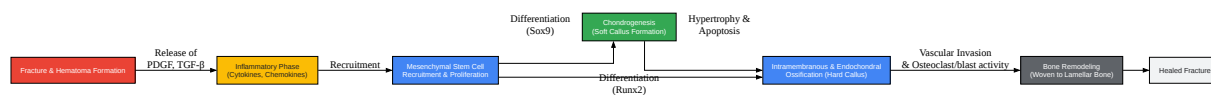

[Click to download full resolution via product page](#)

Caption: Simplified signaling pathway of normal fracture healing.



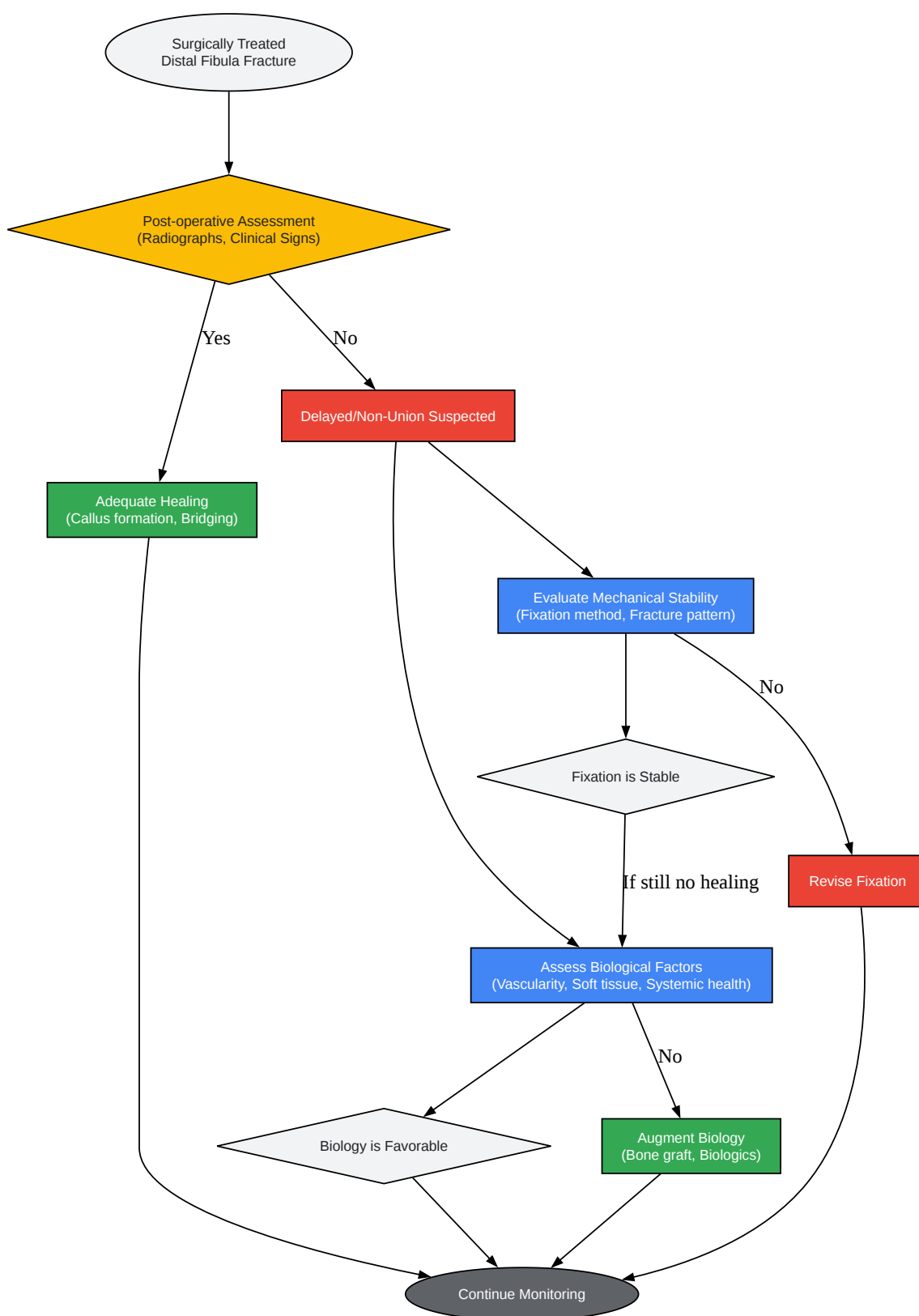

[Click to download full resolution via product page](#)

Caption: Troubleshooting workflow for suspected distal fibula non-union.

Need Custom Synthesis?

BenchChem offers custom synthesis for rare earth carbides and specific isotopic labeling.

Email: info@benchchem.com or [Request Quote Online](#).

References

- 1. Nonunion of fibula: a systematic review - PMC [pmc.ncbi.nlm.nih.gov]
- 2. researchgate.net [researchgate.net]
- 3. Nonunion of fibula: a systematic review - PubMed [pubmed.ncbi.nlm.nih.gov]
- 4. Fibula fractures management - PMC [pmc.ncbi.nlm.nih.gov]
- 5. KoreaMed Synapse [synapse.koreamed.org]
- 6. The Risk Factors Associated with Nonunion after Surgical Treatment for Distal Fibular Fractures [jkfas.org]
- 7. Recent biological trends in management of fracture non-union - PMC [pmc.ncbi.nlm.nih.gov]
- 8. researchgate.net [researchgate.net]
- 9. Orthobiologics in delayed union and non-union of adult long bones fractures: A systematic review - PMC [pmc.ncbi.nlm.nih.gov]
- 10. researchgate.net [researchgate.net]
- 11. youtube.com [youtube.com]
- 12. Fibular nonunion after closed rotational ankle fracture - PubMed [pubmed.ncbi.nlm.nih.gov]
- 13. Revolutionizing Nonunion Treatment: The Expanding Role of Local Biological Therapies | Published in Orthopedic Reviews [orthopedicreviews.openmedicalpublishing.org]
- To cite this document: BenchChem. [Technical Support Center: Preventing Non-Union in Surgically Treated Distal Fibula Fractures]. BenchChem, [2025]. [Online PDF]. Available at: [https://www.benchchem.com/product/b1681082#preventing-non-union-in-surgically-treated-distal-fibula-fractures]

Disclaimer & Data Validity:

The information provided in this document is for Research Use Only (RUO) and is strictly not intended for diagnostic or therapeutic procedures. While BenchChem strives to provide accurate protocols, we make no warranties, express or implied, regarding the fitness of this product for every specific experimental setup.

Technical Support: The protocols provided are for reference purposes. Unsure if this reagent suits your experiment? [[Contact our Ph.D. Support Team for a compatibility check](#)]

Need Industrial/Bulk Grade? [Request Custom Synthesis Quote](#)

BenchChem

Our mission is to be the trusted global source of essential and advanced chemicals, empowering scientists and researchers to drive progress in science and industry.

Contact

Address: 3281 E Guasti Rd
Ontario, CA 91761, United States
Phone: (601) 213-4426
Email: info@benchchem.com