

Technical Support Center: Osteonecrosis Secondary to Arsenical Paste Leakage

Author: BenchChem Technical Support Team. **Date:** December 2025

Compound of Interest

Compound Name: *Caustinerf*

Cat. No.: *B024732*

[Get Quote](#)

This document provides a comprehensive overview of osteonecrosis of the jaw (ONJ) resulting from the leakage of arsenical pastes, a material formerly used for dental pulp devitalization. The information is compiled from clinical case studies and is intended for researchers, scientists, and drug development professionals.

Frequently Asked Questions (FAQs)

Q1: What is arsenical paste-induced osteonecrosis?

Arsenical paste-induced osteonecrosis is a severe condition characterized by the death of bone tissue in the jaw (osteonecrosis) following the unintended leakage of arsenic-containing compounds from a tooth's pulp chamber.^[1] These pastes, containing agents like arsenic trioxide, were historically used in endodontics to necrotize dental pulp tissue.^[2] However, due to their high cytotoxicity, leakage into the surrounding periodontal tissues and alveolar bone can cause extensive and severe necrosis.^{[2][3]} The use of arsenical pastes is now considered outdated and hazardous in modern dental practice.^{[1][4]}

Q2: What are the typical clinical and radiographic signs of this condition?

Patients typically present with symptoms ranging from intense, persistent pain and gingival bleeding to visible white or grayish patches on the gums, indicating necrotic tissue.^{[3][5]} Clinical examination often reveals exposed, dead-looking alveolar bone and, in some cases,

purulent discharge or the formation of an oroantral fistula (an opening between the mouth and the maxillary sinus).[6][7]

Radiographically, the condition is characterized by an extensive, ill-defined radiolucency in the bone surrounding the affected tooth, which indicates bone destruction.[2] A sequestrum, which is a piece of dead bone that has become separated from the healthy bone, may also be visible as a radiopaque mass within the radiolucent area.[5]

Q3: What is the underlying pathophysiology of arsenic-induced bone necrosis?

Arsenic is a potent cytotoxic agent that induces tissue damage through multiple mechanisms. Its toxicity stems from its ability to cause severe oxidative stress.[8] Arsenic can also inactivate endothelial nitric oxide synthase, which leads to a reduction in the production and bioavailability of nitric oxide, a critical molecule for maintaining blood vessel dilation and blood flow.[8] This disruption in vascular supply contributes significantly to the ischemic necrosis (death of tissue due to lack of blood supply) of both soft tissue and bone. The direct cytotoxic effect on bone cells (osteocytes) and the compromised blood flow create a localized area of non-vital bone, which is susceptible to infection and sequestration.[2][7]

Troubleshooting Guides & Methodologies

Issue: How is a definitive diagnosis of arsenic-induced osteonecrosis established?

A diagnosis is typically established through a combination of patient history, clinical examination, radiographic imaging, and histological analysis of tissue samples.

1. Patient History and Clinical Examination:

- History: A key diagnostic indicator is a recent history of endodontic treatment where a pulp-devitalizing agent was used, followed by the onset of severe pain.[5]
- Clinical Findings: Look for signs such as gingival necrosis, exposed alveolar bone, suppuration, and high tooth mobility.[6]

2. Radiographic Examination:

- Panoramic Radiography: Provides a broad view of the jaws and can reveal extensive radiolucent areas indicative of bone loss.[2]
- Computed Tomography (CT): CT scans offer a more detailed, three-dimensional view of the lesion, allowing for accurate assessment of the extent of bone destruction and sequestrum formation, which is crucial for surgical planning.[9]

3. Histological Analysis:

- Purpose: To confirm bone necrosis and rule out other pathologies.
- Procedure: A bone biopsy is taken from the affected site during surgical exploration. The tissue is then processed for histological examination.

Experimental Protocols

Protocol 1: Histological Analysis of Necrotic Bone Tissue

This protocol describes the methodology for preparing and analyzing bone tissue to confirm a diagnosis of osteonecrosis.

- Sample Collection & Fixation:
 - Surgically excise the bone sequestrum and any associated granulation tissue.
 - Immediately fix the tissue sample in 10% neutral buffered formalin for 24-48 hours.
- Decalcification (if required):
 - For analysis of cellular detail in bone, samples are decalcified after fixation using a solution like 10% ethylenediaminetetraacetic acid (EDTA) or formic acid. This process can take several days to weeks, depending on the size of the sample.
 - Note: For analysis of undecalcified bone to observe mineralization patterns, samples are embedded in resin (e.g., methyl methacrylate) and sectioned with a specialized microtome.

- Processing and Embedding:
 - Dehydrate the decalcified sample through a graded series of ethanol solutions.
 - Clear the tissue with xylene.
 - Infiltrate and embed the tissue in paraffin wax to form a solid block.
- Sectioning and Staining:
 - Cut thin sections (4-5 micrometers) from the paraffin block using a microtome.
 - Mount the sections on glass slides.
 - Perform staining procedures:
 - Hematoxylin and Eosin (H&E) Staining: This is the standard stain for observing tissue morphology. In osteonecrosis, H&E staining will reveal features like empty osteocytic lacunae (spaces where bone cells used to be) and necrotic bone marrow residue.[\[6\]](#)
 - Periodic Acid-Schiff (PAS) and Grocott's Methenamine Silver (GMS) Staining: These special stains are used to detect the presence of secondary fungal infections, which can colonize the necrotic bone.[\[6\]](#) PAS and GMS will highlight fungal filaments and spores.[\[6\]](#)
- Microscopic Examination:
 - Examine the stained slides under a light microscope.
 - Expected Findings: Confirmation of osteonecrosis includes the presence of non-vital bone characterized by the absence of osteocytes in the lacunae, inflammatory cell infiltrate, and often, bacterial or fungal colonies on the surface of the sequestrum.[\[6\]](#)[\[10\]](#)

Data Presentation

Table 1: Summary of Selected Case Studies on Arsenical Paste-Induced Osteonecrosis

Case Reference	Patient Demographics	Tooth Involved	Key Clinical Findings	Treatment Protocol	Outcome
Yavuz et al. 2008[2]	49-year-old female	Mandibular left first molar (#36)	Intense pain post-treatment, tissue necrosis, alveolitis in extraction socket.	Surgical exploration, sequestrectomy, and primary closure.	Satisfactory bone healing at 10-month follow-up.[5]
Özmeriç et al. 2002[11]	Adolescent female	Not specified	Severe alveolar bone necrosis from paste leakage into the periodontium.	Root canal treatment, root amputation, and restoration with a crown.	Tooth was symptomless and functional at one-year follow-up.[11]
Shen et al. 2013[3]	54-year-old female	Mandibular left second molar (#37)	Painful white patch on the gingiva, necrotic soft tissue.	Debridement of necrotic soft tissue, saline irrigation, later sequestrectomy and decortication.	Complete healing of supporting tissues after 4 weeks.[3]
Shen et al. 2013[3]	30-year-old female	Maxillary right first bicuspid (#14)	Severe pain and continuous gingival bleeding.	Debridement of necrotic tissue.	Gingival tissue completely healed after 7 weeks.[3]

Mrad et al. 2021 ^[6]	Not specified	Mandibular right first molar (#46)	Crater-like lesion, exposed alveolar bone, tooth mobility.	Tooth extraction, sequestrecto my, debridement of granulation tissue.	Normal bone healing observed at 6-month follow-up. ^[6]
------------------------------------	---------------	--	---	---	---

Visualizations

Signaling Pathway and Workflow Diagrams



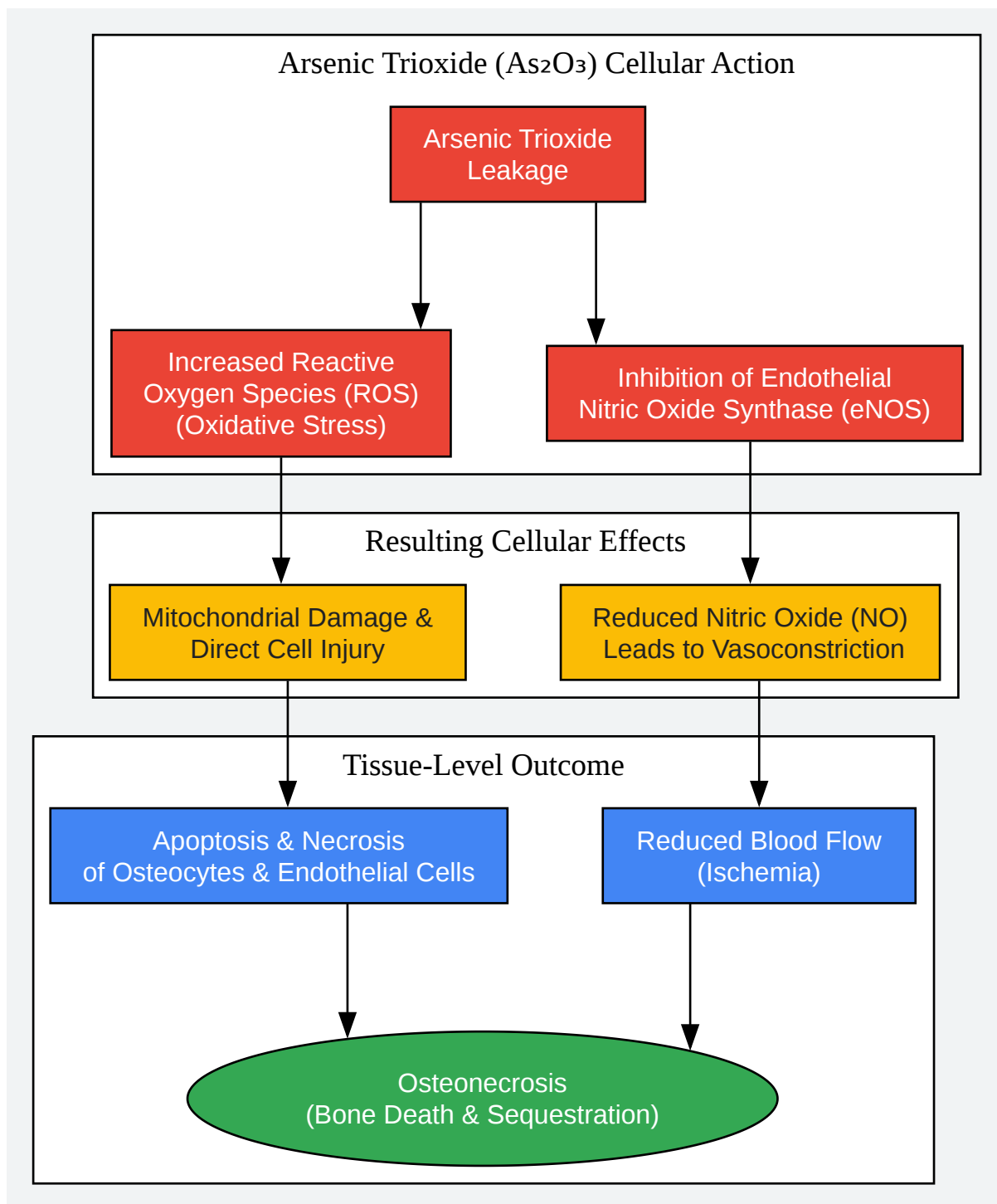

[Click to download full resolution via product page](#)

Caption: Pathophysiological pathway of arsenic-induced osteonecrosis.



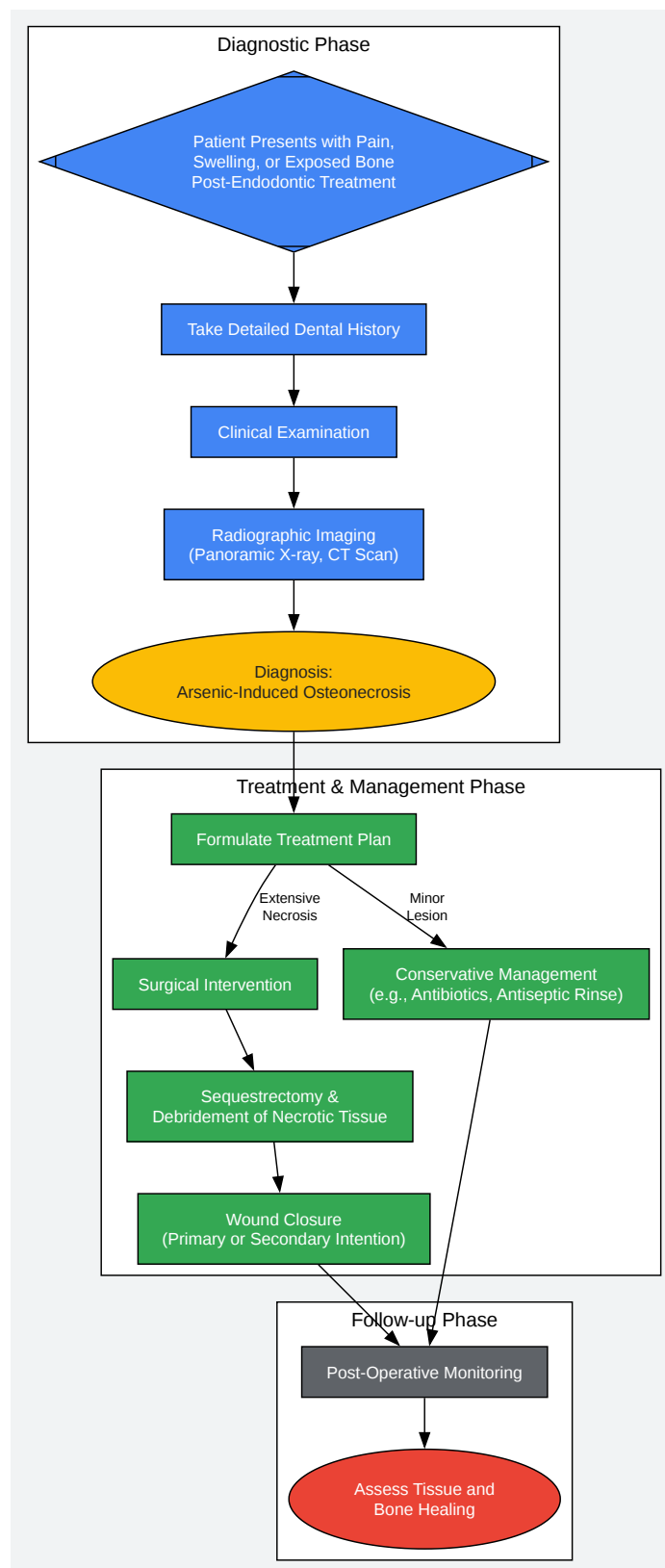

[Click to download full resolution via product page](#)

Caption: Clinical workflow for diagnosis and management of ONJ.

Need Custom Synthesis?

BenchChem offers custom synthesis for rare earth carbides and specific isotopic labeling.

Email: info@benchchem.com or [Request Quote Online](#).

References

- 1. Tissue necrosis after using an arsenical endodontic preparation: a case report - PubMed [pubmed.ncbi.nlm.nih.gov]
- 2. 43.230.198.52 [43.230.198.52]
- 3. Gingival and localized alveolar bone necrosis related to the use of arsenic trioxide paste--two case reports - PubMed [pubmed.ncbi.nlm.nih.gov]
- 4. Arsenical necrosis of the jaws - PubMed [pubmed.ncbi.nlm.nih.gov]
- 5. scribd.com [scribd.com]
- 6. Arsenic Trioxide-Induced Mandibular Osteomyelitis Associated with Mycotic Infestation: A Case Report - PMC [pmc.ncbi.nlm.nih.gov]
- 7. researchgate.net [researchgate.net]
- 8. emedicine.medscape.com [emedicine.medscape.com]
- 9. mdpi.com [mdpi.com]
- 10. boa.unimib.it [boa.unimib.it]
- 11. Localized alveolar bone necrosis following the use of an arsenical paste: a case report - PubMed [pubmed.ncbi.nlm.nih.gov]
- To cite this document: BenchChem. [Technical Support Center: Osteonecrosis Secondary to Arsenical Paste Leakage]. BenchChem, [2025]. [Online PDF]. Available at: [https://www.benchchem.com/product/b024732#case-studies-of-osteonecrosis-secondary-to-arsenical-paste-leakage]

Disclaimer & Data Validity:

The information provided in this document is for Research Use Only (RUO) and is strictly not intended for diagnostic or therapeutic procedures. While BenchChem strives to provide accurate protocols, we make no warranties, express or implied, regarding the fitness of this product for every specific experimental setup.

Technical Support: The protocols provided are for reference purposes. Unsure if this reagent suits your experiment? [[Contact our Ph.D. Support Team for a compatibility check](#)]

Need Industrial/Bulk Grade? [Request Custom Synthesis Quote](#)

BenchChem

Our mission is to be the trusted global source of essential and advanced chemicals, empowering scientists and researchers to drive progress in science and industry.

Contact

Address: 3281 E Guasti Rd
Ontario, CA 91761, United States
Phone: (601) 213-4426
Email: info@benchchem.com