

Technical Support Center: Optimizing Gallbladder Visualization with Tc-99m Disofenin

Author: BenchChem Technical Support Team. **Date:** December 2025

Compound of Interest

Compound Name: *Disofenin*

Cat. No.: *B014549*

[Get Quote](#)

This technical support center provides researchers, scientists, and drug development professionals with comprehensive troubleshooting guides and frequently asked questions (FAQs) for improving gallbladder visualization during hepatobiliary scintigraphy using Technetium-99m **Disofenin**.

Troubleshooting Guide

This section addresses specific issues that may arise during experimental procedures, leading to poor or non-visualization of the gallbladder.

Issue: Non-visualization of the gallbladder within 60 minutes of Tc-99m **Disofenin** injection.

This is a common issue that can arise from several factors, including physiological conditions of the subject and procedural oversights. The following steps provide a logical workflow to diagnose the cause and implement a solution.



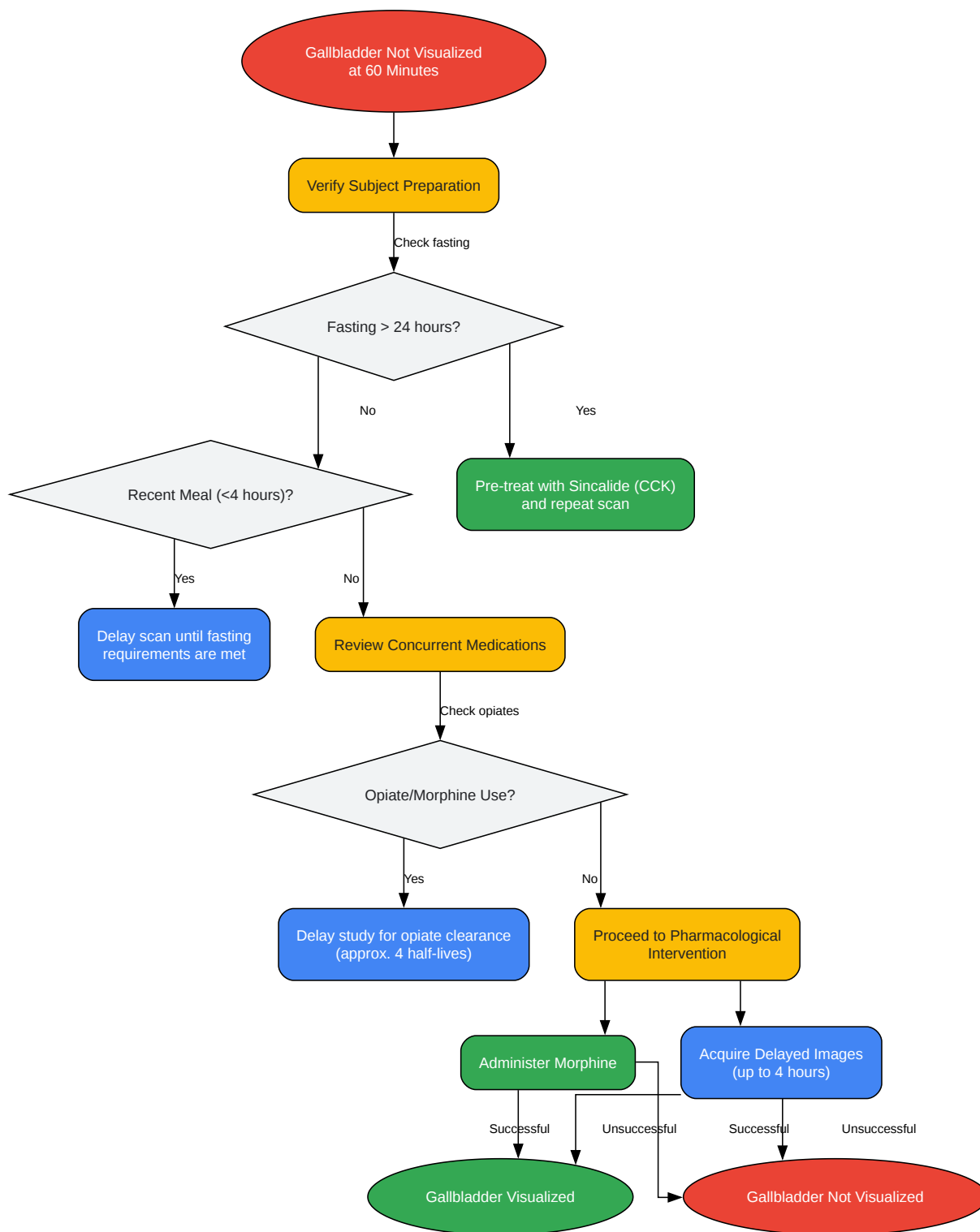

[Click to download full resolution via product page](#)

Caption: Troubleshooting workflow for gallbladder non-visualization.

Issue: Suspected false-positive non-visualization of the gallbladder.

A false-positive result, where the gallbladder is not visualized despite a patent cystic duct, can be caused by various physiological states.

Potential Cause	Recommended Action
Prolonged Fasting (> 24 hours)	Pre-treat with sincalide (cholecystokinin, CCK) to empty the gallbladder of viscous bile.[1][2]
Recent Food Intake (< 4 hours)	Delay the study to ensure the subject has been fasting for at least 4 hours.[3]
Severe Liver Disease	Delayed imaging up to 24 hours may be necessary due to altered tracer pharmacokinetics.[4][5]
Total Parenteral Nutrition (TPN)	Similar to prolonged fasting, pre-treatment with sincalide is recommended.[2][4]
Severe Concurrent Illness	Be aware that severe illness can reduce the specificity of the test; consider findings in the full clinical context.[5]
Pancreatitis	Transient non-visualization can occur in acute pancreatitis; a repeat examination after the acute episode may show normal filling.[6]

Frequently Asked Questions (FAQs)

Q1: What is the appropriate patient preparation for a Tc-99m **Disofenin** study to ensure gallbladder visualization?

A1: Proper subject preparation is critical. The subject should be fasting for a minimum of 4 to 6 hours but not more than 24 hours before the administration of Tc-99m **Disofenin**. [1] This ensures the gallbladder is not stimulated to contract and empty by a recent meal, yet not so full of viscous bile from prolonged fasting that it prevents the entry of the radiotracer. [1][4] Opiate-based medications should be withheld for at least 6 hours, as they can cause spasm of the

sphincter of Oddi and prevent tracer entry into the small intestine, indirectly affecting gallbladder filling.[1]

Q2: What is the role of sincalide (CCK) in improving gallbladder visualization?

A2: Sincalide, a synthetic form of cholecystikinin (CCK), is used in two primary scenarios:

- Pre-treatment: For subjects who have been fasting for more than 24 hours, the gallbladder may be filled with thick, sludgy bile that can prevent the entry of the radiotracer, leading to a false-positive result.[1][2] Administering a low dose of sincalide before the Tc-99m **Disofenin** injection stimulates the gallbladder to empty this viscous bile, allowing for subsequent filling with the radiotracer-laden bile.[1]
- Gallbladder Ejection Fraction (GBEF) Measurement: After the gallbladder is visualized with Tc-99m **Disofenin**, sincalide can be administered to induce gallbladder contraction.[7] By measuring the amount of radioactivity in the gallbladder before and after sincalide administration, the GBEF can be calculated to assess gallbladder function.[7][8]

Q3: When and how should morphine be used to enhance gallbladder visualization?

A3: Morphine augmentation is an expeditious option when the gallbladder is not visualized within 60 minutes of radiotracer injection, and there is evidence of tracer activity in the small bowel (indicating a patent common bile duct).[1][3] Morphine causes a mild spasm of the sphincter of Oddi, which increases pressure within the common bile duct.[1][9] This pressure gradient facilitates the flow of bile, and thus the radiotracer, into the gallbladder if the cystic duct is patent.[1] This technique can significantly shorten the study time compared to delayed imaging.[1][10]

Q4: What are the advantages of morphine augmentation over delayed imaging?

A4: The primary advantage of morphine augmentation is the significant reduction in study time, allowing for a diagnosis in approximately 90 minutes versus 3 to 4 hours with delayed imaging.[1] Studies have shown that morphine augmentation has a higher specificity and positive predictive value for acute cholecystitis compared to delayed imaging.[10]

Quantitative Comparison of Morphine Augmentation vs. Delayed Imaging

Parameter	Morphine Augmentation	Delayed Imaging
Time to Diagnosis	~90 minutes	3 - 4 hours
Sensitivity	~96%	Slightly higher than morphine
Specificity	~90%	Significantly lower than morphine
Positive Predictive Value	Higher than delayed imaging	Lower than morphine
Negative Predictive Value	Slightly lower than delayed imaging	Higher than morphine

Data compiled from multiple sources indicating trends in performance.[\[1\]](#)[\[10\]](#)

Experimental Protocols

Protocol 1: Standard Tc-99m **Disofenin** Hepatobiliary Imaging

- Subject Preparation:
 - Confirm the subject has been fasting for 4-6 hours.[\[1\]](#)
 - Verify that no opiate medications have been taken for at least 6 hours prior to the study.[\[1\]](#)
- Radiopharmaceutical Administration:
 - Administer 111–185 MBq (3–5 mCi) of Tc-99m **Disofenin** intravenously.[\[11\]](#) The precise structure of the stannous technetium-**disofenin** complex is unknown.[\[3\]](#)
- Image Acquisition:
 - Position the subject supine under a large field-of-view gamma camera equipped with a low-energy, all-purpose, or high-resolution collimator.[\[8\]](#)[\[11\]](#)
 - Begin dynamic image acquisition immediately at 1 minute per frame for 60 minutes.[\[12\]](#)
- Image Analysis:

- Monitor for visualization of the liver, common bile duct, gallbladder, and small intestine.
- Normal visualization of the gallbladder occurs within 60 minutes.[\[4\]](#)

Protocol 2: Sincalide Pre-treatment for Prolonged Fasting

- Subject Identification: Identify subjects who have been fasting for more than 24 hours or are on total parenteral nutrition.[\[1\]](#)[\[2\]](#)
- Sincalide Administration:
 - Administer 0.02 µg/kg of sincalide intravenously.
 - The infusion duration can vary, with some protocols suggesting a slow infusion over 30 to 60 minutes to minimize side effects.[\[7\]](#)
- Waiting Period: Wait for at least 30 minutes after the completion of the sincalide infusion before injecting the radiopharmaceutical to allow for gallbladder relaxation.[\[1\]](#)[\[13\]](#)
- Proceed with Standard Protocol: Continue with the standard Tc-99m **Disofenin** imaging protocol as described above.



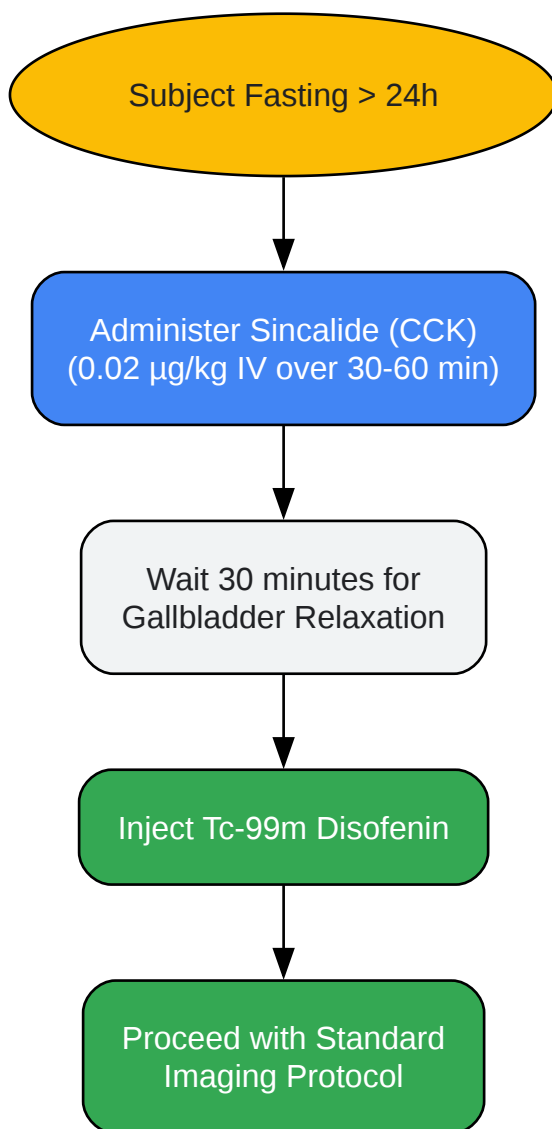

[Click to download full resolution via product page](#)

Caption: Sincalide pre-treatment workflow.

Protocol 3: Morphine Augmentation for Non-Visualization

- Condition for Use: This protocol is initiated if the gallbladder is not visualized at 60 minutes post-injection, but radiotracer is visible in the small bowel.[1][3]
- Morphine Administration:
 - Administer 0.04 mg/kg of morphine sulfate intravenously over 2 to 3 minutes.[2][9]

- Image Acquisition:
 - Continue imaging for an additional 30 minutes post-morphine administration.[1][11]
- Image Analysis:
 - Visualization of the gallbladder within 30 minutes of morphine administration indicates a patent cystic duct.[1]
 - Persistent non-visualization is highly suggestive of acute cholecystitis.[1][11]

Signaling Pathway for Morphine Augmentation



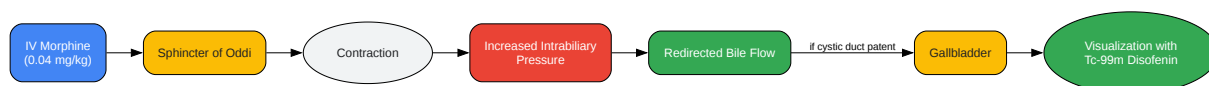

[Click to download full resolution via product page](#)

Caption: Mechanism of morphine-augmented cholescintigraphy.

Need Custom Synthesis?

BenchChem offers custom synthesis for rare earth carbides and specific isotopic labeling.

Email: info@benchchem.com or [Request Quote Online](#).

References

- 1. Hepatobiliary Scintigraphy - StatPearls - NCBI Bookshelf [ncbi.nlm.nih.gov]
- 2. tech.snmjournals.org [tech.snmjournals.org]
- 3. drugs.com [drugs.com]
- 4. Untitled Document [meddean.luc.edu]
- 5. jnm.snmjournals.org [jnm.snmjournals.org]

- 6. Transient nonvisualization of the gallbladder by Tc-99m HIDA cholescintigraphy in acute pancreatitis: concise communication - PubMed [pubmed.ncbi.nlm.nih.gov]
- 7. jnm.snmjournals.org [jnm.snmjournals.org]
- 8. jnm.snmjournals.org [jnm.snmjournals.org]
- 9. droracle.ai [droracle.ai]
- 10. Cholescintigraphy in the diagnosis of acute cholecystitis: morphine augmentation is superior to delayed imaging - PubMed [pubmed.ncbi.nlm.nih.gov]
- 11. tech.snmjournals.org [tech.snmjournals.org]
- 12. Hida with EF Scan – SPHP Radiology Protocols [temiprotocols.org]
- 13. auntminnie.com [auntminnie.com]
- To cite this document: BenchChem. [Technical Support Center: Optimizing Gallbladder Visualization with Tc-99m Disofenin]. BenchChem, [2025]. [Online PDF]. Available at: [https://www.benchchem.com/product/b014549#techniques-for-improving-gallbladder-visualization-with-tc-99m-disofenin]

Disclaimer & Data Validity:

The information provided in this document is for Research Use Only (RUO) and is strictly not intended for diagnostic or therapeutic procedures. While BenchChem strives to provide accurate protocols, we make no warranties, express or implied, regarding the fitness of this product for every specific experimental setup.

Technical Support: The protocols provided are for reference purposes. Unsure if this reagent suits your experiment? [[Contact our Ph.D. Support Team for a compatibility check](#)]

Need Industrial/Bulk Grade? [Request Custom Synthesis Quote](#)

BenchChem

Our mission is to be the trusted global source of essential and advanced chemicals, empowering scientists and researchers to drive progress in science and industry.

Contact

Address: 3281 E Guasti Rd

Ontario, CA 91761, United States

Phone: (601) 213-4426

Email: info@benchchem.com

