

Technical Support Center: Optimizing Biopsy Procedures for Barrett's Metaplasia Diagnosis

Author: BenchChem Technical Support Team. **Date:** December 2025

Compound of Interest

Compound Name: ASN03576800

Cat. No.: B1663382

[Get Quote](#)

This technical support center provides troubleshooting guides and frequently asked questions (FAQs) to assist researchers, scientists, and drug development professionals in optimizing biopsy procedures for the diagnosis of Barrett's metaplasia.

Troubleshooting Guides

This section addresses specific issues that may arise during experimental procedures involving Barrett's metaplasia biopsies.

Issue Encountered	Potential Cause	Recommended Solution
Inconclusive diagnosis of intestinal metaplasia.	Insufficient tissue sample.	Ensure adherence to the Seattle protocol (four-quadrant biopsies every 1-2 cm). For targeted biopsies, utilize advanced imaging techniques like narrow-band imaging to identify suspicious areas.[1][2] Consider using larger biopsy forceps to obtain more substantial tissue samples.[3][4]
Improper specimen orientation.	Orient the biopsy specimen with the mucosal surface facing upwards on a sterile, non-soluble paper before fixation. This ensures proper embedding and sectioning for accurate histopathological assessment.[5]	
Presence of inflammation obscuring cellular morphology.	If significant inflammation (esophagitis) is present, consider a course of proton pump inhibitor (PPI) therapy to reduce inflammation before performing a repeat endoscopy with biopsies.[6]	
High inter-observer variability in dysplasia grading.	Subjective nature of histological assessment.	For diagnoses of low-grade dysplasia, it is recommended to have the slides reviewed by a second, expert gastrointestinal pathologist to confirm the diagnosis due to significant inter- and intra-observer variability.[6][7][8]

Regenerative changes mimicking dysplasia.	Active inflammation can induce regenerative cellular changes that are difficult to distinguish from true dysplasia. [9] Ensure biopsies are taken from non-inflamed areas or after anti-inflammatory treatment.	
Failure to detect dysplasia or early neoplasia.	Sampling error with random biopsies.	The standard Seattle protocol only samples a small fraction of the Barrett's segment. [2] Supplement random biopsies with targeted biopsies of any visible mucosal abnormalities identified, preferably with the aid of advanced imaging techniques. [1] [10] [11]
"Buried" metaplasia under neo-squamous epithelium after ablation.	After endoscopic ablation therapies, it is crucial to obtain biopsies from just distal to the neo-squamocolumnar junction to detect any subsquamous intestinal metaplasia. [6] [12]	
Overdiagnosis of Barrett's Esophagus.	Misinterpretation of the gastroesophageal junction (GEJ).	Biopsies should not be performed on a normal-appearing Z-line or one with less than 1 cm of irregularity to avoid misdiagnosing intestinal metaplasia of the gastric cardia as Barrett's esophagus. [13] [14] The Prague classification should be used to document the extent of the metaplastic segment. [10] [15]

Frequently Asked Questions (FAQs)

1. What is the current gold standard for obtaining biopsy specimens in Barrett's esophagus surveillance?

The current standard of care is the Seattle protocol, which involves taking four-quadrant biopsies at 2 cm intervals along the length of the Barrett's segment.[\[1\]](#)[\[16\]](#) For patients with known or suspected dysplasia, the interval is reduced to every 1 cm.[\[1\]](#)[\[16\]](#) This systematic approach is designed to mitigate the risk of missing focal areas of dysplasia.[\[17\]](#)

2. How can advanced imaging techniques improve the diagnostic yield of biopsies?

Advanced imaging techniques, such as dye-based chromoendoscopy (e.g., with acetic acid or methylene blue) and virtual chromoendoscopy (e.g., Narrow Band Imaging - NBI), enhance the visualization of the mucosal and vascular patterns of the esophageal lining.[\[11\]](#)[\[18\]](#) These techniques help in identifying suspicious areas that may harbor dysplasia or early cancer, allowing for more targeted biopsies and potentially increasing the diagnostic yield compared to random biopsies alone.[\[12\]](#)[\[19\]](#) Studies have shown that these technologies can increase the detection of dysplasia and neoplasia.[\[19\]](#)

3. What are the key molecular markers that can aid in the risk stratification of Barrett's metaplasia?

Several molecular markers are under investigation to improve risk stratification. Immunohistochemical analysis of p53 protein is one of the most well-studied. Aberrant p53 expression (overexpression or complete loss) in biopsy samples is associated with a higher risk of progression to high-grade dysplasia and esophageal adenocarcinoma.[\[20\]](#)[\[21\]](#) Other promising markers include those related to DNA methylation patterns (e.g., NELL1, TBC1D30, USP44) and the expression of proteins like TFF3 and MUC2.[\[22\]](#)[\[23\]](#)[\[24\]](#)

4. What is the appropriate procedure for handling and processing biopsy specimens?

Proper handling is crucial for accurate diagnosis. Each biopsy should be placed in a separate, clearly labeled container indicating the precise location from which it was taken.[\[5\]](#) For optimal orientation, the specimen should be placed mucosal-side-up on a piece of non-soluble paper before being placed in 10% buffered formalin.[\[5\]](#) This ensures the pathologist can accurately assess the tissue architecture.

5. What are the recommended surveillance intervals for patients with Barrett's esophagus?

Surveillance intervals depend on the grade of dysplasia found in the biopsies:

- No dysplasia: Follow-up endoscopy every 3 to 5 years.[8]
- Indefinite for dysplasia: Repeat endoscopy after 3-6 months of optimized acid-suppressive medication. If still indefinite, a 12-month surveillance interval is recommended.[14]
- Low-grade dysplasia: Endoscopic surveillance every 6-12 months is an option, though endoscopic therapy is often preferred.[8][25]
- High-grade dysplasia: Endoscopic therapy is the standard of care.[8] Following therapy, surveillance is performed every 3 months for the first year, every 6 months for the second year, and annually thereafter.[1][16]

Experimental Protocols

Protocol 1: Standard Biopsy Collection (Seattle Protocol)

- Preparation: Ensure the patient has undergone adequate fasting. During the endoscopy, carefully clean the esophageal mucosa with water to remove any mucus or debris that may obscure visualization.[10][18]
- Identification of Landmarks: Document the locations of the diaphragmatic hiatus, the gastroesophageal junction (top of the gastric folds), and the squamocolumnar junction (Z-line). Use the Prague classification (circumferential and maximal length) to describe the extent of the Barrett's segment.[10][14][15]
- Biopsy Sampling (No Dysplasia): Using standard biopsy forceps, obtain four-quadrant biopsies at 2 cm intervals throughout the entire length of the Barrett's segment.[14]
- Biopsy Sampling (Known/Suspected Dysplasia): Obtain four-quadrant biopsies at 1 cm intervals.[1][16]
- Targeted Biopsies: Any visible abnormalities such as nodules, ulcers, or irregular mucosa should be biopsied separately or completely removed via endoscopic mucosal resection (EMR).[1]

- Specimen Handling: Place biopsies from each level and any targeted lesions into separate, clearly labeled containers with 10% buffered formalin.[\[5\]](#)

Protocol 2: Immunohistochemistry for p53

- Sectioning: Obtain 4- μ m thick sections from formalin-fixed, paraffin-embedded (FFPE) biopsy tissue blocks.
- Deparaffinization and Rehydration: Deparaffinize the slides in xylene and rehydrate through a graded series of ethanol solutions to water.
- Antigen Retrieval: Perform heat-induced epitope retrieval using a citrate buffer (pH 6.0) in a pressure cooker or water bath.
- Peroxidase Block: Incubate the slides with a hydrogen peroxide solution to block endogenous peroxidase activity.
- Primary Antibody Incubation: Incubate the slides with a primary antibody against p53 (e.g., clone DO-7) at an appropriate dilution overnight at 4°C.
- Secondary Antibody and Detection: Use a polymer-based detection system with a secondary antibody conjugated to horseradish peroxidase (HRP). Visualize with a chromogen such as diaminobenzidine (DAB).
- Counterstaining: Counterstain the slides with hematoxylin.
- Dehydration and Mounting: Dehydrate the slides through graded ethanol and xylene, and mount with a permanent mounting medium.
- Interpretation: Analyze the staining pattern. Overexpression (strong nuclear staining in >10% of epithelial cells) or complete absence of staining (in the presence of positive internal controls) is considered aberrant.

Visualizations



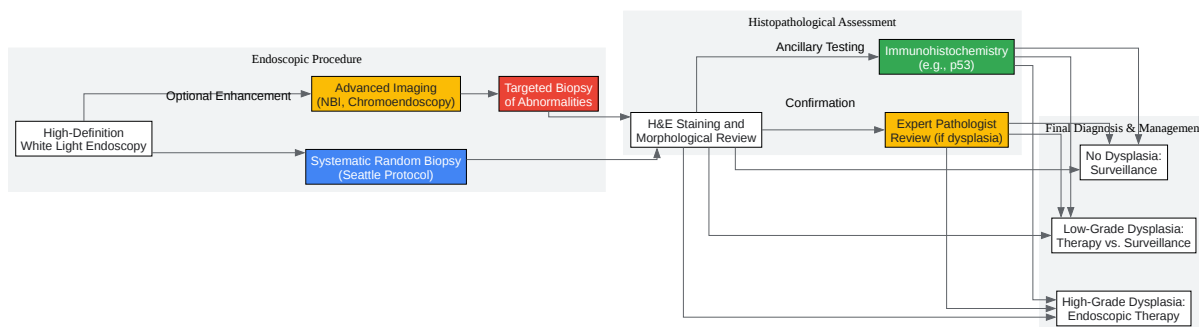

[Click to download full resolution via product page](#)

Caption: Workflow for Barrett's metaplasia biopsy and diagnosis.



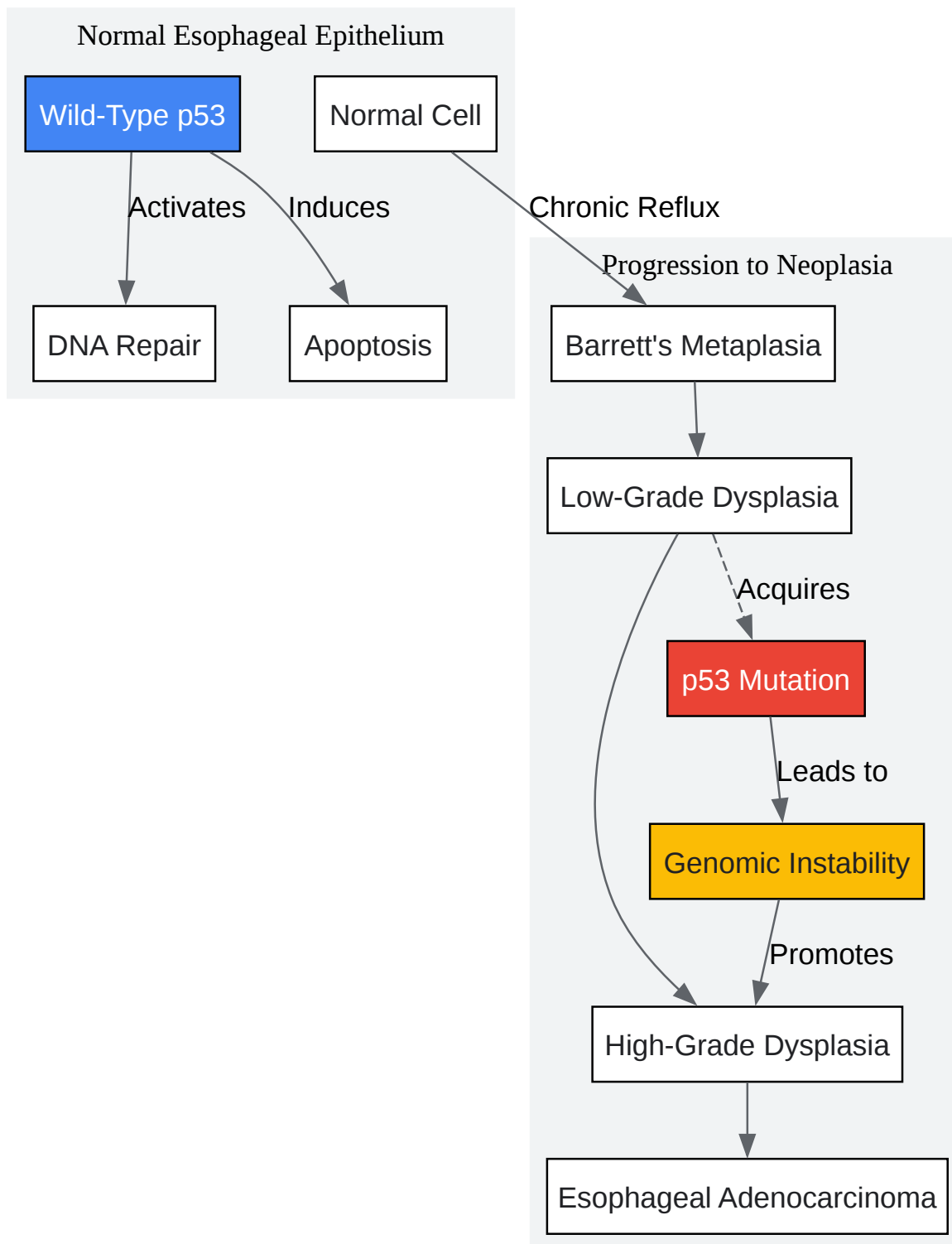

[Click to download full resolution via product page](#)

Caption: Role of p53 in Barrett's metaplasia progression.

Need Custom Synthesis?

BenchChem offers custom synthesis for rare earth carbides and specific isotopic labeling.

Email: info@benchchem.com or [Request Quote Online](#).

References

- 1. annalscts.com [annalscts.com]
- 2. Barrett's Esophagus Biopsy Collection & Analysis | Castle Biosciences [castlebiosciences.com]
- 3. Endoscopic Biopsy Techniques in Barrett's Esophagus Patients [ctv.veeva.com]
- 4. researchgate.net [researchgate.net]
- 5. dacemirror.sci-hub.se [dacemirror.sci-hub.se]
- 6. s3-eu-west-1.amazonaws.com [s3-eu-west-1.amazonaws.com]
- 7. Diagnosis and Management of Barrett's Esophagus - PMC [pmc.ncbi.nlm.nih.gov]
- 8. Barrett's esophagus - Diagnosis and treatment - Mayo Clinic [mayoclinic.org]
- 9. meridian.allenpress.com [meridian.allenpress.com]
- 10. Advanced imaging and artificial intelligence for Barrett's esophagus: What we should and soon will do - PMC [pmc.ncbi.nlm.nih.gov]
- 11. Advanced imaging in surveillance of Barrett's esophagus: Is the juice worth the squeeze? - PMC [pmc.ncbi.nlm.nih.gov]
- 12. Diagnosis and management of Barrett's metaplasia: What's new - PMC [pmc.ncbi.nlm.nih.gov]
- 13. gastroendonews.com [gastroendonews.com]
- 14. ACG Clinical Guideline: Diagnosis and Management of Barrett's Esophagus - PMC [pmc.ncbi.nlm.nih.gov]
- 15. mdpi.com [mdpi.com]
- 16. Optimizing the diagnosis and therapy of Barrett's esophagus - PMC [pmc.ncbi.nlm.nih.gov]
- 17. gastroenterologyandhepatology.net [gastroenterologyandhepatology.net]
- 18. m.youtube.com [m.youtube.com]

- 19. researchgate.net [researchgate.net]
- 20. Molecular markers and imaging tools to identify malignant potential in Barrett's esophagus - PMC [pmc.ncbi.nlm.nih.gov]
- 21. Molecular markers for Barrett's esophagus and its progression to cancer - PubMed [pubmed.ncbi.nlm.nih.gov]
- 22. Diagnostic and predictive biomarkers for Barrett's esophagus: a narrative review - Digestive Medicine Research [dmr.amegroups.org]
- 23. researchgate.net [researchgate.net]
- 24. hopkinsmedicine.org [hopkinsmedicine.org]
- 25. sysge.org [sysge.org]
- To cite this document: BenchChem. [Technical Support Center: Optimizing Biopsy Procedures for Barrett's Metaplasia Diagnosis]. BenchChem, [2025]. [Online PDF]. Available at: [https://www.benchchem.com/product/b1663382#optimizing-biopsy-procedures-for-barrett-s-metaplasia-diagnosis]

Disclaimer & Data Validity:

The information provided in this document is for Research Use Only (RUO) and is strictly not intended for diagnostic or therapeutic procedures. While BenchChem strives to provide accurate protocols, we make no warranties, express or implied, regarding the fitness of this product for every specific experimental setup.

Technical Support: The protocols provided are for reference purposes. Unsure if this reagent suits your experiment? [[Contact our Ph.D. Support Team for a compatibility check](#)]

Need Industrial/Bulk Grade? [Request Custom Synthesis Quote](#)

BenchChem

Our mission is to be the trusted global source of essential and advanced chemicals, empowering scientists and researchers to drive progress in science and industry.

Contact

Address: 3281 E Guasti Rd
Ontario, CA 91761, United States
Phone: (601) 213-4426
Email: info@benchchem.com

