

Technical Support Center: Managing Ocular Inflammation in Response to Phospholine Iodide Treatment

Author: BenchChem Technical Support Team. **Date:** December 2025

Compound of Interest

Compound Name: Phospholine

Cat. No.: B1262494

[Get Quote](#)

Welcome to the Technical Support Center for researchers, scientists, and drug development professionals. This resource provides troubleshooting guides and frequently asked questions (FAQs) to help you manage ocular inflammation that may be encountered during experimental treatment with **Phospholine** iodide (echothiophate iodide).

Frequently Asked Questions (FAQs)

Q1: What is **Phospholine** iodide and how does it induce ocular inflammation?

Phospholine iodide is a long-acting, irreversible acetylcholinesterase inhibitor.^{[1][2][3][4]} By inhibiting the acetylcholinesterase enzyme, it increases the concentration and prolongs the action of acetylcholine at cholinergic synapses.^{[2][3][4]} In the eye, this leads to miosis (pupil constriction), increased outflow of aqueous humor, and a subsequent reduction in intraocular pressure (IOP).^{[2][4]}

The inflammatory response to **Phospholine** iodide is primarily linked to its potent cholinergic activity. This can lead to a breakdown of the blood-aqueous barrier, allowing inflammatory cells and proteins to enter the anterior chamber of the eye.^{[5][6][7][8]} This process can activate latent iritis or uveitis.^{[4][9][10]} Symptoms of this inflammation can include conjunctival and ciliary redness, stinging, burning, lacrimation, and brow ache.^{[1][4][9][10]}

Q2: What are the typical signs of ocular inflammation to monitor for in my animal models following **Phospholine** iodide administration?

Researchers should monitor for both clinical signs and quantifiable changes in the eye.

Clinical Signs:

- Redness and swelling of the conjunctiva and eyelids.[1][11]
- Excessive tearing or watery eyes.[1][11]
- Eyelid muscle twitching (blepharospasm).[4]
- Corneal cloudiness or edema.[1]
- Constricted pupil (miosis) is an expected pharmacological effect, but excessive or prolonged constriction can be associated with inflammation.[2]
- Signs of eye pain, such as frequent rubbing or blinking.

Quantitative Measures:

- Aqueous flare and cells: An increase in aqueous flare, measured by laser flare photometry, indicates increased protein concentration in the aqueous humor due to the breakdown of the blood-aqueous barrier. An increased cell count in the anterior chamber is a direct sign of inflammation.[5][6][12][13][14]
- Intraocular pressure (IOP): While **Phospholine** iodide is used to lower IOP, a paradoxical increase in IOP can sometimes occur with anticholinesterase agents, which may be associated with inflammation.[2][10]
- Histopathology: Post-mortem histological examination of the ocular tissues can reveal inflammatory cell infiltration in the uveal tract.[15]

Q3: How can I differentiate between **Phospholine** iodide-induced inflammation and a possible ocular infection in my experimental animals?

Differentiating between drug-induced inflammation and infection is critical for appropriate management.

Feature	Phospholine Iodide-Induced Inflammation	Infectious Conjunctivitis/Uveitis
Onset	Typically occurs shortly after initiation or dose increase of Phospholine iodide.	Can occur at any time, but may be associated with a break in sterile technique.
Discharge	Usually watery or mucoid. [1] [11]	Often purulent (pus-like) and more copious. [16]
Bilateral vs. Unilateral	Often bilateral, especially with systemic absorption, though can be unilateral depending on administration.	Can be unilateral or bilateral, but may start in one eye and spread.
Corneal Staining	Typically, no corneal ulceration unless there is a secondary complication.	May be associated with corneal ulcers that will stain with fluorescein.
Microbiology	Cultures and swabs will be negative for pathogenic organisms.	Cultures or PCR of conjunctival swabs will be positive for bacteria, viruses, or fungi. [16]
Response to Treatment	Should improve with the reduction or discontinuation of Phospholine iodide and administration of anti-inflammatory agents.	Responds to appropriate antimicrobial therapy (antibiotics, antivirals, antifungals).

Q4: What are the first-line treatment options for managing **Phospholine** iodide-induced ocular inflammation in a research setting?

The first-line treatment for drug-induced ocular inflammation is typically the administration of topical corticosteroids.

- Topical Corticosteroids: Dexamethasone 0.1% or prednisolone acetate 1% eye drops are commonly used.[\[1\]](#)[\[17\]](#)[\[18\]](#)[\[19\]](#)[\[20\]](#)[\[21\]](#) These are potent anti-inflammatory agents that can effectively reduce the signs of uveitis.
- Topical Non-Steroidal Anti-Inflammatory Drugs (NSAIDs): Ketorolac 0.5% or diclofenac 0.1% eye drops can also be used, either as an alternative or adjunct to corticosteroids, particularly if there is a concern for steroid-induced IOP elevation.[\[18\]](#)[\[19\]](#)

The choice of treatment and the dosing frequency will depend on the severity of the inflammation observed. It is also crucial to consider reducing the dose or temporarily discontinuing the **Phospholine** iodide treatment if the inflammation is severe.

Troubleshooting Guides

Problem 1: Ocular inflammation is observed after initiating **Phospholine** iodide treatment.

- Step 1: Confirm the signs of inflammation. Perform a thorough ocular examination of the animal model. Look for redness, swelling, discharge, and corneal changes. If possible, quantify the inflammation by measuring aqueous flare and cells.
- Step 2: Rule out infection. Take a conjunctival swab for bacterial culture and sensitivity testing to exclude an infectious cause.[\[16\]](#)
- Step 3: Initiate anti-inflammatory treatment. If infection is ruled out, begin treatment with a topical corticosteroid such as dexamethasone 0.1% eye drops, administered 2-4 times daily depending on the severity.
- Step 4: Adjust **Phospholine** iodide dosage. Consider reducing the concentration or frequency of **Phospholine** iodide administration. If the inflammation is severe, a temporary discontinuation may be necessary.
- Step 5: Monitor the response. Re-evaluate the animal daily. The inflammation should begin to subside within 24-48 hours of starting anti-inflammatory treatment.

Problem 2: The ocular inflammation is not responding to first-line treatment with topical corticosteroids.

- Step 1: Re-confirm the diagnosis. Ensure that an underlying infection has not been missed. Consider a broader panel of diagnostic tests if necessary.
- Step 2: Increase the intensity of anti-inflammatory therapy. The frequency of the topical corticosteroid can be increased. Alternatively, a more potent corticosteroid may be used.
- Step 3: Consider systemic anti-inflammatory treatment. If topical therapy is insufficient, systemic corticosteroids (e.g., oral prednisone) may be required.^{[1][18][20][21]} The dose will depend on the animal model and the severity of the inflammation.
- Step 4: Evaluate for corticosteroid resistance. In rare cases, the inflammation may be resistant to corticosteroids. In such situations, systemic immunomodulatory therapy might be considered in consultation with a veterinary ophthalmologist, although this is a more complex and long-term treatment strategy.^{[22][23]}
- Step 5: Discontinue **Phospholine** iodide. If the inflammation is severe and refractory to treatment, discontinuation of **Phospholine** iodide is recommended.

Quantitative Data Summary

The following tables provide representative data on the assessment of ocular inflammation. Note that these are illustrative examples based on typical findings in preclinical studies of uveitis, as specific quantitative data for **Phospholine** iodide-induced inflammation is not readily available in the public domain.

Table 1: Illustrative Dose-Response of **Phospholine** Iodide on Ocular Inflammation

Phospholine Iodide Concentration	Incidence of Mild-to-Moderate Conjunctival Hyperemia (%)	Mean Aqueous Flare (photon counts/ms) ± SD	Mean Aqueous Cells (cells/field) ± SD
Vehicle Control	5%	4.5 ± 1.2	1.0 ± 0.5
0.03%	20%	15.8 ± 4.5	5.2 ± 2.1
0.06%	45%	35.2 ± 8.9	15.6 ± 5.8
0.125%	75%	68.7 ± 15.3	32.4 ± 10.2

Table 2: Illustrative Efficacy of Anti-Inflammatory Treatment on **Phospholine** Iodide (0.125%) Induced Ocular Inflammation

Treatment Group	Mean Reduction in Aqueous Flare (%) after 48h	Mean Reduction in Aqueous Cells (%) after 48h
Vehicle Control	5%	2%
Topical NSAID (Ketorolac 0.5%)	40%	35%
Topical Corticosteroid (Dexamethasone 0.1%)	75%	80%

Experimental Protocols

Protocol 1: Assessment of Ocular Inflammation

- Clinical Scoring:
 - Examine the eyes under magnification (e.g., with a slit lamp).
 - Score conjunctival hyperemia, chemosis, and eyelid edema on a scale of 0-3 (0=none, 1=mild, 2=moderate, 3=severe).
 - Note the presence and nature of any ocular discharge.
- Aqueous Flare and Cell Measurement:
 - Use a laser flare meter to non-invasively quantify protein concentration (flare) and inflammatory cells in the anterior chamber.[\[5\]](#)[\[6\]](#)[\[12\]](#)[\[13\]](#)[\[14\]](#)
 - Record measurements at baseline and at specified time points after **Phospholine** iodide administration.
- Intraocular Pressure (IOP) Measurement:
 - Use a tonometer calibrated for the specific animal model to measure IOP.

- Aqueous Humor Cytokine Analysis:
 - At the end of the experiment, collect aqueous humor via an anterior chamber paracentesis.
 - Analyze the samples for pro-inflammatory cytokines such as IL-6, IL-8, and TNF- α using a multiplex bead immunoassay or ELISA.[\[24\]](#)[\[25\]](#)[\[26\]](#)[\[27\]](#)[\[28\]](#)
- Histopathology:
 - After euthanasia, enucleate the eyes and fix them in an appropriate solution (e.g., 10% neutral buffered formalin).
 - Process the tissues for paraffin embedding, sectioning, and staining with Hematoxylin and Eosin (H&E).
 - Examine the sections under a microscope for signs of inflammatory cell infiltration in the iris, ciliary body, and choroid.[\[15\]](#)

Protocol 2: Management of **Phospholine** Iodide-Induced Ocular Inflammation

- Induction of Inflammation:
 - Administer the desired concentration of **Phospholine** iodide topically to the eye of the animal model.
- Monitoring:
 - Observe the animals for clinical signs of inflammation at regular intervals (e.g., 1, 4, 8, and 24 hours post-administration).
 - Quantify inflammation using the methods described in Protocol 1.
- Initiation of Treatment:
 - Once a predetermined level of inflammation is observed (e.g., a significant increase in aqueous flare and cells), randomize the animals into treatment groups.

- Group 1 (Control): Administer a vehicle eye drop.
- Group 2 (Corticosteroid): Administer one drop of 0.1% dexamethasone ophthalmic solution to the affected eye(s) 2-4 times daily.[\[17\]](#)[\[29\]](#)[\[30\]](#)[\[31\]](#)[\[32\]](#)
- Group 3 (NSAID): Administer one drop of 0.5% ketorolac ophthalmic solution to the affected eye(s) 2-4 times daily.
- Follow-up and Assessment:
 - Continue to monitor the clinical signs and quantitative measures of inflammation daily for the duration of the treatment period.
 - At the end of the study, perform cytokine analysis and histopathology as described in Protocol 1 to assess the efficacy of the treatments.

Visualizations

Phospholine Iodide Induced Ocular Inflammation Signaling Pathway

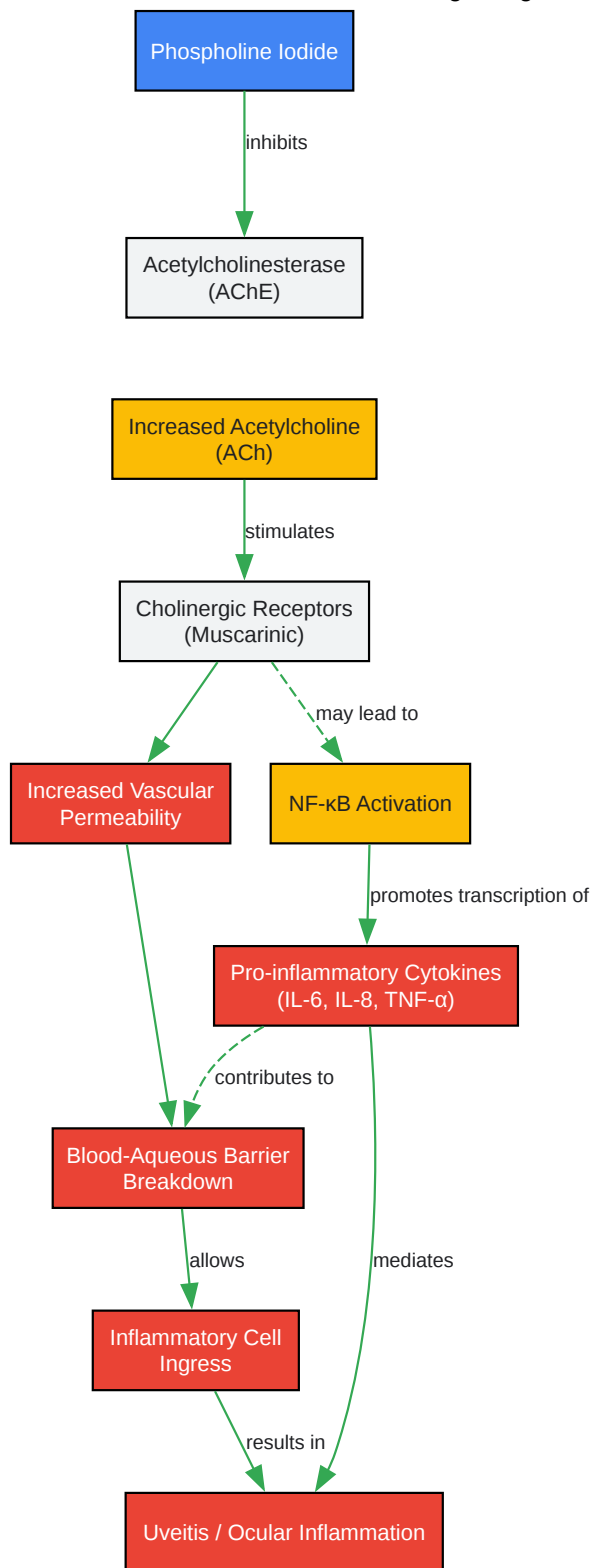

[Click to download full resolution via product page](#)

Caption: Signaling pathway of **Phospholine** iodide-induced ocular inflammation.

Experimental Workflow for Managing Phospholine Iodide-Induced Ocular Inflammation

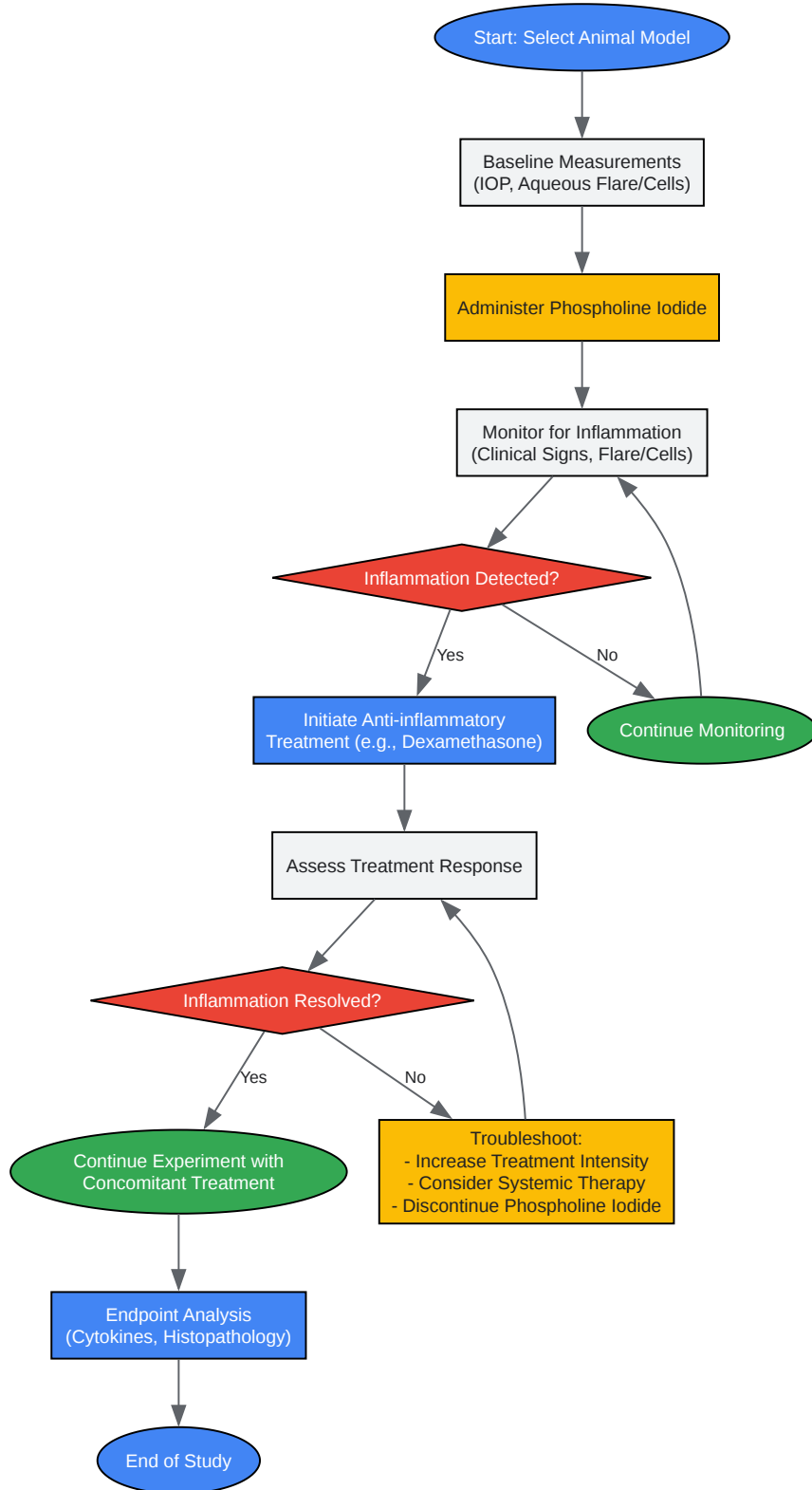

[Click to download full resolution via product page](#)

Caption: Workflow for managing ocular inflammation in research settings.

Need Custom Synthesis?

BenchChem offers custom synthesis for rare earth carbides and specific isotopic labeling.

Email: info@benchchem.com or [Request Quote Online](#).

References

- 1. Anterior Uveitis in Small Animals - Emergency Medicine and Critical Care - Merck Veterinary Manual [merckvetmanual.com]
- 2. accessdata.fda.gov [accessdata.fda.gov]
- 3. drugs.com [drugs.com]
- 4. Phospholine Iodide (Echothiophate Iodide for Ophthalmic Solution): Side Effects, Uses, Dosage, Interactions, Warnings [rxlist.com]
- 5. Quantitative measurement of aqueous flare and aqueous "cells" in eyes with diabetic retinopathy - PubMed [pubmed.ncbi.nlm.nih.gov]
- 6. Quantitative assessment of aqueous flare and aqueous 'cells' in pseudoexfoliation syndrome - PubMed [pubmed.ncbi.nlm.nih.gov]
- 7. Breakdown of the Blood-Ocular Barrier as a Strategy for the Systemic Use of Nanosystems - PMC [pmc.ncbi.nlm.nih.gov]
- 8. Recent experimental studies on the blood-aqueous barrier: the anatomical basis of the response to injury - PubMed [pubmed.ncbi.nlm.nih.gov]
- 9. Incidence of lens changes in patients treated with echothiophate iodide - PubMed [pubmed.ncbi.nlm.nih.gov]
- 10. drugs.com [drugs.com]
- 11. drugs.com [drugs.com]
- 12. [Quantitative assessment of aqueous flare intensity and cell count in uveitis] - PubMed [pubmed.ncbi.nlm.nih.gov]
- 13. Quantitative determination of aqueous flare and cells in healthy eyes - PubMed [pubmed.ncbi.nlm.nih.gov]
- 14. [Quantitative determination of aqueous flare and cells in the eyes of patients with inflammation of anterior uvea] - PubMed [pubmed.ncbi.nlm.nih.gov]
- 15. researchgate.net [researchgate.net]

- 16. Conjunctivitis: A Systematic Review - PMC [pmc.ncbi.nlm.nih.gov]
- 17. Long-acting acid-sensitive ketal-linked dexamethasone microcrystals for treating experimental autoimmune uveitis - PMC [pmc.ncbi.nlm.nih.gov]
- 18. todaysveterinarypractice.com [todaysveterinarypractice.com]
- 19. Uveitis – Canine – Animal Eye Clinic [indyanimaleyeclinic.com]
- 20. vetmedbiosci.colostate.edu [vetmedbiosci.colostate.edu]
- 21. Steroid Options for Treatment of Uveitis | Retinal Physician [retinalphysician.com]
- 22. Steroid-resistant CD4+ cells in uveitis patients are a potential therapeutic target - American Academy of Ophthalmology [aao.org]
- 23. Clinical Trials in Noninfectious Uveitis - PMC [pmc.ncbi.nlm.nih.gov]
- 24. iovs.arvojournals.org [iovs.arvojournals.org]
- 25. Elevated Inflammatory Cytokines Persist in the Aqueous Humor Years After Cataract Surgery - PMC [pmc.ncbi.nlm.nih.gov]
- 26. Levels of cytokines in the aqueous humor of eyes with primary open angle glaucoma, pseudoexfoliation glaucoma and cataract - PMC [pmc.ncbi.nlm.nih.gov]
- 27. Aqueous humor cytokine levels are associated with the severity of visual field defects in patients with primary open-angle glaucoma - PubMed [pubmed.ncbi.nlm.nih.gov]
- 28. Increased levels of cytokines in the aqueous humor correlate with the severity of diabetic retinopathy - PubMed [pubmed.ncbi.nlm.nih.gov]
- 29. iovs.arvojournals.org [iovs.arvojournals.org]
- 30. Treatment of experimental anterior and intermediate uveitis by a dexamethasone intravitreal implant - PubMed [pubmed.ncbi.nlm.nih.gov]
- 31. mdpi.com [mdpi.com]
- 32. Topical Dexamethasone Counters Intravitreal Ivermectin-Induced Ocular Toxicity in a Rabbit Model - PubMed [pubmed.ncbi.nlm.nih.gov]
- To cite this document: BenchChem. [Technical Support Center: Managing Ocular Inflammation in Response to Phospholine Iodide Treatment]. BenchChem, [2025]. [Online PDF]. Available at: [https://www.benchchem.com/product/b1262494#managing-ocular-inflammation-in-response-to-phospholine-iodide-treatment]

Disclaimer & Data Validity:

The information provided in this document is for Research Use Only (RUO) and is strictly not intended for diagnostic or therapeutic procedures. While BenchChem strives to provide accurate protocols, we make no warranties, express or implied, regarding the fitness of this product for every specific experimental setup.

Technical Support: The protocols provided are for reference purposes. Unsure if this reagent suits your experiment? [[Contact our Ph.D. Support Team for a compatibility check](#)]

Need Industrial/Bulk Grade? [Request Custom Synthesis Quote](#)

BenchChem

Our mission is to be the trusted global source of essential and advanced chemicals, empowering scientists and researchers to drive progress in science and industry.

Contact

Address: 3281 E Guasti Rd

Ontario, CA 91761, United States

Phone: (601) 213-4426

Email: info@benchchem.com