

Technical Support Center: Long-Term Complications of Retained Iophendylate

Author: BenchChem Technical Support Team. **Date:** December 2025

Compound of Interest

Compound Name: *Iophendylate*

Cat. No.: *B1672084*

[Get Quote](#)

This technical support center provides detailed information, frequently asked questions (FAQs), and troubleshooting guides for researchers, scientists, and drug development professionals investigating or encountering the long-term effects of retained **iophendylate** (formerly marketed as Pantopaque® or Myodil®).

Frequently Asked Questions (FAQs)

Q1: What is **iophendylate** and why is its retention a long-term concern?

A1: **iophendylate** (also known as iofendylate) is an oil-based contrast medium that was widely used for myelography and other radiological procedures from the 1940s until the late 1980s.^[1]^[2]^[3] Its primary drawback is its extremely slow absorption rate by the body, clearing at an estimated 0.5 to 3 ml per year.^[1] Because complete aspiration after a procedure was often impossible, the retained agent can persist in the subarachnoid space for decades, leading to chronic inflammation and severe complications.^[1] **iophendylate** was officially discontinued in 1988 due to the risk of causing severe arachnoiditis.

Q2: What is the primary long-term complication associated with retained **iophendylate**?

A2: The most significant long-term complication is chronic adhesive arachnoiditis. This is a progressive inflammatory condition where the arachnoid membrane, one of the protective linings of the spinal cord, becomes inflamed. The inflammation can lead to the formation of scar tissue and adhesions that cause spinal nerves to clump together, resulting in a range of

debilitating neurological symptoms. Other reported, though less common, complications include the formation of arachnoid cysts and syringomyelia (a fluid-filled cyst within the spinal cord).

Q3: How long after the initial myelography can symptoms of complications manifest?

A3: Complications from retained **iophendylate** can appear many years, and even decades, after the initial exposure. Symptoms may develop as late as 40 years after the injection. Case reports have documented symptomatic arachnoiditis, seizures, and other neurological issues occurring anywhere from 10 to 40 years post-myelography. The presentation is often gradual and progressive.

Q4: What are the clinical symptoms of **iophendylate**-induced arachnoiditis?

A4: While chronic retention can be asymptomatic, in 1-2% of individuals it causes significant issues. Symptoms are often non-specific and can vary widely depending on the location and severity of the inflammation. Common presentations include:

- Chronic Pain: Severe, burning, and stinging pain in the lower back and limbs is a predominant symptom.
- Neurological Deficits: Progressive myelopathy, weakness in the lower limbs, numbness, and tingling sensations.
- Motor Disturbances: Muscle cramps, twitches, or spasms.
- Autonomic Dysfunction: Bladder, bowel, and/or sexual dysfunction.
- Cranial Nerve Issues: In cases where the contrast medium has migrated intracranially, cranial nerve palsies, dizziness, vertigo, and hydrocephalus can occur.

Q5: What is the pathological process behind **iophendylate**-induced arachnoiditis?

A5: The retained **iophendylate** droplets act as a chronic irritant in the subarachnoid space. Pathologically, this induces a fibrovascular proliferation of the leptomeninges (the arachnoid and pia mater). The process is characterized by the formation of granulomas and infiltration by inflammatory cells, including lymphocytes, plasma cells, and foreign-body giant cells, adjacent to the encapsulated **iophendylate**. In severe cases, this inflammatory fibrosis can obliterate

the subarachnoid space. The exact pathogenesis is not fully known but is thought to involve a chemotoxic effect, a hyperosmolar effect, or an immunological reaction.

Troubleshooting Guides

Guide 1: Differentiating Retained **iophendylate** on Imaging

- Issue: An MRI of a research subject reveals intradural, extramedullary lesions with high signal intensity on T1-weighted images and low signal intensity on T2-weighted images, mimicking fat or hemorrhage. The subject has a history of a "spinal X-ray with dye" prior to 1990.
- Troubleshooting Steps:
 - Confirm Patient History: Inquire specifically about a history of myelography. The procedure was common from the 1940s to the 1980s.
 - Review Imaging Sequences: The signal characteristics of **iophendylate** are very similar to fat. The key to differentiation is to perform a T1-weighted fat suppression imaging sequence.
 - Analyze Fat Suppression Images: Unlike fat, retained **iophendylate** will remain hyperintense on T1-weighted images even with fat suppression applied. This is a critical diagnostic step to avoid misinterpreting the findings as lipoma, hemorrhage, melanoma, or a ruptured dermoid cyst.
 - Consider Plain Radiography: If available, plain radiographs or CT scans of the spine can be useful, as the iodine in **iophendylate** makes it radio-opaque.

Guide 2: Diagnostic Workflow for Suspected **iophendylate**-Induced Neuropathy

- Issue: A subject in a long-term study, who underwent a myelogram decades ago, presents with new or progressively worsening neurological symptoms such as chronic back pain, limb weakness, or sensory changes.
- Recommended Workflow:

- Comprehensive History: Obtain a detailed history of the original myelography and the progression of current symptoms.
- Neurological Examination: Perform a thorough neurological exam to document motor, sensory, and reflex deficits.
- Multi-Modal Imaging:
 - MRI of the Spine: This is the primary imaging modality. The protocol must include T1-weighted, T2-weighted, and T1-weighted fat suppression sequences of the relevant spinal region.
 - CT Myelogram: In cases where MRI is contraindicated, a CT myelogram (using modern water-soluble contrast) can help identify adhesions and blockage of cerebrospinal fluid (CSF) flow.
- Differential Diagnosis: Rule out other causes of the symptoms, such as spinal stenosis, disc herniation, or spinal cord tumors. The imaging characteristics of **iophendylate** are crucial for this differentiation.
- Consultation: A consultation with a neuroradiologist and a neurosurgeon is recommended to confirm the diagnosis and discuss management options.

Data Presentation

Table 1: Characteristics and Complications of Retained **iophendylate**

Parameter	Value / Description	Source(s)
Trade Names	Pantopaque® (USA), Myodil® (UK)	
Composition	Oil-based iodinated contrast medium	
Period of Use	~1944 to 1988	
Absorption Rate	0.5 to 3 ml per year	
Incidence of Symptomatic Arachnoiditis	1-2% of individuals with retained agent	
Time to Symptom Onset	Can be delayed 10 to 40 years post-procedure	
Primary Complication	Chronic Adhesive Arachnoiditis	
Associated Pathologies	Arachnoid Cysts, Syringomyelia	

Experimental Protocols

Protocol 1: MRI Protocol for Identification of Retained **iothendylate**

This protocol is designed to definitively identify retained **iothendylate** and differentiate it from other pathologies with similar signal characteristics.

- Objective: To confirm the presence of **iothendylate** in the spinal canal.
- Methodology:
 - Patient Preparation: Standard MRI screening for contraindications. No special preparation is required.
 - Scanner: 1.5T or 3T MRI scanner.
 - Coil: Phased-array spine coil.

- Imaging Sequences (Sagittal and Axial Planes):
 - T1-Weighted Spin-Echo (SE) or Turbo Spin-Echo (TSE): This sequence is essential as **iophendylate** appears hyperintense (bright).
 - T2-Weighted TSE: On this sequence, **iophendylate** typically appears hypointense (dark) or isointense.
 - T1-Weighted SE/TSE with Fat Suppression: This is the most critical sequence for differential diagnosis. Chemical shift-selective (CHESS) or similar fat-suppression techniques should be applied. Retained **iophendylate** will remain hyperintense, while fatty tissue (e.g., a lipoma) will become hypointense.
 - (Optional) Gradient Echo (GRE) Sequence: May be useful to assess for susceptibility artifacts associated with hemorrhage, another differential diagnosis.
- Data Interpretation:
 - Positive for **iophendylate**: Globules or collections that are hyperintense on T1, hypointense on T2, and remain hyperintense on T1 with fat suppression.
 - Differential Diagnoses to Exclude:
 - Lipoma: Hyperintense on T1, signal loss on fat-suppressed T1.
 - Hemorrhage (Methemoglobin): Hyperintense on T1, variable on T2 depending on age. Does not suppress with fat saturation. Clinical history is key.
 - Melanoma Metastasis: Can be T1 hyperintense but typically enhances with gadolinium contrast (**iophendylate** does not).

Mandatory Visualizations





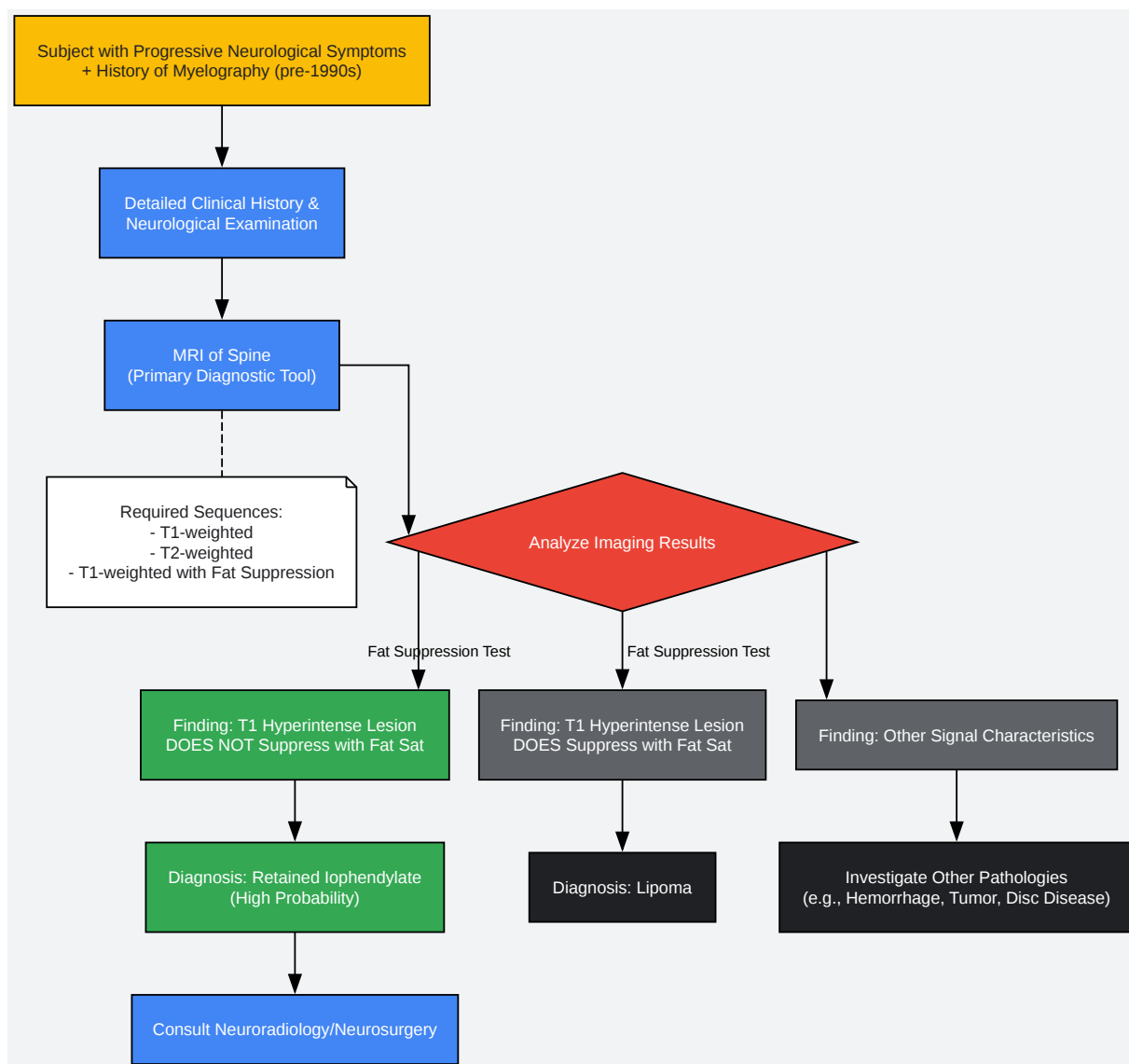

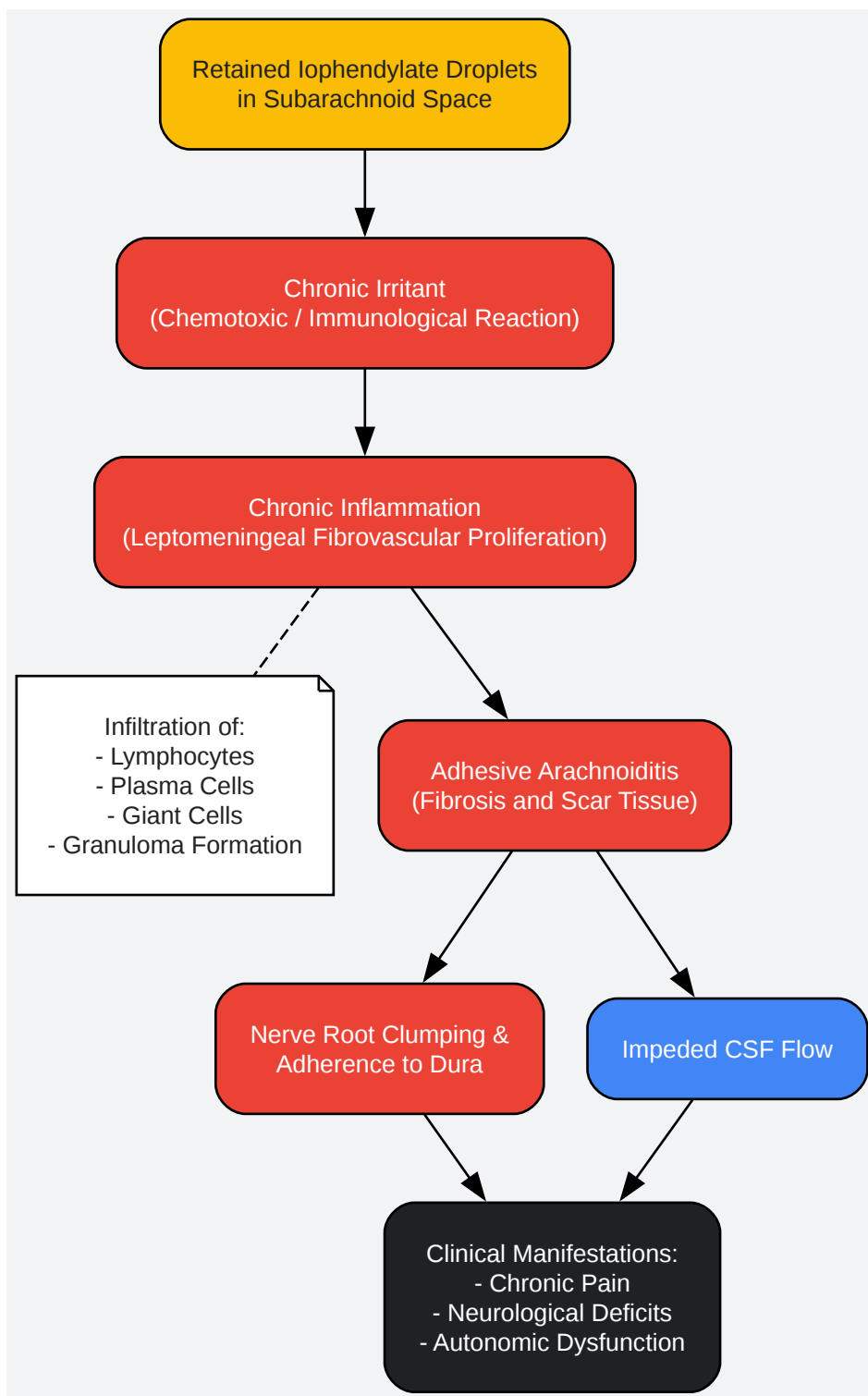

[Click to download full resolution via product page](#)

Need Custom Synthesis?

BenchChem offers custom synthesis for rare earth carbides and specific isotopic labeling.

Email: info@benchchem.com or [Request Quote Online](#).

References

- 1. Cranial Polyneuropathy Secondary to Remote Iophendylate Myelography - PMC [pmc.ncbi.nlm.nih.gov]
- 2. radiopaedia.org [radiopaedia.org]
- 3. Thoracic spinal iophendylate-induced arachnoiditis mimicking an intramedullary spinal cord neoplasm. Case report - PubMed [pubmed.ncbi.nlm.nih.gov]
- To cite this document: BenchChem. [Technical Support Center: Long-Term Complications of Retained Iophendylate]. BenchChem, [2025]. [Online PDF]. Available at: [https://www.benchchem.com/product/b1672084#long-term-complications-of-retained-iophendylate]

Disclaimer & Data Validity:

The information provided in this document is for Research Use Only (RUO) and is strictly not intended for diagnostic or therapeutic procedures. While BenchChem strives to provide accurate protocols, we make no warranties, express or implied, regarding the fitness of this product for every specific experimental setup.

Technical Support: The protocols provided are for reference purposes. Unsure if this reagent suits your experiment? [[Contact our Ph.D. Support Team for a compatibility check](#)]

Need Industrial/Bulk Grade? [Request Custom Synthesis Quote](#)

BenchChem

Our mission is to be the trusted global source of essential and advanced chemicals, empowering scientists and researchers to drive progress in science and industry.

Contact

Address: 3281 E Guasti Rd

Ontario, CA 91761, United States

Phone: (601) 213-4426

Email: info@benchchem.com