

# Technical Support Center: Interpreting Peripheral Blood Smears for HbC Crystals

**Author:** BenchChem Technical Support Team. **Date:** December 2025

## Compound of Interest

Compound Name: HBC

Cat. No.: B2562957

[Get Quote](#)

Welcome to the technical support center for the interpretation of peripheral blood smears for Hemoglobin C (**HbC**) crystals. This resource is designed for researchers, scientists, and drug development professionals to provide guidance on experimental procedures, troubleshoot common issues, and answer frequently asked questions related to the identification of **HbC** crystals.

## Troubleshooting Guides

This section addresses specific issues that may arise during the preparation, staining, and analysis of peripheral blood smears for **HbC** crystals.

Problem	Possible Cause(s)	Recommended Solution(s)
Suspected HbC crystals are not visible on the smear.	<ul style="list-style-type: none"><li>- Low concentration of HbC crystals in circulation.[1]</li><li>- Improper staining technique.</li><li>- Patient has not had a splenectomy. The spleen removes red blood cells with inclusions.[1]</li></ul>	<ul style="list-style-type: none"><li>- Consider using a method to induce crystal formation, such as incubating red blood cells in a hypertonic salt solution (e.g., 5x Dulbecco's phosphate-buffered saline at 37°C for 4 hours).[2]</li><li>- Review and optimize the Wright-Giemsa staining protocol. Ensure correct pH of buffers and appropriate staining times.</li><li>- Acknowledge that in non-splenectomized patients, crystals may be rare.[1]</li></ul>
Difficult to differentiate HbC crystals from staining artifacts.	<ul style="list-style-type: none"><li>- Precipitated stain.</li><li>- Drying artifact.</li></ul>	<ul style="list-style-type: none"><li>- Filter the stain before use to remove any precipitate.</li><li>- Ensure the blood smear is completely dry before staining.</li><li>- HbC crystals are intracellular (or extracellular if the cell has lysed), dense, and typically hexagonal or rod-shaped, whereas artifacts are often irregular in shape and may appear on top of cells.[3][4][5]</li></ul>
Uncertain if observed crystals are HbC, HbSC, or another type.	<ul style="list-style-type: none"><li>- Morphological similarities between different hemoglobin crystals.</li></ul>	<ul style="list-style-type: none"><li>- Carefully observe the crystal morphology. HbC crystals are typically hexagonal with blunt ends or rod-shaped.[3][5]</li><li>- HbSC crystals are often longer and thinner than HbC crystals, with blunt-ended projections, appearing as a combination of sickle and HbC features.[6][7]</li><li>- Correlate findings with other</li></ul>

red blood cell morphologies (e.g., target cells are common in HbC disease).[4] - Confirm with hemoglobin electrophoresis or high-performance liquid chromatography (HPLC).[3]

Overall poor staining quality of the blood smear.

- Incorrect pH of the staining or buffer solutions. - Inappropriate staining or washing times. - Slides are not clean.

- Use buffered water at a pH of 6.8 for rinsing. - Adjust staining and buffering times according to the manufacturer's instructions and laboratory-specific optimization. - Use pre-cleaned slides or clean them with 70-90% alcohol before use.

## Frequently Asked Questions (FAQs)

Q1: What are the typical morphological characteristics of **HbC** crystals on a peripheral blood smear?

A1: **HbC** crystals are dense, dark red, intracellular or extracellular inclusions.[1] They are classically described as hexagonal with blunt ends, but can also appear as rod-shaped or tetragonal crystalline structures.[3][5]

Q2: What is the clinical significance of finding **HbC** crystals in a peripheral blood smear?

A2: The presence of **HbC** crystals is a key diagnostic feature of homozygous Hemoglobin C disease (**HbCC**).[3] Individuals with Hemoglobin C trait (**HbAC**) are generally asymptomatic and do not typically have **HbC** crystals in their peripheral blood.[3]

Q3: How can I differentiate between **HbC** crystals and HbSC crystals?

A3: While both can be present in hemoglobinopathies, their morphology differs. **HbC** crystals are typically short, thick, and hexagonal or rod-shaped.[3][5] HbSC crystals, found in

Hemoglobin SC disease, are often described as longer and more slender, with projections, sometimes resembling a combination of a sickle cell and a **HbC** crystal.[6][7]

Q4: What other red blood cell abnormalities are commonly seen in a patient with **HbC** disease?

A4: Besides **HbC** crystals, the peripheral blood smear in a patient with homozygous **HbC** disease will often show numerous target cells (codocytes), and may also present with microcytosis and irregularly contracted cells.[3][4]

Q5: Can staining technique affect the visualization of **HbC** crystals?

A5: Yes, proper staining is crucial. A well-prepared Wright-Giemsa stain is essential for visualizing the distinct color and shape of **HbC** crystals. Suboptimal staining can lead to poor differentiation from the red blood cell cytoplasm or artifacts.

## Data Presentation

### Table 1: Comparative Morphology of Red Blood Cell Inclusions

Inclusion Body	Composition	Appearance with Wright-Giemsa Stain	Commonly Associated Conditions
HbC Crystals	Precipitated Hemoglobin C[4]	Dark red, hexagonal, or rod-shaped crystals with blunt ends.[1][5]	Homozygous Hemoglobin C Disease[3]
HbSC Crystals	Hemoglobin S and Hemoglobin C[7]	Dark red, elongated crystals with blunt-ended projections; longer than HbC crystals.[6][7]	Hemoglobin SC Disease[7]
Sickle Cells (Drepanocytes)	Polymerized Hemoglobin S	Elongated, crescent-shaped red blood cells.	Sickle Cell Anemia
Howell-Jolly Bodies	DNA remnants	Small, round, dark purple-blue sphere, usually one per cell.	Post-splenectomy, megaloblastic anemia, hemolytic anemia.
Pappenheimer Bodies	Iron granules (hemosiderin)	Small, irregular, dark blue-purple granules, often in clusters near the periphery.	Sideroblastic anemia, thalassemia, hemolytic anemia.
Basophilic Stippling	Aggregates of ribosomes	Fine or coarse, punctate, dark blue-purple granules distributed throughout the cytoplasm.	Lead poisoning, thalassemia, megaloblastic anemia.

## Experimental Protocols

### Protocol 1: Peripheral Blood Smear Preparation

- **Sample Collection:** Collect whole blood in an EDTA (purple top) tube.
- **Slide Preparation:** Use clean, grease-free glass slides.

- **Blood Drop:** Place a small drop of well-mixed blood (approximately 2-3 mm in diameter) about 1 cm from the frosted end of a slide.
- **Spreading:** Hold a second "spreader" slide at a 30-45 degree angle and bring it back to touch the blood drop. Allow the blood to spread along the edge of the spreader slide.
- **Smearing:** In a smooth, rapid motion, push the spreader slide forward to the end of the sample slide. A good smear should have a "feathered edge."
- **Drying:** Allow the blood smear to air dry completely. Do not heat-fix.

## Protocol 2: Wright-Giemsa Staining

- **Fixation:** Immerse the dried blood smear in absolute methanol for 30-60 seconds. Let it air dry completely.
- **Staining:** Flood the slide with Wright-Giemsa stain solution and let it sit for 2-5 minutes.
- **Buffering:** Add an equal amount of buffered water (pH 6.8) to the stain on the slide and mix gently by blowing on the surface. A metallic sheen should appear. Allow this mixture to remain on the slide for 4-10 minutes.
- **Rinsing:** Gently rinse the slide with a stream of buffered water or distilled water until the smear is pinkish-red.
- **Drying:** Wipe the back of the slide clean and allow the smear to air dry in a vertical position.
- **Microscopy:** Examine the smear under a microscope, starting at low power and moving to oil immersion (100x) for detailed morphological assessment.

## Visualizations



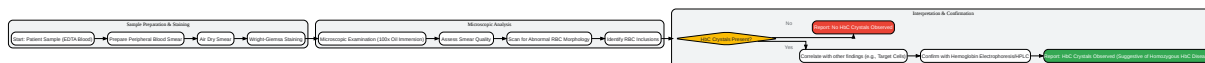

[Click to download full resolution via product page](#)

Caption: Workflow for **HbC** Crystal Interpretation.

### Need Custom Synthesis?

BenchChem offers custom synthesis for rare earth carbides and specific isotopic labeling.

Email: [info@benchchem.com](mailto:info@benchchem.com) or [Request Quote Online](#).

## References

- 1. [emedicine.medscape.com](https://www.emedicine.medscape.com) [emedicine.medscape.com]
- 2. Development of a Microscopic Method to Identify Hemoglobin C Conditions for Use in Developing Countries | American Society for Clinical Laboratory Science [clsjournal.ascls.org]
- 3. Hemoglobin C Disease - StatPearls - NCBI Bookshelf [ncbi.nlm.nih.gov]
- 4. Hemoglobin C crystals and target cells [imagebank.hematology.org]
- 5. Rod-Shaped Hemoglobin Crystals: Clues to the Diagnosis of Hemoglobin C Disease - PMC [pmc.ncbi.nlm.nih.gov]
- 6. [med.libretexts.org](https://med.libretexts.org) [med.libretexts.org]
- 7. Hemoglobin SC Crystals – A Laboratory Guide to Clinical Hematology [pressbooks.openeducationalberta.ca]

- To cite this document: BenchChem. [Technical Support Center: Interpreting Peripheral Blood Smears for HbC Crystals]. BenchChem, [2025]. [Online PDF]. Available at: [https://www.benchchem.com/product/b2562957#interpreting-peripheral-blood-smear-for-hbc-crystals]

---

### Disclaimer & Data Validity:

The information provided in this document is for Research Use Only (RUO) and is strictly not intended for diagnostic or therapeutic procedures. While BenchChem strives to provide accurate protocols, we make no warranties, express or implied, regarding the fitness of this product for every specific experimental setup.

**Technical Support:** The protocols provided are for reference purposes. Unsure if this reagent suits your experiment? [[Contact our Ph.D. Support Team for a compatibility check](#)]

**Need Industrial/Bulk Grade?** [Request Custom Synthesis Quote](#)

## BenchChem

Our mission is to be the trusted global source of essential and advanced chemicals, empowering scientists and researchers to drive progress in science and industry.

### Contact

Address: 3281 E Guasti Rd  
Ontario, CA 91761, United States  
Phone: (601) 213-4426  
Email: [info@benchchem.com](mailto:info@benchchem.com)