

Technical Support Center: Ictal and Interictal Brain Perfusion SPECT

Author: BenchChem Technical Support Team. **Date:** December 2025

Compound of Interest

Compound Name: *lofetamine*

Cat. No.: *B3416847*

[Get Quote](#)

This technical support center provides troubleshooting guides and frequently asked questions (FAQs) to assist researchers, scientists, and drug development professionals in overcoming common pitfalls encountered during ictal and interictal brain perfusion Single Photon Emission Computed Tomography (SPECT) studies.

Troubleshooting Guides

This section addresses specific issues that may arise during your experiments, providing step-by-step guidance to identify and resolve them.

Issue 1: Poor Localization of Epileptogenic Focus in Ictal SPECT

Q1: My ictal SPECT scan is not clearly localizing the seizure focus. What are the potential causes and how can I troubleshoot this?

A1: Failure to localize the epileptogenic focus is a common challenge. The most critical factor is the timing of the radiotracer injection relative to the seizure onset.^{[1][2]} Delayed injection can lead to imaging of seizure propagation rather than the origin.

Troubleshooting Steps:

- **Verify Injection Timing:** Review the electroencephalogram (EEG) and video monitoring records to confirm the exact time of seizure onset and compare it with the documented injection time. Injections should ideally occur within 20-30 seconds of seizure onset.^[3]

- **Assess Seizure Duration:** Seizures of very short duration may not allow for sufficient radiotracer uptake at the focus.
- **Evaluate Radiopharmaceutical:** Ensure the correct radiopharmaceutical was used and prepared according to protocol. While both 99mTc-HMPAO and 99mTc-ECD are used, their properties differ slightly, which could influence results.[\[4\]](#)[\[5\]](#)[\[6\]](#)[\[7\]](#)[\[8\]](#)
- **Check for Motion Artifacts:** Patient movement during the seizure or imaging can blur the images and obscure the focus. Review the raw data for any signs of motion.
- **Consider Post-Ictal Injection:** If the injection was administered after the seizure ended (post-ictally), you may observe hypoperfusion instead of hyperperfusion at the seizure focus.[\[9\]](#)

Issue 2: Presence of Artifacts in SPECT Images

Q2: I am observing significant artifacts in my reconstructed SPECT images. How can I identify the source of these artifacts and prevent them in the future?

A2: Artifacts in SPECT imaging can arise from patient-related factors, equipment issues, or processing errors.[\[10\]](#)[\[11\]](#)[\[12\]](#) Identifying the type of artifact is the first step in troubleshooting.

Troubleshooting Steps:

- **Patient Motion:** This is a very common source of artifacts.[\[10\]](#)[\[13\]](#)[\[14\]](#)[\[15\]](#) Review the raw projection data in a cinematic display to look for shifts in the brain's position.
 - **Prevention:** Ensure the patient is comfortable and use head restraints. Clearly explain the procedure to the patient to encourage cooperation.[\[10\]](#)[\[16\]](#) If necessary, sedation can be administered after the radiotracer has been taken up by the brain.[\[16\]](#)
- **Attenuation Artifacts:** These occur when photons are absorbed by dense tissues like bone, leading to artificially reduced counts in certain brain regions.
 - **Correction:** Use appropriate attenuation correction algorithms during image reconstruction.[\[12\]](#)

- Equipment Malfunctions: Issues like non-uniformity in the gamma camera detectors or errors in the center of rotation can introduce significant artifacts.[\[11\]](#)[\[17\]](#)
 - Prevention: Adhere to a strict quality control schedule for all imaging equipment.[\[11\]](#)

Frequently Asked Questions (FAQs)

This section provides answers to common questions about ictal and interictal brain perfusion SPECT studies.

Patient Preparation and Radiopharmaceuticals

Q3: What are the key patient preparation steps for an ictal or interictal SPECT study?

A3: Proper patient preparation is crucial for a successful study.[\[16\]](#)

- Medications: Instruct patients to avoid caffeine, alcohol, and other drugs that can affect cerebral blood flow, if possible.[\[16\]](#)
- Environment: For the injection and uptake period, the patient should be in a quiet, dimly lit room to minimize external stimuli.[\[16\]](#)
- Comfort: Ensure the patient is comfortable and has had an opportunity to void before the scan to minimize movement during acquisition.[\[16\]](#)
- IV Access: Establish intravenous access at least 10 minutes before the anticipated injection to allow the patient to acclimate.[\[16\]](#)

Q4: Is there a difference between using 99mTc-HMPAO and 99mTc-ECD for ictal SPECT?

A4: Both are used, but they have different characteristics. 99mTc-ECD generally allows for a shorter latency from seizure onset to injection and may result in a lower rate of postictal injections.[\[5\]](#) Some studies suggest that 99mTc-ECD may provide better image quality due to higher cortical-to-extracerebral uptake ratios.[\[5\]](#) However, other studies have found no significant difference in the ability of the two tracers to lateralize the seizure onset zone.[\[7\]](#)[\[8\]](#)

Injection and Acquisition

Q5: How critical is the timing of the radiotracer injection for ictal SPECT?

A5: It is extremely critical. The goal is to capture the hyperperfusion at the seizure onset zone. Delayed injections may instead show the spread of the seizure or post-ictal hypoperfusion, which can lead to misinterpretation.[1][2][18] The ideal injection window is within 20-30 seconds of seizure onset.[3]

Q6: What is the recommended procedure for radiotracer injection?

A6: A trained professional should be at the patient's bedside, ready to inject the radiotracer as soon as a seizure is confirmed by video-EEG monitoring.[1] The use of an automatic injector can help reduce injection latency.[19]

Data Interpretation

Q7: What is SISCOM and why is it used?

A7: SISCOM (Subtraction Ictal SPECT Co-registered to MRI) is an image analysis technique that subtracts the interictal SPECT scan from the ictal SPECT scan and then superimposes the result onto the patient's MRI.[20] This process enhances the visualization of the seizure focus by highlighting the areas of hyperperfusion.

Q8: What do hyperperfusion and hypoperfusion indicate in these studies?

A8:

- Hyperperfusion (increased blood flow): In an ictal scan, this typically indicates the seizure onset zone and areas of seizure propagation.
- Hypoperfusion (decreased blood flow): In an interictal scan, this is often seen in the region of the seizure focus. It can also be observed in a post-ictal scan.

Data Presentation

Table 1: Impact of Injection Timing on Ictal SPECT Localization

Injection Delay from Seizure Onset	Localization Rate	Notes
< 30 seconds	Higher	Considered optimal for capturing the seizure onset zone.[2]
> 35-45 seconds	Lower	Increased likelihood of imaging seizure propagation rather than onset.[18][21]

Table 2: Comparison of Radiopharmaceuticals for Ictal SPECT

Radiopharmaceutical	Median Injection Latency	Postictal Injection Rate	Localization Rate
99mTc-HMPAO	80 seconds	57.1%	67.6%
99mTc-ECD	34 seconds	16.3%	88.9%
Data from a comparative study.[5]			

Experimental Protocols

Protocol 1: Ictal SPECT Radiopharmaceutical Injection

- Preparation: A syringe with the appropriate dose of 99mTc-HMPAO or 99mTc-ECD should be prepared and readily available in the epilepsy monitoring unit.[3]
- Patient Monitoring: The patient must be under continuous video-EEG monitoring.
- Seizure Onset: As soon as a seizure is identified, a trained staff member should be at the patient's bedside.
- Injection: The radiotracer should be injected as a rapid intravenous bolus, ideally within 20-30 seconds of the confirmed seizure onset.[3]

- Documentation: The exact time of seizure onset and the time of injection must be meticulously documented.

Protocol 2: Brain SPECT Image Acquisition

- Patient Positioning: Position the patient comfortably on the imaging table. Use a head holder and light restraints to minimize motion.[\[16\]](#)
- Camera Setup: Use a multi-detector SPECT camera with high-resolution collimators.
- Acquisition Parameters:
 - Matrix: 128x128 or greater.[\[16\]](#)
 - Rotation: 360 degrees.
 - Projections: Acquire at least 120 projections.
 - Time per Projection: Adjust to obtain adequate counts (e.g., 20-30 seconds).
- Timing: Image acquisition can typically begin 30-90 minutes after tracer injection.[\[3\]](#)

Visualizations



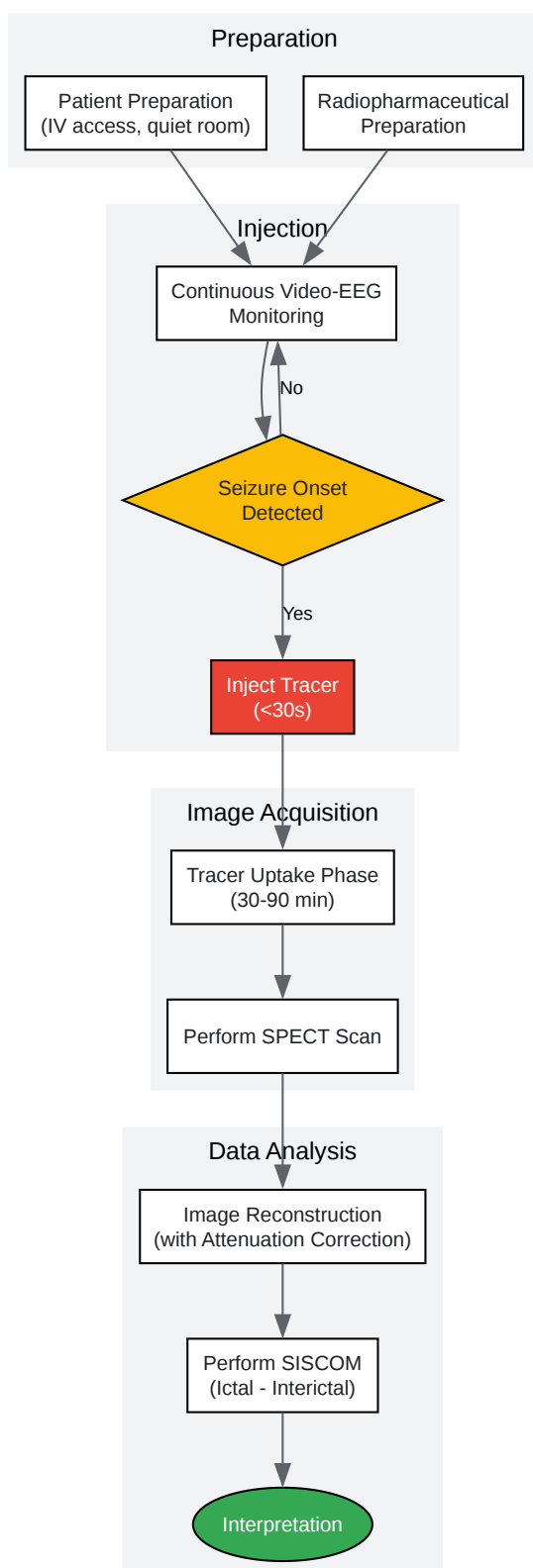

[Click to download full resolution via product page](#)

Caption: Workflow for a successful ictal SPECT study.



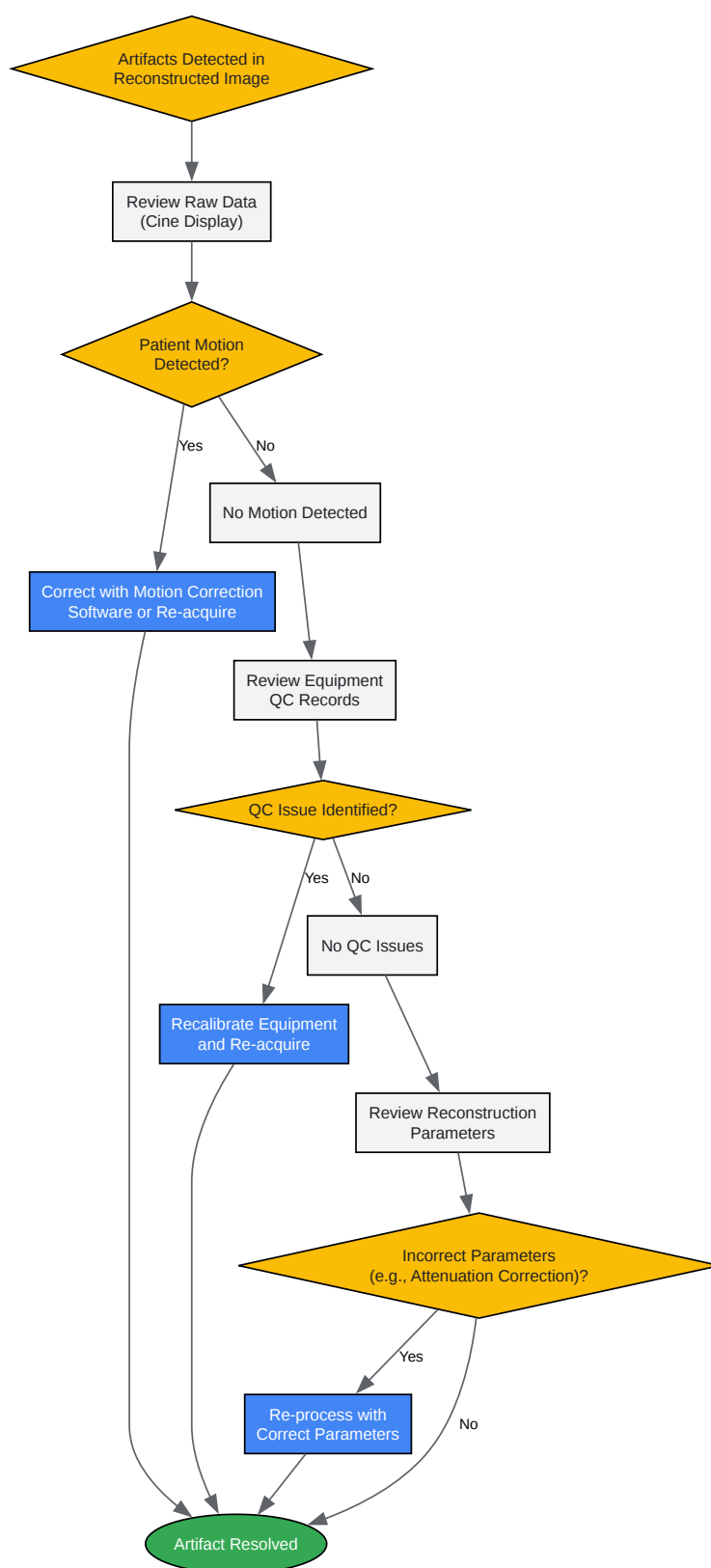

[Click to download full resolution via product page](#)

Caption: Decision tree for troubleshooting common SPECT artifacts.



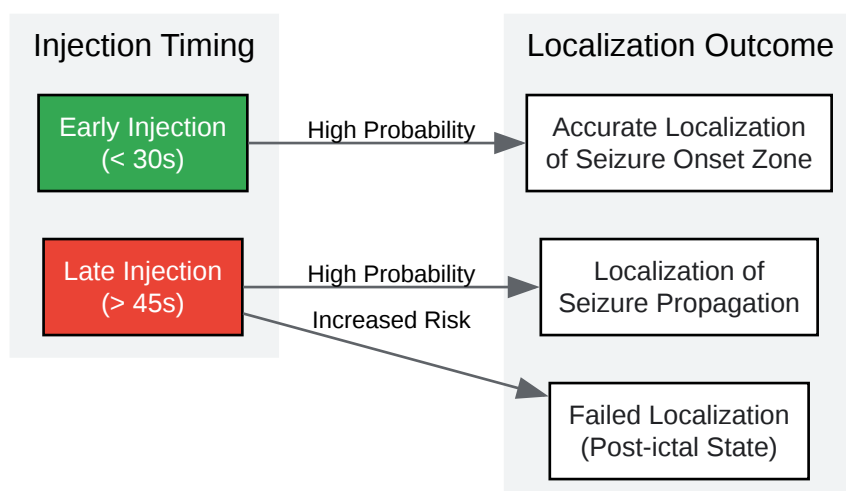

[Click to download full resolution via product page](#)

Caption: Relationship between injection timing and localization accuracy.

Need Custom Synthesis?

BenchChem offers custom synthesis for rare earth carbides and specific isotopic labeling.

Email: info@benchchem.com or [Request Quote Online](#).

References

- 1. jnm.snmjournals.org [jnm.snmjournals.org]
- 2. Ex-SPECTing success: Predictors of successful SPECT radiotracer injection during presurgical video-EEG admissions - PMC [pmc.ncbi.nlm.nih.gov]
- 3. EANM practice guidelines for an appropriate use of PET and SPECT for patients with epilepsy - PMC [pmc.ncbi.nlm.nih.gov]
- 4. jnnp.bmj.com [jnnp.bmj.com]
- 5. Comparative study of 99mTc-ECD and 99mTc-HMPAO for peri-ictal SPECT: qualitative and quantitative analysis - PubMed [pubmed.ncbi.nlm.nih.gov]
- 6. Figure 1 from Comparative study of 99 mTc-ECD and 99 mTc-HMPAO for peri-ictal SPECT : qualitative and quantitative analysis | Semantic Scholar [semanticscholar.org]

- 7. No Evidence to Favor 99mTc-HMPAO or 99mTc-ECD for Ictal Brain Perfusion SPECT for Identification of the Seizure Onset Zone - PubMed [pubmed.ncbi.nlm.nih.gov]
- 8. researchgate.net [researchgate.net]
- 9. Sensitivity and specificity of quantitative difference SPECT analysis in seizure localization - PubMed [pubmed.ncbi.nlm.nih.gov]
- 10. Recognizing and preventing artifacts with SPECT and PET imaging | Radiology Key [radiologykey.com]
- 11. tech.snmjournals.org [tech.snmjournals.org]
- 12. tech.snmjournals.org [tech.snmjournals.org]
- 13. A quantitative assessment of patient motion and its effect on myocardial perfusion SPECT images - PubMed [pubmed.ncbi.nlm.nih.gov]
- 14. jnm.snmjournals.org [jnm.snmjournals.org]
- 15. youtube.com [youtube.com]
- 16. tech.snmjournals.org [tech.snmjournals.org]
- 17. ppmi-info.org [ppmi-info.org]
- 18. Impact of injection time on migration of SPECT seizure onset in temporal lobe epilepsy - PubMed [pubmed.ncbi.nlm.nih.gov]
- 19. researchgate.net [researchgate.net]
- 20. epilepsy.com [epilepsy.com]
- 21. Optimal-injection-time-for-ictal-SPECT-for-the-localisation-of-the-epileptogenic-zone-using-subtraction-ictal-SPECT-coregistered-to-MRI-(SISCOM)-in-patients-with-focal-epilepsy-with-and-without-secondary-generalisation [aesnet.org]
- To cite this document: BenchChem. [Technical Support Center: Ictal and Interictal Brain Perfusion SPECT]. BenchChem, [2025]. [Online PDF]. Available at: [https://www.benchchem.com/product/b3416847#pitfalls-in-ictal-and-interictal-brain-perfusion-spect-studies]

Disclaimer & Data Validity:

The information provided in this document is for Research Use Only (RUO) and is strictly not intended for diagnostic or therapeutic procedures. While BenchChem strives to provide accurate protocols, we make no warranties, express or implied, regarding the fitness of this product for every specific experimental setup.

Technical Support: The protocols provided are for reference purposes. Unsure if this reagent suits your experiment? [[Contact our Ph.D. Support Team for a compatibility check](#)]

Need Industrial/Bulk Grade? [Request Custom Synthesis Quote](#)

BenchChem

Our mission is to be the trusted global source of essential and advanced chemicals, empowering scientists and researchers to drive progress in science and industry.

Contact

Address: 3281 E Guasti Rd

Ontario, CA 91761, United States

Phone: (601) 213-4426

Email: info@benchchem.com