

Technical Support Center: Gadoxetic Acid Enhancement in the Presence of Hyperbilirubinemia

Author: BenchChem Technical Support Team. **Date:** December 2025

Compound of Interest

Compound Name: Gadoxetic acid

Cat. No.: B1262754

[Get Quote](#)

This guide provides researchers, scientists, and drug development professionals with technical support for experiments involving **gadoxetic acid**-enhanced MRI in the context of hyperbilirubinemia. It includes frequently asked questions, troubleshooting advice, and standardized protocols to address common challenges.

Frequently Asked Questions (FAQs)

Q1: What is the fundamental mechanism of gadoxetic acid enhancement in the liver?

Gadoxetic acid (Gd-EOB-DTPA) is a liver-specific MRI contrast agent with a dual mechanism of action.^[1] Initially, it behaves like a conventional extracellular agent, allowing for dynamic phase imaging (arterial, portal venous, and transitional phases). Subsequently, it is actively transported into functional hepatocytes via organic anion-transporting polypeptides (OATP1B1 and OATP1B3) located on the sinusoidal membrane.^{[2][3]} It is then excreted into the biliary system by the multidrug resistance-associated protein 2 (MRP2) on the canalicular membrane.^{[2][4]} This uptake and retention by hepatocytes lead to a distinct hepatobiliary phase (HBP), typically imaged 20 minutes post-injection, where healthy liver parenchyma appears bright.^[1]^[5]

Q2: How does bilirubin transport relate to gadoxetic acid uptake?

The pathways for **gadoxetic acid** and bilirubin are directly linked. Unconjugated bilirubin is taken up from the sinusoidal blood into hepatocytes by the same OATP1B1 and OATP1B3 transporters responsible for **gadoxetic acid** uptake.[4][6][7] Inside the hepatocyte, bilirubin is conjugated and then excreted into the bile, primarily via the MRP2 transporter. This shared uptake mechanism is the basis for the interaction between high bilirubin levels and **gadoxetic acid** liver enhancement.[1]

Q3: Why does hyperbilirubinemia lead to suboptimal liver enhancement in the hepatobiliary phase (HBP)?

In states of hyperbilirubinemia, elevated levels of serum bilirubin competitively inhibit the OATP1B1/1B3 transporters.[4] This competition reduces the efficiency of **gadoxetic acid** uptake by hepatocytes.[8] Consequently, less contrast agent accumulates within the liver parenchyma, leading to decreased signal intensity and suboptimal enhancement during the HBP.[9][10] This effect is particularly pronounced in patients with cholestasis or severe hepatic dysfunction.[4][8]

Q4: Is there a specific serum bilirubin level that predicts poor HBP image quality?

Yes, research has identified serum total bilirubin level as a key predictor for suboptimal HBP image quality. A retrospective study involving patients with extrahepatic bile duct cancer determined that a total bilirubin cutoff value of 2.1 mg/dL could predict a low functional liver imaging score (FLIS), which reflects poor HBP quality.[11][12] This cutoff demonstrated high sensitivity (95.1%) and specificity (89.0%) in the primary analysis set.[11][12] Therefore, serum total bilirubin can be a useful biomarker to anticipate challenges in HBP imaging.[11]

Q5: My HBP images show poor liver enhancement in a subject with jaundice. What is the likely cause and what are my troubleshooting options?

The most probable cause is competitive inhibition of OATP transporters by high circulating bilirubin levels, as detailed in Q3.

Troubleshooting Steps:

- **Confirm Serum Bilirubin:** Correlate the poor enhancement with recent liver function tests, specifically the total bilirubin level. Levels above 2.1 mg/dL are strongly associated with reduced enhancement.[\[11\]](#)[\[12\]](#)
- **Adjust Imaging Time:** In patients with impaired liver function, the peak parenchymal enhancement may be delayed.[\[1\]](#) Acquiring additional "super delayed" phase images (e.g., at 40-60 minutes post-injection) may show improved liver-to-lesion contrast in some cases.[\[13\]](#)
- **Rely on Other Sequences:** While HBP may be compromised, the dynamic phases (arterial, portal venous) are generally less affected and remain crucial for lesion characterization.[\[8\]](#) T2-weighted and diffusion-weighted imaging (DWI) sequences are also independent of hepatocyte function and provide essential diagnostic information.[\[5\]](#)
- **Quantitative Analysis:** Use quantitative metrics that normalize the liver signal to a reference tissue (see Q6). This can provide objective data on the degree of uptake, even if visually suboptimal.

Q6: How can I quantitatively measure the impact of hyperbilirubinemia on gadoxetic acid enhancement in my experiments?

Quantitative analysis provides an objective measure of liver function. The most common methods involve calculating a ratio of signal intensities between the liver and a reference organ that does not have specific uptake, such as the spleen or paraspinal muscle.

- **Liver-to-Spleen Ratio (LSR):** This is a widely used and robust metric. It is calculated from the signal intensities (SI) on the HBP images.[\[9\]](#)
 - $LSR = SI_{liver_HBP} / SI_{spleen_HBP}$

- Contrast Enhancement Index (CEI): This index is often used in studies predicting drug-induced hyperbilirubinemia.[\[14\]](#)[\[15\]](#) It typically normalizes the HBP liver signal to muscle.

- $CEI = SI_liver_HBP / SI_muscle_HBP$

These indices are significantly and negatively correlated with serum bilirubin levels.[\[9\]](#)[\[10\]](#)

Q7: Can gadoxetic acid MRI be used as a tool to investigate or predict drug-induced hyperbilirubinemia?

Yes, this is a key application in drug development. Several drugs (e.g., simeprevir, glecaprevir, paritaprevir) are substrates of OATP1B1/1B3 and can cause hyperbilirubinemia by inhibiting bilirubin uptake.[\[14\]](#)[\[15\]](#)[\[16\]](#) Since **gadoxetic acid** uses the same transporters, a pre-treatment MRI can act as a functional assay of OATP activity. A low Contrast Enhancement Index (CEI) before starting treatment indicates reduced OATP function and has been shown to be an independent predictor for the development of drug-induced hyperbilirubinemia.[\[14\]](#)[\[15\]](#)

Troubleshooting Guide

Issue	Probable Cause(s)	Recommended Actions & Considerations
Poor/Heterogeneous Liver Enhancement in HBP	High serum bilirubin (>2.1 mg/dL).[11][12] Severe underlying liver cirrhosis or fibrosis.[17] Impaired biliary excretion (cholestasis).[5]	<ul style="list-style-type: none">• Verify: Check subject's liver function tests (LFTs), especially total bilirubin.• Adjust Protocol: Consider acquiring later, delayed HBP images (e.g., 40-60 min).[13]• Analyze: Rely on dynamic phases and other sequences (T2w, DWI) for morphological assessment.• Quantify: Calculate LSR or CEI to obtain objective data on the reduced function.[9]
No Visible Contrast in Biliary Tree	Severe hepatocellular dysfunction leading to minimal uptake. Biliary obstruction (cholestasis) preventing excretion.[5]	<ul style="list-style-type: none">• This is an expected finding in severe liver disease or obstruction.• Correlate with LFTs (bilirubin, ALP, GGT).• Review heavily T2-weighted sequences (MRCP) to assess for anatomical obstruction.[5]
Unexpectedly Hyperintense Lesion in HBP	<p>The lesion contains functional hepatocytes that express OATPs (e.g., Focal Nodular Hyperplasia, some well-differentiated HCCs).[18][19]</p> <p>The lesion has a large extracellular space, causing gadoteric acid to pool (e.g., cholangiocarcinoma with fibrosis).[18]</p>	<ul style="list-style-type: none">• This is a key diagnostic feature, not an error.• Analyze the pattern of enhancement (e.g., homogeneous, heterogeneous, ring-like) as it can aid in differential diagnosis.[17][19]• Correlate with dynamic phase enhancement patterns and other imaging findings.

Experimental Protocols

Protocol 1: Standard Gadoxetic Acid-Enhanced MRI for Liver Function Assessment

- Pre-Contrast Imaging:
 - Acquire axial T1-weighted gradient-echo (GRE) in-phase and out-of-phase sequences.
 - Acquire axial and coronal T2-weighted fast spin-echo sequences, with and without fat saturation.
 - Perform Diffusion-Weighted Imaging (DWI) with multiple b-values.
 - If biliary assessment is critical, perform a heavily T2-weighted MRCP sequence before contrast administration.[\[5\]](#)
- Contrast Administration:
 - Administer **gadoxetic acid** (Gd-EOB-DTPA) intravenously as a bolus injection.
 - Standard Dose: 0.025 mmol/kg body weight (equivalent to 0.1 mL/kg).[\[2\]](#)
- Dynamic Phase Imaging:
 - Acquire a fat-saturated 3D T1-weighted GRE sequence repeatedly before, during, and after contrast injection.
 - Arterial Phase: Timed to capture peak aortic enhancement (typically 20-35 seconds post-injection).
 - Portal Venous Phase: Typically 60-80 seconds post-injection.
 - Transitional Phase: Typically 2-3 minutes post-injection.
- Hepatobiliary Phase (HBP) Imaging:
 - Acquire a fat-saturated 3D T1-weighted GRE sequence at 20 minutes post-injection.[\[1\]](#)[\[5\]](#)

- Contingency for Impaired Function: If hyperbilirubinemia or cirrhosis is known, consider an additional acquisition at 40-60 minutes.[\[13\]](#)

Protocol 2: Quantitative Analysis of Liver Enhancement

- Image Selection: Use the pre-contrast T1-weighted GRE sequence and the 20-minute HBP T1-weighted GRE sequence. Ensure both sequences are acquired with identical parameters.
- Region of Interest (ROI) Placement:
 - Liver ROIs: Draw three to five circular ROIs (~1-2 cm²) in the right lobe of the liver on an axial slice, carefully avoiding large vessels, artifacts, and focal lesions. Average the signal intensity (SI) from these ROIs to get SI_liver.
 - Spleen ROI: Draw a large ROI in the spleen, avoiding the hilum, to get SI_spleen.
 - Muscle ROI: Draw an ROI in a homogeneous section of the paraspinal muscle at the same slice level as the liver ROIs to get SI_muscle.
- Calculation of Indices:
 - Liver-to-Spleen Ratio (LSR):
 - $LSR = (\text{Average SI of liver in HBP}) / (\text{SI of spleen in HBP})$
 - Contrast Enhancement Index (CEI):
 - $CEI = (\text{Average SI of liver in HBP}) / (\text{SI of muscle in HBP})$
 - Note: Some studies normalize to pre-contrast muscle SI. Consistency within an experiment is key.[\[14\]](#)

Quantitative Data Summary

Table 1: Correlation of Liver Enhancement with Serum Bilirubin This table summarizes findings on the relationship between quantitative MRI indices and liver function parameters.

MRI Index	Liver Function Parameter	Correlation Coefficient (rho or r)	Significance (p-value)	Reference
Liver-to-Spleen Ratio (LSR)	Total Bilirubin	-0.215	< 0.001	[10]
Liver-to-Spleen Ratio (LSR)	Albumin	0.193	< 0.001	[10]
Liver-to-Spleen Ratio (LSR)	ALBI Score	Strong Negative Correlation	< 0.001	[9]
Contrast Enhancement Index (CEI)	Total Bilirubin	Significant Negative Correlation	0.002	[15]
Albumin-Bilirubin (ALBI) score is a composite marker of liver function.[20]				

Table 2: Predictive Value of Pre-Treatment MRI for Drug-Induced Hyperbilirubinemia This table shows how a low liver enhancement index can predict the likelihood of developing hyperbilirubinemia when taking certain drugs.

Drug	MRI Index Cutoff	Outcome Predicted	Odds Ratio (95% CI)	Significance (p-value)	Reference
Paritaprevir	CEI < 1.61	Hyperbilirubinemia (≥ 1.6 mg/dL)	9.08 (1.05–78.86)	0.046	[15]
Glecaprevir	CEI ≤ 1.71	Hyperbilirubinemia (Grade ≥ 2)	Not directly reported, but was an independent factor	0.046	[14] [21]
Simeprevir	CEI	Hyperbilirubinemia (≥ 1.6 mg/dL)	Significantly lower in patients who developed hyperbilirubinemia	0.009	[16]

Visualizations: Pathways and Workflows



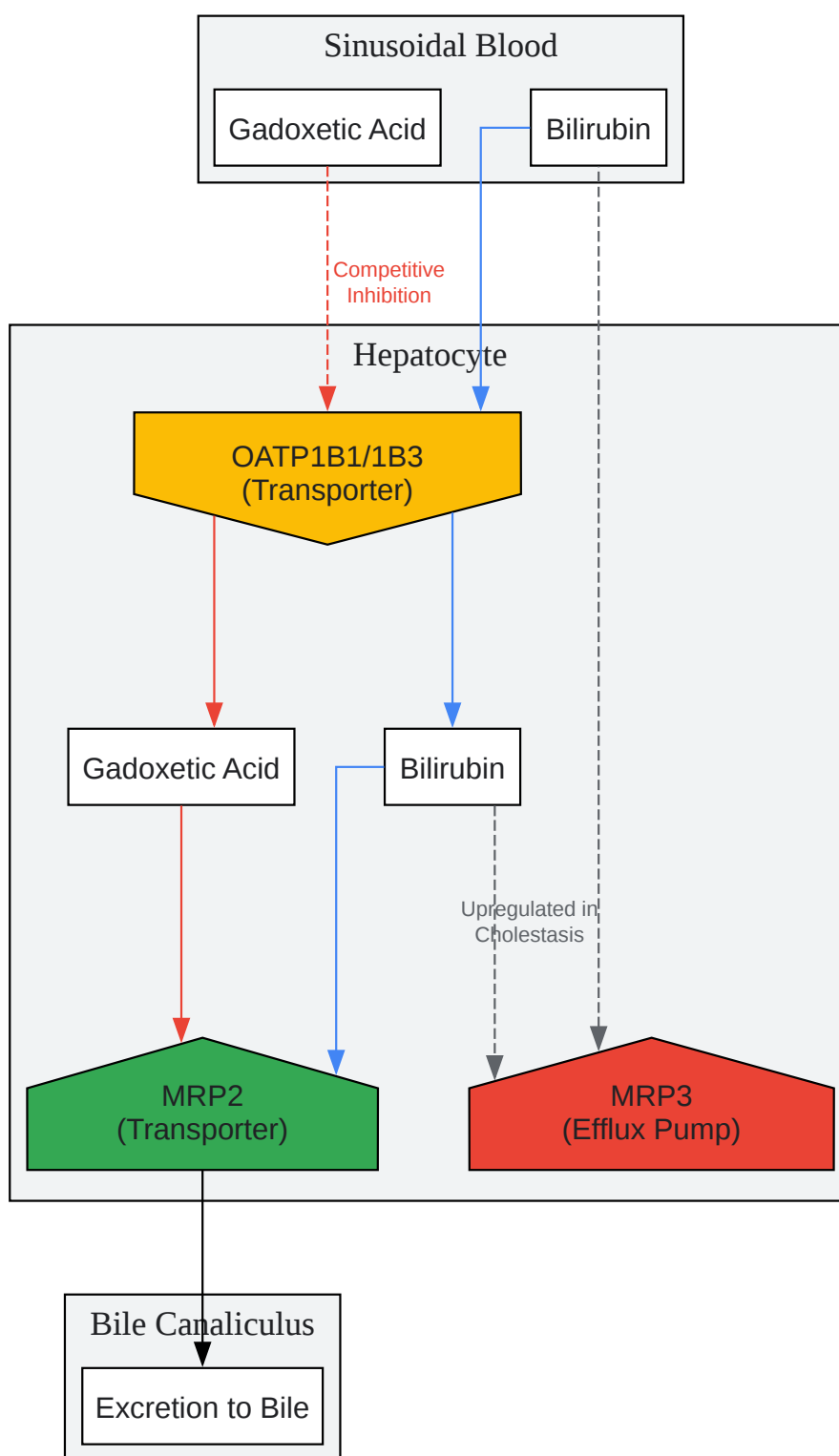

Gadoxetic Acid and Bilirubin Transport Pathway

[Click to download full resolution via product page](#)

Caption: Competitive uptake of Bilirubin and **Gadoxetic Acid** via OATP1B1/1B3 transporters.



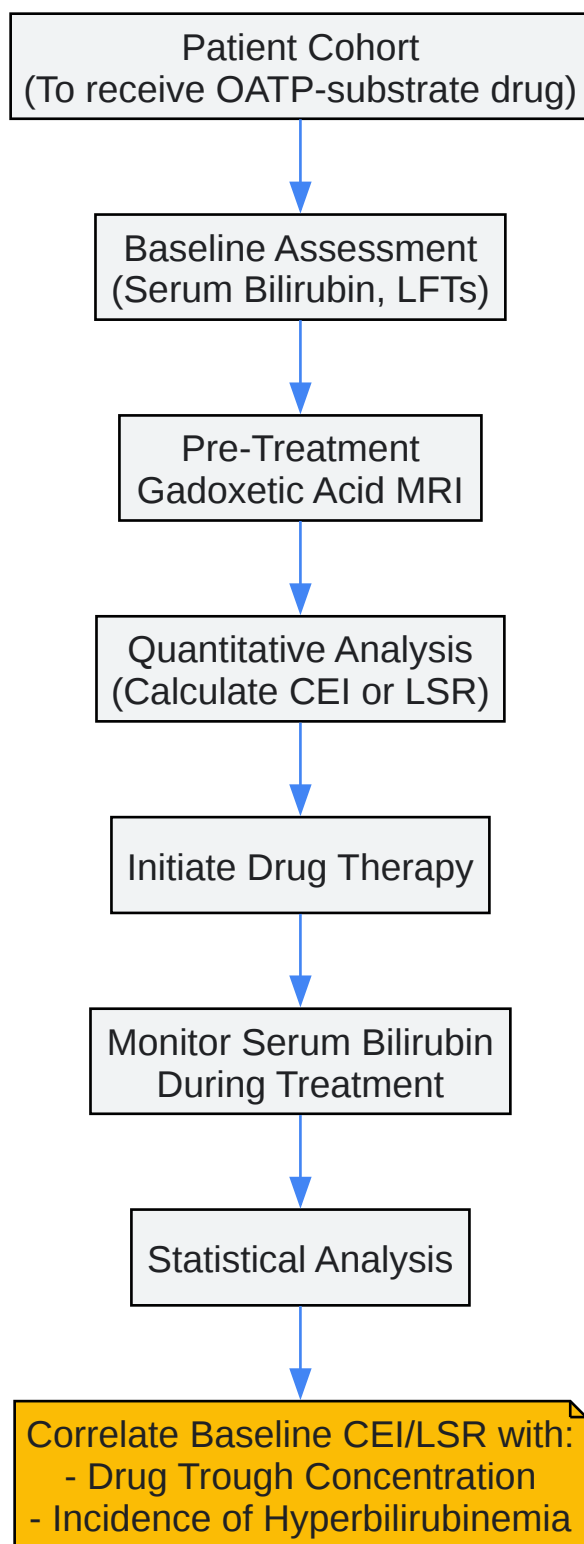

Workflow for Assessing Drug-Induced Hyperbilirubinemia

[Click to download full resolution via product page](#)

Caption: Experimental workflow to test if baseline MRI predicts drug-induced hyperbilirubinemia.



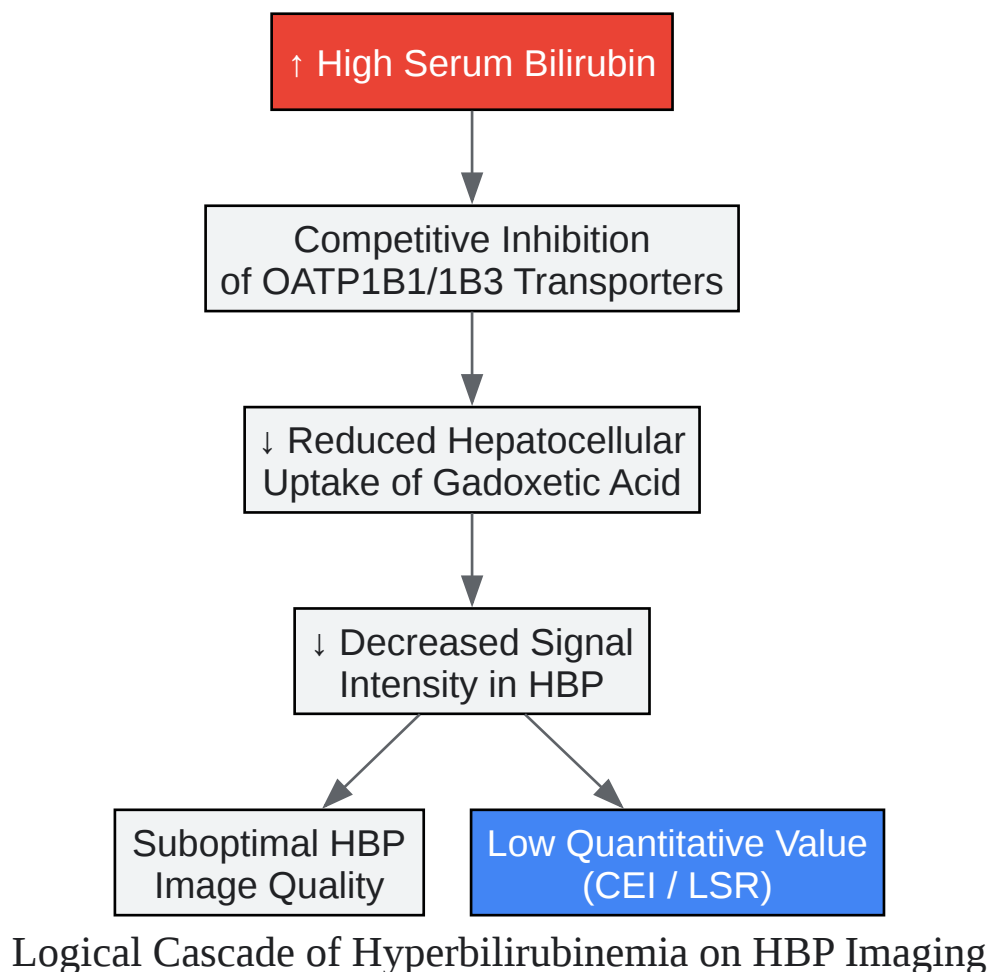

[Click to download full resolution via product page](#)

Caption: Cause-and-effect relationship between high bilirubin and poor MRI enhancement.

Need Custom Synthesis?

BenchChem offers custom synthesis for rare earth carbides and specific isotopic labeling.

Email: info@benchchem.com or [Request Quote Online](#).

References

- 1. Optimization of hepatobiliary phase imaging in gadoxetic acid-enhanced magnetic resonance imaging: a narrative review - Wang - Quantitative Imaging in Medicine and Surgery [qims.amegroups.org]
- 2. The role of gadoxetic acid as a paramagnetic contrast medium in the characterization and detection of focal liver lesions: a review - PMC [pmc.ncbi.nlm.nih.gov]
- 3. Quantification of liver function using gadoxetic acid-enhanced MRI - PMC [pmc.ncbi.nlm.nih.gov]
- 4. The roles of MRP2, MRP3, OATP1B1, and OATP1B3 in conjugated hyperbilirubinemia - PubMed [pubmed.ncbi.nlm.nih.gov]
- 5. Hepatobiliary MR Imaging with Gadolinium Based Contrast Agents - PMC [pmc.ncbi.nlm.nih.gov]
- 6. Gadoxetic acid-enhanced magnetic resonance imaging predicts hyperbilirubinemia induced by glecaprevir during hepatitis C virus treatment - PMC [pmc.ncbi.nlm.nih.gov]
- 7. researchgate.net [researchgate.net]
- 8. Liver-specific gadoxetic acid-enhanced magnetic resonance for focal lesion evaluation | Revista de Gastroenterología de México [revistagastroenterologiamexico.org]
- 9. Correlation of liver enhancement in gadoxetic acid-enhanced MRI with liver functions: a multicenter-multivendor analysis of hepatocellular carcinoma patients from SORAMIC trial - PMC [pmc.ncbi.nlm.nih.gov]
- 10. d-nb.info [d-nb.info]
- 11. Total Bilirubin Level as a Predictor of Suboptimal Image Quality of the Hepatobiliary Phase of Gadoxetic Acid-Enhanced MRI in Patients with Extrahepatic Bile Duct Cancer - PubMed [pubmed.ncbi.nlm.nih.gov]
- 12. researchgate.net [researchgate.net]
- 13. researchgate.net [researchgate.net]
- 14. Gadoxetic acid-enhanced magnetic resonance imaging predicts hyperbilirubinemia induced by glecaprevir during hepatitis C virus treatment - PubMed [pubmed.ncbi.nlm.nih.gov]
- 15. Gadoxetic acid-enhanced magnetic resonance imaging to predict paritaprevir-induced hyperbilirubinemia during treatment of hepatitis C - PMC [pmc.ncbi.nlm.nih.gov]
- 16. Gadoxetic Acid-Enhanced MR Imaging Predicts Simeprevir-Induced Hyperbilirubinemia During Hepatitis C Virus Treatment: A Pilot Study - PubMed [pubmed.ncbi.nlm.nih.gov]
- 17. Patterns of enhancement in the hepatobiliary phase of gadoxetic acid-enhanced MRI - PMC [pmc.ncbi.nlm.nih.gov]

- 18. pubs.rsna.org [pubs.rsna.org]
- 19. Hyperintense liver lesions on hepatobiliary phase of gadoxetic acid-enhanced magnetic resonance imaging: clinical insights and significance - PubMed [pubmed.ncbi.nlm.nih.gov]
- 20. Evaluation of liver function using hepatocyte uptake and T1 mapping indices in gadoxetic acid-enhanced magnetic resonance imaging: correlation with the albumin-bilirubin grading system - PMC [pmc.ncbi.nlm.nih.gov]
- 21. Gadoxetic acid-enhanced magnetic resonance imaging predicts hyperbilirubinemia induced by glecaprevir during hepatitis C virus treatment | CiNii Research [cir.nii.ac.jp]
- To cite this document: BenchChem. [Technical Support Center: Gadoxetic Acid Enhancement in the Presence of Hyperbilirubinemia]. BenchChem, [2025]. [Online PDF]. Available at: [<https://www.benchchem.com/product/b1262754#impact-of-hyperbilirubinemia-on-gadoxetic-acid-enhancement>]

Disclaimer & Data Validity:

The information provided in this document is for Research Use Only (RUO) and is strictly not intended for diagnostic or therapeutic procedures. While BenchChem strives to provide accurate protocols, we make no warranties, express or implied, regarding the fitness of this product for every specific experimental setup.

Technical Support: The protocols provided are for reference purposes. Unsure if this reagent suits your experiment? [[Contact our Ph.D. Support Team for a compatibility check](#)]

Need Industrial/Bulk Grade? [Request Custom Synthesis Quote](#)

BenchChem

Our mission is to be the trusted global source of essential and advanced chemicals, empowering scientists and researchers to drive progress in science and industry.

Contact

Address: 3281 E Guasti Rd
Ontario, CA 91761, United States
Phone: (601) 213-4426
Email: info@benchchem.com