

# Surgical Protocol for Unstable Weber C Fibula Fracture: Application Notes and Protocols

**Author:** BenchChem Technical Support Team. **Date:** December 2025

## Compound of Interest

Compound Name: SQ 27786

Cat. No.: B1681082

[Get Quote](#)

For Researchers, Scientists, and Drug Development Professionals

These application notes provide a comprehensive overview of the surgical management of unstable Weber C fibula fractures. The included protocols are based on current clinical literature and are intended to inform researchers and professionals in the field of orthopedic medicine and device development.

An unstable Weber C fracture, occurring above the ankle syndesmosis, represents a significant challenge due to the inherent instability of the ankle mortise.[1] Surgical intervention is typically required to restore anatomical alignment and joint stability, thereby minimizing the risk of long-term complications such as post-traumatic osteoarthritis.[2][3] The primary goal of surgical fixation is the anatomical reconstruction of the ankle mortise.[4]

## Data Presentation

The following tables summarize quantitative data from clinical studies regarding outcomes and complications associated with the surgical treatment of Weber C fibula fractures.

Table 1: Complication Rates Associated with Surgical Fixation of Ankle Fractures (Including Weber C)

Complication	Reported Rate	Notes
Overall Complications	26% - 36.0%	Includes a range of minor and major complications.[5][6]
Poor Wound Healing/Dehiscence	3.2% - 10%	Higher rates are associated with more severe, open fractures.[5][6]
Surgical Site Infection (SSI)	Superficial: 1.3% - 10%	Overall SSI rates in the literature vary from 1.4% to 13.0%.[3][6]
Deep: 3.4% - 6.8%		
Malunion	2.4% - 7%	[5][6]
Nonunion	3%	[5]
Implant Breakage (Syndesmotic Screw)	0.3% - 25%	Rate of screw fracture was 25% in one study.[6][7]
Reoperation	~21.7%	For various reasons including hardware removal, debridement, or arthrodesis.[6]

Table 2: Comparison of Syndesmotic Fixation Methods

Outcome Measure	Syndesmotic Screw (SS)	Suture-Button (SB) Fixation	Key Findings
Malreduction	~18.2% (mean rate)	Lower risk of malreduction reported in several studies. <a href="#">[3]</a> <a href="#">[8]</a>	No significant difference in some meta-analyses. <a href="#">[9]</a>
Implant Removal	80%	13%	Significantly lower rates of implant removal for SB fixation. <a href="#">[10]</a>
Complications (Overall)	Higher	Lower	SB fixation showed a statistically lower rate of local irritation and unplanned reoperation. <a href="#">[9]</a>
Functional Outcome Scores (AOFAS, OMAS)	Good	Significantly Better	A meta-analysis showed improved AOFAS and OMAS scores with SB fixation. <a href="#">[9]</a>

## Experimental Protocols

### Protocol 1: Standard Open Reduction and Internal Fixation (ORIF)

This protocol describes the standard surgical procedure for an unstable Weber C fibula fracture with associated syndesmotic injury.

#### 1. Preoperative Planning:

- Obtain anteroposterior (AP), lateral, and mortise view radiographs of the injured ankle.
- A CT scan may be utilized for complex fractures to better visualize the fracture pattern and for surgical planning.[\[2\]](#)

- Assess the patient's soft tissue condition. Surgery may be delayed to allow for swelling to subside.

## 2. Patient Positioning and Anesthesia:

- The patient is placed in the supine position on the operating table.[\[11\]](#)
- A bump is placed under the ipsilateral hip to internally rotate the leg.[\[11\]](#)
- General or spinal anesthesia is administered.
- A tourniquet is applied to the proximal thigh.[\[11\]](#)

## 3. Surgical Approach:

- If a medial malleolus fracture is present, it is typically addressed first to improve ankle stability.[\[12\]](#)
- A direct lateral or posterolateral approach is used for the fibular fracture. The incision for a lateral approach should be placed more posteriorly to facilitate the potential insertion of a syndesmotic screw.[\[11\]](#)[\[12\]](#)

## 4. Fracture Reduction and Fixation:

- Fibula:
- The fibular fracture is exposed and anatomically reduced, ensuring restoration of length, alignment, and rotation.
- Fixation is achieved using a plate (e.g., one-third tubular plate, locking plate) and screws. For oblique fractures, a lag screw may be placed followed by a neutralization plate.[\[11\]](#)[\[13\]](#)
- Medial Malleolus (if applicable):
- The fracture is reduced and typically fixed with two partially threaded 4.0 mm cancellous screws.[\[11\]](#)

## 5. Syndesmosis Assessment and Fixation:

- After fixation of the bony fractures, the stability of the syndesmosis is assessed intraoperatively using an external rotation stress test (Cotton test) under fluoroscopy.[\[12\]](#)
- If instability is confirmed (widening of the tibiofibular clear space), syndesmotic fixation is performed.
- Screw Fixation: One or two 3.5 mm or 4.5 mm cortical screws are placed through the fibula and into the tibia, engaging 3 or 4 cortices. The screws are typically inserted 2-5 cm proximal to the ankle joint.[\[7\]](#)[\[14\]](#)

- Suture-Button Fixation: A suture-button device is placed across the syndesmosis according to the manufacturer's instructions. This provides dynamic fixation.[15]

#### 6. Closure and Postoperative Management:

- The surgical incisions are closed in layers.
- The ankle is immobilized in a splint or cast.
- A standard postoperative protocol is followed, which typically includes a period of non-weight-bearing for approximately 6 weeks, followed by a gradual progression to full weight-bearing.[16][17] Early range of motion exercises may be initiated once the wound is stable.[17]

## Protocol 2: Syndesmosis-Only Fixation

This protocol is a variation for specific Weber C fracture patterns where the fibular fracture is expected to heal without direct fixation, provided the syndesmosis is stabilized.[4][14]

#### 1. Preoperative Planning and Patient Positioning:

- Same as Protocol 1. The key intraoperative requirement is that fibular length can be restored without direct fixation.[4][14]

#### 2. Surgical Procedure:

- If a medial malleolar fracture is present, it is fixed first.[4]
- A percutaneous or mini-open lateral incision is made over the distal tibiofibular joint.[13][14]
- The syndesmosis is anatomically reduced under fluoroscopic guidance. A reduction clamp is used to hold the reduction.[4][14]
- Fixation is achieved with one or two syndesmotic screws (typically 3.5 mm cortical screws) or a suture-button device, as described in Protocol 1.[4][14]

#### 3. Closure and Postoperative Management:

- The small incision is closed.
- Postoperative management is similar to Protocol 1, with an initial non-weight-bearing period of approximately 6 weeks.[2][14] The syndesmotic screw may be removed at 8-12 weeks, after there is radiographic evidence of fibular fracture healing.[4][14]

## Mandatory Visualization





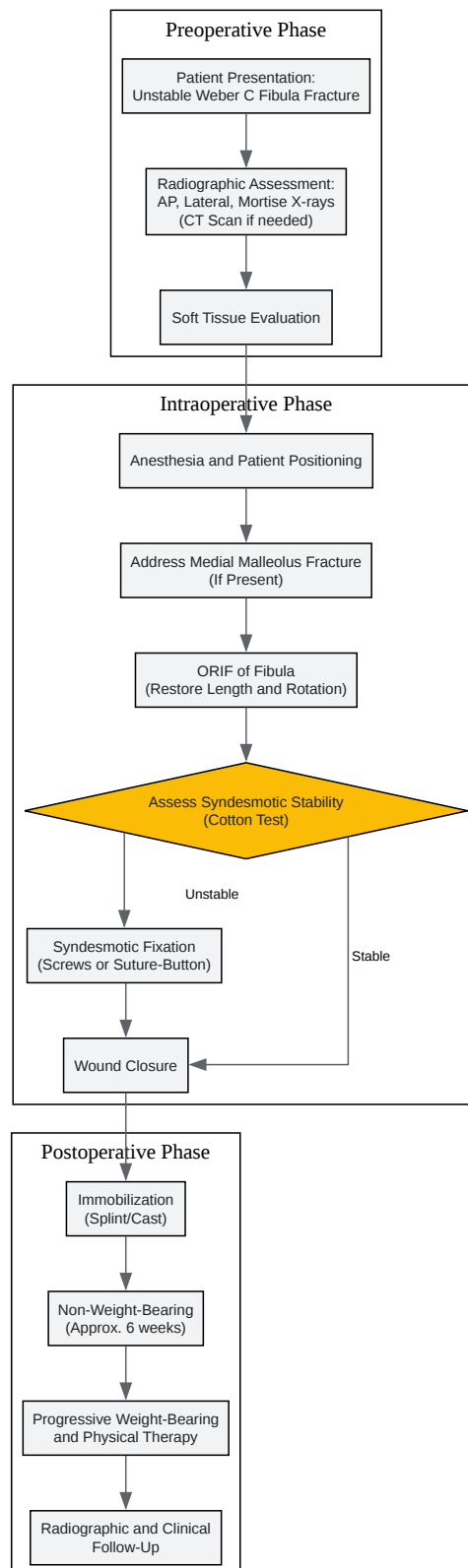

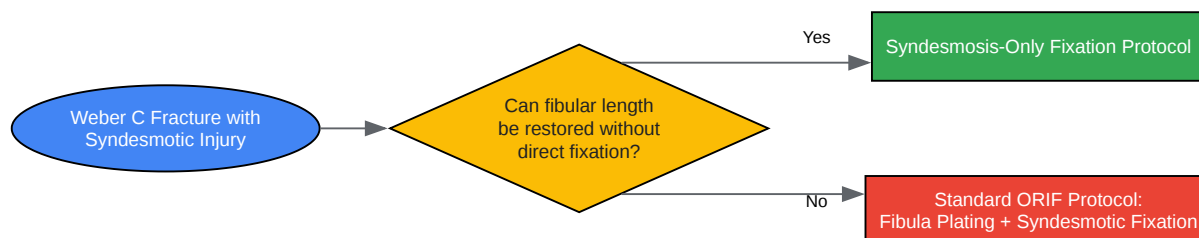

[Click to download full resolution via product page](#)

### Need Custom Synthesis?

BenchChem offers custom synthesis for rare earth carbides and specific isotopic labeling.

Email: [info@benchchem.com](mailto:info@benchchem.com) or [Request Quote Online](#).

## References

- 1. researchgate.net [researchgate.net]
- 2. Evaluation of the syndesmotic-only fixation for Weber-C ankle fractures with syndesmotic injury. - Post - Orthobullets [orthobullets.com]
- 3. Suture-Button Versus Syndesmotic Screw Fixation of Ankle Fractures: A Comparative Retrospective Review Over One Year - PMC [pmc.ncbi.nlm.nih.gov]
- 4. Syndesmotic-Only Fixation for Weber-C Ankle Fractures [ota.org]
- 5. actaorthopaedica.be [actaorthopaedica.be]
- 6. Postoperative Complications and Reoperation Rates Following Open Reduction and Internal Fixation of Ankle Fracture - PMC [pmc.ncbi.nlm.nih.gov]
- 7. Weber C ankle fractures: a retrospective audit of screw number, size, complications, and retrieval rates - PubMed [pubmed.ncbi.nlm.nih.gov]
- 8. researchgate.net [researchgate.net]
- 9. Comparison of Suture Button and Syndesmotic Screw for Ankle Syndesmotic Injuries: A Meta-analysis of Randomized Controlled Trials - PMC [pmc.ncbi.nlm.nih.gov]
- 10. Suture-button Versus Screw Fixation in Adolescent Syndesmotic Injuries: Functional Outcomes and Maintenance of Reduction - PubMed [pubmed.ncbi.nlm.nih.gov]



- 11. [wheelessonline.com](http://wheelessonline.com) [[wheelessonline.com](http://wheelessonline.com)]
- 12. ORIF for Suprasyndesmotoc, simple fibular fracture, medial injury, +/- posterior fracture [[surgeryreference.aofoundation.org](http://surgeryreference.aofoundation.org)]
- 13. [redalyc.org](http://redalyc.org) [[redalyc.org](http://redalyc.org)]
- 14. Evaluation of the syndesmotoc-only fixation for Weber-C ankle fractures with syndesmotoc injury - PMC [[pmc.ncbi.nlm.nih.gov](http://pmc.ncbi.nlm.nih.gov)]
- 15. [youtube.com](http://youtube.com) [[youtube.com](http://youtube.com)]
- 16. [toportho.com](http://toportho.com) [[toportho.com](http://toportho.com)]
- 17. [robertduerrmd.com](http://robertduerrmd.com) [[robertduerrmd.com](http://robertduerrmd.com)]
- To cite this document: BenchChem. [Surgical Protocol for Unstable Weber C Fibula Fracture: Application Notes and Protocols]. BenchChem, [2025]. [Online PDF]. Available at: [<https://www.benchchem.com/product/b1681082#surgical-protocol-for-unstable-weber-c-fibula-fracture>]

---

#### Disclaimer & Data Validity:

The information provided in this document is for Research Use Only (RUO) and is strictly not intended for diagnostic or therapeutic procedures. While BenchChem strives to provide accurate protocols, we make no warranties, express or implied, regarding the fitness of this product for every specific experimental setup.

**Technical Support:** The protocols provided are for reference purposes. Unsure if this reagent suits your experiment? [[Contact our Ph.D. Support Team for a compatibility check](#)]

**Need Industrial/Bulk Grade?** [Request Custom Synthesis Quote](#)

## BenchChem

Our mission is to be the trusted global source of essential and advanced chemicals, empowering scientists and researchers to drive progress in science and industry.

#### Contact

Address: 3281 E Guasti Rd  
Ontario, CA 91761, United States  
Phone: (601) 213-4426  
Email: [info@benchchem.com](mailto:info@benchchem.com)