

Navigating the Diagnostic Maze of Hyperaldosteronism: A Comparative Guide to 19-Iodocholesterol Scintigraphy

Author: BenchChem Technical Support Team. **Date:** December 2025

Compound of Interest

Compound Name: 19-Iodocholesterol 3-acetate

Cat. No.: B1208695

[Get Quote](#)

For researchers, scientists, and drug development professionals, the accurate diagnosis and lateralization of primary hyperaldosteronism are critical for effective treatment and improved patient outcomes. This guide provides an in-depth evaluation of 19-iodocholesterol scintigraphy, comparing its performance against other key diagnostic modalities, supported by experimental data and detailed protocols.

Primary aldosteronism, a common cause of secondary hypertension, is characterized by the excessive production of aldosterone. The two primary causes are aldosterone-producing adenomas (APA) and bilateral adrenal hyperplasia (BAH). Distinguishing between these is crucial as APAs are often curable with unilateral adrenalectomy, while BAH requires lifelong medical therapy. This distinction relies on accurate diagnostic and lateralization techniques.

This guide focuses on the utility of 19-iodocholesterol, a radioiodinated cholesterol analog also known as NP-59, in the diagnostic workup of hyperaldosteronism. We will compare its performance with the current gold standard, Adrenal Venous Sampling (AVS), and the widely used anatomical imaging modality, Computed Tomography (CT).

Performance Comparison of Diagnostic Modalities

The choice of diagnostic modality in primary aldosteronism hinges on a balance of accuracy, invasiveness, and availability. Below is a summary of the performance of 19-iodocholesterol (NP-59) scintigraphy, Adrenal Venous Sampling (AVS), and Computed Tomography

(CT)/Magnetic Resonance Imaging (MRI) in the diagnosis and lateralization of aldosterone-producing adenomas.

Diagnostic Modality	Sensitivity	Specificity	Positive Predictive Value (PPV)	Negative Predictive Value (NPV)
19-Iodocholesterol (NP-59) Scintigraphy	83.3% - 90.9% ^{[1][2]}	44.4% - 100% ^{[1][3][4]}	83.3% - 97.6% ^{[1][2][5]}	77.78% (for CT/MRI) ^[6]
NP-59 with SPECT/CT	85.0% ^[1]	60.0% ^[1]	89.5% ^[1]	Not Reported
Adrenal Venous Sampling (AVS)	90% - 100% ^{[7][8]}	50% - 100% ^{[6][7][9]}	60% - 100% ^[6]	100% ^[6]
CT/MRI	66.67% - 87% ^{[6][10]}	82% - 93% ^[10]	80% - 85% ^{[5][6]}	77.78% ^[6]

Note: The reported performance metrics can vary between studies due to differences in patient populations, study design, and interpretive criteria.

Experimental Protocols

Detailed and standardized protocols are essential for reproducible and reliable diagnostic results.

19-Iodocholesterol (NP-59) Scintigraphy with Dexamethasone Suppression

This functional imaging technique assesses the adrenal cortex's cholesterol uptake and steroid synthesis activity. Dexamethasone is administered to suppress ACTH-dependent cholesterol uptake in normal adrenal tissue, thereby enhancing the visualization of autonomous aldosterone production.

Patient Preparation:

- **Thyroid Blockade:** To prevent uptake of free radioiodine by the thyroid gland, patients are administered a saturated solution of potassium iodide (SSKI) or Lugol's solution, starting before the tracer injection and continuing for the duration of the study.
- **Dexamethasone Suppression:** Dexamethasone is administered orally for several days (typically 7) before and after the NP-59 injection to suppress pituitary ACTH production. A common regimen is 1 mg of dexamethasone every 6 hours.[\[11\]](#)
- **Medication Review:** Antihypertensive medications that can interfere with the renin-angiotensin-aldosterone system (e.g., spironolactone, eplerenone, ACE inhibitors, ARBs, diuretics) should be discontinued for an appropriate period before the test, as determined by the referring physician.[\[12\]](#)

Imaging Protocol:

- **Tracer Administration:** 1 mCi (37 MBq) of ^{131}I -6 β -iodomethyl-19-norcholesterol (NP-59) is injected intravenously.[\[1\]](#)
- **Imaging Schedule:** Planar anterior and posterior images of the adrenal glands are typically acquired on days 3, 4, and 5 post-injection.[\[1\]](#)
- **SPECT/CT (Optional but Recommended):** Single-photon emission computed tomography combined with a low-dose CT scan can be performed to improve lesion localization and diagnostic accuracy by providing anatomical context to the functional data.[\[1\]](#)[\[13\]](#)

Data Interpretation:

- **Unilateral Disease (APA):** Early and focal uptake of NP-59 in one adrenal gland (before day 5) with suppressed uptake in the contralateral gland is indicative of an aldosterone-producing adenoma.[\[1\]](#)
- **Bilateral Disease (BAH):** Symmetrical or asymmetrical bilateral uptake of the tracer suggests bilateral adrenal hyperplasia.[\[1\]](#)
- **Negative Scan:** No significant adrenal uptake may indicate suppressed adrenal function or a non-functioning adenoma.

Adrenal Venous Sampling (AVS)

AVS is an invasive procedure considered the gold standard for lateralizing aldosterone production. It involves catheterizing the adrenal veins to directly measure aldosterone and cortisol concentrations.

Patient Preparation:

- **Medication Adjustment:** Similar to NP-59 scintigraphy, interfering medications are typically withdrawn. Patients should maintain an unrestricted sodium diet.[\[14\]](#)
- **Potassium Correction:** Hypokalemia should be corrected before the procedure as it can suppress aldosterone secretion.[\[14\]](#)
- **Imaging Review:** A recent adrenal CT or MRI is reviewed to assess adrenal anatomy and venous drainage, which can be variable.[\[14\]](#)[\[15\]](#)

Sampling Protocol:

- **Catheterization:** An experienced interventional radiologist inserts a catheter, typically through the femoral vein, and sequentially cannulates both the right and left adrenal veins under fluoroscopic guidance.[\[15\]](#)[\[16\]](#)
- **Cosyntropin (ACTH) Stimulation (Optional):** A continuous infusion of cosyntropin may be administered to minimize stress-induced fluctuations in aldosterone secretion and to maximize the cortisol gradient between the adrenal and peripheral veins, which helps confirm successful catheter placement.[\[14\]](#)
- **Blood Sampling:** Blood samples are drawn from both adrenal veins and a peripheral vein (e.g., inferior vena cava or femoral vein) for the measurement of aldosterone and cortisol.[\[15\]](#)[\[16\]](#)

Data Interpretation:

- **Confirmation of Successful Cannulation (Selectivity Index):** The ratio of cortisol in the adrenal vein to the peripheral vein is calculated. A ratio greater than a predefined cutoff (e.g., >2:1

without ACTH stimulation, >3-5:1 with ACTH stimulation) confirms successful catheter placement.[17]

- Determination of Lateralization (Lateralization Index): The aldosterone-to-cortisol ratio from the dominant adrenal vein is compared to that of the non-dominant side. A lateralization index exceeding a certain threshold (e.g., >2 without ACTH stimulation, >4 with ACTH stimulation) indicates unilateral aldosterone excess.[17]

Visualizing the Diagnostic Pathway and Underlying Biology

To better understand the context of these diagnostic tests, the following diagrams illustrate the diagnostic workflow for primary aldosteronism and the signaling pathway for aldosterone synthesis.



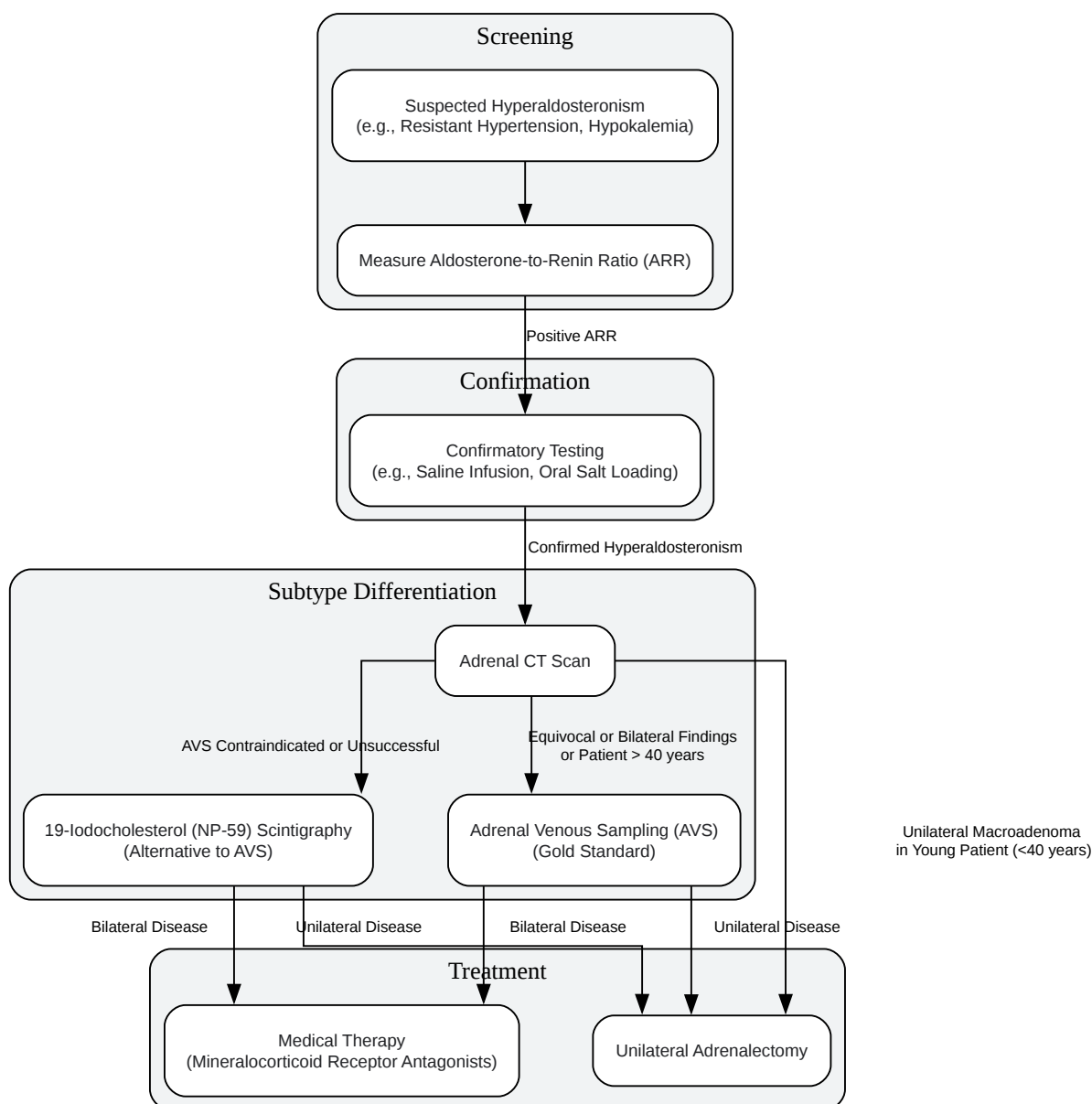

[Click to download full resolution via product page](#)

Caption: Diagnostic workflow for primary hyperaldosteronism.



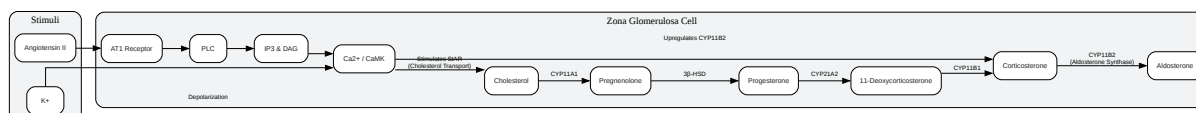

[Click to download full resolution via product page](#)

Caption: Simplified aldosterone synthesis signaling pathway.

Concluding Remarks

The evaluation of 19-iodocholesterol (NP-59) scintigraphy reveals it to be a valuable, non-invasive tool in the diagnostic algorithm for primary hyperaldosteronism, particularly when Adrenal Venous Sampling is contraindicated, unsuccessful, or unavailable. While AVS remains the gold standard for lateralization due to its high sensitivity and specificity, NP-59 scintigraphy, especially when enhanced with SPECT/CT, offers good diagnostic accuracy. Anatomical imaging with CT or MRI is essential for initial localization and ruling out adrenal carcinoma but is less reliable for functional characterization. The choice of diagnostic modality should be guided by a multidisciplinary team, considering the individual patient's clinical presentation, comorbidities, and the technical expertise available at the institution. Future research should continue to refine non-invasive imaging techniques to improve their accuracy and potentially reduce the reliance on invasive procedures like AVS.

Need Custom Synthesis?

BenchChem offers custom synthesis for rare earth carbides and specific isotopic labeling.

Email: info@benchchem.com or [Request Quote Online](#).

References

- 1. Diagnostic value of adrenal iodine-131 6-beta-iodomethyl-19-norcholesterol scintigraphy for primary aldosteronism: a retrospective study at a medical center in North Taiwan - PMC [pmc.ncbi.nlm.nih.gov]
- 2. NP-59 test for preoperative localization of primary hyperaldosteronism - PubMed [pubmed.ncbi.nlm.nih.gov]
- 3. 131I-6 β -iodomethyl-19-norcholesterol adrenal scintigraphy as an alternative to adrenal venous sampling in differentiating aldosterone-producing adenoma from bilateral idiopathic hyperaldosteronism - PubMed [pubmed.ncbi.nlm.nih.gov]
- 4. 131I-6 β -iodomethyl-19-norcholesterol adrenal scintigraphy as an alternative to adrenal venous sampling in differentiating aldosterone-producing adenoma from bilateral idiopathic hyperaldosteronism | Semantic Scholar [semanticscholar.org]
- 5. Non-invasive adrenal imaging in primary aldosteronism. Sensitivity and positive predictive value of radiocholesterol scintigraphy, CT scan and MRI - PubMed [pubmed.ncbi.nlm.nih.gov]
- 6. Diagnostic Efficacy of CT/MR Imaging and Adrenal Vein Sampling for Localization of Aldosterone-producing Adrenal Adenomas in Primary Aldosteronism | The ASEAN Journal of Radiology [asean-journal-radiology.org]
- 7. Laboratory Diagnostics of Primary Hyperaldosteronism and its Peculiarities (Literature Review) - PMC [pmc.ncbi.nlm.nih.gov]
- 8. Adrenal venous sampling in primary hyperaldosteronism: correlation of hormone indices and collimated C-arm CT findings - PMC [pmc.ncbi.nlm.nih.gov]
- 9. Adrenal vein sampling may not be a gold-standard diagnostic test in primary aldosteronism: final diagnosis depends upon which interpretation rule is used. Variable interpretation of adrenal vein sampling - PubMed [pubmed.ncbi.nlm.nih.gov]
- 10. Diagnostic performance of CT versus MR in detecting aldosterone-producing adenoma in primary hyperaldosteronism (Conn's syndrome) - PubMed [pubmed.ncbi.nlm.nih.gov]
- 11. researchgate.net [researchgate.net]
- 12. droracle.ai [droracle.ai]
- 13. Diagnostic Value of I-131 NP-59 SPECT/CT Scintigraphy in Patients with Subclinical or Atypical Features of Primary Aldosteronism - PMC [pmc.ncbi.nlm.nih.gov]
- 14. Adrenal vein sampling: technique and protocol, a systematic review - PMC [pmc.ncbi.nlm.nih.gov]
- 15. radiopaedia.org [radiopaedia.org]
- 16. hopkinsmedicine.org [hopkinsmedicine.org]

- 17. e-enm.org [e-enm.org]
- To cite this document: BenchChem. [Navigating the Diagnostic Maze of Hyperaldosteronism: A Comparative Guide to 19-Iodocholesterol Scintigraphy]. BenchChem, [2025]. [Online PDF]. Available at: [<https://www.benchchem.com/product/b1208695#evaluation-of-19-iodocholesterol-for-diagnosing-hyperaldosteronism>]

Disclaimer & Data Validity:

The information provided in this document is for Research Use Only (RUO) and is strictly not intended for diagnostic or therapeutic procedures. While BenchChem strives to provide accurate protocols, we make no warranties, express or implied, regarding the fitness of this product for every specific experimental setup.

Technical Support: The protocols provided are for reference purposes. Unsure if this reagent suits your experiment? [[Contact our Ph.D. Support Team for a compatibility check](#)]

Need Industrial/Bulk Grade? [Request Custom Synthesis Quote](#)

BenchChem

Our mission is to be the trusted global source of essential and advanced chemicals, empowering scientists and researchers to drive progress in science and industry.

Contact

Address: 3281 E Guasti Rd
Ontario, CA 91761, United States
Phone: (601) 213-4426
Email: info@benchchem.com