

# Mebrofenin Imaging: A Comprehensive Guide for the Diagnosis of Acute Cholecystitis

**Author:** BenchChem Technical Support Team. **Date:** December 2025

## Compound of Interest

Compound Name: *Mebrofenin*

Cat. No.: *B129125*

[Get Quote](#)

Application Notes and Protocols for Researchers, Scientists, and Drug Development Professionals

## Introduction

Hepatobiliary scintigraphy using Technetium-99m (99mTc)-labeled **Mebrofenin** is a highly sensitive and specific functional imaging modality for the diagnosis of acute cholecystitis. This technique, also known as a HIDA (Hepatobiliary Iminodiacetic Acid) scan, assesses the function of the hepatocytes and the patency of the biliary system. In cases of acute cholecystitis, the cystic duct is typically obstructed, preventing the radiotracer from entering the gallbladder, which is the key diagnostic indicator. These application notes provide a detailed overview of the protocols and data supporting the use of **Mebrofenin** imaging in this clinical context.

## Principle of the Method

**Mebrofenin**, an iminodiacetic acid derivative, is labeled with 99mTc and administered intravenously. The radiopharmaceutical is taken up by hepatocytes and excreted into the biliary system, following the natural flow of bile. A gamma camera detects the distribution of the radiotracer over time, providing a dynamic visualization of hepatic function, biliary drainage, and gallbladder filling. The primary diagnostic criterion for acute cholecystitis is the non-visualization of the gallbladder within a specified timeframe after radiotracer administration, despite adequate hepatic uptake and excretion into the common bile duct and small intestine.

[\[1\]](#)[\[2\]](#)[\[3\]](#)

## Diagnostic Accuracy

**Mebrofenin** imaging demonstrates high diagnostic accuracy for acute cholecystitis. The sensitivity of the technique is reported to be between 95-100%, with a specificity ranging from 81-100%. False-positive results can occur in patients on total parenteral nutrition, those with prolonged fasting (greater than 24 hours), or severe intercurrent illness.

Diagnostic Parameter	Reported Value (%)
Sensitivity	95 - 100
Specificity	81 - 100
Positive Predictive Value	High (specific values vary by study)
Negative Predictive Value	High (specific values vary by study)

## Experimental Protocols

### Patient Preparation

Proper patient preparation is crucial for the accuracy of the **Mebrofenin** scan.

- **Fasting:** The patient must be fasting for a minimum of 2-6 hours prior to the study to ensure a baseline state of the gallbladder. Prolonged fasting (over 24 hours) should be avoided as it can lead to a full, static gallbladder, preventing radiotracer entry and causing a false-positive result.
- **Medication Review:** Opiate analgesics (e.g., morphine, hydromorphone) should be discontinued for at least 6-12 hours before the scan as they can cause spasm of the sphincter of Oddi, leading to delayed biliary excretion and potential false-positive results.
- **Pre-treatment for Prolonged Fasting:** In patients who have been fasting for more than 24 hours or are on total parenteral nutrition, pre-treatment with cholecystokinin (CCK) or a CCK analog like sincalide is recommended. This stimulates gallbladder contraction and empties it of sludge, making it receptive to filling with the radiolabeled bile.
  - **Sincalide Administration:** Administer 0.02 µg/kg of sincalide intravenously over 30-60 minutes. The **Mebrofenin** injection can be initiated 15-60 minutes after the completion of

the sincalide infusion.

## Radiopharmaceutical

- Agent:  $^{99m}\text{Tc}$ -**Mebrofenin**
- Adult Dose: 3-5 mCi (111-185 MBq) administered intravenously. The dose may be increased in patients with hyperbilirubinemia.

## Imaging Protocol

- Instrumentation: A large field-of-view gamma camera equipped with a low-energy, high-resolution collimator is used.
- Patient Positioning: The patient is positioned supine on the imaging table.
- Image Acquisition:
  - Dynamic Imaging: Continuous dynamic imaging (e.g., 1 minute per frame) is initiated immediately after the intravenous injection of  $^{99m}\text{Tc}$ -**Mebrofenin** for 60 minutes. The anterior view is standard.
  - Static Imaging: Static images in the anterior, right lateral, and left anterior oblique views may be acquired at the end of the initial 60-minute imaging period to better delineate the gallbladder from the duodenum and common bile duct.
- Delayed Imaging: If the gallbladder is not visualized within 60 minutes, delayed imaging at 3-4 hours post-injection is performed.
- Pharmacological Intervention (Morphine Augmentation): If the gallbladder is still not visualized after 60 minutes, morphine sulfate can be administered to augment the diagnosis. Morphine causes a transient constriction of the sphincter of Oddi, increasing pressure within the common bile duct and facilitating the filling of the gallbladder if the cystic duct is patent.
  - Morphine Administration: 0.04 mg/kg of morphine sulfate is administered intravenously.
  - Post-Morphine Imaging: Dynamic imaging is continued for an additional 30 minutes following morphine administration.

## Image Interpretation

- **Normal Study:** The liver demonstrates prompt uptake of the radiotracer, with visualization of the common bile duct, gallbladder, and passage of the tracer into the small intestine within 60 minutes.
- **Acute Cholecystitis:** The liver shows good uptake and excretion of the radiotracer into the common bile duct and small intestine, but there is persistent non-visualization of the gallbladder, even on delayed images or after morphine administration.
- **Chronic Cholecystitis:** The gallbladder may be visualized, but often with a delay (i.e., after 60 minutes). The gallbladder ejection fraction (GBEF), measured after CCK administration, is often reduced (<35-40%).
- **Common Bile Duct Obstruction:** There is visualization of the liver and intrahepatic ducts, but no passage of the radiotracer into the small intestine. The gallbladder may or may not be visualized depending on the location of the obstruction.

## Visualization of Workflows and Pathways



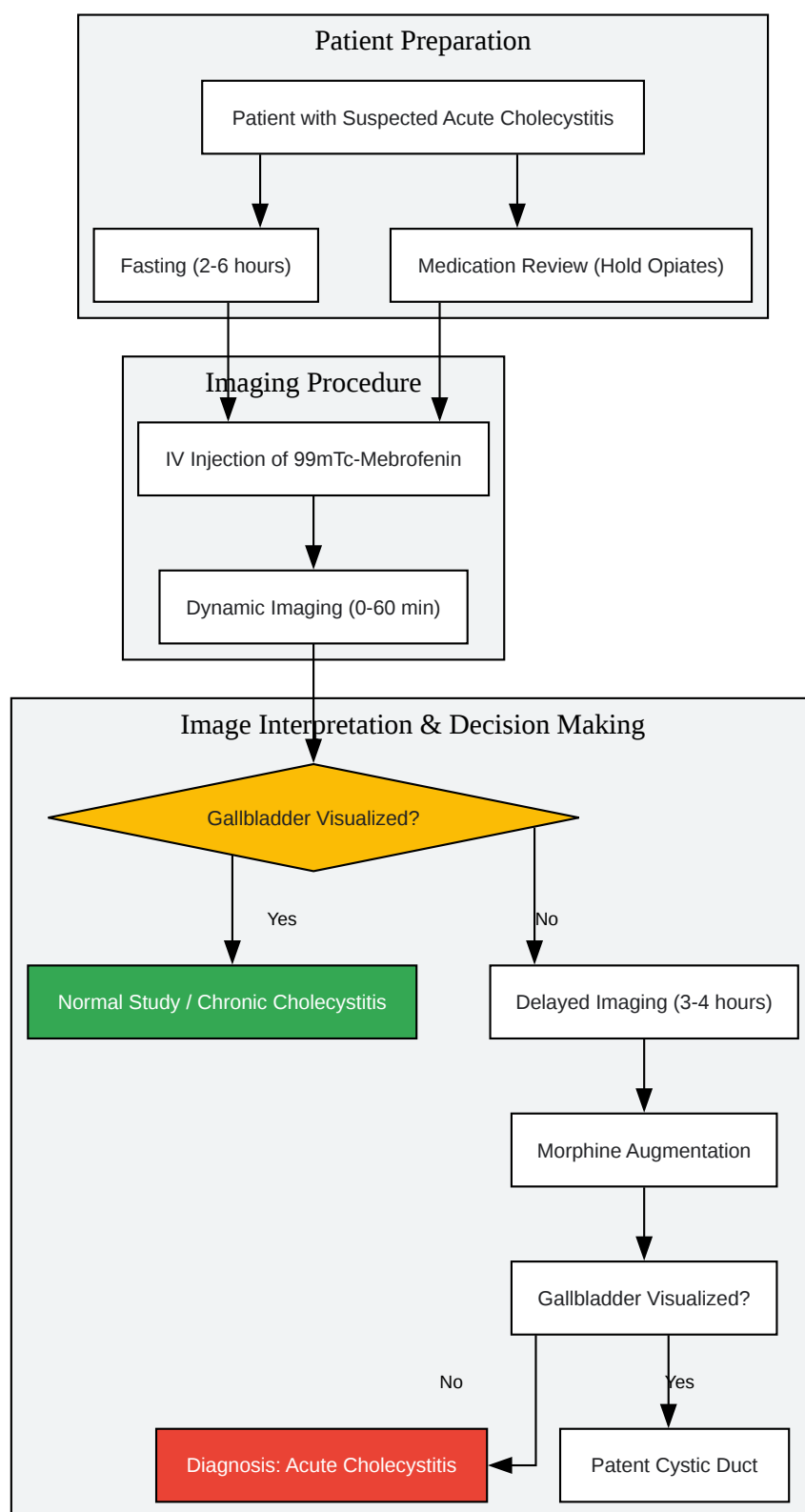

[Click to download full resolution via product page](#)

Caption: Experimental workflow for **Mebrofenin** imaging in the diagnosis of acute cholecystitis.



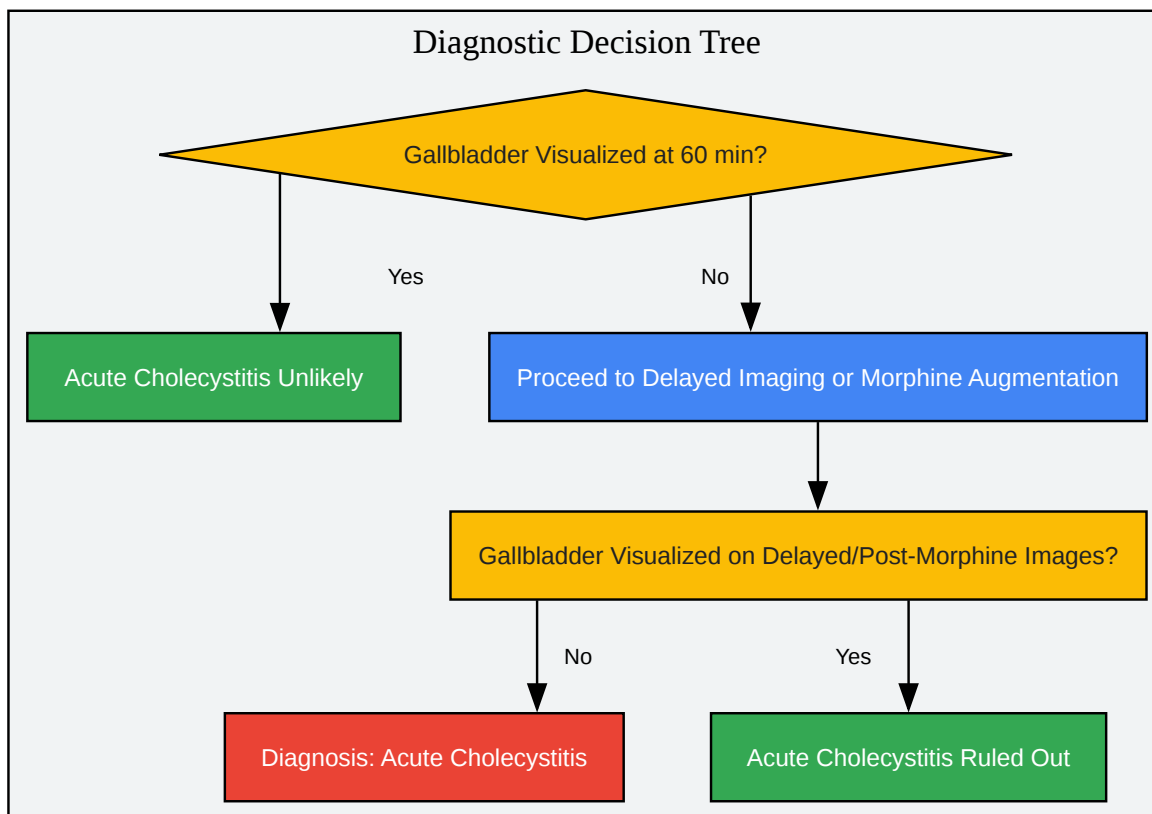

[Click to download full resolution via product page](#)

Caption: Logical relationship for the diagnosis of acute cholecystitis using **Mebrofenin** imaging.

#### Need Custom Synthesis?

BenchChem offers custom synthesis for rare earth carbides and specific isotopic labeling.

Email: [info@benchchem.com](mailto:info@benchchem.com) or [Request Quote Online](#).

## References

- 1. [my.clevelandclinic.org](http://my.clevelandclinic.org) [[my.clevelandclinic.org](http://my.clevelandclinic.org)]
- 2. Hepatobiliary Iminodiacetic Acid Scan - StatPearls - NCBI Bookshelf [[ncbi.nlm.nih.gov](http://ncbi.nlm.nih.gov)]
- 3. [radiopaedia.org](http://radiopaedia.org) [[radiopaedia.org](http://radiopaedia.org)]

- To cite this document: BenchChem. [Mebrofenin Imaging: A Comprehensive Guide for the Diagnosis of Acute Cholecystitis]. BenchChem, [2025]. [Online PDF]. Available at: [\[https://www.benchchem.com/product/b129125#mebrofenin-imaging-for-diagnosis-of-acute-cholecystitis\]](https://www.benchchem.com/product/b129125#mebrofenin-imaging-for-diagnosis-of-acute-cholecystitis)

---

**Disclaimer & Data Validity:**

The information provided in this document is for Research Use Only (RUO) and is strictly not intended for diagnostic or therapeutic procedures. While BenchChem strives to provide accurate protocols, we make no warranties, express or implied, regarding the fitness of this product for every specific experimental setup.

**Technical Support:** The protocols provided are for reference purposes. Unsure if this reagent suits your experiment? [[Contact our Ph.D. Support Team for a compatibility check](#)]

**Need Industrial/Bulk Grade?** [Request Custom Synthesis Quote](#)

## BenchChem

Our mission is to be the trusted global source of essential and advanced chemicals, empowering scientists and researchers to drive progress in science and industry.

### Contact

Address: 3281 E Guasti Rd  
Ontario, CA 91761, United States  
Phone: (601) 213-4426  
Email: [info@benchchem.com](mailto:info@benchchem.com)