

# Introduction: IPMN and the Significance of Mucins

**Author:** BenchChem Technical Support Team. **Date:** December 2025

## Compound of Interest

Compound Name: ITMN 4077

Cat. No.: B10855144

[Get Quote](#)

Intraductal Papillary Mucinous Neoplasms (IPMNs) are cystic, mucin-producing tumors originating from the epithelial cells of the pancreatic ducts.[1] They are recognized as significant precursor lesions to pancreatic ductal adenocarcinoma (PDAC), with studies suggesting they may be responsible for 20% to 30% of pancreatic cancer cases.[2] IPMNs are characterized by the proliferation of dysplastic papillary projections and an increase in mucin secretion, which leads to the cystic dilatation of the pancreatic ducts.[1]

Mucins (MUC) are high-molecular-weight glycoproteins that form a protective barrier on epithelial surfaces.[3][4] In the context of pancreatic neoplasia, the expression of specific mucin proteins is altered, providing a molecular signature that aids in classification, risk stratification, and understanding the biological behavior of these tumors.[5] The primary mucins analyzed in IPMN profiling are MUC1 (a transmembrane mucin) and the secreted, gel-forming mucins MUC2, MUC5AC, and MUC6.[5] While normal pancreatic ducts express MUC1 and sometimes MUC6, they do not typically express MUC2 or MUC5AC.[5] The aberrant expression of these mucins is a key feature of IPMN pathogenesis.

IPMNs are broadly classified based on their anatomical involvement of the pancreatic ductal system into Main Duct (MD), Branch Duct (BD), and Mixed Type (MT) IPMNs.[1][5][6] This anatomical classification has direct clinical implications, as MD-IPMNs and MT-IPMNs carry a higher risk of malignancy compared to BD-IPMNs.[5][6]

# Mucin Profiling for Histological Classification of IPMN

Histologically, IPMNs are categorized into four distinct subtypes based on their cytoarchitectural features and, crucially, their mucin immunophenotype.<sup>[5]</sup> Each subtype is associated with a different pathway of carcinogenesis and clinical outcome.

- **Gastric Type:** This is the most common subtype, frequently found in branch ducts.<sup>[7]</sup> It is characterized by cells resembling gastric foveolar epithelium and typically presents with low-grade dysplasia.<sup>[7]</sup> Gastric-type IPMNs rarely progress to cancer, but when they do, the resulting invasive carcinoma is a conventional tubular adenocarcinoma with a poorer prognosis.<sup>[5][6]</sup>
- **Intestinal Type:** Resembling colonic villous adenomas, this subtype often involves the main pancreatic duct.<sup>[8][9]</sup> It is characterized by tall, columnar cells with cigar-shaped nuclei.<sup>[8]</sup> While often presenting with high-grade dysplasia, the invasive cancer that arises from this subtype is typically a colloid (mucinous) carcinoma, which has a more indolent nature and a better prognosis than tubular adenocarcinoma.<sup>[6][8]</sup>
- **Pancreatobiliary Type:** This subtype is characterized by complex, arborizing papillae lined by cuboidal cells, similar to biliary papillomatosis.<sup>[8][10]</sup> It is strongly associated with high-grade dysplasia and aggressive behavior, typically progressing to invasive tubular adenocarcinoma.<sup>[6][11]</sup>
- **Oncocytic Type:** A rare subtype, it is defined by complex papillae lined by cuboidal cells with abundant eosinophilic, granular cytoplasm (oncocytic morphology).<sup>[10]</sup> This type also demonstrates aggressive potential.<sup>[11]</sup>

The differential expression of mucins is a cornerstone of this classification system.

## Data Presentation: Mucin Expression Profiles in IPMN Subtypes

The following table summarizes the archetypal mucin expression patterns used to classify IPMN histological subtypes.

Histological Subtype	MUC1 Expression	MUC2 Expression	MUC5AC Expression	MUC6 Expression	Associated Invasive Carcinoma	Prognosis
Gastric	Negative	Negative	Positive	Positive	Tubular Adenocarcinoma	Generally Favorable (as IPMN)
Intestinal	Negative	Positive	Positive	Negative	Colloid (Mucinous) Carcinoma	Favorable
Pancreatobiliary	Positive	Negative	Positive	Positive	Tubular Adenocarcinoma	Poor
Oncocytic	Positive	Variable/Focal	Variable/Focal	Positive	Tubular Adenocarcinoma	Poor

Data compiled from sources:[6][7][8][9][10][11]

## Mucin Expression, Dysplasia, and Prognosis

The mucin profile not only defines the subtype but also correlates with the grade of dysplasia and the overall malignant potential. The progression of IPMN is thought to occur in a stepwise manner from low-grade dysplasia (LGD) to high-grade dysplasia (HGD) and finally to invasive carcinoma.[12]

- MUC1: Often considered a marker of aggressiveness.[5][8] Its expression is characteristic of the high-risk pancreatobiliary and oncocytic subtypes.[11] Furthermore, the acquisition of MUC1 expression in an initially MUC1-negative intestinal-type IPMN often signifies progression to invasive carcinoma.[3][4] MUC1 is present in approximately 90% of tubular-type invasions arising from IPMNs.[1]

- **MUC2:** The hallmark of the intestinal-type IPMN, which is associated with a more indolent pathway of carcinogenesis leading to colloid carcinoma.[5][8] Normal pancreatic tissue does not express MUC2, making its presence a strong indicator of this specific neoplastic differentiation.[1] In mixed-type IPMNs, MUC2 expression is an independent predictor of HGD and invasive carcinoma.[13]
- **MUC4:** Expression of MUC4 is infrequent in low-grade lesions but becomes more common in higher-grade IPMNs, suggesting a role in malignant progression.[14]
- **MUC5AC:** This mucin is broadly expressed across most IPMN subtypes, making it a sensitive marker for identifying mucinous neoplasms in general.[14][15] Its expression is considered an early event in IPMN development.
- **MUC6:** Expression is common in gastric, pancreatobiliary, and oncocytic types, highlighting a potential "pyloropancreatic" pathway of development distinct from the MUC2-expressing intestinal pathway.[10]

## Data Presentation: Mucin Expression by Grade of Dysplasia

Mucin	Low-Grade Dysplasia (LGD)	High-Grade Dysplasia (HGD) / Invasive Carcinoma	Prognostic Implication of Upregulation
MUC1	Typically Negative (except some subtypes)	Expression appears or increases, especially in invasive components	Poor
MUC2	Present in Intestinal-type LGD	Expression maintained in Intestinal-type HGD/Colloid Carcinoma	Favorable (indicates Intestinal pathway)
MUC4	Low/Infrequent	Expression increases	Poor
MUC5AC	Frequently Positive	Frequently Positive	Marker of mucinous lineage

Data compiled from sources:[1][3][4][13][14]

## Experimental Protocols for Mucin Profiling

Immunohistochemistry (IHC) is the primary technique used for mucin profiling in clinical and research settings. In situ hybridization (ISH) can also be used to detect MUC gene transcripts at the single-cell level.[16]

### Detailed Protocol: Immunohistochemistry for Mucin Staining

This protocol provides a generalized workflow for IHC staining of mucins in formalin-fixed, paraffin-embedded (FFPE) pancreatic tissue sections.[17][18][19]

#### 1. Tissue Preparation and Sectioning:

- Fix fresh tissue specimens in 10% neutral buffered formalin.

- Process the fixed tissue through graded ethanol and xylene washes and embed in paraffin wax.
- Cut 3-5  $\mu\text{m}$  thick sections from the paraffin block using a microtome.
- Float sections in a warm water bath (44°C) and mount onto adhesive-coated glass slides (e.g., Superfrost Plus).[\[17\]](#)
- Dry the slides, typically in an oven at 65°C for 20 minutes followed by overnight drying at room temperature.[\[17\]](#)

## 2. Deparaffinization and Rehydration:

- Immerse slides in xylene (2-3 changes, 5-15 minutes each) to remove paraffin.[\[17\]](#)[\[19\]](#)
- Rehydrate sections by sequential immersion in graded ethanol solutions: 100% (2 changes), 95%, 70%, 50% (5 minutes each).[\[17\]](#)[\[19\]](#)
- Rinse well with deionized water.

## 3. Antigen Retrieval:

- This step is crucial for unmasking epitopes. The optimal method depends on the specific primary antibody.
- Heat-Induced Epitope Retrieval (HIER): Immerse slides in a retrieval solution (e.g., 10 mM Sodium Citrate buffer, pH 6.0, or Tris-EDTA, pH 9.0) and heat in a pressure cooker, steamer, or water bath at 95-100°C for 20-30 minutes.
- Allow slides to cool to room temperature in the buffer.
- Rinse with Phosphate-Buffered Saline (PBS).

## 4. Blocking Steps:

- Peroxidase Block: Incubate sections with 0.3% hydrogen peroxide ( $\text{H}_2\text{O}_2$ ) in methanol or water for 20-30 minutes to quench endogenous peroxidase activity.[\[18\]](#)[\[19\]](#) Rinse with PBS.

- Protein Block: Incubate with a blocking solution (e.g., 5% normal goat/horse serum or 1% Bovine Serum Albumin in PBS) for 30-60 minutes to prevent non-specific antibody binding.

#### 5. Primary Antibody Incubation:

- Drain the blocking solution.
- Apply the primary antibody (e.g., mouse anti-MUC1, rabbit anti-MUC2) diluted to its optimal concentration in antibody diluent.
- Incubate in a humidified chamber, typically for 1 hour at room temperature or overnight at 4°C.[\[17\]](#)

#### 6. Detection System:

- Rinse slides thoroughly with PBS (3 changes, 5 minutes each).
- Apply a biotinylated secondary antibody (e.g., goat anti-mouse IgG) and incubate for 30-60 minutes.
- Rinse with PBS.
- Apply a streptavidin-horseradish peroxidase (HRP) conjugate (for ABC or LSAB kits) and incubate for 30 minutes.[\[18\]](#)
- Rinse with PBS.

#### 7. Chromogenic Substrate:

- Apply a chromogen solution, such as 3,3'-Diaminobenzidine (DAB), which produces a brown precipitate in the presence of HRP.
- Monitor color development under a microscope (typically 1-10 minutes).
- Stop the reaction by immersing the slides in deionized water.

#### 8. Counterstaining, Dehydration, and Mounting:

- Lightly counterstain the nuclei with Hematoxylin.
- "Blue" the counterstain by rinsing in tap water or a weak alkaline solution.
- Dehydrate the sections through graded alcohols (95%, 100%) and clear in xylene.[17]
- Apply a drop of permanent mounting medium and place a coverslip.

#### 9. Interpretation:

- Evaluate staining under a light microscope. Mucin expression is typically cytoplasmic and/or apical. The percentage of positive tumor cells and the intensity of the stain are recorded.[18]

## Experimental Workflow: Immunohistochemistry



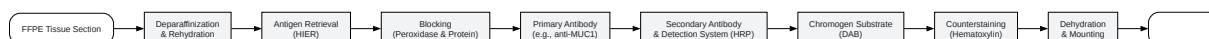

[Click to download full resolution via product page](#)

Caption: Workflow for Immunohistochemical (IHC) staining of mucins.

## Signaling Pathways Regulating Mucin Expression in IPMN

The aberrant expression of mucins in IPMN is driven by specific genetic mutations that activate oncogenic signaling pathways. Understanding these pathways is critical for developing targeted therapies.

- **KRAS Pathway:** Activating mutations in the KRAS oncogene are the most common and earliest genetic alterations in pancreatic cancer precursors, found in the majority of IPMNs. [20][21] The constitutively active KRAS protein triggers downstream cascades, most notably the MAPK (RAS-RAF-MEK-ERK) pathway, which can lead to the transcriptional upregulation of mucins like MUC4 and MUC1.[22]
- **GNAS Pathway:** Activating mutations in GNAS are highly characteristic of IPMNs, particularly the intestinal subtype, but are rare in conventional PDAC.[23][24] These

mutations lead to a constitutively active G-protein alpha subunit, resulting in elevated intracellular cyclic AMP (cAMP) levels and activation of Protein Kinase A (PKA). This pathway is a key driver of the high mucin production (especially MUC5AC and MUC2) that characterizes these indolent tumors.[25]

- TGF- $\beta$  and Wnt/ $\beta$ -catenin Pathways: Inactivation of tumor suppressors like SMAD4 (a key component of the TGF- $\beta$  pathway) is a later event associated with progression to invasive cancer.[20] The MUC1 protein itself can act as a signaling molecule; its cytoplasmic tail can interact with  $\beta$ -catenin, promoting cell proliferation and contributing to the aggressive phenotype.[22]

## Signaling Pathway Diagrams







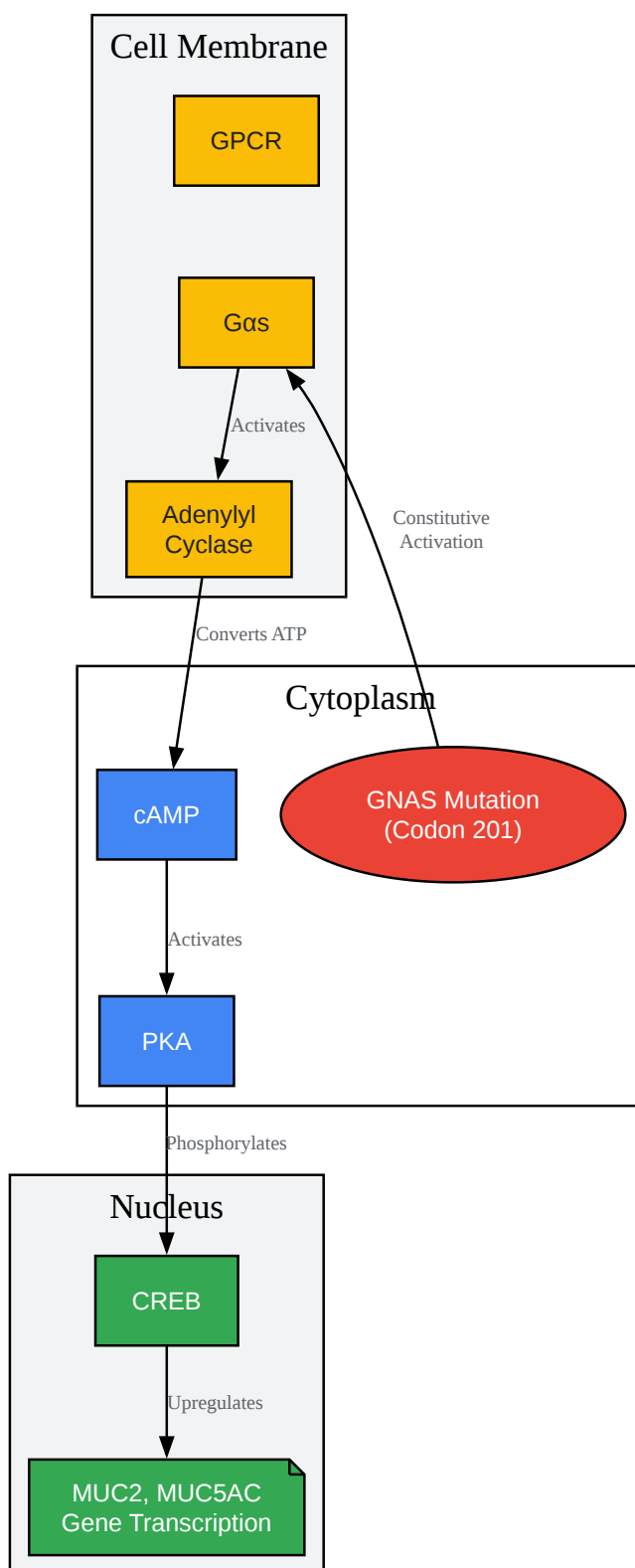

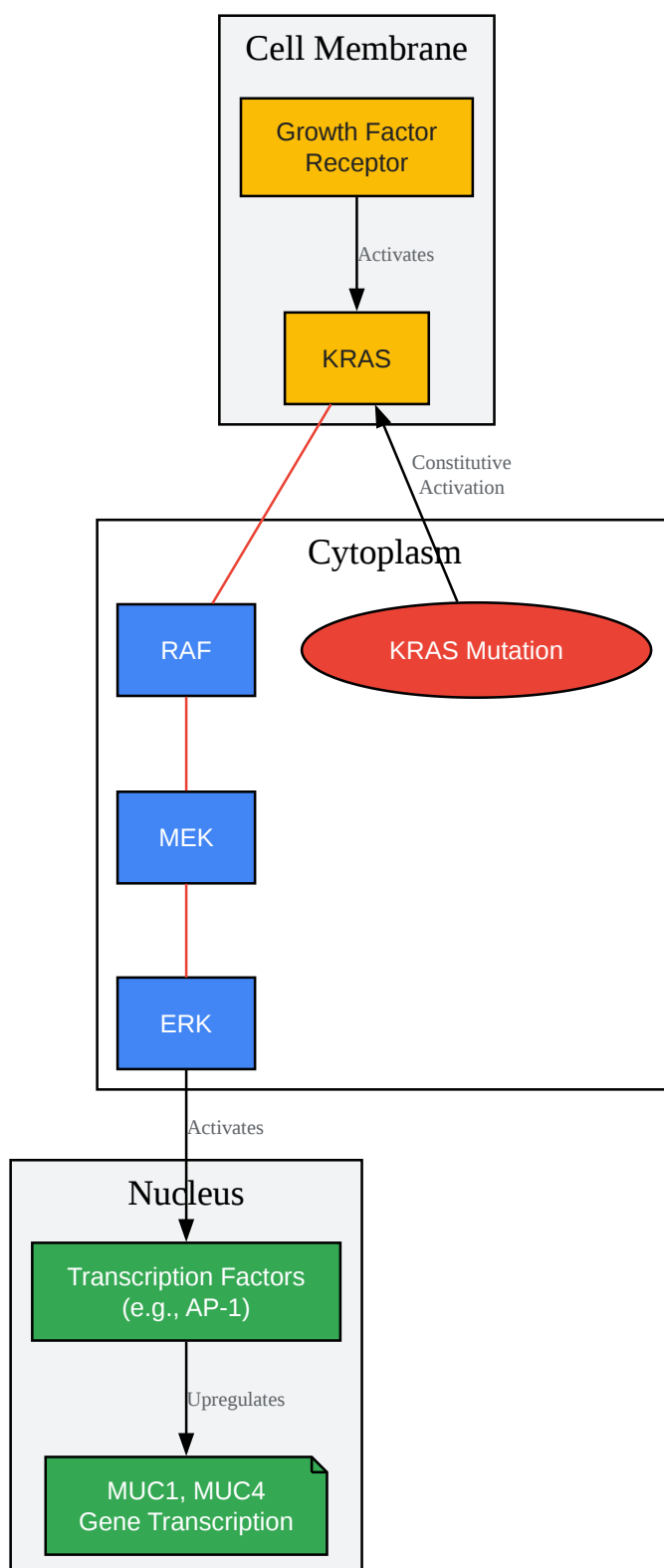

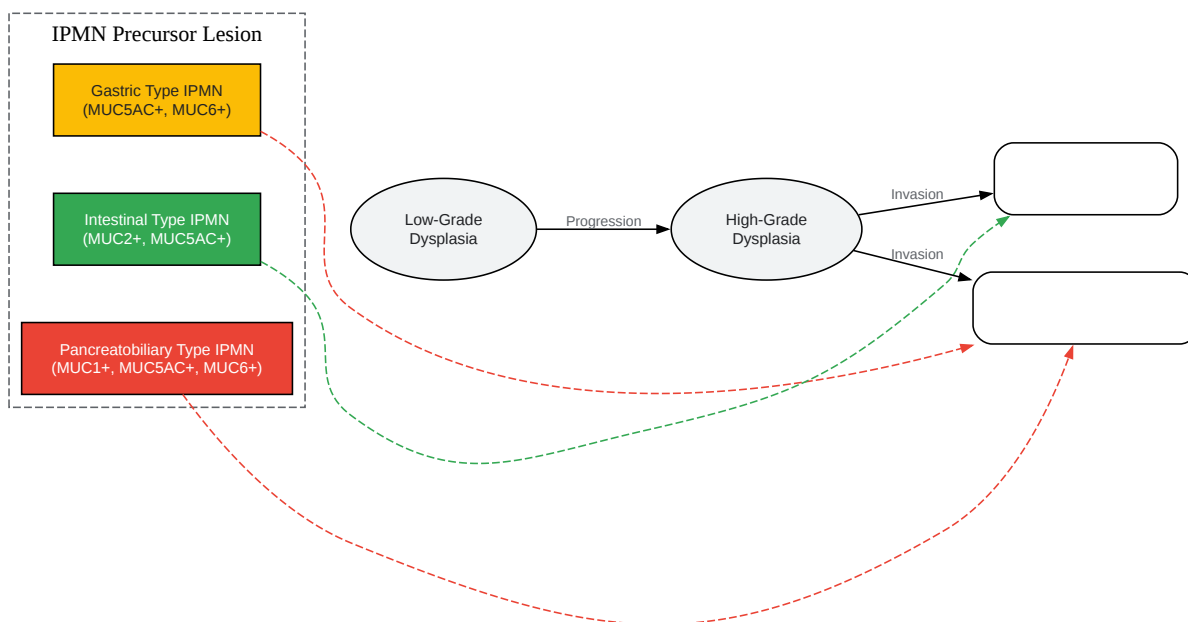

[Click to download full resolution via product page](#)

### Need Custom Synthesis?

BenchChem offers custom synthesis for rare earth carbides and specific isotopic labeling.

Email: [info@benchchem.com](mailto:info@benchchem.com) or [Request Quote Online](#).

## References

- 1. An Overview for Clinicians on Intraductal Papillary Mucinous Neoplasms (IPMNs) of the Pancreas [mdpi.com]
- 2. my.clevelandclinic.org [my.clevelandclinic.org]

- 3. The expression of several types of mucin is related to the biological behavior of pancreatic neoplasms - PubMed [pubmed.ncbi.nlm.nih.gov]
- 4. wjgnet.com [wjgnet.com]
- 5. Pathological features and diagnosis of intraductal papillary mucinous neoplasm of the pancreas - PMC [pmc.ncbi.nlm.nih.gov]
- 6. tandfonline.com [tandfonline.com]
- 7. researchgate.net [researchgate.net]
- 8. MUC1 and MUC2 in pancreatic neoplasia - PMC [pmc.ncbi.nlm.nih.gov]
- 9. researchgate.net [researchgate.net]
- 10. Preferential Expression of MUC6 in Oncocytic and Pancreatobiliary Types of Intraductal Papillary Neoplasms Highlights a Pyloropancreatic Pathway, Distinct From the Intestinal Pathway, in Pancreatic Carcinogenesis - PMC [pmc.ncbi.nlm.nih.gov]
- 11. Frequency of subtypes of biliary intraductal papillary mucinous neoplasm and their MUC1, MUC2, and DPC4 expression patterns differ from pancreatic intraductal papillary mucinous neoplasm - PubMed [pubmed.ncbi.nlm.nih.gov]
- 12. Intraductal Papillary Mucinous Neoplasms (IPMN) - Pancreatic Cancer | Johns Hopkins Pathology [pathology.jhu.edu]
- 13. MUC2 expression and prevalence of high-grade dysplasia and invasive carcinoma in mixed-type intraductal papillary mucinous neoplasm of the pancreas - PubMed [pubmed.ncbi.nlm.nih.gov]
- 14. The expression of MUC4 and MUC5AC is related to the biologic malignancy of intraductal papillary mucinous neoplasms of the pancreas - PubMed [pubmed.ncbi.nlm.nih.gov]
- 15. Understanding the Clinical Impact of MUC5AC Expression on Pancreatic Ductal Adenocarcinoma [mdpi.com]
- 16. In situ hybridization shows distinct patterns of mucin gene expression in normal, benign, and malignant pancreas tissues - PubMed [pubmed.ncbi.nlm.nih.gov]
- 17. Immunohistochemistry of Pancreatic Neoplasia - PMC [pmc.ncbi.nlm.nih.gov]
- 18. Potential usefulness of mucin immunohistochemical staining of preoperative pancreatic biopsy or juice cytology specimens in the determination of treatment strategies for intraductal papillary mucinous neoplasm - PMC [pmc.ncbi.nlm.nih.gov]
- 19. An Immunohistochemical Evaluation of Tumor-Associated Glycans and Mucins as Targets for Molecular Imaging of Pancreatic Ductal Adenocarcinoma - PMC [pmc.ncbi.nlm.nih.gov]

- 20. Cancer of the Pancreas: Molecular Pathways and Current Advancement in Treatment - PMC [pmc.ncbi.nlm.nih.gov]
- 21. Distinct Pathways of Pathogenesis of Intraductal Oncocytic Papillary Neoplasms and Intraductal Papillary Mucinous Neoplasms of the Pancreas - PMC [pmc.ncbi.nlm.nih.gov]
- 22. Mucins in pancreatic cancer: biological role, implications in carcinogenesis and applications in diagnosis and therapy - PMC [pmc.ncbi.nlm.nih.gov]
- 23. mdpi.com [mdpi.com]
- 24. Insights into the Pathogenesis of Pancreatic Cystic Neoplasms - PMC [pmc.ncbi.nlm.nih.gov]
- 25. researchgate.net [researchgate.net]
- To cite this document: BenchChem. [Introduction: IPMN and the Significance of Mucins]. BenchChem, [2025]. [Online PDF]. Available at: [https://www.benchchem.com/product/b10855144#role-of-mucin-profiling-in-ipmn-classification]

---

#### Disclaimer & Data Validity:

The information provided in this document is for Research Use Only (RUO) and is strictly not intended for diagnostic or therapeutic procedures. While BenchChem strives to provide accurate protocols, we make no warranties, express or implied, regarding the fitness of this product for every specific experimental setup.

**Technical Support:** The protocols provided are for reference purposes. Unsure if this reagent suits your experiment? [[Contact our Ph.D. Support Team for a compatibility check](#)]

**Need Industrial/Bulk Grade?** [Request Custom Synthesis Quote](#)

## BenchChem

Our mission is to be the trusted global source of essential and advanced chemicals, empowering scientists and researchers to drive progress in science and industry.

#### Contact

Address: 3281 E Guasti Rd

Ontario, CA 91761, United States

Phone: (601) 213-4426

Email: [info@benchchem.com](mailto:info@benchchem.com)