

Identifying and avoiding artifacts in histological analysis of Pristane lesions.

Author: BenchChem Technical Support Team. **Date:** December 2025

Compound of Interest

Compound Name: Pristane

Cat. No.: B154290

[Get Quote](#)

Technical Support Center: Histological Analysis of Pristane-Induced Lesions

Welcome to the technical support center for researchers, scientists, and drug development professionals working with the **pristane**-induced model of autoimmunity. This resource provides troubleshooting guides and frequently asked questions (FAQs) to help you identify and avoid common artifacts in the histological analysis of **pristane**-induced lesions, ensuring the generation of high-quality, reproducible data.

Frequently Asked Questions (FAQs)

Q1: What are the most common histological artifacts encountered when analyzing **pristane**-induced lesions?

A1: **Pristane**-induced lesions, particularly the characteristic oily lipogranulomas, are prone to a range of artifacts that can obscure cellular detail and lead to misinterpretation. The most frequently observed artifacts include tissue folding, knife marks from sectioning, uneven staining, and artifacts related to improper fixation.^{[1][2][3]} Given the lipid-rich nature of these lesions, special care is needed during processing to prevent the loss of lipid components and associated inflammatory cells.

Q2: Why are my tissue sections of lipogranulomas folding and wrinkling?

A2: Folding is a very common artifact in histology, and it is particularly prevalent when sectioning tissues with varying densities, such as the inflamed and lipid-rich environment of a lipogranuloma.[4] This can be caused by a dull microtome blade, incorrect blade angle, or improper handling of the tissue ribbon during transfer to the water bath and slide.[4][5]

Q3: I'm seeing vertical lines or scratches across my tissue sections. What is causing this?

A3: These are known as "knife marks" or "scoring" and are typically caused by a nick or defect in the microtome blade.[4] They can also arise if hard particles, such as calcifications within the tissue, damage the blade during sectioning. It is crucial to use a new, clean blade for each block and to ensure the blade is securely fastened in the microtome.

Q4: My H&E staining is patchy and uneven. What could be the reason?

A4: Uneven staining can result from several factors. Inadequate deparaffinization can prevent the aqueous stains from penetrating the tissue uniformly.[5] Also, if the slides are not fully submerged in the staining solutions or if there is carryover between reagents, patchy staining can occur. For lipid-rich tissues like lipogranulomas, residual oil can also interfere with staining.

Q5: How can I prevent the loss of lipid droplets and associated inflammatory cells during tissue processing?

A5: Standard paraffin processing protocols that use organic solvents will dissolve lipids, leaving empty vacuoles in your tissue sections.[6][7] To preserve lipids, consider using specialized fixation and processing techniques. Options include fixation with osmium tetroxide, which stabilizes lipids, or using frozen sections.[7] If paraffin embedding is necessary, specific lipid retention methods can be employed, though they are more complex than standard procedures.[8]

Troubleshooting Guides

Below are troubleshooting guides for common issues encountered during the histological analysis of **pristane**-induced lesions.

Artifacts During Microtomy

Problem	Possible Cause	Solution
Tissue Folds/Wrinkles	Dull microtome blade.	Use a new, sharp blade for each block.
Incorrect microtome blade angle.	Adjust the clearance angle of the blade according to the microtome manufacturer's instructions.	
Improper transfer of tissue ribbon.	Gently stretch the ribbon on the water bath and pick it up on the slide with a smooth, continuous motion.	
Water bath temperature is too high or too low.	Maintain the water bath temperature a few degrees below the melting point of the paraffin.	
Knife Marks/Scoring	Nick or defect in the microtome blade.	Move the blade to an unused section or replace it with a new one.
Hard particles in the tissue.	If calcification is suspected, surface decalcification of the block may be necessary.	
Chatter/Venetian Blinds (Thick and thin zones)	Loose blade or block in the microtome.	Ensure the blade and the tissue block are securely clamped.
Tissue is too hard.	Soften the tissue block by facing it and soaking the surface with a softening agent.	
Incorrect blade angle.	Adjust the clearance angle.	
Compressed Sections	Dull blade.	Replace the blade.
Sectioning too quickly.	Use a slow, consistent cutting speed.	

Artifacts During Staining

Problem	Possible Cause	Solution
Uneven Staining	Incomplete deparaffinization.	Ensure complete removal of paraffin by using fresh xylene and adequate incubation times.
Slides not fully submerged in reagents.	Use staining jars with sufficient volume to cover the slides completely.	
Reagent carryover.	Gently agitate the slide rack when moving between solutions and allow for adequate draining.	
Pale Staining	Staining solutions are old or depleted.	Replace staining solutions regularly.
Staining times are too short.	Increase the incubation time in hematoxylin and/or eosin.	
Overstaining	Staining times are too long.	Decrease the incubation time in the respective stain.
Inadequate differentiation in acid alcohol (for hematoxylin).	Adjust the time in the acid alcohol solution to achieve the desired nuclear detail.	
Formalin Pigment (Brown/black granules)	Use of acidic, unbuffered formalin.	Use 10% neutral buffered formalin for fixation.
If pigment is present, it can be removed by treating sections with alcoholic picric acid before staining.		

Quantitative Data on Histological Artifacts

While specific quantitative data on the incidence of artifacts in **pristane**-induced lesion analysis is not readily available in the literature, studies on other tissues, such as skin biopsies, provide valuable insights into the frequency of common artifacts. These findings are likely comparable to what researchers may encounter in the analysis of inflamed tissues from **pristane**-treated animals.

Artifact Type	Reported Frequency in Dermatopathology Studies	Relevance to Pristane Lesions
Folding/Wrinkles	33% - 43% [1] [3]	Highly relevant due to the heterogeneous nature of lipogranulomas and inflamed tissues.
Scoring/Knife Marks	~16% [1]	Relevant, especially if the lesions contain hardened or calcified areas.
Dry Mounting (Air bubbles under coverslip)	~15% [1]	A general technical artifact that can occur with any tissue type.
Split Sections	~13% [1]	Can occur with brittle tissues, which may be a factor after processing of inflamed lesions.
Stain Deposits	~11% [1]	A general staining issue that is not specific to tissue type.
Fixation-Related Artifacts	<1% [3]	While reported as low in some studies, improper fixation of oily tissues can be a significant issue in the pristane model.

Note: The frequencies are based on studies of human skin biopsies and should be considered as a general guide.

Experimental Protocols

Pristane Administration for Induction of Lupus-Like Disease

This protocol is a general guideline and may need to be optimized for specific mouse strains and experimental goals.

Materials:

- **Pristane** (2,6,10,14-tetramethylpentadecane)
- Syringes (1 ml) with 25-gauge needles
- Appropriate mouse strain (e.g., BALB/c, C57BL/6)[9]
- 70% Ethanol for disinfection

Procedure:

- Properly restrain the mouse.
- Disinfect the injection site on the abdomen with 70% ethanol.
- Administer a single intraperitoneal (i.p.) injection of 0.5 ml of **pristane** per mouse.[10]
- Monitor the mice regularly for the development of ascites, arthritis, and other clinical signs of disease. The timeline for disease development can vary depending on the mouse strain.[9]

Tissue Processing and H&E Staining of Pristane-Induced Lesions

This protocol is adapted for paraffin-embedded tissues and includes considerations for lipid-rich lesions.

I. Tissue Collection and Fixation:

- Euthanize the mouse according to approved institutional protocols.

- Carefully dissect the desired tissues (e.g., peritoneal lipogranulomas, spleen, kidneys, joints).
- Immediately fix the tissues in 10% neutral buffered formalin for 24-48 hours at room temperature. The volume of fixative should be at least 10 times the volume of the tissue.

II. Tissue Processing (Automated or Manual):

- Dehydration:
 - 70% Ethanol (2 changes, 1 hour each)
 - 95% Ethanol (2 changes, 1 hour each)
 - 100% Ethanol (3 changes, 1 hour each)
- Clearing:
 - Xylene (3 changes, 1 hour each)
- Infiltration:
 - Paraffin (2 changes, 1-2 hours each at 60°C)

III. Embedding:

- Orient the tissue in a mold filled with molten paraffin.
- Allow the paraffin to solidify on a cold plate.

IV. Sectioning:

- Trim the paraffin block to expose the tissue.
- Cut sections at 4-5 μm thickness using a microtome.
- Float the sections on a warm water bath (40-45°C).
- Mount the sections onto positively charged glass slides.

- Dry the slides overnight at 37°C or for 1 hour at 60°C.

V. H&E Staining:[\[11\]](#)[\[12\]](#)[\[13\]](#)[\[14\]](#)[\[15\]](#)

- Deparaffinization and Rehydration:
 - Xylene (2 changes, 5 minutes each)
 - 100% Ethanol (2 changes, 3 minutes each)
 - 95% Ethanol (2 changes, 3 minutes each)
 - 70% Ethanol (1 change, 3 minutes)
 - Running tap water (5 minutes)
- Hematoxylin Staining:
 - Mayer's Hematoxylin (5-8 minutes)
 - Running tap water (5 minutes)
 - Bluing agent (e.g., Scott's tap water substitute or 0.2% ammonia water) (1-2 minutes)
 - Running tap water (5 minutes)
- Eosin Staining:
 - Eosin Y (1-3 minutes)
- Dehydration and Clearing:
 - 95% Ethanol (2 changes, 2 minutes each)
 - 100% Ethanol (2 changes, 2 minutes each)
 - Xylene (2 changes, 5 minutes each)
- Coverslipping:

- Apply a drop of mounting medium to the tissue section and place a coverslip, avoiding air bubbles.

Signaling Pathways and Experimental Workflows

Pristane-Induced TLR7 Signaling Pathway

Pristane administration leads to the release of endogenous RNA, which acts as a ligand for Toll-like receptor 7 (TLR7). The subsequent activation of the MyD88-dependent signaling pathway is a critical driver of inflammation and autoantibody production in this model.[16][17][18][19][20][21][22][23][24]

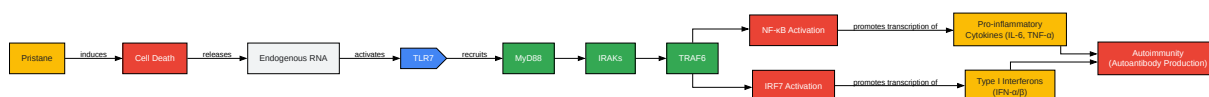

[Click to download full resolution via product page](#)

Caption: **Pristane**-induced TLR7 signaling pathway.

Histological Workflow for Pristane-Induced Lesions

The following diagram illustrates the key stages in the histological analysis of tissues from **pristane**-treated animals.



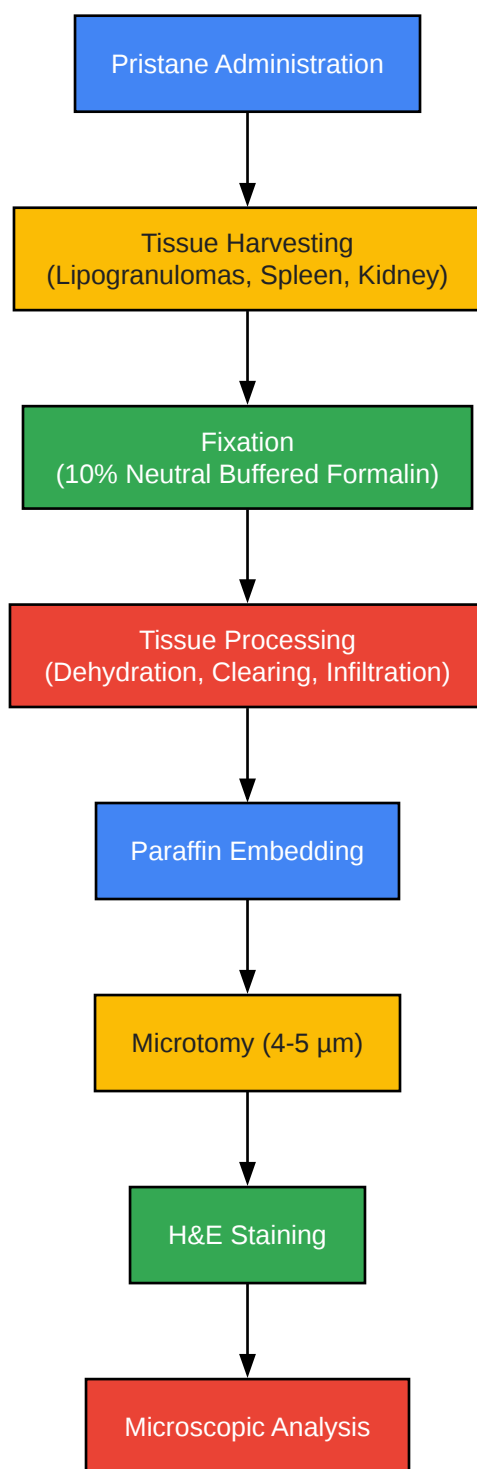

[Click to download full resolution via product page](#)

Caption: Experimental workflow for histological analysis.

Need Custom Synthesis?

BenchChem offers custom synthesis for rare earth carbides and specific isotopic labeling.

Email: info@benchchem.com or [Request Quote Online](#).

References

- 1. patholjournal.com [patholjournal.com]
- 2. researchgate.net [researchgate.net]
- 3. ejhm.journals.ekb.eg [ejhm.journals.ekb.eg]
- 4. A review of artifacts in histopathology - PMC [pmc.ncbi.nlm.nih.gov]
- 5. FFPE Tissue Section Troubleshooting - Creative Bioarray [histobiolab.com]
- 6. Tissue Fixation and Processing for the Histological Identification of Lipids - PubMed [pubmed.ncbi.nlm.nih.gov]
- 7. researchgate.net [researchgate.net]
- 8. researchgate.net [researchgate.net]
- 9. Pristane-induced lupus as a model of human lupus arthritis: evolvement of autoantibodies, internal organ and joint inflammation - PubMed [pubmed.ncbi.nlm.nih.gov]
- 10. pdfs.semanticscholar.org [pdfs.semanticscholar.org]
- 11. researchgate.net [researchgate.net]
- 12. Manual hematoxylin and eosin staining of mouse tissue sections - PubMed [pubmed.ncbi.nlm.nih.gov]
- 13. researchgate.net [researchgate.net]
- 14. urmc.rochester.edu [urmc.rochester.edu]
- 15. mycetoma.edu.sd [mycetoma.edu.sd]
- 16. Induction of autoimmunity by pristane and other naturally-occurring hydrocarbons - PMC [pmc.ncbi.nlm.nih.gov]
- 17. Requirement of Toll-like receptor 7 for pristane-induced production of autoantibodies and development of murine lupus nephritis - PubMed [pubmed.ncbi.nlm.nih.gov]
- 18. rupress.org [rupress.org]

- 19. C1q modulates the response to TLR7 stimulation by pristane-primed macrophages: implications for pristane-induced lupus - PMC [pmc.ncbi.nlm.nih.gov]
- 20. Frontiers | Animal Models of Interferon Signature Positive Lupus [frontiersin.org]
- 21. C1q Modulates the Response to TLR7 Stimulation by Pristane-Primed Macrophages: Implications for Pristane-Induced Lupus - PubMed [pubmed.ncbi.nlm.nih.gov]
- 22. Immune-Intrinsic Myd88 Directs the Production of Antibodies With Specificity for Extracellular Matrix Components in Primary Sjögren's Syndrome - PMC [pmc.ncbi.nlm.nih.gov]
- 23. Maintenance of autoantibody production in pristane-induced murine lupus - PMC [pmc.ncbi.nlm.nih.gov]
- 24. TLR9 Regulates TLR7- and MyD88-Dependent Autoantibody Production and Disease in a Murine Model of Lupus - PMC [pmc.ncbi.nlm.nih.gov]
- To cite this document: BenchChem. [Identifying and avoiding artifacts in histological analysis of Pristane lesions.]. BenchChem, [2025]. [Online PDF]. Available at: [https://www.benchchem.com/product/b154290#identifying-and-avoiding-artifacts-in-histological-analysis-of-pristane-lesions]

Disclaimer & Data Validity:

The information provided in this document is for Research Use Only (RUO) and is strictly not intended for diagnostic or therapeutic procedures. While BenchChem strives to provide accurate protocols, we make no warranties, express or implied, regarding the fitness of this product for every specific experimental setup.

Technical Support: The protocols provided are for reference purposes. Unsure if this reagent suits your experiment? [[Contact our Ph.D. Support Team for a compatibility check](#)]

Need Industrial/Bulk Grade? [Request Custom Synthesis Quote](#)

BenchChem

Our mission is to be the trusted global source of essential and advanced chemicals, empowering scientists and researchers to drive progress in science and industry.

Contact

Address: 3281 E Guasti Rd

Ontario, CA 91761, United States

Phone: (601) 213-4426

Email: info@benchchem.com