

Dotatate PET/CT Outperforms Conventional Imaging in Detecting Neuroendocrine Tumors

Author: BenchChem Technical Support Team. **Date:** December 2025

Compound of Interest

Compound Name: Dotatate

Cat. No.: B15554293

[Get Quote](#)

A comprehensive comparison reveals that 68Ga-DOTATATE PET/CT demonstrates superior sensitivity and specificity in the detection of neuroendocrine tumors (NETs) compared to conventional imaging modalities like CT and MRI. This advanced imaging technique leads to more accurate staging and has a significant impact on patient management.

Neuroendocrine tumors are characterized by the overexpression of somatostatin receptors (SSTRs) on their cell surfaces. 68Ga-DOTATATE is a radiolabeled somatostatin analog that binds with high affinity to these receptors, particularly subtype 2. The positron-emitting Gallium-68 (68Ga) allows for visualization of tumor lesions with high sensitivity using Positron Emission Tomography (PET), which is combined with Computed Tomography (CT) for precise anatomical localization.

Superior Diagnostic Performance of 68Ga-DOTATATE PET/CT

Multiple studies have consistently shown that 68Ga-DOTATATE PET/CT is more accurate than conventional imaging for the detection of NETs. A meta-analysis estimated the sensitivity and specificity of 68Ga-DOTATATE PET/CT to be 90.9% and 90.6%, respectively[1]. In direct comparisons, 68Ga-DOTATATE PET/CT has been shown to identify more lesions than CT/MRI in a significant number of patients[2][3][4][5]. For instance, one study found that 78% of patients had an equal or increased number of lesions identified on 68Ga-DOTATATE PET compared with CT or MRI[3][4][5].

The superiority of 68Ga-DOTATATE PET/CT is particularly evident in detecting small lesions and metastases in various organs. While MRI may outperform PET/CT in detecting very small subcentimeter liver metastases[6][7][8], PET/CT has demonstrated higher sensitivity for detecting metastatic lymph nodes and pulmonary lesions[9]. The functional information provided by the PET scan, which highlights metabolic activity, allows for the detection of tumors that may not be visible on anatomical imaging alone. This enhanced detection capability has been reported to lead to a change in clinical management for a substantial portion of patients, in some studies up to 37%[1][2].

Comparative Data on Lesion Detection

The following tables summarize the quantitative data from key studies comparing the performance of 68Ga-DOTATATE PET/CT with conventional imaging.

Patient-Based Analysis	68Ga-DOTATATE PET/CT	CT/MRI	99mTc-Octreotide SPECT/CT	Reference
Sensitivity	90%	71%	65%	[2]
Specificity	80%	75%	80%	[2]
Overall Sensitivity	92.9%	-	-	[3][4][5]
Overall Specificity	75%	-	-	[3][4][5]

Lesion-Based Analysis (Liver Metastases)	68Ga-DOTATATE PET/CT	MRI	Reference
Overall Sensitivity	68.1%	94.0%	[6] [7]
Overall Specificity	-	94.2%	[6] [7]
Sensitivity (≤ 5 mm lesions)	34.8%	83.3%	[6] [7] [8]
Sensitivity (6-10 mm lesions)	78.6%	99.6%	[6] [7] [8]
Sensitivity (> 10 mm lesions)	100%	100%	[6] [7] [8]

Organ-Based Lesion Detection Rate (Metastases)	68Ga-DOTATOC-PET/CT	Whole-body MRI	Reference
Lymph Nodes	100%	73%	[9]
Pulmonary Lesions	100%	87%	[9]
Liver	92%	99%	[9]
Bone	82%	96%	[9]

Experimental Protocols

68Ga-DOTATATE PET/CT Imaging Protocol

A standardized protocol for 68Ga-DOTATATE PET/CT imaging is crucial for accurate and reproducible results. The general methodology is as follows:

- **Patient Preparation:** Patients may be advised to discontinue long-acting somatostatin analogs for a period before the scan, typically at least one week, while short-acting analogs are usually withheld for 24 hours[\[10\]](#). No fasting is generally required[\[10\]](#). Patients are encouraged to be well-hydrated.

- Radiopharmaceutical Administration: A dose of 100-200 MBq of ^{68}Ga -DOTATATE is administered intravenously[11]. The exact dosage may be adjusted based on patient weight.
- Uptake Phase: Following injection, there is an uptake period of approximately 45 to 60 minutes during which the radiotracer distributes throughout the body and binds to SSTR-expressing tumors[10][12].
- Image Acquisition: The patient is positioned in the PET/CT scanner, and imaging is typically performed from the skull base to the mid-thigh. A low-dose CT scan is first acquired for attenuation correction and anatomical localization, followed by the PET scan.

Conventional Imaging (CT/MRI) Protocols

Protocols for CT and MRI can vary but generally involve:

- CT: Multiphase contrast-enhanced CT is often used to improve the detection of hypervascular NET lesions, particularly in the liver and pancreas[2].
- MRI: For liver metastases, dynamic contrast-enhanced MRI is a highly sensitive modality[13]. Whole-body MRI protocols may also be employed for staging[9]. The use of specific contrast agents can further enhance lesion detection.

Signaling Pathway and Experimental Workflow

The efficacy of ^{68}Ga -DOTATATE PET/CT is rooted in the fundamental biology of neuroendocrine tumors and their expression of somatostatin receptors.

Somatostatin Receptor Signaling Pathway

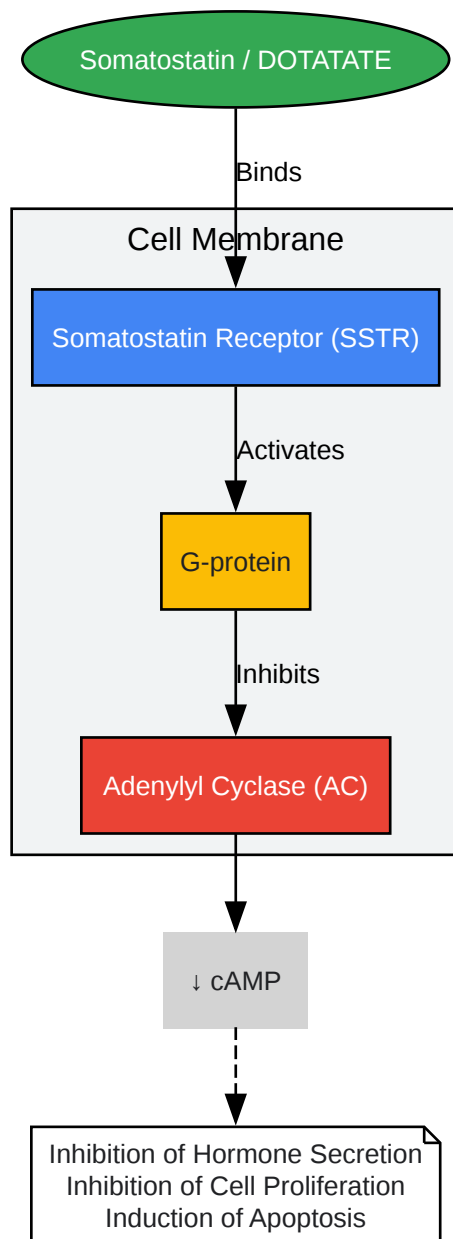

[Click to download full resolution via product page](#)

Caption: Somatostatin receptor signaling cascade.

The binding of somatostatin or its analog, DOTATATE, to the somatostatin receptor (SSTR) on the tumor cell surface activates an inhibitory G-protein. This, in turn, inhibits adenylyl cyclase,

leading to a decrease in intracellular cyclic AMP (cAMP) levels. The reduction in cAMP influences downstream signaling pathways, ultimately resulting in the inhibition of hormone secretion and cell proliferation, and the induction of apoptosis[14][15][16][17].

68Ga-DOTATATE PET/CT vs. Conventional Imaging Workflow



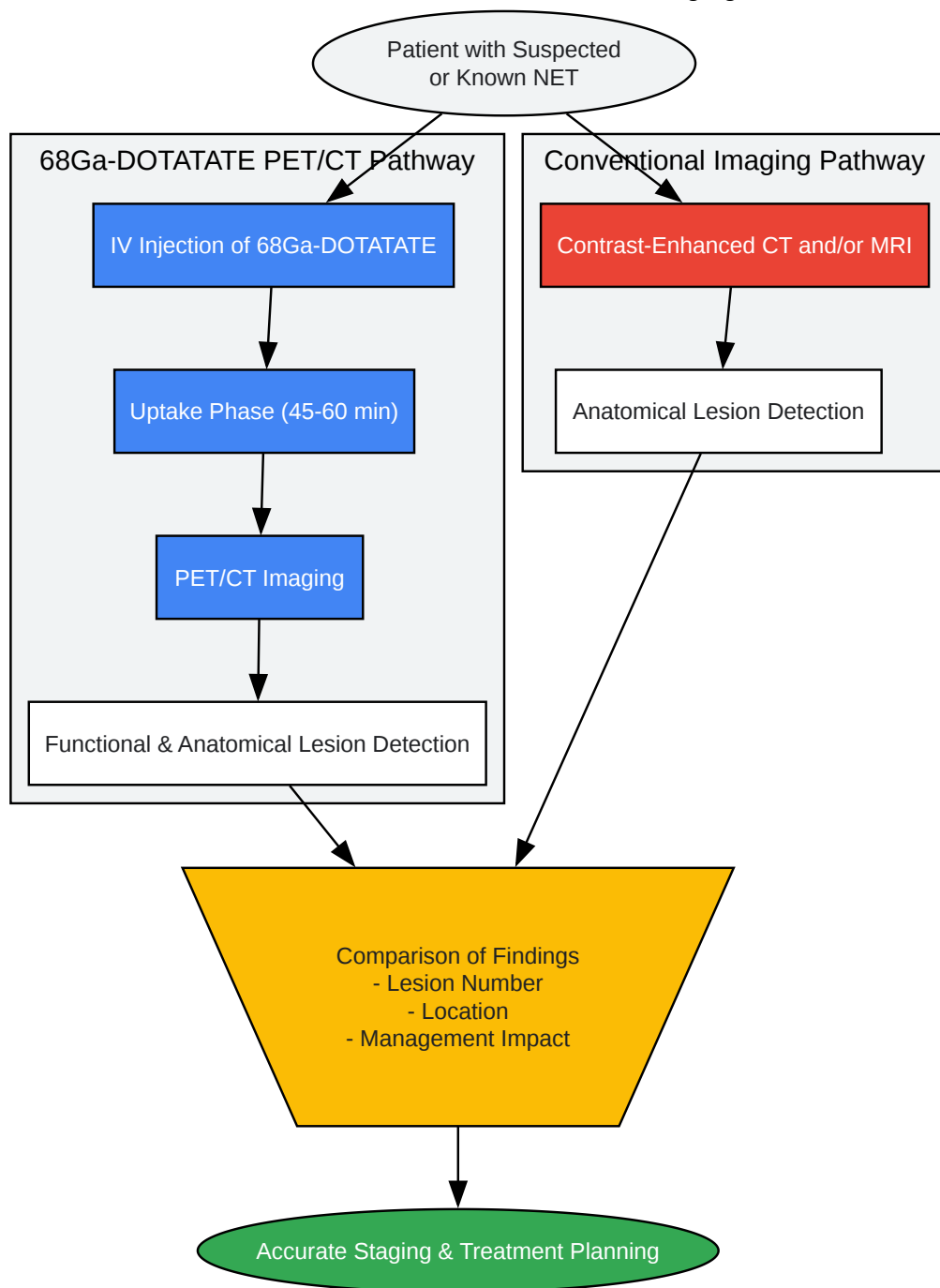

[Click to download full resolution via product page](#)

Caption: Comparative imaging workflow.

This workflow illustrates the parallel pathways of patient evaluation using 68Ga-DOTATATE PET/CT and conventional imaging. The findings from both modalities are then compared to provide a comprehensive assessment for accurate staging and the formulation of an optimal treatment plan.

In conclusion, the available evidence strongly supports the use of 68Ga-DOTATATE PET/CT as a primary imaging modality for the diagnosis, staging, and restaging of neuroendocrine tumors, offering significant advantages over conventional imaging techniques. While MRI remains a valuable tool, particularly for small liver lesions, the combination of functional and anatomical information provided by 68Ga-DOTATATE PET/CT is often indispensable for comprehensive disease assessment and guiding patient care.

Need Custom Synthesis?

BenchChem offers custom synthesis for rare earth carbides and specific isotopic labeling.

Email: info@benchchem.com or [Request Quote Online](#).

References

- 1. 68Ga-DOTATATE Compared with 111In-DTPA-Octreotide and Conventional Imaging for Pulmonary and Gastroenteropancreatic Neuroendocrine Tumors: A Systematic Review and Meta-Analysis - PMC [pmc.ncbi.nlm.nih.gov]
- 2. Diagnostic Efficiency of 68Ga-DOTATATE PET/CT as Compared to 99mTc-Octreotide SPECT/CT and Conventional Morphologic Modalities in Neuroendocrine Tumors - PMC [pmc.ncbi.nlm.nih.gov]
- 3. 68Ga-DOTATATE PET/CT compared to standard imaging in metastatic neuroendocrine tumors: a more sensitive test to detect liver metastasis? - PubMed [pubmed.ncbi.nlm.nih.gov]
- 4. 68Ga-DOTATATE PET/CT compared to standard imaging in metastatic neuroendocrine tumors: a more sensitive test to detect liver metastasis? - ProQuest [proquest.com]
- 5. firstwordpharma.com [firstwordpharma.com]
- 6. 68Ga-DOTATATE PET/CT versus MRI in neuroendocrine liver metastases: a comprehensive per-lesion analysis | Semantic Scholar [semanticscholar.org]
- 7. 68Ga-DOTATATE PET/CT versus MRI in neuroendocrine liver metastases: a comprehensive per-lesion analysis - PubMed [pubmed.ncbi.nlm.nih.gov]

- 8. Positron Emission Tomography | 68Ga-DOTATATE PET/CT versus MRI in neuroendocrine liver metastases: a comprehensive per-lesion analysis | [springermedicine.com](https://www.springermedicine.com) [[springermedicine.com](https://www.springermedicine.com)]
- 9. jnm.snmjournals.org [jnm.snmjournals.org]
- 10. radiology.unm.edu [radiology.unm.edu]
- 11. Thieme E-Journals - Nuklearmedizin - NuclearMedicine / Abstract [thieme-connect.de]
- 12. A Practical Guide for the Production and PET/CT Imaging of 68Ga-DOTATATE for Neuroendocrine Tumors in Daily Clinical Practice [[jove.com](https://www.jove.com)]
- 13. PET/MRI for neuroendocrine tumors: a match made in heaven or just another hype? - PMC [[pmc.ncbi.nlm.nih.gov](https://pubmed.ncbi.nlm.nih.gov)]
- 14. [researchgate.net](https://www.researchgate.net) [[researchgate.net](https://www.researchgate.net)]
- 15. [researchgate.net](https://www.researchgate.net) [[researchgate.net](https://www.researchgate.net)]
- 16. Somatostatin and Somatostatin Receptors in Tumour Biology [[mdpi.com](https://www.mdpi.com)]
- 17. [researchgate.net](https://www.researchgate.net) [[researchgate.net](https://www.researchgate.net)]
- To cite this document: BenchChem. [Dotatate PET/CT Outperforms Conventional Imaging in Detecting Neuroendocrine Tumors]. BenchChem, [2025]. [Online PDF]. Available at: [<https://www.benchchem.com/product/b15554293#dotatate-pet-ct-versus-conventional-imaging-ct-mri-for-lesion-detection>]

Disclaimer & Data Validity:

The information provided in this document is for Research Use Only (RUO) and is strictly not intended for diagnostic or therapeutic procedures. While BenchChem strives to provide accurate protocols, we make no warranties, express or implied, regarding the fitness of this product for every specific experimental setup.

Technical Support: The protocols provided are for reference purposes. Unsure if this reagent suits your experiment? [[Contact our Ph.D. Support Team for a compatibility check](#)]

Need Industrial/Bulk Grade? [Request Custom Synthesis Quote](#)

BenchChem

Our mission is to be the trusted global source of essential and advanced chemicals, empowering scientists and researchers to drive progress in science and industry.

Contact

Address: 3281 E Guasti Rd

Ontario, CA 91761, United States

Phone: (601) 213-4426

Email: info@benchchem.com