

Cross-Validation of ^{18}F -DCFBC PET Findings with Clinical Outcomes: A Comparative Guide

Author: BenchChem Technical Support Team. **Date:** December 2025

Compound of Interest

Compound Name: *Dcfbc*

Cat. No.: *B1669887*

[Get Quote](#)

This guide provides a comprehensive comparison of the performance of ^{18}F -**DCFBC** Positron Emission Tomography (PET) in prostate cancer imaging, cross-validated with clinical outcomes and alternative imaging modalities. The data presented is intended for researchers, scientists, and drug development professionals to objectively evaluate the utility of this imaging agent.

Comparison of ^{18}F -DCFBC PET/CT with ^{18}F -NaF PET/CT in Metastatic Prostate Cancer

A prospective study compared the lesion detection capabilities of ^{18}F -**DCFBC** PET/CT, a Prostate-Specific Membrane Antigen (PSMA)-targeted agent, with ^{18}F -Sodium Fluoride (^{18}F -NaF) PET/CT, a bone-seeking tracer, in patients with metastatic prostate cancer.

Data Presentation

Table 1: Bone Lesion Detection at Baseline^[1]

Imaging Agent	Lesions Detected	Percentage of Total Bone Lesions	P-value
^{18}F -NaF	182/185	98.4%	<0.001
^{18}F -DCFBC (1-hour post-injection)	-	45.4%	<0.001
^{18}F -DCFBC (2-hours post-injection)	-	45.9%	<0.001

Table 2: Pathologic Validation of Lesions (n=6 patients, 7 lesions)[1]

Lesion Type	Imaging Agent	True Positive	True Negative	False Positive	False Negative
Bone (n=4)	^{18}F -NaF	2	0	2	0
^{18}F -DCFBC	0	1	1	2	
Soft Tissue (n=3)	^{18}F -DCFBC	1	0	0	2

Key Findings

- In patients with early or metastatic castrate-sensitive prostate cancer undergoing treatment, ^{18}F -NaF PET/CT detected significantly more bone lesions than ^{18}F -DCFBC PET/CT.[1]
- However, in cases of advanced metastatic castrate-resistant prostate cancer, ^{18}F -DCFBC PET/CT demonstrated good concordance with ^{18}F -NaF PET/CT.[1]
- The diagnostic utility of ^{18}F -DCFBC PET/CT appears to be influenced by the patient's disease course and treatment status.[1] For instance, in patients on androgen deprivation therapy with PSA levels >2 ng/mL, ^{18}F -DCFBC detected an equal or greater number of lesions compared to ^{18}F -NaF.[1]

Correlation of ^{18}F -DCFBC PET with Multiparametric MRI and Histopathology in Primary Prostate Cancer

A study involving 13 patients with primary prostate cancer who underwent ^{18}F -**DCFBC** PET before a scheduled prostatectomy provides insights into its correlation with multiparametric MRI (mpMRI) and histopathological findings.[\[2\]](#)

Data Presentation

Table 3: Per-Segment and Per-Dominant-Lesion Analysis[\[2\]](#)

Analysis Type	Imaging Modality	Sensitivity	Specificity
Per-Segment	^{18}F -DCFBC PET	up to 0.17	0.96
mpMRI	up to 0.39	0.89	
Per-Dominant-Lesion	^{18}F -DCFBC PET	0.46	-
mpMRI	0.92	-	

Table 4: Correlation of ^{18}F -**DCFBC** Uptake with Pathological and Clinical Markers[\[2\]](#)

Marker	Spearman's ρ
Gleason Score	0.64
PSMA Expression	0.47
Prostate-Specific Antigen (PSA)	0.52

Key Findings

- While mpMRI was more sensitive for detecting primary prostate cancer, ^{18}F -**DCFBC** PET demonstrated higher specificity.[\[2\]](#)
- ^{18}F -**DCFBC** PET was particularly effective in detecting high-grade (Gleason 8 and 9) and larger volume tumors.[\[2\]](#)
- A significant positive correlation was observed between ^{18}F -**DCFBC** uptake and Gleason score, PSMA expression, and PSA levels.[\[2\]](#)

- Notably, ^{18}F -**DCFBC** uptake was significantly lower in benign prostatic hyperplasia compared to primary tumors, suggesting its potential to more specifically identify cancerous lesions.[\[2\]](#)

Clinical Impact of ^{18}F -DCFBC PET/CT in Biochemically Recurrent Prostate Cancer

A prospective study of 68 patients with biochemically recurrent prostate cancer after primary therapy assessed the role of ^{18}F -**DCFBC** PET/CT in lesion detection and its influence on clinical management.[\[3\]](#)

Data Presentation

Table 5: ^{18}F -**DCFBC** PET Positivity Rates by PSA Level[\[3\]](#)

PSA Level (ng/mL)	Positivity Rate
<0.5	15%
0.5 to <1.0	46%
1.0 to <2.0	83%
≥ 2.0	77%

Key Findings

- ^{18}F -**DCFBC** PET/CT detected recurrent lesions in 60.3% of patients with biochemical recurrence.[\[3\]](#)
- The detection rate was strongly correlated with PSA levels, with an optimal cut-off PSA value of 0.78 ng/mL to predict a positive scan.[\[3\]](#)
- The findings from the ^{18}F -**DCFBC** PET/CT scan led to a change in the clinical management plan for 51.2% of the patients who had a positive scan.[\[3\]](#)

Experimental Protocols

^{18}F -DCFBC PET/CT Imaging Protocol

Patients were typically injected intravenously with a bolus of approximately 10 mCi (370 MBq) of ^{18}F -**DCFBC**.^[4] PET imaging was performed at 1 and 2 hours post-injection.^{[1][5]} For primary prostate cancer evaluation, imaging was conducted before the scheduled prostatectomy.^[2] In studies comparing with other modalities, ^{18}F -NaF PET/CT and mpMRI were also performed, often within a month of the ^{18}F -**DCFBC** scan.^{[1][3]}

Histopathological and Immunohistochemical Analysis

Following prostatectomy, the prostate gland was sectioned for detailed histopathological analysis to determine the location and Gleason score of cancerous lesions.^{[2][4]} For correlation studies, immunohistochemical staining for PSMA was performed on tissue samples obtained from biopsies or surgical specimens to compare with ^{18}F -**DCFBC** uptake.^[5]

Visualizations

Experimental Workflow for Primary Prostate Cancer Evaluation



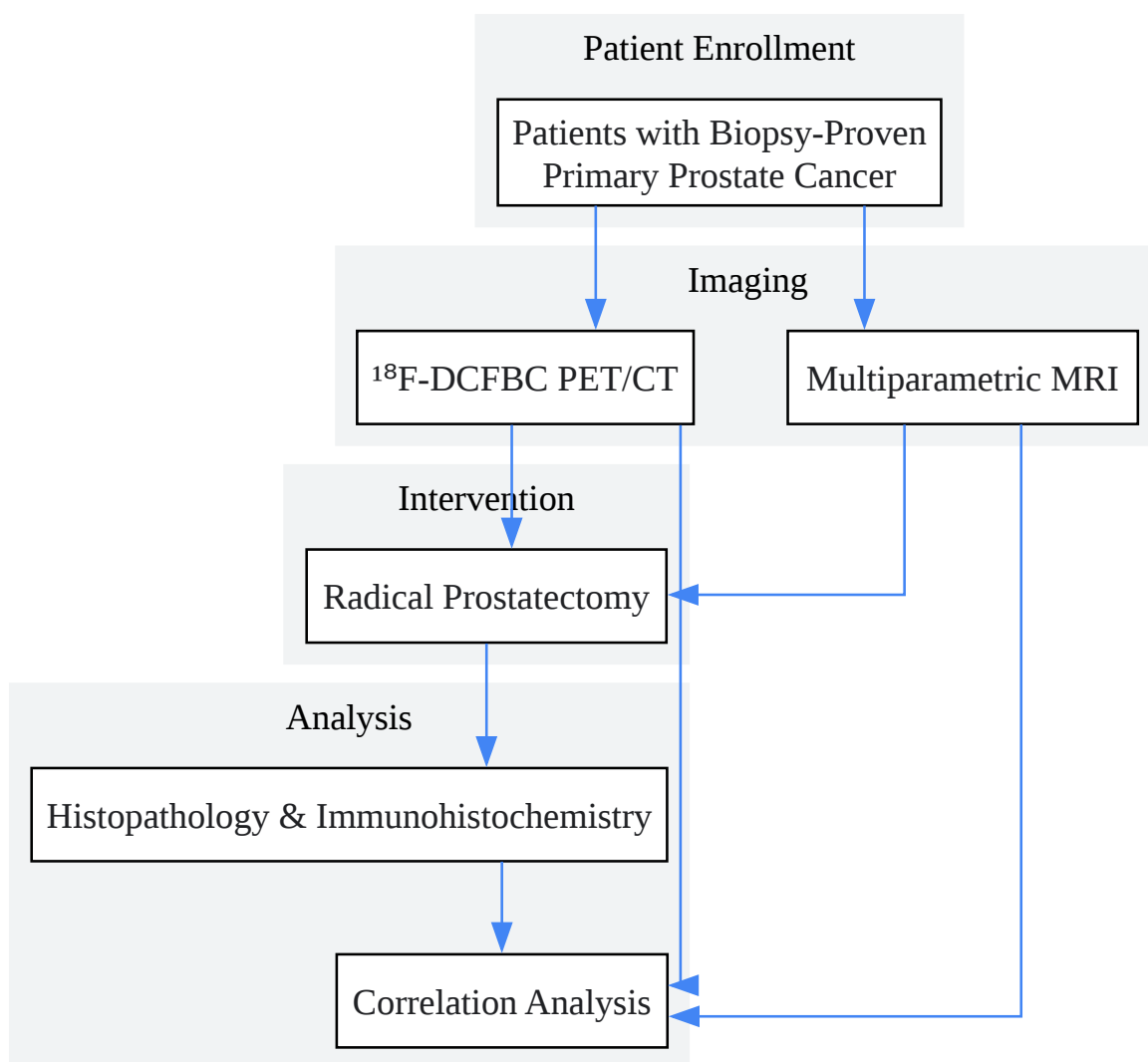

[Click to download full resolution via product page](#)

Caption: Workflow for correlating ^{18}F -DCFBC PET and mpMRI with histopathology.

Logical Relationship for Clinical Management in Recurrent Prostate Cancer



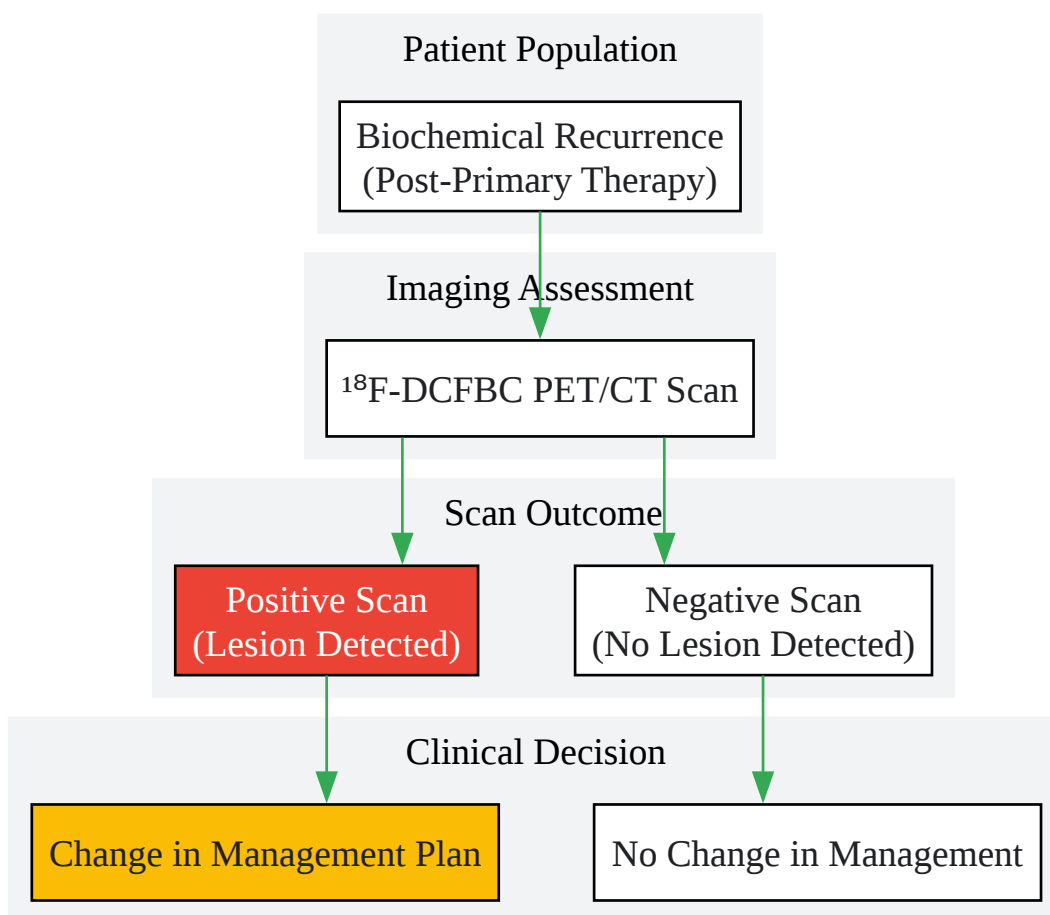

[Click to download full resolution via product page](#)

Caption: Impact of ¹⁸F-**DCFBC** PET/CT on clinical decisions in recurrent prostate cancer.

Note: Information on signaling pathways related to ¹⁸F-**DCFBC** uptake was not available in the provided search results.

Need Custom Synthesis?

BenchChem offers custom synthesis for rare earth carbides and specific isotopic labeling.

Email: info@benchchem.com or [Request Quote Online](#).

References

- 1. jnm.snmjournals.org [jnm.snmjournals.org]

- 2. 18F-DCFBC PET/CT for PSMA-Based Detection and Characterization of Primary Prostate Cancer - PMC [pmc.ncbi.nlm.nih.gov]
- 3. Clinical impact of PSMA-based 18F-DCFBC PET/CT imaging in patients with biochemically recurrent prostate cancer after primary local therapy - PubMed [pubmed.ncbi.nlm.nih.gov]
- 4. ClinicalTrials.gov [clinicaltrials.gov]
- 5. jnm.snmjournals.org [jnm.snmjournals.org]
- To cite this document: BenchChem. [Cross-Validation of ¹⁸F-DCFBC PET Findings with Clinical Outcomes: A Comparative Guide]. BenchChem, [2025]. [Online PDF]. Available at: [https://www.benchchem.com/product/b1669887#cross-validation-of-f-dcfbc-pet-findings-with-clinical-outcomes]

Disclaimer & Data Validity:

The information provided in this document is for Research Use Only (RUO) and is strictly not intended for diagnostic or therapeutic procedures. While BenchChem strives to provide accurate protocols, we make no warranties, express or implied, regarding the fitness of this product for every specific experimental setup.

Technical Support: The protocols provided are for reference purposes. Unsure if this reagent suits your experiment? [[Contact our Ph.D. Support Team for a compatibility check](#)]

Need Industrial/Bulk Grade? [Request Custom Synthesis Quote](#)

BenchChem

Our mission is to be the trusted global source of essential and advanced chemicals, empowering scientists and researchers to drive progress in science and industry.

Contact

Address: 3281 E Guasti Rd
Ontario, CA 91761, United States
Phone: (601) 213-4426
Email: info@benchchem.com