

Correcting for soft tissue attenuation in Iofetamine SPECT

Author: BenchChem Technical Support Team. **Date:** December 2025

Compound of Interest

Compound Name: Iofetamine

Cat. No.: B3416847

[Get Quote](#)

Technical Support Center: Iofetamine SPECT

This guide provides troubleshooting assistance and answers to frequently asked questions for researchers, scientists, and drug development professionals working with **Iofetamine** (IMP) SPECT, focusing on the critical aspect of correcting for photon attenuation.

Frequently Asked Questions (FAQs)

Q1: What is photon attenuation in the context of **Iofetamine** SPECT brain imaging?

A1: In **Iofetamine** SPECT, photon attenuation is the process where gamma rays emitted from the tracer within the brain are absorbed or scattered by the surrounding tissues, such as the skull and brain parenchyma, before they can reach the detector.^[1] This phenomenon can lead to an underestimation of radiotracer concentration in deeper brain structures and can degrade overall image quality.^[1]

Q2: Why is attenuation correction (AC) crucial for quantitative **Iofetamine** SPECT?

A2: Attenuation correction is essential for the quantitative accuracy and clinical utility of **Iofetamine** SPECT.^{[1][2]} Without proper correction, the resulting images will not accurately reflect the true distribution of the radiotracer, leading to potential misinterpretation of regional cerebral blood flow (rCBF).^{[2][3][4]} Accurate AC is particularly vital for reliable diagnosis and longitudinal studies in neurodegenerative diseases and other neurological disorders.^{[1][5]}

Studies have shown significant differences in regional count estimates depending on whether and how attenuation is compensated.[2]

Q3: What are the common methods for attenuation correction in brain SPECT?

A3: The two primary methods for attenuation correction in brain SPECT are:

- Chang's Method: An analytical method that assumes a uniform attenuation coefficient throughout the head and applies a correction factor post-reconstruction.[5][6][7]
- CT-based Attenuation Correction (CTAC): This method uses a co-registered CT scan to create a patient-specific attenuation map.[5][6] This map accounts for the non-uniform attenuation properties of different tissues like the skull and brain matter, providing a more accurate correction.[6][7]

Q4: Which attenuation correction method is superior for **lofetamine** SPECT?

A4: CT-based attenuation correction (CTAC) is considered superior to Chang's method for brain SPECT.[5][6] CTAC provides a more precise correction because it accounts for the non-uniform attenuation of the head, including the skull and any patient-specific anatomical variations or defects.[6][7] A review of 14 studies found CTAC to be superior in 11 of them, with the remaining three finding no significant difference.[5] The use of hybrid SPECT/CT systems minimizes the risk of mismatch between the SPECT and CT images, further enhancing the accuracy of CTAC.[6]

Troubleshooting Guide

Q5: My reconstructed **lofetamine** SPECT images show artificially decreased uptake in deep brain structures or near the skull. What is the likely cause?

A5: This is a classic sign of uncorrected or inadequately corrected photon attenuation. The dense skull absorbs a significant number of photons, and without an accurate correction map, the areas adjacent to and deep within the brain will appear to have lower tracer uptake.[7]

- Probable Cause: Lack of attenuation correction or use of a method that assumes uniform attenuation (like Chang's) which cannot fully account for the skull's high density.[6][7]

- Solution: Re-reconstruct the data using a CT-based attenuation correction (CTAC) method if a CT scan was acquired.[6] For future studies, implementing a SPECT/CT protocol is highly recommended for accurate quantification.[8]

Q6: I observe a focal perfusion defect that does not align with the patient's clinical presentation. Could this be an artifact?

A6: Yes, such a defect could be an artifact rather than a true physiological finding. The most common sources of artifacts in SPECT imaging are patient motion and equipment-related issues.[9][10]

- Probable Causes:
 - Patient Motion: Abrupt or gradual movement during the scan can introduce significant artifacts.[9] Motion of even one pixel can be consequential.[9]
 - Equipment Malfunction: An incorrect center of rotation (COR), non-uniform detector response, or the use of incorrect or mismatched collimators can create false defects.[10] For example, a triple-headed SPECT system accidentally equipped with two ultrahigh-resolution collimators and one general-purpose collimator was reported to cause a false cerebral blood flow defect.[10]
- Solution:
 - Review Raw Data: Carefully inspect the raw projection data in a cine loop to check for patient motion.[11]
 - Perform Quality Control: Ensure that routine quality control procedures for the SPECT system, including COR, uniformity, and resolution checks, are performed regularly and are within acceptable limits.[12]
 - Verify Setup: Double-check that the correct collimators are mounted properly for all detector heads before acquisition.[10][12]

Q7: My quantitative rCBF values are inconsistent, especially in a patient with a history of head surgery or an unusual skull shape. Why might this be happening?

A7: This issue is likely due to the limitations of using a uniform attenuation correction method, like Chang's, in a patient with non-uniform anatomy.[\[7\]](#)

- Probable Cause: Chang's method assumes a uniform attenuation coefficient for the entire head, which is inaccurate in the presence of a bone defect, surgical changes, or significant anatomical variation.[\[7\]](#) This leads to errors in the correction and subsequent quantification.
- Solution: CT-based attenuation correction is the recommended solution. The CT scan will provide an accurate map of the attenuation coefficients, correctly accounting for the presence or absence of bone and allowing for a much more accurate quantification of tracer uptake.[\[7\]](#)

Q8: I suspect a misalignment between the SPECT and CT scans used for attenuation correction. What is the impact of this, and how can it be corrected?

A8: Misalignment between the SPECT and CT images is a significant source of error that can lead to major artifacts in the corrected images.[\[6\]](#)

- Impact: If the CT-derived attenuation map is not perfectly aligned with the SPECT emission data, it can lead to either an over- or under-correction of counts in certain areas, creating artificial "hot" or "cold" spots.[\[9\]](#)
- Solution:
 - Utilize Hybrid SPECT/CT: The best way to prevent this is by using an integrated SPECT/CT scanner, which minimizes the chance of patient movement between the two scans.[\[6\]](#)
 - Image Registration Software: If separate scanners are used, employ image registration software to align the CT and SPECT datasets accurately before reconstruction.
 - Quality Assurance: Always visually inspect the fused SPECT/CT images to ensure proper alignment before proceeding with the final reconstruction and analysis.

Quantitative Data Summary

For accurate quantitative analysis in **lofetamine** SPECT, CT-based attenuation correction provides superior results compared to simpler methods or no correction.

Attenuation Correction Method	Description	Advantages	Disadvantages	Impact on Brain SPECT Images
None (No AC)	Images are reconstructed without any correction for photon attenuation.	Simple and fast processing.	Inaccurate quantification; artificially low counts in deep structures.[2]	Unreliable for quantitative assessment.[2]
Chang's Method	Assumes a uniform attenuation coefficient for the entire head.[6]	Computationally simple; better than no AC.	Does not account for non-uniformities like the skull or head holder; inaccurate with anatomical variations.[6][7]	Provides more uniform images than No AC, but can still be quantitatively inaccurate.[7]
CT-Based AC (CTAC)	Uses a co-registered CT scan to create a patient-specific, non-uniform attenuation map. [6]	Highly accurate; corrects for skull, head holder, and anatomical defects.[5][6][7]	Requires a CT scan, leading to a slightly higher radiation dose and cost.[13]	Considered the "gold standard" for providing the most accurate regional radioactivity measurements. [2][6]

Experimental Protocols

Protocol: CT-Based Attenuation Correction for **lofetamine** SPECT

This protocol outlines the key steps for acquiring **lofetamine** SPECT data with concurrent CT-based attenuation correction using a hybrid SPECT/CT system.

- Patient Preparation and Radiotracer Administration:
 - Follow standard clinical protocols for patient preparation.
 - Administer **lofetamine** (e.g., 123I-IMP) intravenously as per the research protocol.[1]
 - Allow for the recommended uptake period before imaging (optimal scan time is often 30-40 minutes post-injection).[4]
- Patient Positioning:
 - Position the patient comfortably on the scanner bed to minimize motion during the acquisition.
 - Use a dedicated head holder to ensure stable head position. Note that the head holder itself can cause attenuation, which will be corrected by the CTAC method.[6]
- CT Acquisition for Attenuation Map:
 - Perform a low-dose CT scan of the head immediately before or after the SPECT acquisition, without moving the patient.
 - Typical CT parameters are optimized for generating an attenuation map, not for diagnostic quality, to minimize radiation dose.
- SPECT Acquisition:
 - Acquire SPECT data using parameters optimized for 123I.
 - Use a multi-head SPECT system to reduce acquisition time.
 - Ensure the acquisition covers the entire brain volume.
- Image Reconstruction:
 - The system software will first convert the CT Hounsfield units into a linear attenuation coefficient map corresponding to the energy of the 123I photons.

- Use an iterative reconstruction algorithm, such as Ordered Subsets Expectation Maximization (OSEM), for the SPECT data.[\[6\]](#)
- Incorporate the CT-derived attenuation map, along with corrections for scatter and resolution recovery, into the OSEM reconstruction process.[\[7\]](#) A typical OSEM parameter might be 10 iterations and 9 subsets.[\[6\]](#)
- Quality Control and Analysis:
 - Verify the co-registration of the SPECT and CT data.
 - Analyze the final, attenuation-corrected SPECT images for quantitative assessment of regional cerebral blood flow.

Mandatory Visualizations



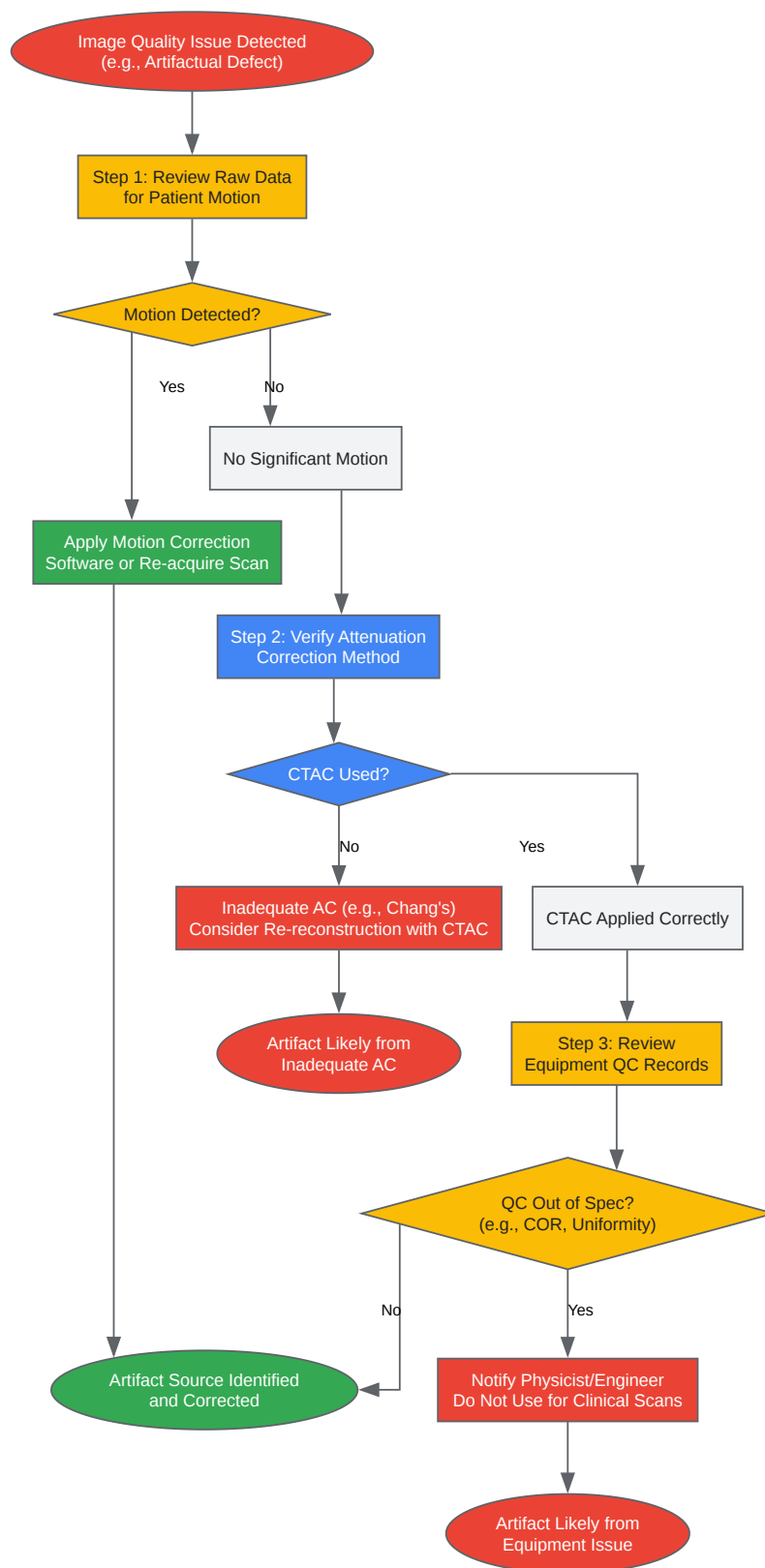

[Click to download full resolution via product page](#)

Caption: Troubleshooting workflow for common artifacts in **Iofetamine** SPECT.



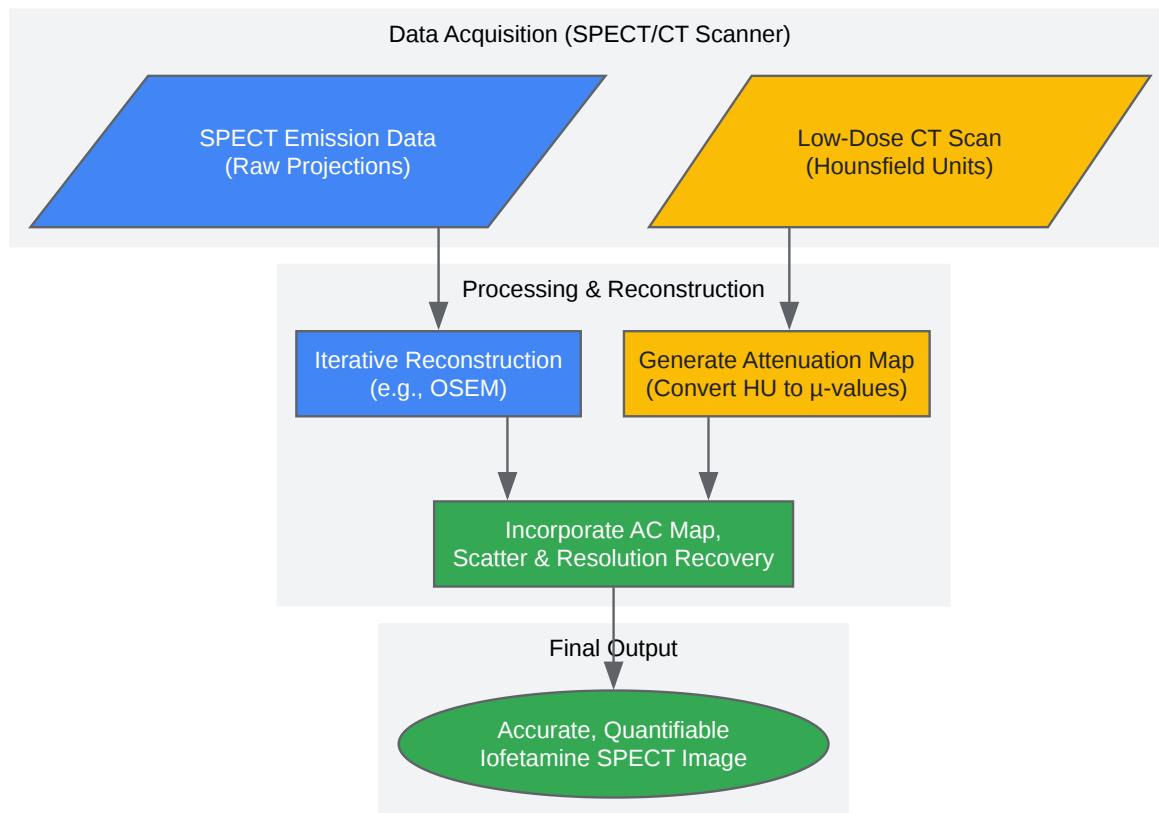

[Click to download full resolution via product page](#)

Caption: Logical workflow for CT-based attenuation correction (CTAC) in SPECT.

Need Custom Synthesis?

BenchChem offers custom synthesis for rare earth carbides and specific isotopic labeling.

Email: info@benchchem.com or [Request Quote Online](#).

References

- 1. [Quantification of brain perfusion SPECT with N-isopropyl-p-iodoamphetamine using noninvasive microsphere method: estimation of arterial input by dynamic imaging] - PubMed [pubmed.ncbi.nlm.nih.gov]

- 2. Attenuation compensation in 99mTc SPECT brain imaging: a comparison of the use of attenuation maps derived from transmission versus emission data in normal scans - PubMed [pubmed.ncbi.nlm.nih.gov]
- 3. Alzheimer disease: quantitative analysis of I-123-iodoamphetamine SPECT brain imaging - PubMed [pubmed.ncbi.nlm.nih.gov]
- 4. Quantitative mapping of regional cerebral blood flow using iodine-123-IMP and SPECT - PubMed [pubmed.ncbi.nlm.nih.gov]
- 5. epos.myesr.org [epos.myesr.org]
- 6. Influences of reconstruction and attenuation correction in brain SPECT images obtained by the hybrid SPECT/CT device: evaluation with a 3-dimensional brain phantom - PMC [pmc.ncbi.nlm.nih.gov]
- 7. Influence of Attenuation Correction by Brain Perfusion SPECT/CT Using a Simulated Abnormal Bone Structure: Comparison Between Chang and CT Methods - PubMed [pubmed.ncbi.nlm.nih.gov]
- 8. journals.viamedica.pl [journals.viamedica.pl]
- 9. Recognizing and preventing artifacts with SPECT and PET imaging | Radiology Key [radiologykey.com]
- 10. Brain SPECT artifact in multidetector SPECT system - PubMed [pubmed.ncbi.nlm.nih.gov]
- 11. m.youtube.com [m.youtube.com]
- 12. health.tas.gov.au [health.tas.gov.au]
- 13. Understanding Attenuation Correction - Digirad [digirad.com]
- To cite this document: BenchChem. [Correcting for soft tissue attenuation in Iofetamine SPECT]. BenchChem, [2025]. [Online PDF]. Available at: [https://www.benchchem.com/product/b3416847#correcting-for-soft-tissue-attenuation-in-iofetamine-spect]

Disclaimer & Data Validity:

The information provided in this document is for Research Use Only (RUO) and is strictly not intended for diagnostic or therapeutic procedures. While BenchChem strives to provide accurate protocols, we make no warranties, express or implied, regarding the fitness of this product for every specific experimental setup.

Technical Support: The protocols provided are for reference purposes. Unsure if this reagent suits your experiment? [[Contact our Ph.D. Support Team for a compatibility check](#)]

Need Industrial/Bulk Grade? [Request Custom Synthesis Quote](#)

BenchChem

Our mission is to be the trusted global source of essential and advanced chemicals, empowering scientists and researchers to drive progress in science and industry.

Contact

Address: 3281 E Guasti Rd

Ontario, CA 91761, United States

Phone: (601) 213-4426

Email: info@benchchem.com