

# Comparative Histopathological Analysis of Cardiac Tissue: Lychnopholide vs. Doxorubicin

**Author:** BenchChem Technical Support Team. **Date:** December 2025

## Compound of Interest

Compound Name: *Lychnopholide*

Cat. No.: *B1675726*

[Get Quote](#)

A guide for researchers on the known cardiotoxic effects of **Lychnopholide** in contrast to the well-documented histopathological impact of Doxorubicin.

## Introduction

**Lychnopholide**, a sesquiterpene lactone with potential anticancer properties, has raised concerns regarding its cardiotoxicity. While detailed histopathological data on **Lychnopholide's** effects on cardiac tissue are currently limited in published literature, its adverse cardiac effects warrant a comparative analysis with well-established cardiotoxic agents. This guide provides a comparison between the known cardiac effects of **Lychnopholide** and the extensively documented histopathological changes induced by Doxorubicin, a widely used and studied cardiotoxic chemotherapy drug. This comparison aims to offer a framework for researchers investigating the cardiac safety profile of **Lychnopholide** and other novel compounds.

## Data Presentation: Lychnopholide vs. Doxorubicin Cardiotoxicity

The following table summarizes the currently available data on the cardiotoxic effects of **Lychnopholide** and the well-established data for Doxorubicin. It is important to note the disparity in the level of detail, highlighting the need for further histopathological investigation into **Lychnopholide's** cardiac effects.

Feature	Lychnopholide	Doxorubicin
Primary Cardiac Effect	Heart failure, mortality in mice	Cardiomyopathy, heart failure[1][2]
Echocardiographic Findings	Ballooned apex of the left ventricle	Left ventricular dysfunction
Histopathological Findings	Data not available in current literature	Myocyte vacuolization, myofibrillar loss, inflammatory cell infiltration, interstitial fibrosis[1][2][3]
Mechanism of Cardiotoxicity	Not fully elucidated	Production of reactive oxygen species, mitochondrial dysfunction, DNA damage[1][4]

## Histopathological Comparison

Due to the absence of specific histopathological studies on **Lychnopholide**, this section details the well-documented cardiac tissue changes induced by Doxorubicin as a reference for potential future studies on **Lychnopholide**.

## Doxorubicin-Induced Cardiac Histopathology

Histopathological examination of cardiac tissue following Doxorubicin administration typically reveals a spectrum of dose- and time-dependent changes:

- **Myocyte Damage:** The earliest changes often involve vacuolization of the cytoplasm within cardiomyocytes.[2] This is frequently accompanied by the loss of myofibrils, leading to a disorganized appearance of the cardiac muscle fibers.[1][3]
- **Inflammation:** An infiltration of inflammatory cells, such as macrophages and lymphocytes, is commonly observed in the interstitial spaces of the myocardium.[2]
- **Fibrosis:** Chronic Doxorubicin cardiotoxicity is characterized by the excessive deposition of collagen fibers in the interstitial and perivascular spaces, a condition known as cardiac

fibrosis.[1] This fibrosis disrupts the normal architecture of the heart and contributes to impaired cardiac function.

## Experimental Protocols

For researchers planning to investigate the histopathological effects of **Lychnopholide** on cardiac tissue, the following standard protocols, widely used in the assessment of drug-induced cardiotoxicity, are recommended.

### Animal Model and Dosing

- **Animal Model:** Male Sprague-Dawley rats or BALB/c mice are commonly used models for cardiotoxicity studies.
- **Dosing Regimen:** A dose-response study should be conducted to determine the appropriate concentrations of **Lychnopholide**. A control group receiving the vehicle and a positive control group receiving a known cardiotoxic agent like Doxorubicin should be included.

### Tissue Collection and Preparation

- At the end of the treatment period, animals are euthanized, and their hearts are excised.
- The hearts are weighed and then fixed in 10% neutral buffered formalin for at least 24 hours.
- Following fixation, the hearts are processed through graded alcohols and xylene and embedded in paraffin wax.

### Histopathological Staining and Analysis

- **Hematoxylin and Eosin (H&E) Staining:** This is a standard staining method to visualize the overall morphology of the cardiac tissue, including myocyte integrity, inflammation, and necrosis.
- **Masson's Trichrome Staining:** This technique is used to specifically detect and quantify collagen deposition (fibrosis), which stains blue, while muscle fibers stain red and nuclei stain black.[5]

- Picrosirius Red Staining: This method is also used for the visualization of collagen fibers and is particularly useful for assessing collagen type and organization under polarized light.[6]
- Immunohistochemistry: Staining for specific markers can provide further insights. For example, staining for markers of apoptosis (e.g., cleaved caspase-3) or inflammation (e.g., CD68 for macrophages) can be performed.

## Quantitative Analysis

- Histopathological changes should be scored semi-quantitatively by a trained pathologist blinded to the treatment groups.
- The extent of fibrosis can be quantified using image analysis software on Masson's Trichrome or Picrosirius Red stained sections. The fibrotic area is typically expressed as a percentage of the total myocardial area.

## Mandatory Visualization



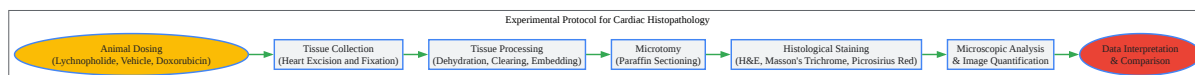

[Click to download full resolution via product page](#)

Caption: Workflow for histopathological analysis of cardiac tissue.



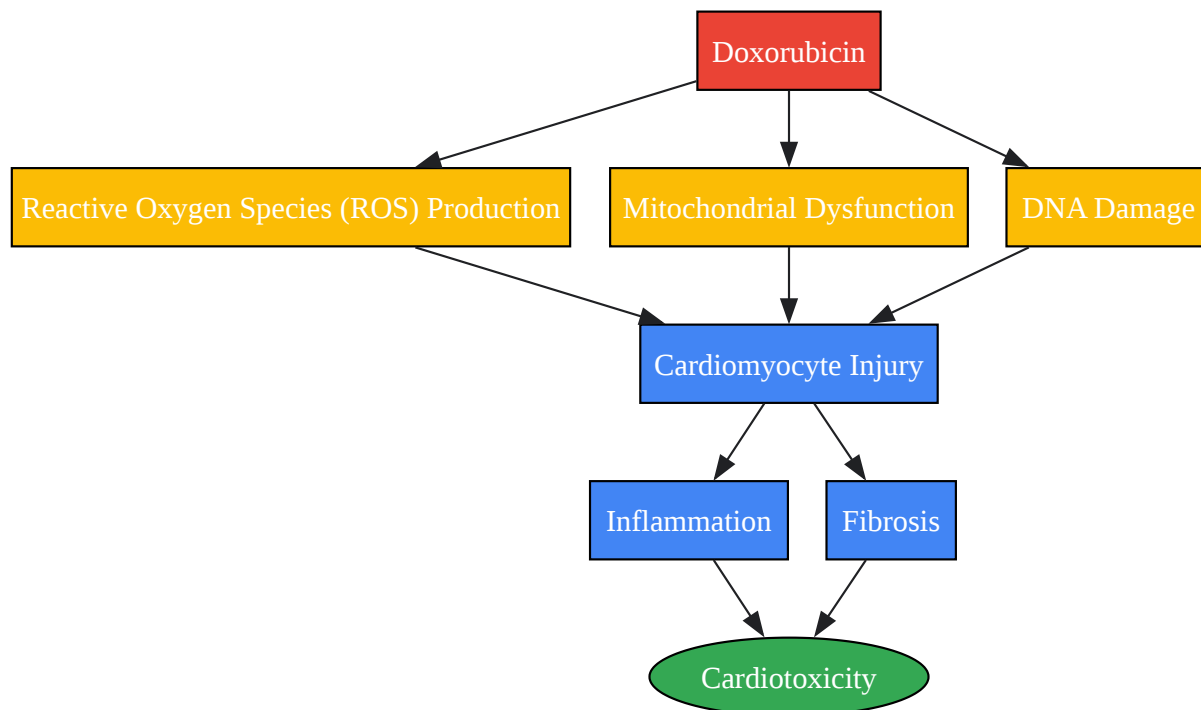

[Click to download full resolution via product page](#)

#### Need Custom Synthesis?

BenchChem offers custom synthesis for rare earth carbides and specific isotopic labeling.

Email: [info@benchchem.com](mailto:info@benchchem.com) or [Request Quote Online](#).

## References

- 1. [mdpi.com](https://mdpi.com) [[mdpi.com](https://mdpi.com)]
- 2. [researchgate.net](https://researchgate.net) [[researchgate.net](https://researchgate.net)]
- 3. [pubs.aip.org](https://pubs.aip.org) [[pubs.aip.org](https://pubs.aip.org)]
- 4. Pathophysiological mechanisms of cardiotoxicity in chemotherapeutic agents | Russian Open Medical Journal [[romj.org](https://romj.org)]
- 5. [researchgate.net](https://researchgate.net) [[researchgate.net](https://researchgate.net)]

- 6. Rapid quantification of myocardial fibrosis: a new macro-based automated analysis - PMC [pmc.ncbi.nlm.nih.gov]
- To cite this document: BenchChem. [Comparative Histopathological Analysis of Cardiac Tissue: Lychnopholide vs. Doxorubicin]. BenchChem, [2025]. [Online PDF]. Available at: [https://www.benchchem.com/product/b1675726#histopathological-analysis-of-cardiac-tissue-post-lychnopholide-treatment]

---

#### Disclaimer & Data Validity:

The information provided in this document is for Research Use Only (RUO) and is strictly not intended for diagnostic or therapeutic procedures. While BenchChem strives to provide accurate protocols, we make no warranties, express or implied, regarding the fitness of this product for every specific experimental setup.

**Technical Support:** The protocols provided are for reference purposes. Unsure if this reagent suits your experiment? [[Contact our Ph.D. Support Team for a compatibility check](#)]

**Need Industrial/Bulk Grade?** [Request Custom Synthesis Quote](#)

## BenchChem

Our mission is to be the trusted global source of essential and advanced chemicals, empowering scientists and researchers to drive progress in science and industry.

#### Contact

Address: 3281 E Guasti Rd  
Ontario, CA 91761, United States  
Phone: (601) 213-4426  
Email: [info@benchchem.com](mailto:info@benchchem.com)