

# Assessing Myocardial Viability: A Comparative Guide to Mangafodipir-Enhanced MRI

**Author:** BenchChem Technical Support Team. **Date:** December 2025

## Compound of Interest

Compound Name: Mangafodipir Trisodium

Cat. No.: B1662857

[Get Quote](#)

For Researchers, Scientists, and Drug Development Professionals

The accurate assessment of myocardial viability is crucial for guiding therapeutic decisions in patients with coronary artery disease. While several imaging modalities are available, mangafodipir-enhanced Magnetic Resonance Imaging (MRI), also known as MEMRI, has emerged as a promising technique that directly visualizes viable heart muscle. This guide provides an objective comparison of MEMRI with established methods—Late Gadolinium Enhancement (LGE) MRI, Single-Photon Emission Computed Tomography (SPECT), and Positron Emission Tomography (PET)—supported by experimental data.

## Principle of Mangafodipir-Enhanced MRI

Mangafodipir (Mn-DPDP) is a manganese-based contrast agent. After intravenous administration, it is taken up by viable cardiomyocytes through voltage-gated L-type calcium channels.<sup>[1]</sup> Manganese ions ( $Mn^{2+}$ ), being paramagnetic, shorten the T1 relaxation time of the surrounding tissue, leading to a brighter signal on T1-weighted MR images.<sup>[1]</sup> This uptake is dependent on intact cell membranes and functioning ion channels, making it a direct marker of myocyte viability. In contrast, non-viable or scarred tissue does not take up mangafodipir and thus appears darker.

## Quantitative Comparison of Imaging Modalities

The diagnostic performance of an imaging technique is paramount. The following tables summarize the quantitative data from various studies, comparing the performance of MEMRI,

LGE-MRI, SPECT, and PET in assessing myocardial viability.

Table 1: Mangafodipir-Enhanced MRI (MEMRI) vs. Late Gadolinium Enhancement (LGE) MRI

| Parameter                                | Key Findings  |
|--|---|
| Infarct Size Correlation                 | Good agreement between MEMRI and LGE for measuring infarct size.[2]   |
| Dysfunctional Myocardium Detection       | MEMRI was more sensitive than LGE in detecting dysfunctional myocardium (40.5% ± 11.9% vs. 34.9% ± 13.9%).  |
| Correlation with Wall Motion Abnormality | MEMRI demonstrated a stronger correlation with abnormal wall motion compared to LGE ( $r^2=0.72$ vs. 0.55).   |
| Differentiation of Stunned Myocardium    | MEMRI can differentiate between stunned and infarcted myocardium by showing intermediate manganese uptake in the peri-infarct regions, which can recover over time. |

Table 2: Mangafodipir-Enhanced MRI (MEMRI) vs. Positron Emission Tomography (PET)

| Parameter                  | Key Findings   |
|----------------------------|--|
| Agreement on Viability     | Excellent agreement between MEMRI and <sup>18</sup> F-FDG PET in the quantification of myocardial viability.         |
| Correlation with Histology | Both MEMRI and PET demonstrate good agreement with histological findings for determining infarct size.               |
| Quantitative Correlation   | Myocardial T1 values in MEMRI correlate with <sup>18</sup> F-FDG standard uptake values and influx constants in PET. |

Table 3: Indirect Comparison of Mangafodipir-Enhanced MRI (MEMRI) and Single-Photon Emission Computed Tomography (SPECT)

| Parameter                                   | Key Findings  |
|---|---|
| Non-Viable Myocardium Detection (vs. PET)   | LGE-CMR (a related MRI technique) identifies a higher percentage of non-viable segments compared to SPECT when both are compared to PET (CMR: 28.1%, SPECT: 11.8%). <a href="#">[2]</a>   |
| Diagnostic Accuracy (General CMR vs. SPECT) | In a meta-analysis, general cardiac MRI showed superior diagnostic accuracy for coronary artery disease compared to SPECT. <a href="#">[3]</a> <a href="#">[4]</a>  |
| Small Animal Model Comparison               | In a head-to-head comparison in a rat model of myocardial infarction, MRI was found to be superior to both SPECT and PET in accurately depicting the infarct, showing the closest correlation with histology. <a href="#">[5]</a> |
| Diagnostic Accuracy of SPECT (vs. PET)      | A meta-analysis comparing SPECT with PET for myocardial viability found a pooled sensitivity of 82% and specificity of 88% for SPECT. <a href="#">[6]</a>   |

## Experimental Protocols

Detailed methodologies are crucial for the replication and validation of experimental findings.

### Mangafodipir-Enhanced MRI (MEMRI) Protocol (Clinical)

- Patient Population: Patients with known or suspected coronary artery disease and left ventricular dysfunction.
- Contrast Agent and Dosage: **Mangafodipir trisodium** (MnDPDP) administered intravenously. A typical dose is 5 µmol/kg.
- Image Acquisition:

- Baseline Imaging: Pre-contrast T1 maps are acquired using a modified Look-Locker inversion recovery (MOLLI) sequence.
- Contrast Administration: Mangafodipir is infused intravenously.
- Post-Contrast Imaging: Serial T1 mapping is performed at multiple time points (e.g., 20 and 40 minutes) post-infusion to assess manganese uptake and washout kinetics.
- Image Analysis:
  - Regions of interest (ROIs) are drawn on the T1 maps to measure the T1 relaxation times in the infarcted, peri-infarct, and remote viable myocardium.
  - A significant shortening of the T1 time in the remote myocardium compared to the infarcted territory indicates viability.

## Late Gadolinium Enhancement (LGE) MRI Protocol

- Contrast Agent and Dosage: Gadolinium-based contrast agent (e.g., gadopentetate dimeglumine) at a dose of 0.1-0.2 mmol/kg.
- Image Acquisition:
  - Contrast is administered as an intravenous bolus.
  - After a delay of 10-20 minutes, T1-weighted inversion-recovery gradient-echo sequences are acquired.
  - The inversion time (TI) is optimized to null the signal from healthy myocardium.
- Image Analysis:
  - Areas of hyperenhancement (bright signal) represent non-viable, scarred tissue where the gadolinium has accumulated in the expanded extracellular space.

## <sup>18</sup>F-FDG PET Protocol

- Patient Preparation: Patients typically undergo a glucose-loading protocol to enhance glucose uptake by viable myocardium.

- Radiotracer and Dosage: Intravenous injection of  $^{18}\text{F}$ -fluorodeoxyglucose ( $^{18}\text{F}$ -FDG).
- Image Acquisition: PET imaging is performed approximately 60 minutes after radiotracer injection.
- Image Analysis: Regions with preserved glucose metabolism (high  $^{18}\text{F}$ -FDG uptake) are considered viable. A mismatch between reduced perfusion (assessed with a perfusion tracer) and preserved metabolism is a classic sign of hibernating myocardium.

## SPECT Protocol

- Radiotracer and Dosage: A perfusion agent such as Technetium-99m sestamibi ( $^{99\text{m}}\text{Tc}$ -sestamibi) or Thallium-201 ( $^{201}\text{Tl}$ ) is injected intravenously at rest and/or during stress.
- Image Acquisition: SPECT images are acquired to assess myocardial perfusion.
- Image Analysis: Areas with reduced tracer uptake at rest that show improved uptake on redistribution or stress images are considered viable. Fixed defects are indicative of scar tissue.

## Visualizing the Pathways and Processes

To better understand the underlying mechanisms and workflows, the following diagrams are provided.



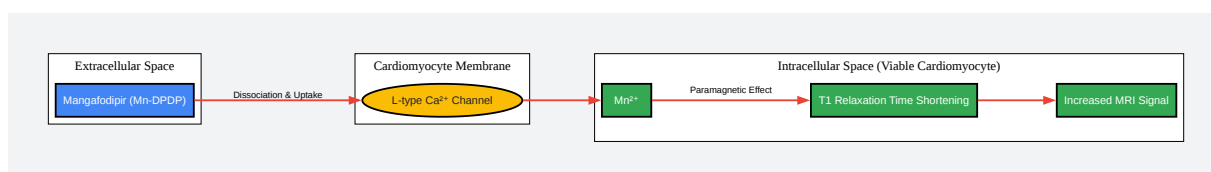

[Click to download full resolution via product page](#)

Mangafodipir uptake pathway in a viable cardiomyocyte.



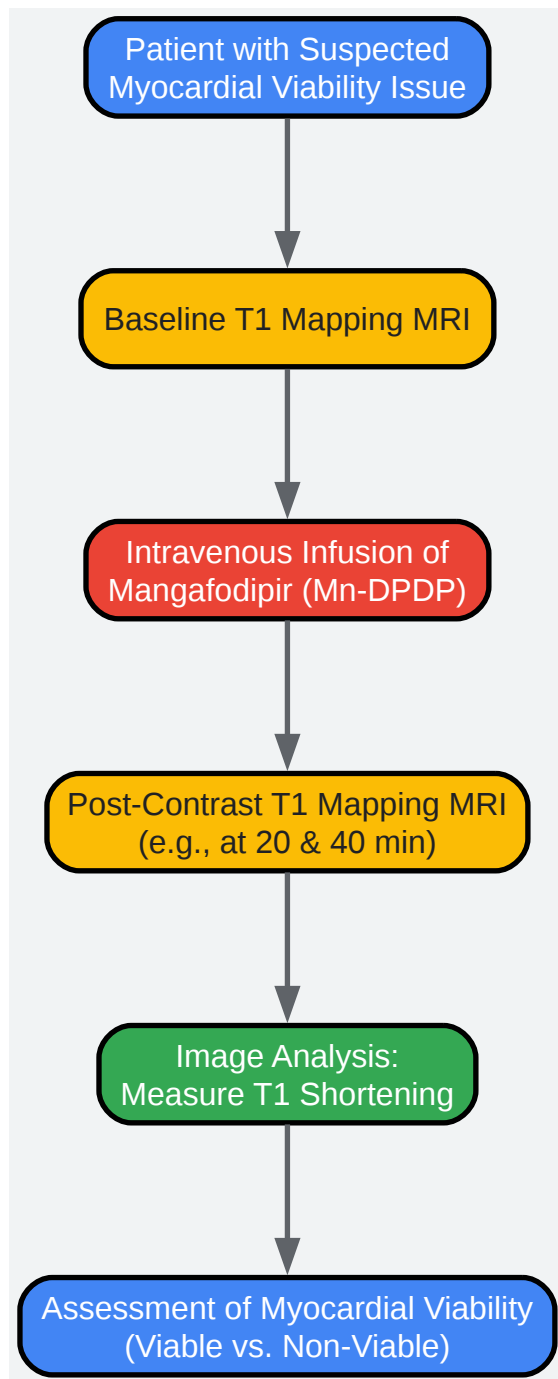

[Click to download full resolution via product page](#)

Experimental workflow for MEMRI in myocardial viability assessment.



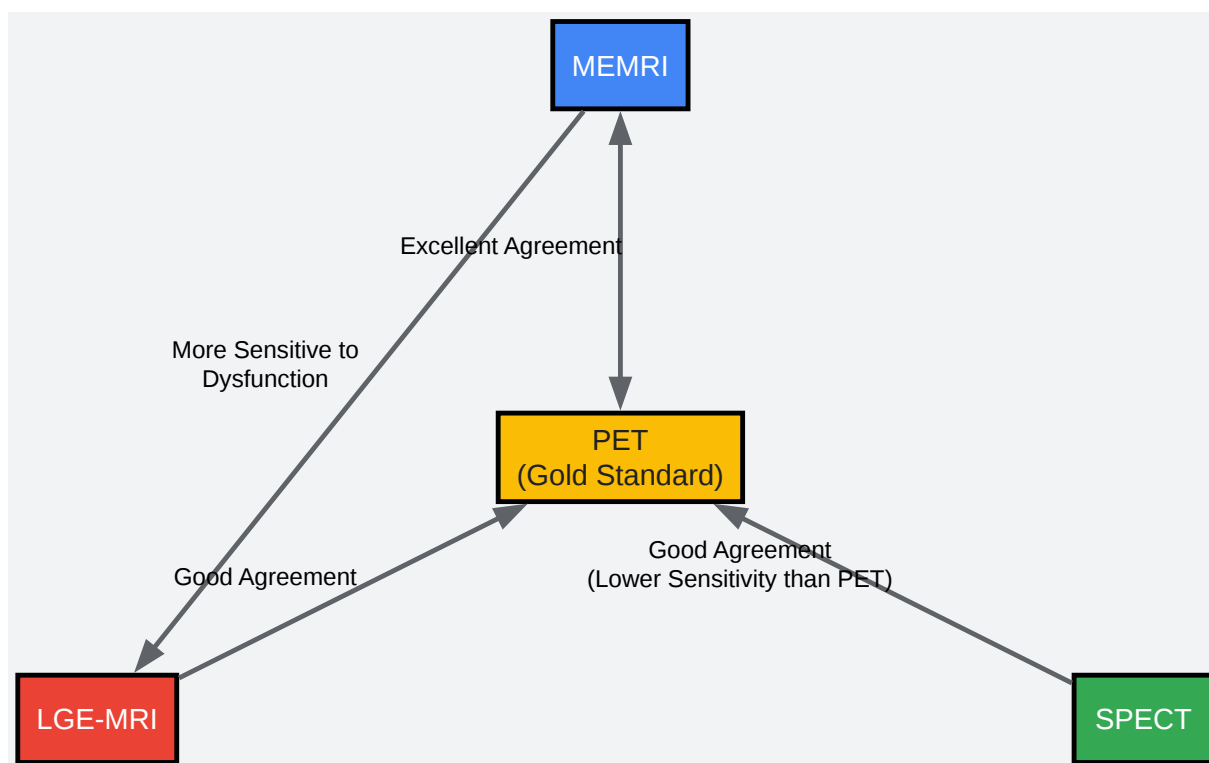

[Click to download full resolution via product page](#)

Logical comparison of myocardial viability imaging modalities.

## Conclusion

Mangafodipir-enhanced MRI is a powerful tool for the assessment of myocardial viability, offering a direct and quantitative method to visualize functional myocardium. Its performance is comparable, and in some aspects superior, to established techniques like LGE-MRI and shows excellent agreement with the gold-standard, PET. While direct comparative data with SPECT is limited, indirect evidence suggests that MRI-based techniques generally offer higher diagnostic accuracy. For researchers and drug development professionals, MEMRI provides a robust and reliable platform for evaluating the efficacy of novel cardioprotective and regenerative therapies.

### Need Custom Synthesis?

BenchChem offers custom synthesis for rare earth carbides and specific isotopic labeling.

Email: [info@benchchem.com](mailto:info@benchchem.com) or [Request Quote Online](#).



## References

- 1. Manganese-enhanced MRI of the myocardium - PMC [pmc.ncbi.nlm.nih.gov]
- 2. Comparative Analysis of Myocardial Viability Multimodality Imaging in Patients with Previous Myocardial Infarction and Symptomatic Heart Failure - PMC [pmc.ncbi.nlm.nih.gov]
- 3. Stress CMR vs. SPECT for Detection of CAD - American College of Cardiology [acc.org]
- 4. profiles.wustl.edu [profiles.wustl.edu]
- 5. Noninvasive assessment of myocardial viability in a small animal model: comparison of MRI, SPECT, and PET - PubMed [pubmed.ncbi.nlm.nih.gov]
- 6. A meta-analysis comparing SPECT with PET for the assessment of myocardial viability in patients with coronary artery disease - PubMed [pubmed.ncbi.nlm.nih.gov]
- To cite this document: BenchChem. [Assessing Myocardial Viability: A Comparative Guide to Mangafodipir-Enhanced MRI]. BenchChem, [2025]. [Online PDF]. Available at: [https://www.benchchem.com/product/b1662857#validation-of-mangafodipir-enhanced-mri-for-assessing-myocardial-viability]

---

### Disclaimer & Data Validity:

The information provided in this document is for Research Use Only (RUO) and is strictly not intended for diagnostic or therapeutic procedures. While BenchChem strives to provide accurate protocols, we make no warranties, express or implied, regarding the fitness of this product for every specific experimental setup.

**Technical Support:** The protocols provided are for reference purposes. Unsure if this reagent suits your experiment? [[Contact our Ph.D. Support Team for a compatibility check](#)]

**Need Industrial/Bulk Grade?** [Request Custom Synthesis Quote](#)

# BenchChem

Our mission is to be the trusted global source of essential and advanced chemicals, empowering scientists and researchers to drive progress in science and industry.

## Contact

Address: 3281 E Guasti Rd

Ontario, CA 91761, United States

Phone: (601) 213-4426

Email: [info@benchchem.com](mailto:info@benchchem.com)