

Application Notes and Protocols for Locking Plates in Comminuted Fibula Fractures

Author: BenchChem Technical Support Team. **Date:** December 2025

Compound of Interest

Compound Name: SQ 27786

Cat. No.: B1681082

[Get Quote](#)

For Researchers, Scientists, and Drug Development Professionals

These application notes provide a comprehensive overview of the use of locking plates for the treatment of comminuted fibula fractures. This document summarizes clinical outcomes, biomechanical principles, and detailed surgical protocols to inform research and development in orthopedic trauma.

Introduction

Comminuted fractures of the distal fibula present a significant challenge in orthopedic surgery. The presence of multiple bone fragments complicates anatomical reduction and stable fixation, which are crucial for optimal healing and restoration of ankle joint function.[1][2] Locking plate technology has emerged as a viable treatment option, particularly in cases of poor bone quality, such as osteoporosis, or in complex fracture patterns where traditional plating techniques may be insufficient.[2][3] Locking plates are designed to provide angular stability, acting as a fixed-angle construct that is less dependent on the friction between the plate and the bone for stability.[4] This characteristic may offer advantages in maintaining fracture reduction and promoting a favorable environment for bone healing in comminuted fractures.

Quantitative Data Summary

The following tables summarize key quantitative data from clinical and biomechanical studies on the use of locking plates in distal fibula fractures, with a focus on comminuted patterns where applicable.

Table 1: Clinical Outcome Data

Study/Author	Plate Type	Number of Patients	Union Rate	Mean Time to Union (weeks)	Complication Rate	Notes
Schepers et al. (2011)[5]	Locking Plate	40	-	-	17.5% (wound complications)	Significantly higher wound complication rate compared to conventional plates (5.5%).[5]
El Fatayri et al. (2019)[6]	Locking Plate	63	81% at 6 weeks, 96.83% at 12 weeks	-	11.12% (wound complications)	No significant difference in union or complication rates compared to non-locking plates.[6]
Cost analysis and clinical outcomes.. (2023)[7]	Pre-contoured Locking Plate	(Part of 380 total)	-	No difference between groups	Increased risk of deep infection	Locking plates were associated with higher costs.[7]
Schepers et al. (2011)[8]	Locking Compression Plate	40	-	-	17.5% (wound complications)	Major complications requiring plate removal

						were significantly higher in the locking plate group.[8]
A comparison of bone union... (2019)[6]	Locking Plate	63	96.83% at 12 weeks	-	11.12%	No significant difference in hardware removal rate compared to non-locking plates.[6]
Fibulär Plate Fixation... (2019)[9]	Locking Plate	24 (5.9% of 404)	99.5% (overall)	-	19.3% (overall)	No correlation between complication rate and fixation technique was identified. [9]
Bariteau et al. (2014)	Locking Plate	-	-	-	-	Biomechanical study, not clinical.
White et al. (2013)[1][10]	Locked one-third tubular plate	8 paired cadaveric limbs	-	-	-	Biomechanical study, not clinical.

Kim et al. (2012)	Locking Plate	-	-	-	-	Biomechanical study, not clinical.
-------------------	---------------	---	---	---	---	------------------------------------

Table 2: Biomechanical Study Data

Study/Author	Plate Type	Specimen	Key Findings
White et al. (2013)[1][10]	Locked one-third tubular plate	8 paired cadaveric limbs	No significant difference in construct stiffness, torque to failure, or energy to failure compared to standard one-third tubular plates for comminuted Weber C fibular fractures.[1][10]
A Biomechanical Comparison... (2015) [11][12]	Distal fibular locking plate	14 fresh-frozen cadaveric legs	No mechanical advantage for locking plates in trimalleolar ankle injuries with normal bone density and without fracture comminution.[11][12]
Use of locking fibular plates... (2024)[13]	Lateral periarticular locked plating	Osteoporotic comminuted fracture model	Dual non-locked one-third tubular plating achieved a greater peak torque to failure than locked plating. No difference in stiffness was observed.[13]

Experimental Protocols / Surgical Technique

The following protocol outlines a generalized surgical technique for the application of a locking plate in a comminuted distal fibula fracture, synthesized from various sources.[\[14\]](#)[\[15\]](#)[\[16\]](#)[\[17\]](#)

3.1. Preoperative Planning

- **Imaging:** Obtain high-quality anteroposterior, lateral, and mortise view radiographs of the injured ankle. A CT scan may be beneficial for complex comminuted fractures to better visualize the fracture pattern and for preoperative planning.
- **Implant Selection:** Choose an appropriate locking plate system. Anatomically pre-contoured plates are often advantageous as they can act as a reduction template.[\[4\]](#) The length of the plate should be sufficient to span the comminuted zone and allow for at least three to four screw holes in the proximal and distal main fragments.
- **Patient Positioning:** The patient is typically placed in a supine position on a radiolucent operating table.[\[14\]](#)[\[17\]](#) A bump may be placed under the ipsilateral hip to facilitate access to the lateral malleolus.

3.2. Surgical Approach

- **Incision:** A standard lateral approach to the distal fibula is performed. Care should be taken to create full-thickness skin flaps and minimize soft tissue stripping to preserve the periosteal blood supply.
- **Fracture Exposure and Reduction:** The fracture site is exposed, and any hematoma is evacuated. Indirect reduction techniques are preferred for comminuted fractures to maintain the vascularity of the bone fragments.[\[15\]](#) This can be achieved through longitudinal traction and the use of the plate as a reduction aid.[\[15\]](#) Kirschner wires or reduction forceps can be used for temporary fixation.[\[17\]](#)

3.3. Plate Application and Fixation

- **Plate Placement:** The selected locking plate is positioned on the lateral aspect of the fibula. For anatomically pre-contoured plates, the plate should fit snugly against the bone.
- **Initial Screw Insertion (Non-locking):** A conventional (non-locking) screw is typically inserted first in the oblong plate hole in the proximal fragment. This allows for fine-tuning of the plate

position and can provide some compression if desired.

- **Distal Fragment Fixation:** Attention is then turned to the distal fragment. At least three locking screws are recommended in the distal fragment for adequate stability. The use of polyaxial locking screws can be advantageous in capturing small distal fragments.
- **Proximal Fragment Fixation:** Following distal fixation, the remaining proximal screws are inserted. These are typically locking screws to provide angular stability.
- **Interfragmentary Screw (Optional):** If a large, reducible fragment exists within the comminuted zone, an interfragmentary lag screw can be placed through the plate or independently before plate application to enhance stability.
- **Syndesmotic Fixation (if required):** If syndesmotic instability is present, a syndesmotic screw is placed through the plate, engaging the tibia. The ankle should be held in a neutral position during syndesmotic screw insertion.[\[16\]](#)

3.4. Closure and Postoperative Management

- **Wound Closure:** The wound is thoroughly irrigated, and closure is performed in layers.
- **Postoperative Protocol:** A standard postoperative protocol includes a period of non-weight-bearing or partial weight-bearing, typically for 6-8 weeks, followed by progressive weight-bearing as tolerated. Early range of motion exercises are encouraged to prevent stiffness. However, some studies have explored immediate weight-bearing protocols with locking plates in stable distal fibula fractures with favorable outcomes.[\[17\]](#)

Diagrams

The following diagrams illustrate the logical workflow of the surgical application of locking plates and the biomechanical principles involved.



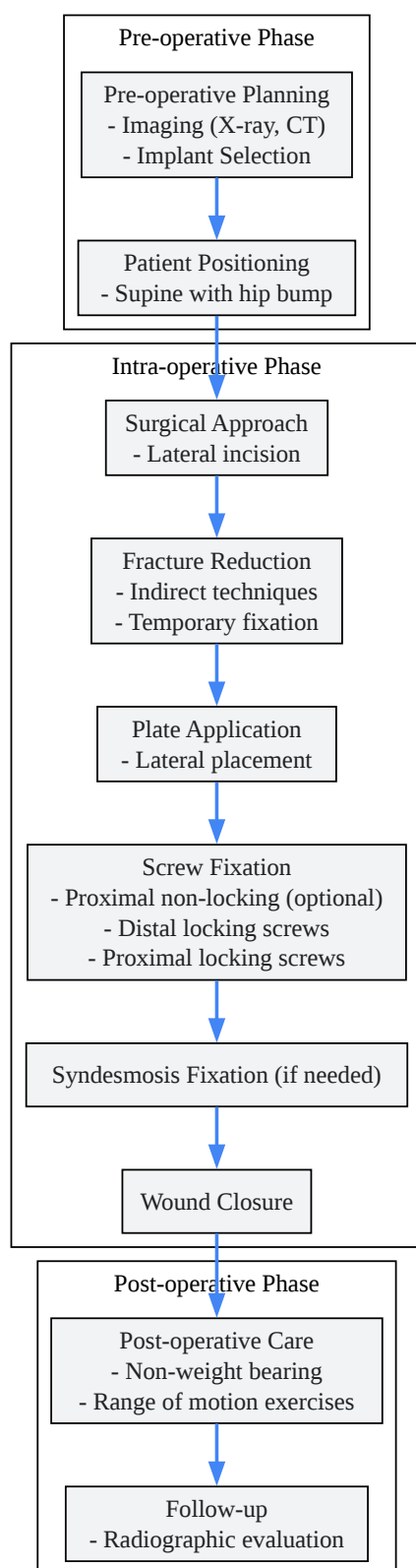

[Click to download full resolution via product page](#)

Caption: Surgical workflow for locking plate fixation of comminuted fibula fractures.



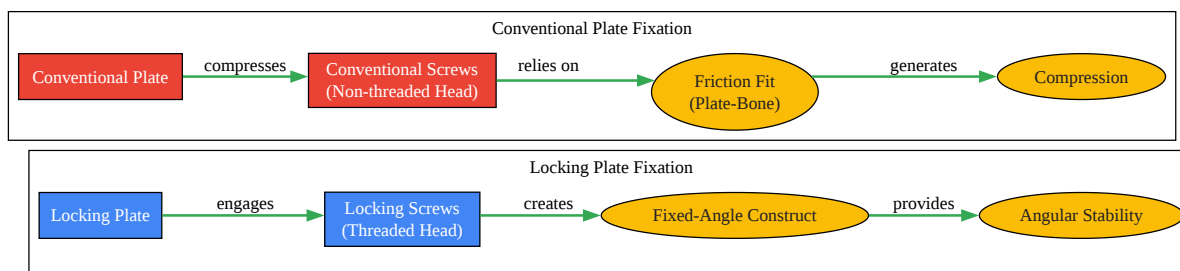

[Click to download full resolution via product page](#)

Caption: Biomechanical principles of locking vs. conventional plate fixation.

Conclusion

Locking plates offer a stable fixation method for comminuted fibula fractures, particularly in the presence of osteoporosis or complex fracture patterns. While biomechanical studies have shown mixed results when compared to conventional plating in specific scenarios, the principle of angular stability remains a key advantage in maintaining fracture reduction in compromised bone.[1][3][13] Clinical outcomes are generally favorable, with high union rates reported.[6][9] However, clinicians should be aware of the potential for increased wound complications and higher implant costs associated with locking plates.[5][7][8] The choice of implant should be tailored to the individual patient's fracture pattern, bone quality, and overall clinical picture. Further high-quality randomized controlled trials are needed to definitively establish the superiority of locking plates over conventional methods in the treatment of comminuted fibula fractures.

Need Custom Synthesis?

BenchChem offers custom synthesis for rare earth carbides and specific isotopic labeling.

Email: info@benchchem.com or [Request Quote Online](#).

References

- 1. Locked plate fixation of the comminuted distal fibula: a biomechanical study - PMC [pmc.ncbi.nlm.nih.gov]
- 2. Locking plates for distal fibula fractures in young and elderly patients: A retrospective study - PMC [pmc.ncbi.nlm.nih.gov]
- 3. researchgate.net [researchgate.net]
- 4. ijbamr.com [ijbamr.com]
- 5. Increased rates of wound complications with locking plates in distal fibular fractures - PubMed [pubmed.ncbi.nlm.nih.gov]
- 6. A comparison of bone union and complication rates between locking and non-locking plates in distal fibular fracture: Retrospective study of 106 cases - PubMed [pubmed.ncbi.nlm.nih.gov]
- 7. physiciansweekly.com [physiciansweekly.com]
- 8. scispace.com [scispace.com]
- 9. Fibular Plate Fixation and Correlated Short-term Complications - PubMed [pubmed.ncbi.nlm.nih.gov]
- 10. Locked plate fixation of the comminuted distal fibula: a biomechanical study - PubMed [pubmed.ncbi.nlm.nih.gov]
- 11. A Biomechanical Comparison of Locking Versus Conventional Plate Fixation for Distal Fibula Fractures in Trimalleolar Ankle Injuries - PubMed [pubmed.ncbi.nlm.nih.gov]
- 12. A Biomechanical Comparison of Locking Versus Conventional Plate Fixation for Distal Fibula Fractures in Trimalleolar Ankle Injuries. | Semantic Scholar [semanticscholar.org]
- 13. Use of locking fibular plates versus non-locking dual plate fixation: A biomechanical study - PMC [pmc.ncbi.nlm.nih.gov]
- 14. Is early full weight bearing safe following locking plate ORIF of distal fibula fractures? - PMC [pmc.ncbi.nlm.nih.gov]
- 15. Fibula, multifragmentary fracture: lateral bridging plate [surgeryreference.aofoundation.org]
- 16. maxxhealthinc.com [maxxhealthinc.com]
- 17. iris.univr.it [iris.univr.it]
- To cite this document: BenchChem. [Application Notes and Protocols for Locking Plates in Comminuted Fibula Fractures]. BenchChem, [2025]. [Online PDF]. Available at:

[<https://www.benchchem.com/product/b1681082#application-of-locking-plates-in-comminuted-fibula-fractures>]

Disclaimer & Data Validity:

The information provided in this document is for Research Use Only (RUO) and is strictly not intended for diagnostic or therapeutic procedures. While BenchChem strives to provide accurate protocols, we make no warranties, express or implied, regarding the fitness of this product for every specific experimental setup.

Technical Support: The protocols provided are for reference purposes. Unsure if this reagent suits your experiment? [[Contact our Ph.D. Support Team for a compatibility check](#)]

Need Industrial/Bulk Grade? [Request Custom Synthesis Quote](#)

BenchChem

Our mission is to be the trusted global source of essential and advanced chemicals, empowering scientists and researchers to drive progress in science and industry.

Contact

Address: 3281 E Guasti Rd
Ontario, CA 91761, United States
Phone: (601) 213-4426
Email: info@benchchem.com