

# Application Notes and Protocols for In Vivo Imaging of Pyomyositis Progression

**Author:** BenchChem Technical Support Team. **Date:** December 2025

## Compound of Interest

Compound Name: *Piomy*

Cat. No.: *B1172056*

[Get Quote](#)

Audience: Researchers, scientists, and drug development professionals.

## Introduction

Pyomyositis, a primary bacterial infection of skeletal muscle, presents a significant clinical challenge. Effective preclinical and clinical research relies on accurate and non-invasive methods to monitor disease progression and therapeutic response. This document provides detailed application notes and protocols for key in vivo imaging techniques used to track the progression of pyomyositis, focusing on preclinical models.

## Bioluminescence Imaging (BLI) for Preclinical Tracking of Bacterial Burden

Bioluminescence imaging is a highly sensitive technique for real-time, non-invasive monitoring of bacterial burden in living animals. This method utilizes bacteria genetically engineered to express a luciferase enzyme, which produces light in the presence of a substrate.

### Application Note:

BLI is particularly advantageous for longitudinal studies in small animal models, as it allows for the quantitative assessment of infection progression and the efficacy of antimicrobial agents without the need to sacrifice animals at each time point. The intensity of the bioluminescent signal correlates with the number of viable bacteria.<sup>[1][2]</sup>

## Experimental Protocol: Murine Thigh Infection Model

### 1. Preparation of Bioluminescent Bacteria:

- Culture a bioluminescent strain of *Staphylococcus aureus* (e.g., Xen29 or USA300 LAC::lux) in tryptic soy broth (TSB) to mid-logarithmic phase.
- Harvest the bacteria by centrifugation, wash with sterile phosphate-buffered saline (PBS), and resuspend in PBS to the desired concentration (e.g.,  $2.4 \times 10^8$  CFU/50  $\mu$ L).[\[3\]](#)

### 2. Animal Model and Infection:

- Use immunocompetent or immunocompromised mice (e.g., BALB/c) as required by the study design.
- Anesthetize the mouse using isoflurane.
- Inject the bacterial suspension directly into the thigh muscle (e.g., quadriceps).

### 3. In Vivo Bioluminescence Imaging:

- At designated time points post-infection, anesthetize the mice.
- Administer the luciferase substrate (e.g., D-luciferin) via intraperitoneal injection.
- Place the mouse in a light-tight imaging chamber of an in vivo imaging system (e.g., IVIS Spectrum).
- Acquire bioluminescent images. The signal intensity is typically quantified as total flux (photons/second) or average radiance (photons/second/cm<sup>2</sup>/steradian) within a region of interest (ROI) drawn around the infected area.[\[3\]](#)

### 4. Data Analysis:

- Quantify the bioluminescent signal from the ROI at each time point.
- Correlate the signal intensity with bacterial load (CFU) by performing parallel studies where muscle tissue is harvested, homogenized, and plated for bacterial enumeration at different

stages of infection.[2]

## Quantitative Data Presentation

Time Post-Infection	Mean Bioluminescence (photons/s)	Corresponding Bacterial Load (CFU/g tissue)
Day 0 (1-5 min)	High initial signal	$2.4 \times 10^8$
Day 1	Decreased signal	Variable
Day 3	Increasing signal	$\sim 2.29 \times 10^6$
Day 5	Peak signal	$\sim 2.7 \times 10^5$
Day 7	Stable or decreasing signal	$\sim 2.97 \times 10^4$

Note: The specific values can vary depending on the bacterial strain, inoculum size, and mouse strain. The trend of an initial dip followed by a rise and peak in bioluminescence is a common observation.[2][3]

[4]

## Experimental Workflow



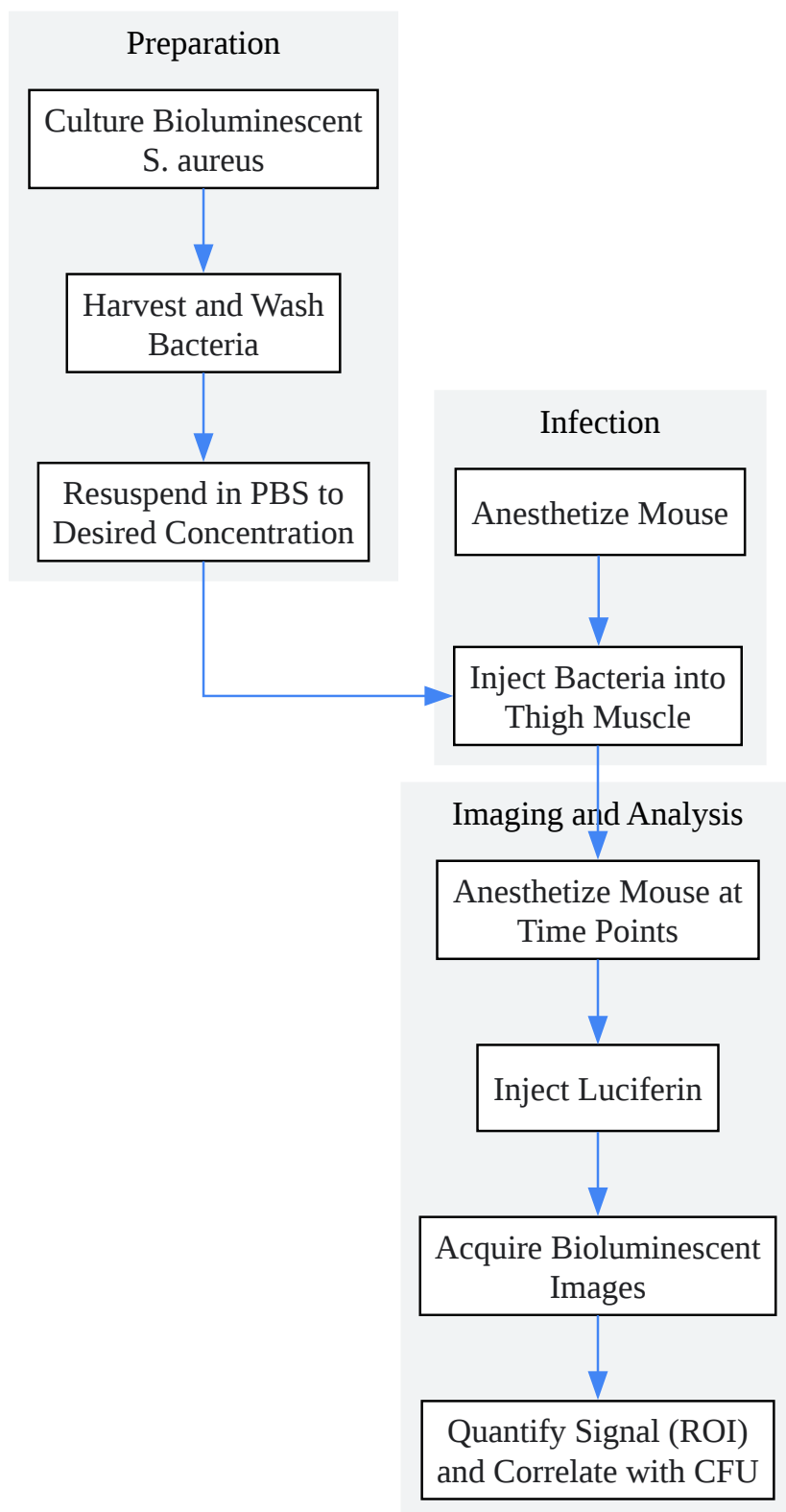

[Click to download full resolution via product page](#)

Bioluminescence Imaging Workflow for Pyomyositis Mouse Model.

# Magnetic Resonance Imaging (MRI) for Anatomical and Functional Assessment

MRI is the gold standard for imaging soft tissue infections in clinical settings and provides excellent anatomical detail in preclinical models.[5][6] It can differentiate between cellulitis, phlegmon, and abscess formation and assess the extent of muscle involvement.

## Application Note:

MRI is highly sensitive for detecting muscle edema, which is an early sign of inflammation in pyomyositis.[7] T2-weighted sequences are particularly useful for visualizing fluid accumulation and inflammation, while contrast-enhanced T1-weighted sequences can delineate abscess cavities.[5][6] Quantitative MRI techniques can provide objective measures of disease progression.

## Experimental Protocol: Murine Pyomyositis Model

### 1. Animal Preparation:

- Anesthetize the mouse and maintain anesthesia throughout the imaging session.
- Monitor the animal's vital signs (respiration, temperature).

### 2. MRI Acquisition:

- Position the mouse in a small animal MRI scanner with the affected limb centered in the coil.
- T2-weighted imaging (e.g., Turbo Spin Echo): To detect muscle edema and fluid collections. Look for hyperintense signals within the muscle.[7]
- T1-weighted imaging (e.g., Spin Echo): Provides anatomical reference. Inflamed muscle may appear isointense to slightly hyperintense.[5]
- Contrast-enhanced T1-weighted imaging: Following the administration of a gadolinium-based contrast agent, this sequence is used to identify abscesses, which typically show rim enhancement.[5]

- Diffusion-Weighted Imaging (DWI): Can help differentiate abscesses from other fluid collections.

### 3. Data Analysis:

- Qualitatively assess the images for the presence and extent of muscle edema, fluid collections, and abscess formation.
- Quantitatively measure the volume of the affected muscle and any abscesses by manually or semi-automatically segmenting the regions of interest on sequential image slices.
- Measure the signal intensity changes in the affected muscle over time.

## Quantitative Data Presentation

MRI Parameter	Early Stage (Phlegmon)	Late Stage (Abscess)
T2-weighted Signal	Diffuse hyperintensity (edema)	High hyperintensity in the core of the abscess
T1-weighted Signal	Isointense to slightly hyperintense	Hypointense in the abscess core
Contrast Enhancement	Diffuse enhancement	Peripheral rim enhancement
Muscle Volume	Increased	May be further increased due to abscess
Abscess Volume	Not applicable	Measurable volume

## High-Frequency Ultrasound for Real-Time Monitoring

Ultrasound is a readily available, non-invasive, and cost-effective imaging modality that can be used for the diagnosis and monitoring of pyomyositis.[8]

### Application Note:

High-frequency ultrasound is particularly useful for visualizing superficial muscle groups. It can detect changes in muscle echotexture, the presence of fluid collections, and abscess

formation.[8] Doppler imaging can be used to assess vascularity in the inflamed tissues.

## Experimental Protocol: Murine Pyomyositis Model

### 1. Animal Preparation:

- Anesthetize the mouse.
- Remove fur from the area of interest to ensure good probe contact.
- Apply a layer of ultrasound gel.

### 2. Ultrasound Imaging:

- Use a high-frequency linear array transducer.
- Obtain longitudinal and transverse images of the affected muscle.
- Assess the muscle for changes in echogenicity (typically becomes hypoechoic in the early stages), loss of normal fibrillar architecture, and the presence of anechoic or hypoechoic fluid collections.[8][9]
- Use color or power Doppler to evaluate for hyperemia in the surrounding tissues.

### 3. Data Analysis:

- Qualitatively describe the sonographic findings.
- Quantitatively measure the dimensions (length, width, depth) of any abscesses.
- Monitor changes in these measurements over time to assess disease progression or response to therapy.

## Quantitative Data Presentation

Ultrasound Finding	Early Stage	Late Stage (Abscess)
Muscle Echogenicity	Hypoechoic	Heterogeneous, with an anechoic/hypoechoic core
Muscle Architecture	Loss of normal striated appearance	Disrupted
Fluid Collection	May be absent or present as small pockets	Well-defined anechoic/hypoechoic collection
Doppler Signal	Increased peripheral vascularity	Hyperemia in the abscess wall
Abscess Dimensions (mm)	Not applicable	Measurable dimensions
Note: Serial measurements of abscess dimensions can provide a quantitative measure of treatment response.[9]		

## Signaling Pathways in Pyomyositis

The pathogenesis of pyomyositis, most commonly caused by *Staphylococcus aureus*, involves a complex interplay of bacterial virulence factors and the host immune response.[10][11] Understanding these signaling pathways is crucial for identifying novel therapeutic targets.

### Key Signaling Events:

- S. aureus recognition:** Pattern recognition receptors (PRRs) on host immune cells, such as Toll-like receptors (TLRs), recognize pathogen-associated molecular patterns (PAMPs) on *S. aureus*.
- Immune cell activation:** This recognition triggers downstream signaling cascades, leading to the activation of transcription factors like NF- $\kappa$ B.
- Pro-inflammatory cytokine production:** Activated immune cells release pro-inflammatory cytokines (e.g., TNF- $\alpha$ , IL-1 $\beta$ , IL-6) and chemokines.



- Neutrophil recruitment: Chemokines attract neutrophils to the site of infection, which attempt to clear the bacteria through phagocytosis and the release of antimicrobial peptides.
- Abscess formation: If the initial immune response fails to clear the infection, a fibrous capsule forms around the infected area, leading to the formation of an abscess.



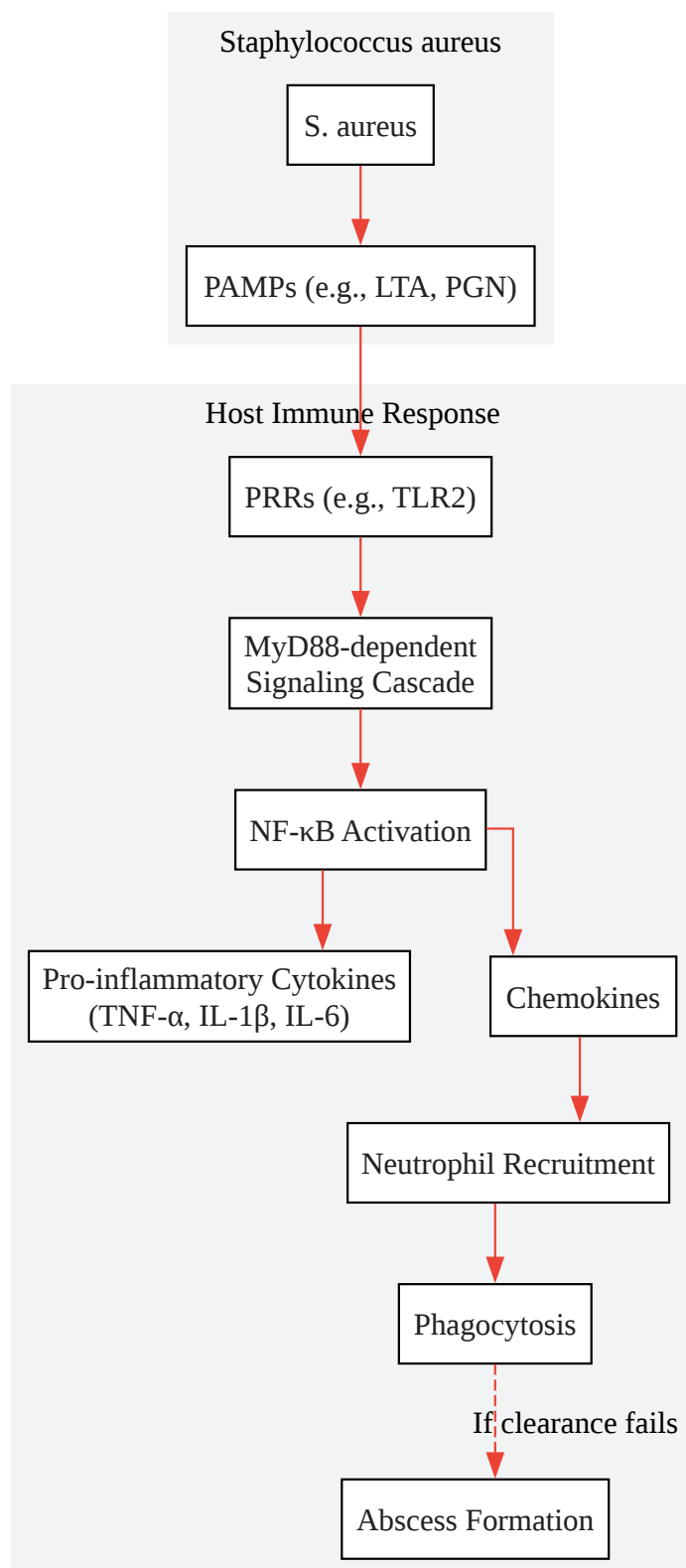

[Click to download full resolution via product page](#)

Signaling Pathway in *S. aureus*-induced Pyomyositis.

**Need Custom Synthesis?**

BenchChem offers custom synthesis for rare earth carbides and specific isotopic labeling.

Email: [info@benchchem.com](mailto:info@benchchem.com) or [Request Quote Online](#).

## References

- 1. Real-Time Monitoring of Bacterial Infection In Vivo: Development of Bioluminescent Staphylococcal Foreign-Body and Deep-Thigh-Wound Mouse Infection Models - PMC [pmc.ncbi.nlm.nih.gov]
- 2. In Vivo Bioluminescence Imaging To Evaluate Systemic and Topical Antibiotics against Community-Acquired Methicillin-Resistant Staphylococcus aureus-Infected Skin Wounds in Mice - PMC [pmc.ncbi.nlm.nih.gov]
- 3. researchgate.net [researchgate.net]
- 4. Bioluminescence and <sup>19</sup>F Magnetic Resonance Imaging Visualize the Efficacy of Lysostaphin Alone and in Combination with Oxacillin against Staphylococcus aureus in Murine Thigh and Catheter-Associated Infection Models - PMC [pmc.ncbi.nlm.nih.gov]
- 5. MRI nomenclature for musculoskeletal infection - PMC [pmc.ncbi.nlm.nih.gov]
- 6. Magnetic resonance imaging of musculoskeletal infections - PMC [pmc.ncbi.nlm.nih.gov]
- 7. radiopaedia.org [radiopaedia.org]
- 8. pocusjournal.com [pocusjournal.com]
- 9. sdms.org [sdms.org]
- 10. Pyomyositis and Infectious Myositis: A Comprehensive, Single-Center Retrospective Study - PMC [pmc.ncbi.nlm.nih.gov]
- 11. Molecular Pathogenesis of Staphylococcus aureus Infection - PMC [pmc.ncbi.nlm.nih.gov]
- To cite this document: BenchChem. [Application Notes and Protocols for In Vivo Imaging of Pyomyositis Progression]. BenchChem, [2025]. [Online PDF]. Available at: [https://www.benchchem.com/product/b1172056#in-vivo-imaging-techniques-for-tracking-pyomyositis-progression]

---

**Disclaimer & Data Validity:**

The information provided in this document is for Research Use Only (RUO) and is strictly not intended for diagnostic or therapeutic procedures. While BenchChem strives to provide accurate protocols, we make no warranties, express or implied, regarding the fitness of this product for every specific experimental setup.

**Technical Support:** The protocols provided are for reference purposes. Unsure if this reagent suits your experiment? [[Contact our Ph.D. Support Team for a compatibility check](#)]

**Need Industrial/Bulk Grade?** [Request Custom Synthesis Quote](#)

## BenchChem

Our mission is to be the trusted global source of essential and advanced chemicals, empowering scientists and researchers to drive progress in science and industry.

### Contact

Address: 3281 E Guasti Rd  
Ontario, CA 91761, United States  
Phone: (601) 213-4426  
Email: [info@benchchem.com](mailto:info@benchchem.com)