

Application Notes and Protocols for Adosterol Imaging in Bilateral Adrenal Hyperplasia

Author: BenchChem Technical Support Team. **Date:** December 2025

Compound of Interest

Compound Name: *Adosterol*

Cat. No.: *B1220196*

[Get Quote](#)

For Researchers, Scientists, and Drug Development Professionals

These application notes provide a comprehensive overview and detailed protocols for the use of **Adosterol** (NP-59, 131I-6 β -iodomethyl-19-norcholesterol) imaging in the evaluation of bilateral adrenal hyperplasia. **Adosterol** scintigraphy is a functional imaging technique that assesses adrenocortical activity, aiding in the differential diagnosis and management of this condition.

Introduction and Principles

Adosterol, a radiolabeled analog of cholesterol, is actively taken up by adrenocortical tissue via low-density lipoprotein (LDL) receptors.[1] Its accumulation is dependent on both ACTH and angiotensin II.[2] In bilateral adrenal hyperplasia, there is typically diffuse or nodular enlargement and hyperfunction of both adrenal glands, leading to characteristic patterns of **adosterol** uptake. This imaging modality is crucial for differentiating bilateral hyperplasia from unilateral aldosterone-producing adenomas (APAs), a distinction that fundamentally alters clinical management.[3] While APAs are often treated surgically, bilateral adrenal hyperplasia is typically managed medically.[3]

Key Applications

- **Differential Diagnosis:** Distinguishing bilateral adrenal hyperplasia from unilateral adrenal adenomas.[3]

- **Functional Characterization:** Assessing the functional status of adrenal nodules identified on anatomical imaging (CT or MRI).
- **Lateralization of Aldosterone Production:** Identifying the source of excess aldosterone secretion, particularly when adrenal venous sampling (AVS) is inconclusive or unavailable.[\[4\]](#)
- **Evaluation of Cushing's Syndrome:** While less common for this indication, it can be used to assess bilateral adrenal disease in the context of hypercortisolism.[\[2\]](#)

Quantitative Data Summary

The following tables summarize key quantitative data from studies utilizing **Adosterol** (NP-59) scintigraphy for the evaluation of adrenal pathologies.

Table 1: Diagnostic Performance of NP-59 Scintigraphy for Aldosterone-Producing Adenoma (APA) Detection

Parameter	Value	Reference
Sensitivity	83.3% - 85.0%	[1]
Specificity	44.4% - 60.0%	[1]
Positive Predictive Value	89.5% - 92.3%	[1]
Area Under the Curve (AUC) for PA Subtyping	0.812	[5]
AUC with combined CT/MRI	0.869	[5]

Table 2: Semiquantitative Parameters in NP-59 Scintigraphy for Predicting KCNJ5 Mutation Status in Primary Aldosteronism

Parameter	KCNJ5 Mutated	Wild-Type	p-value	Reference
Adrenal to Liver Ratio (ALR)	2.815 (median)	2.005 (median)	0.0031	[4]
Lesion to Contralateral Ratio (CON)	1.69 (median)	1.315 (median)	0.0833	[4]
ALR Cutoff for Prediction	> 2.10	-	-	[4]
CON Cutoff for Prediction	> 1.95	-	-	[4]

Experimental Protocols

Patient Preparation

- Medication Review: Discontinue medications that may interfere with the renin-angiotensin-aldosterone system for at least 3 weeks prior to the study. This includes glucocorticoids, diuretics (especially spironolactone), β -blockers, and calcium channel blockers.[6]
- Thyroid Blockade: To prevent uptake of free ^{131}I by the thyroid gland, administer a saturated solution of potassium iodide (SSKI) or Lugol's solution.[1] A typical regimen is 1 mL of diluted Lugol's solution daily, starting 3 days before the tracer injection and continuing for 5 days after.[6]
- Bowel Preparation: Administer mild laxatives the night before imaging to reduce intestinal background activity that may obscure the adrenal glands.[6]

Dexamethasone Suppression Protocol

Dexamethasone suppression is employed to enhance the functional differences between the zona glomerulosa (primarily angiotensin II dependent) and the zona fasciculata/reticularis (ACTH dependent). This suppression of ACTH-dependent uptake in normal adrenal tissue improves the visualization of aldosterone-producing lesions.

- Dosage: Administer 8 mg of oral dexamethasone daily, given in divided doses (e.g., 2 mg every 6 hours).[6]
- Duration: Begin the dexamethasone suppression 3 days prior to the injection of **Adosterol** (NP-59) and continue for the duration of the imaging period (typically 5 days post-injection). [6]

Adosterol (NP-59) Administration and Imaging

- Radiotracer: ^{131}I -6 β -iodomethyl-19-norcholesterol (**Adosterol**, NP-59).
- Dose: A slow intravenous injection of 37 MBq (1 mCi) of NP-59.[6]
- Imaging Schedule:
 - Initial Imaging: Planar anterior and posterior images of the abdomen are acquired 3 to 5 days after the tracer injection.[1][6]
 - Delayed Imaging: Additional imaging may be performed around day 7.[1]
 - SPECT/CT: Single-photon emission computed tomography with co-registered computed tomography (SPECT/CT) is highly recommended to improve localization and diagnostic accuracy.[1] SPECT/CT can be performed at the time of planar imaging.
- Image Interpretation:
 - Bilateral Adrenal Hyperplasia: Typically demonstrates early (before day 5) and symmetric bilateral uptake of the radiotracer.[3] Asymmetric bilateral uptake can also be observed.[5]
 - Unilateral Adenoma: Shows early unilateral uptake in the adenoma with suppression of the contralateral adrenal gland.
 - Normal Glands (with dexamethasone suppression): No significant adrenal uptake is visualized before day 5.[5]

Signaling Pathways and Workflows

Signaling Pathway in Bilateral Adrenal Hyperplasia

Bilateral adrenal hyperplasia is often associated with dysregulation of the cyclic AMP (cAMP)/Protein Kinase A (PKA) signaling pathway.[2] This can be due to various genetic alterations, leading to constitutive activation of the pathway and subsequent cellular proliferation and steroidogenesis.

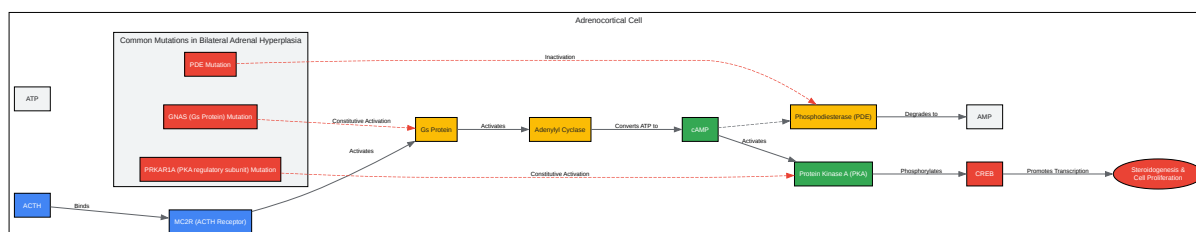

[Click to download full resolution via product page](#)

Caption: cAMP/PKA signaling pathway in bilateral adrenal hyperplasia.

Experimental Workflow for Adosterol Imaging

The following diagram outlines the typical workflow for a patient undergoing **Adosterol** imaging for suspected bilateral adrenal hyperplasia.



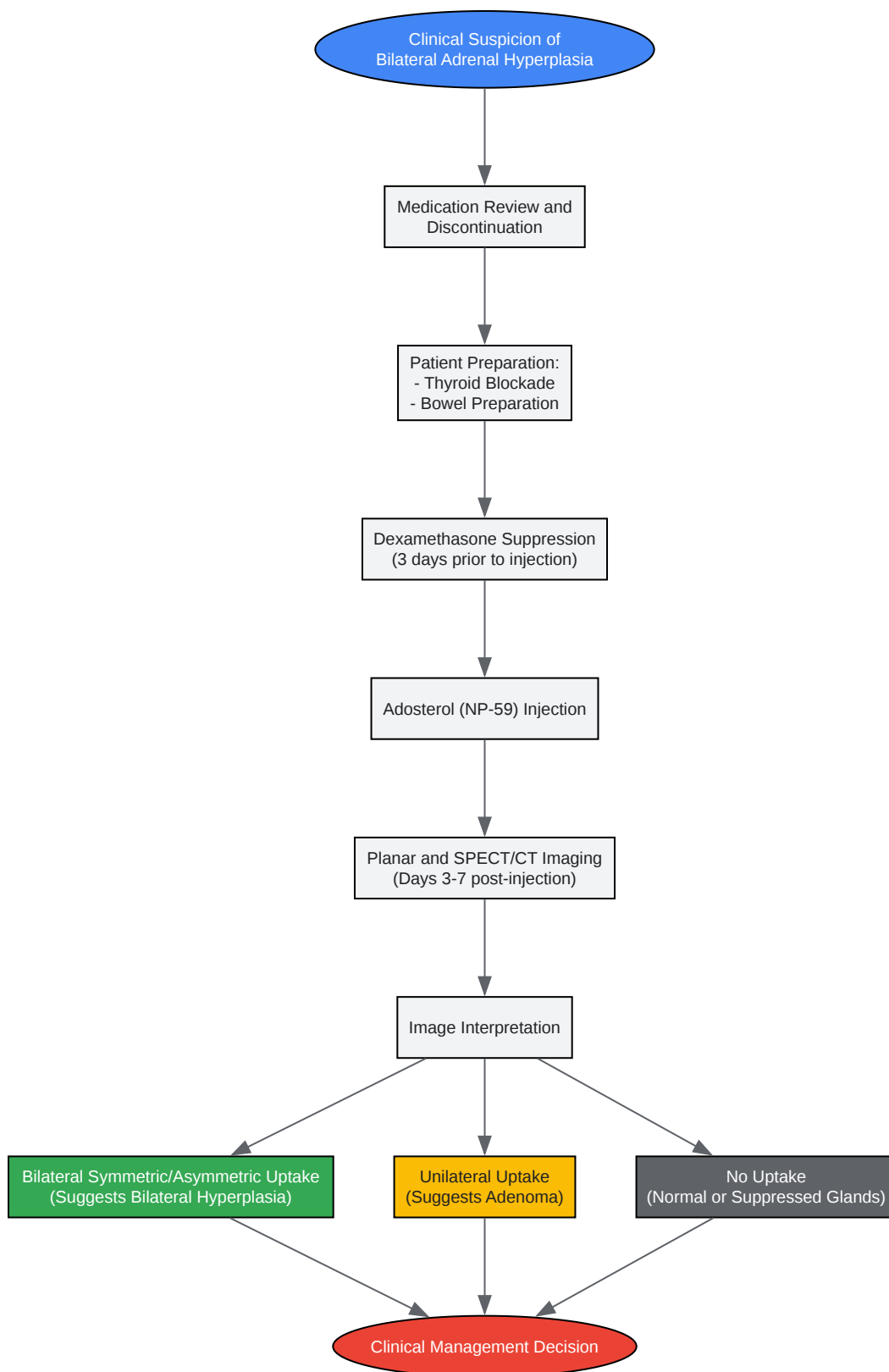

[Click to download full resolution via product page](#)

Caption: Experimental workflow for **Adosterol** (NP-59) imaging.

Logical Relationship in Diagnosis

This diagram illustrates the logical flow in differentiating adrenal pathologies using **Adosterol** imaging.

Caption: Diagnostic logic of **Adosterol** imaging in adrenal hyperplasia.

Need Custom Synthesis?

BenchChem offers custom synthesis for rare earth carbides and specific isotopic labeling.

Email: info@benchchem.com or [Request Quote Online](#).

References

- 1. researchgate.net [researchgate.net]
- 2. Bilateral Adrenal Hyperplasia: Pathogenesis and Treatment - PMC [pmc.ncbi.nlm.nih.gov]
- 3. hkjr.org [hkjr.org]
- 4. NP-59 Adrenal Scintigraphy as an Imaging Biomarker to Predict KCNJ5 Mutation in Primary Aldosteronism Patients - PMC [pmc.ncbi.nlm.nih.gov]
- 5. mdpi.com [mdpi.com]
- 6. jnm.snmjournals.org [jnm.snmjournals.org]
- To cite this document: BenchChem. [Application Notes and Protocols for Adosterol Imaging in Bilateral Adrenal Hyperplasia]. BenchChem, [2025]. [Online PDF]. Available at: [https://www.benchchem.com/product/b1220196#adosterol-imaging-for-bilateral-adrenal-hyperplasia]

Disclaimer & Data Validity:

The information provided in this document is for Research Use Only (RUO) and is strictly not intended for diagnostic or therapeutic procedures. While BenchChem strives to provide accurate protocols, we make no warranties, express or implied, regarding the fitness of this product for every specific experimental setup.

Technical Support: The protocols provided are for reference purposes. Unsure if this reagent suits your experiment? [[Contact our Ph.D. Support Team for a compatibility check](#)]

Need Industrial/Bulk Grade? [Request Custom Synthesis Quote](#)

BenchChem

Our mission is to be the trusted global source of essential and advanced chemicals, empowering scientists and researchers to drive progress in science and industry.

Contact

Address: 3281 E Guasti Rd
Ontario, CA 91761, United States
Phone: (601) 213-4426
Email: info@benchchem.com