

# A Head-to-Head Comparison: Trofolastat vs. MRI in Tumor Localization

**Author:** BenchChem Technical Support Team. **Date:** December 2025

## Compound of Interest

Compound Name: Trofolastat

Cat. No.: B15192661

[Get Quote](#)

For researchers, scientists, and drug development professionals, the precise localization of tumors is paramount for accurate diagnosis, staging, and effective treatment planning. This guide provides an objective comparison of two prominent imaging modalities: **Trofolastat**, a novel radiopharmaceutical for Single Photon Emission Computed Tomography (SPECT), and Magnetic Resonance Imaging (MRI), a widely established standard in clinical practice. We will delve into their performance, supported by experimental data, and provide detailed methodologies for the key experiments cited.

## At a Glance: Trofolastat vs. MRI

Feature	Trofolastat (with 99mTc-SPECT/CT)	Multiparametric MRI (mpMRI)
Imaging Principle	Targets Prostate-Specific Membrane Antigen (PSMA) on cancer cells, emitting gamma rays for detection.	Uses magnetic fields and radio waves to generate detailed anatomical and functional images of soft tissues.
Primary Application	Detection of primary and metastatic prostate cancer.	Detection, localization, and staging of various soft tissue tumors, including prostate cancer.
Sensitivity	High, particularly for PSMA-positive lesions.	Variable, generally good for clinically significant prostate cancer.
Specificity	Generally high, but can be limited by PSMA expression in some benign tissues.	High, especially with standardized reporting systems like PI-RADS.
Resolution	Lower spatial resolution compared to MRI.	High spatial resolution, providing detailed anatomical information.
Functional Info	Provides information on PSMA expression, a biomarker for prostate cancer.	Provides functional information on tissue cellularity (Diffusion-Weighted Imaging) and vascularity (Dynamic Contrast-Enhanced Imaging).
Ionizing Radiation	Yes (from Technetium-99m)	No
Contrast Agent	Radiopharmaceutical (Trofolastat labeled with 99mTc)	Gadolinium-based contrast agents (often used in DCE-MRI)

## Performance Data: A Quantitative Comparison

The following table summarizes the diagnostic performance of **Trofolastat** (represented by 99mTc-PSMA SPECT/CT) and multiparametric MRI (mpMRI) in the detection of primary prostate cancer, based on a prospective study.

Parameter	99mTc-PSMA SPECT/CT	Multiparametric MRI (mpMRI)
Sensitivity	97.7% (43/44)[1][2]	90.9% (40/44)[1][2]
Specificity	75.0% (9/12)[1][2]	75.0% (9/12)[1][2]
Area Under the Curve (AUC)	97.4%[1]	95.1%[1]

Data from a prospective study involving 56 men with suspected prostate cancer.[1][2]

## Signaling Pathways and Experimental Workflows

To visualize the underlying mechanisms and procedural steps of each imaging modality, the following diagrams are provided.



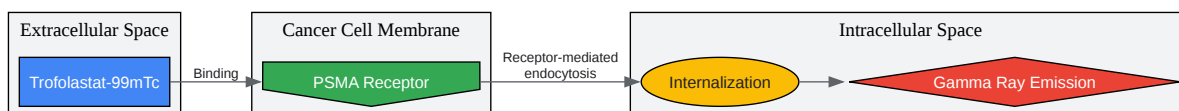

[Click to download full resolution via product page](#)

### Trofolastat Mechanism of Action



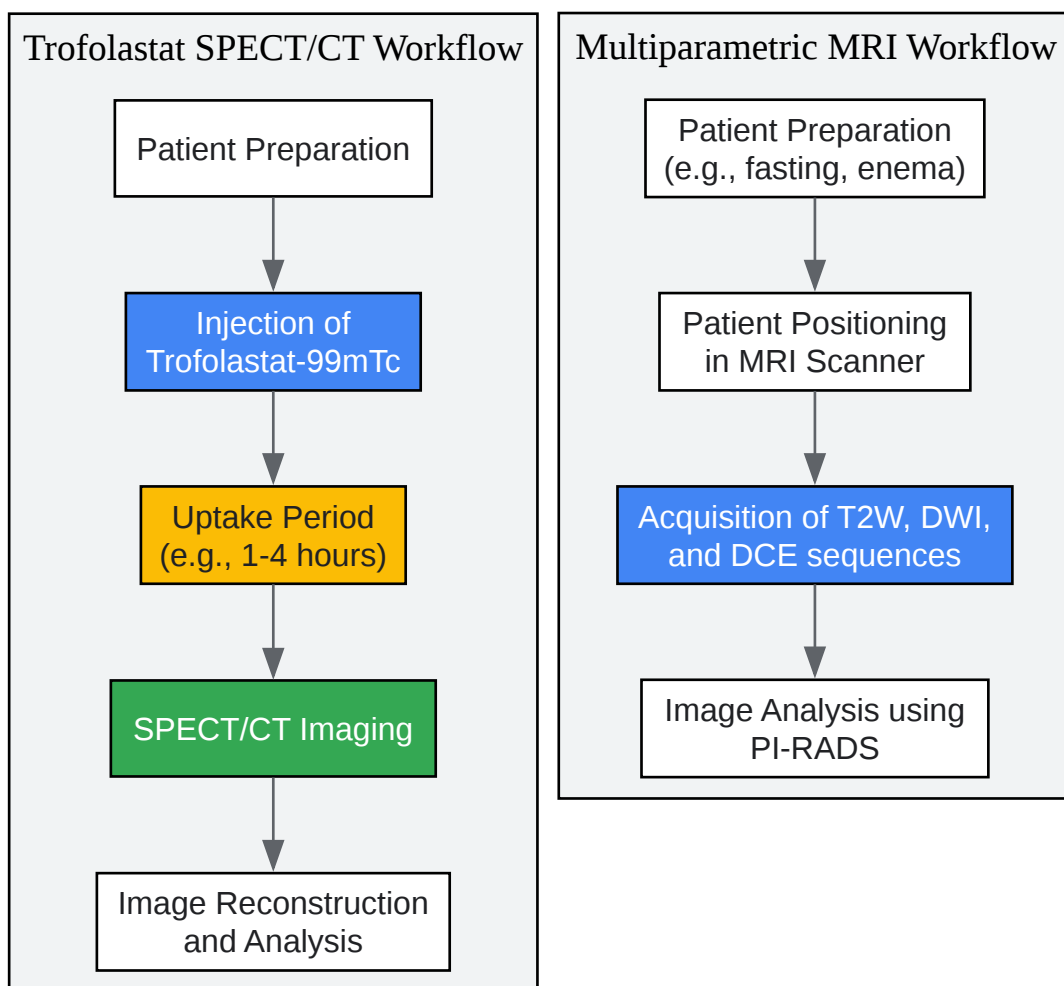

[Click to download full resolution via product page](#)

### Comparative Experimental Workflows

## Experimental Protocols

### Trofolastat (99mTc-PSMA) SPECT/CT Imaging Protocol

This protocol is a representative example based on clinical trial methodologies for 99mTc-PSMA SPECT/CT imaging.

- **Patient Preparation:** Patients are typically well-hydrated. No specific dietary restrictions are usually required.
- **Radiopharmaceutical Administration:** A sterile, single-use dose of 99mTc-**Trofolastat** (or a similar 99mTc-PSMA agent) is administered intravenously. The typical injected activity

ranges from 555 to 740 MBq.[3]

- Uptake Period: Following injection, there is a waiting period to allow for the radiotracer to distribute throughout the body and accumulate in PSMA-expressing tissues. Imaging is typically performed 1 to 4 hours post-injection.
- Image Acquisition:
  - SPECT: Patients are positioned supine on the imaging table. SPECT data is acquired using a dual-head gamma camera equipped with low-energy, high-resolution collimators. The acquisition is typically performed over 360 degrees, with a specified number of projections (e.g., 60-120) and time per projection (e.g., 15-30 seconds).
  - CT: A low-dose CT scan is performed immediately after the SPECT acquisition for attenuation correction and anatomical localization.
- Image Reconstruction and Analysis:
  - SPECT data is reconstructed using an iterative algorithm (e.g., OSEM).
  - The reconstructed SPECT images are fused with the CT images.
  - Tumor uptake is assessed visually and semi-quantitatively, often using the maximum standardized uptake value (SUVmax).

## Multiparametric MRI (mpMRI) of the Prostate Protocol

This protocol is based on the Prostate Imaging Reporting and Data System (PI-RADS) v2.1 guidelines.[4]

- Patient Preparation: Patients may be asked to have an empty rectum to minimize artifacts. An enema may be administered prior to the scan. Spasmolytic agents may be used to reduce bowel peristalsis.
- Equipment: A 1.5T or 3T MRI scanner is used. A 3T magnet is preferred for higher signal-to-noise ratio. An endorectal coil may be used, particularly with 1.5T scanners, to improve image quality.[5][6][7]

- Image Acquisition: A combination of the following sequences is acquired:
  - T2-Weighted Imaging (T2WI): Provides high-resolution anatomical images of the prostate gland and surrounding structures. Acquired in axial, sagittal, and coronal planes.
  - Diffusion-Weighted Imaging (DWI): Measures the random motion of water molecules. In cancerous tissue, water diffusion is restricted, which appears as a bright signal on high b-value images and a dark signal on the apparent diffusion coefficient (ADC) map.[7]
  - Dynamic Contrast-Enhanced (DCE) Imaging: Involves the rapid injection of a gadolinium-based contrast agent followed by fast, repeated T1-weighted imaging. It provides information about tissue vascularity and permeability.
- Image Interpretation and Reporting:
  - Images are analyzed by a radiologist.
  - Suspicious findings are scored on a 5-point scale according to the PI-RADS v2.1 criteria, which helps to standardize the assessment of the likelihood of clinically significant prostate cancer.[4]

## Discussion and Conclusion

Both **Trofolastat** SPECT/CT and multiparametric MRI are powerful tools for tumor localization, each with its own set of strengths and limitations.

**Trofolastat** SPECT/CT offers high sensitivity for detecting PSMA-positive prostate cancer lesions.[1][2] Its utility lies in its ability to provide molecular information about the tumor, which can be crucial for targeted therapies. The recent approval of **Trofolastat** by the UK's MHRA highlights its growing importance in the clinical management of prostate cancer. However, its spatial resolution is lower than that of MRI, and it involves exposure to ionizing radiation.

Multiparametric MRI provides excellent soft tissue contrast and high spatial resolution, allowing for detailed anatomical assessment of the tumor and its relationship with surrounding structures. The functional sequences (DWI and DCE) offer valuable insights into the tumor's microenvironment. The standardized PI-RADS reporting system has significantly improved the consistency and accuracy of mpMRI in prostate cancer diagnosis.[4] The main limitations of

mpMRI include its variable sensitivity for detecting all cancerous lesions and the potential for artifacts.

In conclusion, the choice between **Trofolastat** SPECT/CT and mpMRI for tumor localization will depend on the specific clinical question, the type of cancer, and the available resources. In the context of prostate cancer, these two modalities can be viewed as complementary. While mpMRI excels in the initial detection and local staging of the primary tumor, **Trofolastat** SPECT/CT may be particularly valuable for detecting metastatic disease and for patients with suspected recurrence. Future research will likely focus on the synergistic use of these technologies to further improve the accuracy of tumor localization and guide personalized treatment strategies.

#### Need Custom Synthesis?

BenchChem offers custom synthesis for rare earth carbides and specific isotopic labeling.

Email: [info@benchchem.com](mailto:info@benchchem.com) or [Request Quote Online](#).

## References

- 1. Frontiers | Improving diagnostic efficacy of primary prostate cancer with combined 99mTc-PSMA SPECT/CT and multiparametric-MRI and quantitative parameters [frontiersin.org]
- 2. Improving diagnostic efficacy of primary prostate cancer with combined 99mTc-PSMA SPECT/CT and multiparametric-MRI and quantitative parameters - PubMed [pubmed.ncbi.nlm.nih.gov]
- 3. e-century.us [e-century.us]
- 4. The Radiology Assistant : Prostate Cancer - PI-RADS v2.1 [radiologyassistant.nl]
- 5. Standard Operating Procedure for Multiparametric Magnetic Resonance Imaging in the Diagnosis, Staging and Management of Prostate Cancer - American Urological Association [auanet.org]
- 6. nrgoncology.org [nrgoncology.org]
- 7. auajournals.org [auajournals.org]
- To cite this document: BenchChem. [A Head-to-Head Comparison: Trofolastat vs. MRI in Tumor Localization]. BenchChem, [2025]. [Online PDF]. Available at:

[<https://www.benchchem.com/product/b15192661#head-to-head-comparison-of-trofolostat-and-mri-in-tumor-localization>]

---

**Disclaimer & Data Validity:**

The information provided in this document is for Research Use Only (RUO) and is strictly not intended for diagnostic or therapeutic procedures. While BenchChem strives to provide accurate protocols, we make no warranties, express or implied, regarding the fitness of this product for every specific experimental setup.

**Technical Support:** The protocols provided are for reference purposes. Unsure if this reagent suits your experiment? [[Contact our Ph.D. Support Team for a compatibility check](#)]

**Need Industrial/Bulk Grade?** [Request Custom Synthesis Quote](#)

## BenchChem

Our mission is to be the trusted global source of essential and advanced chemicals, empowering scientists and researchers to drive progress in science and industry.

### Contact

Address: 3281 E Guasti Rd  
Ontario, CA 91761, United States  
Phone: (601) 213-4426  
Email: [info@benchchem.com](mailto:info@benchchem.com)