

A Comparative Histological Analysis of Tissue Responses to Polyurethane Implants

Author: BenchChem Technical Support Team. **Date:** December 2025

Compound of Interest

Compound Name: Urethane

Cat. No.: B1206958

[Get Quote](#)

For researchers, scientists, and drug development professionals, understanding the intricate interactions between biomaterials and host tissues is paramount. This guide provides an objective comparison of the histological response to polyurethane implants versus other common alternatives, supported by experimental data. The focus is on key biocompatibility indicators, including inflammatory response, fibrous capsule formation, and neovascularization.

The implantation of any foreign material, including polyurethane, elicits a well-documented foreign body reaction (FBR). This response is characterized by an initial acute inflammation, followed by a chronic inflammatory phase that can lead to the formation of a fibrous capsule surrounding the implant. The intensity and characteristics of this response are heavily influenced by the implant's surface properties. Polyurethane-coated implants are noted for their unique, porous surface which interacts with the surrounding tissue differently than smooth or textured silicone implants.

Comparative Analysis of Histological Markers

The tissue response to polyurethane implants has been compared to silicone and nanotextured surfaces in various studies. Key histological markers evaluated include the thickness of the fibrous capsule, the nature of the inflammatory infiltrate, and the degree of vascularization.

Histological Marker	Polyurethane Implant	Silicone Implant (Smooth/Textured)	Nanotextured Implant	Key Findings & Citations
Fibrous Capsule Thickness	Generally thicker capsule formation. [1] [2]	Thinner capsule compared to polyurethane. [1] No significant difference between smooth and textured surfaces. [1]	Thinner capsule compared to polyurethane.	Polyurethane implants are associated with a thicker fibrous capsule. [1] [2] The shape of the implant can also influence capsule thickness, with anatomical shapes resulting in thinner capsules than round ones. [1]
Inflammatory Response	Elicits a more intense foreign-body reaction with the presence of giant cells and macrophages that phagocytose polyurethane fragments. [3] [4] [5] This is described as a chronic granulomatous reaction. [6] Over time, a marked reduction in inflammatory	A foreign body reaction is present, but generally less intense compared to polyurethane. [3]	Initially shows a decreased production of inflammatory markers compared to polyurethane. [9] [10] [11]	While polyurethane shows a more pronounced initial foreign body reaction, some studies indicate a decrease in inflammatory markers over longer periods. [9] [10] [11] The inflammatory response to nanotextured surfaces may increase over

	cells within the granuloma has been observed. [7] [8]			time to levels comparable to polyurethane. [9] [10] [11]
Collagen Deposition	Larger collagen area with fibers arranged in a disorganized, multidirectional pattern. [3] [7] [12]	Collagen fibers tend to be more organized and parallel.	Lower collagen content compared to polyurethane. [2]	The unique surface of polyurethane implants leads to a less organized collagen network, which is thought to reduce the incidence of capsular contracture. [12]
Neovascularization	Significantly greater neovascularization and vascular proliferation. [3]	Lower number of vessels compared to polyurethane. [3]	Not directly compared in the provided results.	Increased vascularization around polyurethane implants is a consistent finding. [3]
Synovial Metaplasia	Observed in capsular tissue, with a higher incidence in implants older than 5 years. [13] Significantly more frequent in non-contracted capsules. [7] [8]	Also observed, but to a lesser extent than in older polyurethane implants. [13]	Not directly compared in the provided results.	Synovial metaplasia is a feature of the long-term tissue response to both implant types.
Inflammatory Cytokines (IL-1,	Higher initial levels of	Not directly compared in the	Lower initial production of	The inflammatory cytokine profile

IL-6, TNF- α)	inflammatory markers compared to nanotextured surfaces.[9][10][11]	provided results.	inflammatory markers.[9][10][11]	changes over time, with nanotextured implants showing a delayed increase in these markers.[9][10][11]
-----------------------	--	-------------------	----------------------------------	---

Experimental Protocols

Detailed methodologies are crucial for the accurate interpretation and replication of biocompatibility studies. Below are summaries of common experimental protocols used in the histological analysis of tissue response to implants.

Animal Model and Implantation

- **Animal Model:** Wistar rats are frequently used as the animal model for in vivo biocompatibility studies of implants.[3][9]
- **Implant Placement:** Implants are typically placed in subcutaneous pockets created on the dorsum of the animals.[3]
- **Time Points:** The tissue response is evaluated at various time points post-implantation, such as 28 days, 2 months, 3 months, and 6 months, or at 30, 60, and 90 days to assess both acute and chronic responses.[3][9]

Histological Processing and Staining

- **Tissue Harvesting:** At the designated time points, the animals are euthanized, and the implants along with the surrounding fibrous capsules are carefully excised.
- **Fixation:** The tissue samples are fixed in a 10% formalin solution to preserve the tissue architecture.
- **Processing and Embedding:** The fixed tissues are dehydrated through a series of graded alcohols, cleared with xylene, and embedded in paraffin wax.

- **Sectioning:** Thin sections (typically 4-5 μm) of the paraffin-embedded tissues are cut using a microtome.
- **Staining:**
 - **Hematoxylin and Eosin (H&E):** This standard stain is used to visualize the overall tissue morphology, including the inflammatory cell infiltrate and the structure of the fibrous capsule.[\[1\]](#)[\[3\]](#)
 - **Picrosirius Red:** This stain is used specifically to visualize collagen fibers and assess their density and organization. When viewed under polarized light, it can differentiate between different types of collagen.[\[3\]](#)

Immunohistochemistry

- **Antigen Retrieval:** Tissue sections are pre-treated to unmask the antigenic sites.
- **Blocking:** Non-specific antibody binding is blocked using a suitable blocking serum.
- **Primary Antibody Incubation:** Sections are incubated with primary antibodies specific for markers of interest, such as CD68 for macrophages.[\[9\]](#)
- **Secondary Antibody and Detection:** A labeled secondary antibody that binds to the primary antibody is applied, followed by a chromogenic substrate to visualize the target antigen.

Quantitative Analysis

- **Image Acquisition:** High-resolution images of the stained tissue sections are captured using a light microscope equipped with a digital camera.
- **Image Analysis Software:** Software such as ImageProPlus is used to perform quantitative measurements on the digital images.[\[3\]](#) This can include:
 - Measuring the thickness of the fibrous capsule.
 - Counting the number of specific cell types (e.g., inflammatory cells, giant cells).
 - Quantifying the area of collagen deposition.

- Measuring the number of blood vessels to assess neovascularization.

Visualizing Cellular Interactions and Workflows

Understanding the complex biological processes and experimental procedures is enhanced through visualization.



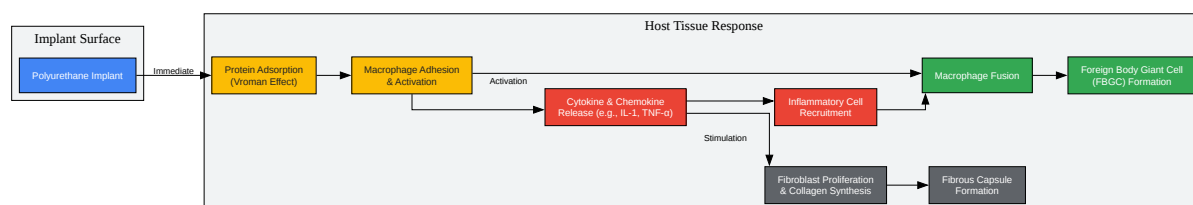

[Click to download full resolution via product page](#)

Signaling pathway of the foreign body reaction to an implant.



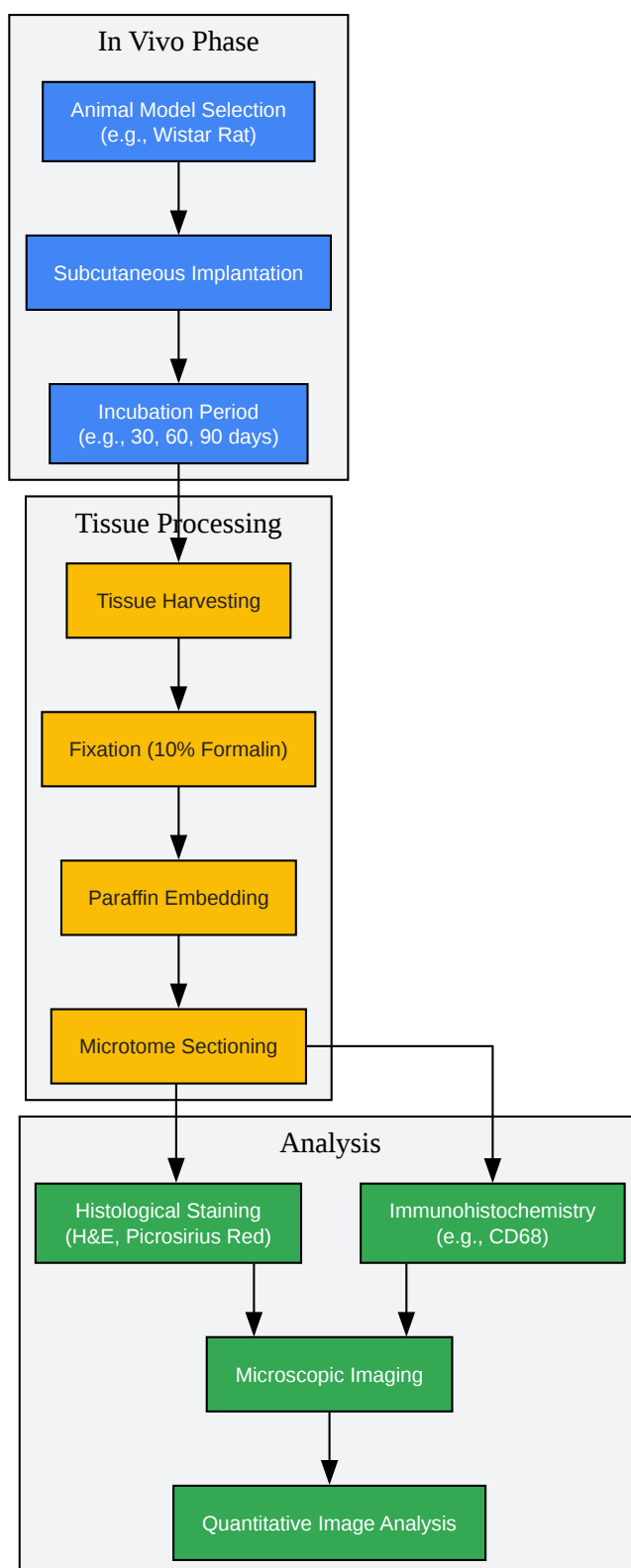

[Click to download full resolution via product page](#)

Experimental workflow for histological analysis of implants.

Need Custom Synthesis?

BenchChem offers custom synthesis for rare earth carbides and specific isotopic labeling.

Email: info@benchchem.com or [Request Quote Online](#).

References

- 1. Biocompatibility of polyurethane-coated breast implants: A histological comparison of implant capsules - PubMed [pubmed.ncbi.nlm.nih.gov]
- 2. researchgate.net [researchgate.net]
- 3. researchgate.net [researchgate.net]
- 4. academic.oup.com [academic.oup.com]
- 5. Tissue reactions to breast implants coated with polyurethane - PubMed [pubmed.ncbi.nlm.nih.gov]
- 6. scielo.br [scielo.br]
- 7. Long-term Insights: Histopathological Assessment of Polyurethane Implant Capsules Over 24 Years - PMC [pmc.ncbi.nlm.nih.gov]
- 8. Long-term Insights: Histopathological Assessment of Polyurethane Implant Capsules Over 24 Years - PubMed [pubmed.ncbi.nlm.nih.gov]
- 9. researchgate.net [researchgate.net]
- 10. 64. The Inflammatory Reaction To Silicone Implants: Polyurethane Foam Vs Nanotextured Surface. An Experimental Study In Rats - PMC [pmc.ncbi.nlm.nih.gov]
- 11. The Inflammatory Reaction to Silicone Implants: Polyurethane Foam Versus Nanotextured Surface-An Experimental Study in Rats - PubMed [pubmed.ncbi.nlm.nih.gov]
- 12. The arguments for polyurethane covered breast implants in cosmetic and reconstructive breast surgery | The PMFA Journal [thepmfajournal.com]
- 13. Histological features of periprosthetic mammary capsules: silicone vs. polyurethane - PubMed [pubmed.ncbi.nlm.nih.gov]
- To cite this document: BenchChem. [A Comparative Histological Analysis of Tissue Responses to Polyurethane Implants]. BenchChem, [2025]. [Online PDF]. Available at: [https://www.benchchem.com/product/b1206958#histological-analysis-of-tissue-response-to-polyurethane-implants]

Disclaimer & Data Validity:

The information provided in this document is for Research Use Only (RUO) and is strictly not intended for diagnostic or therapeutic procedures. While BenchChem strives to provide accurate protocols, we make no warranties, express or implied, regarding the fitness of this product for every specific experimental setup.

Technical Support: The protocols provided are for reference purposes. Unsure if this reagent suits your experiment? [[Contact our Ph.D. Support Team for a compatibility check](#)]

Need Industrial/Bulk Grade? [Request Custom Synthesis Quote](#)

BenchChem

Our mission is to be the trusted global source of essential and advanced chemicals, empowering scientists and researchers to drive progress in science and industry.

Contact

Address: 3281 E Guasti Rd
Ontario, CA 91761, United States
Phone: (601) 213-4426
Email: info@benchchem.com