

# A Comparative Guide to Lidofenin and Its Alternatives in Hepatobiliary Diagnostics

**Author:** BenchChem Technical Support Team. **Date:** December 2025

## Compound of Interest

Compound Name: *Lidofenin*

Cat. No.: *B1675315*

[Get Quote](#)

For researchers, scientists, and drug development professionals navigating the landscape of diagnostic imaging, an objective comparison of methodologies is crucial for informed decision-making. This guide provides a detailed analysis of **Lidofenin**'s performance in hepatobiliary imaging, contrasting it with contemporary alternatives. While **Lidofenin**, a technetium-99m (Tc-99m) labeled iminodiacetic acid (IDA) derivative, was a foundational agent in cholescintigraphy, it has been largely succeeded by agents with superior pharmacokinetic profiles.

## Overview of Hepatobiliary Iminodiacetic Acid (HIDA) Scans

Cholescintigraphy, commonly known as a HIDA scan, is a nuclear medicine procedure to evaluate the function of the gallbladder and biliary system. The underlying principle involves the intravenous injection of a Tc-99m labeled IDA analog. These radiopharmaceuticals are bound to albumin in the bloodstream, taken up by hepatocytes, and excreted into the biliary system, mimicking the physiological pathway of bilirubin. This allows for the dynamic assessment of hepatocyte function, biliary drainage, and gallbladder contractility. Historically, Tc-99m dimethyl iminodiacetic acid (**Lidofenin**) was a widely used tracer, but it is no longer commercially available due to its limitations, particularly in patients with elevated bilirubin levels.[1][2] The term "HIDA scan" is now often used generically to refer to cholescintigraphy with newer agents like Tc-99m disofenin and Tc-99m mebrofenin.[2]

## Performance Comparison of Lidofenin and Alternative Diagnostic Methods

The primary application of these diagnostic tools is in the evaluation of acute cholecystitis, a condition most commonly caused by a blockage of the cystic duct.[3][4] The main alternative and often first-line imaging modality is abdominal ultrasound.

### Quantitative Data Summary

The following tables summarize the diagnostic performance of HIDA scans (representing the class of agents including and succeeding **Lidofenin**) compared to abdominal ultrasound for acute cholecystitis. It is important to note that specific performance data for **Lidofenin** is limited as it has been replaced by superior agents. The data for HIDA scans largely reflects the performance of these newer agents.

Table 1: Diagnostic Performance for Acute Cholecystitis

| Diagnostic Method          | Sensitivity | Specificity | Positive Predictive Value (PPV) | Negative Predictive Value (NPV) |
|----------------------------|-------------|-------------|---------------------------------|---------------------------------|
| HIDA Scan                  | 86% - 98%   | 71% - 90%   | 56.2%                           | 95.0%                           |
| Abdominal Ultrasound (AUS) | 26% - 81%   | 58% - 83%   | 38.4%                           | 80.0%                           |
| Combined AUS/HIDA          | 90% - 97.7% | -           | -                               | -                               |

Table 2: Comparison of Different Tc-99m Labeled Iminodiacetic Acid Derivatives

| Radiopharmaceutical       | Key Characteristics   |
|---------------------------|---|
| Tc-99m Lidofenin (HIDA)   | First-generation agent. Suboptimal image quality in patients with serum bilirubin levels above 5.0 mg/dL. No longer commercially available.               |
| Tc-99m Disofenin (DISIDA) | Superior uptake and rapid clearance compared to Lidofenin. Can produce diagnostic images with bilirubin levels up to 20-30 mg/dL.                         |
| Tc-99m Mebrofenin (BrIDA) | Highest hepatic extraction and fastest blood clearance among IDA analogs. Preferred agent in patients with poor liver function and high bilirubin levels. |

## Experimental Protocols

### Cholescintigraphy (HIDA Scan)

A standardized protocol is essential for accurate and reproducible results in cholescintigraphy.

- Patient Preparation:** The patient is required to fast for a minimum of 4 hours prior to the examination to ensure the gallbladder is not contracted. Fasting for more than 24 hours should be avoided as it can lead to a full gallbladder that may not fill with the tracer, resulting in a false-positive study. Opiates should be withheld for at least 6 hours before the scan as they can cause functional obstruction at the sphincter of Oddi.
- Radiopharmaceutical Administration:** A dose of 3-5 mCi (111-185 MBq) of a Tc-99m labeled IDA derivative (e.g., Tc-99m mebrofenin or Tc-99m disofenin) is administered intravenously.
- Imaging:** Dynamic imaging is performed with the patient in the supine position using a large field-of-view gamma camera. Images are typically acquired for 60 minutes. If the gallbladder is not visualized within this timeframe, delayed imaging at 3-4 hours or the administration of a low dose of morphine can be employed to differentiate between acute cholecystitis and other conditions.

- **Pharmacologic Intervention (Optional):** To assess gallbladder ejection fraction, an infusion of cholecystikinin (CCK) or sincalide can be administered after the gallbladder is visualized. This stimulates gallbladder contraction, and the ejection fraction is calculated from the change in radioactivity within the gallbladder over time.

## Abdominal Ultrasound

Abdominal ultrasound is typically the initial imaging modality for suspected gallbladder disease.

- **Patient Preparation:** Patients are usually asked to fast for 6-8 hours before the ultrasound. This reduces bowel gas and ensures the gallbladder is distended.
- **Imaging Technique:** A high-frequency transducer (typically 3.5-5 MHz) is used to visualize the gallbladder and biliary tree. The sonographer assesses for the presence of gallstones, gallbladder wall thickening, pericholecystic fluid, and a sonographic Murphy's sign (focal tenderness over the gallbladder upon transducer pressure).

## Mandatory Visualizations

### Hepatobiliary Agent Transport Pathway

The following diagram illustrates the physiological pathway of Tc-99m labeled iminodiacetic acid derivatives from injection to excretion.

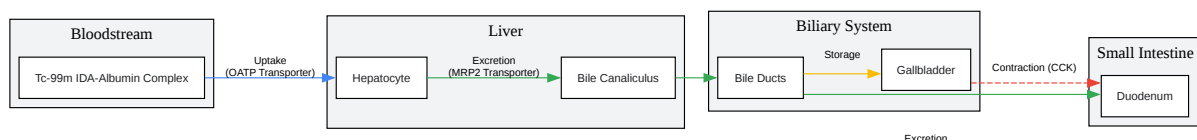

[Click to download full resolution via product page](#)

Pathway of Tc-99m IDA radiopharmaceuticals.

## Diagnostic Workflow for Suspected Acute Cholecystitis

This diagram outlines the typical decision-making process in diagnosing acute cholecystitis.



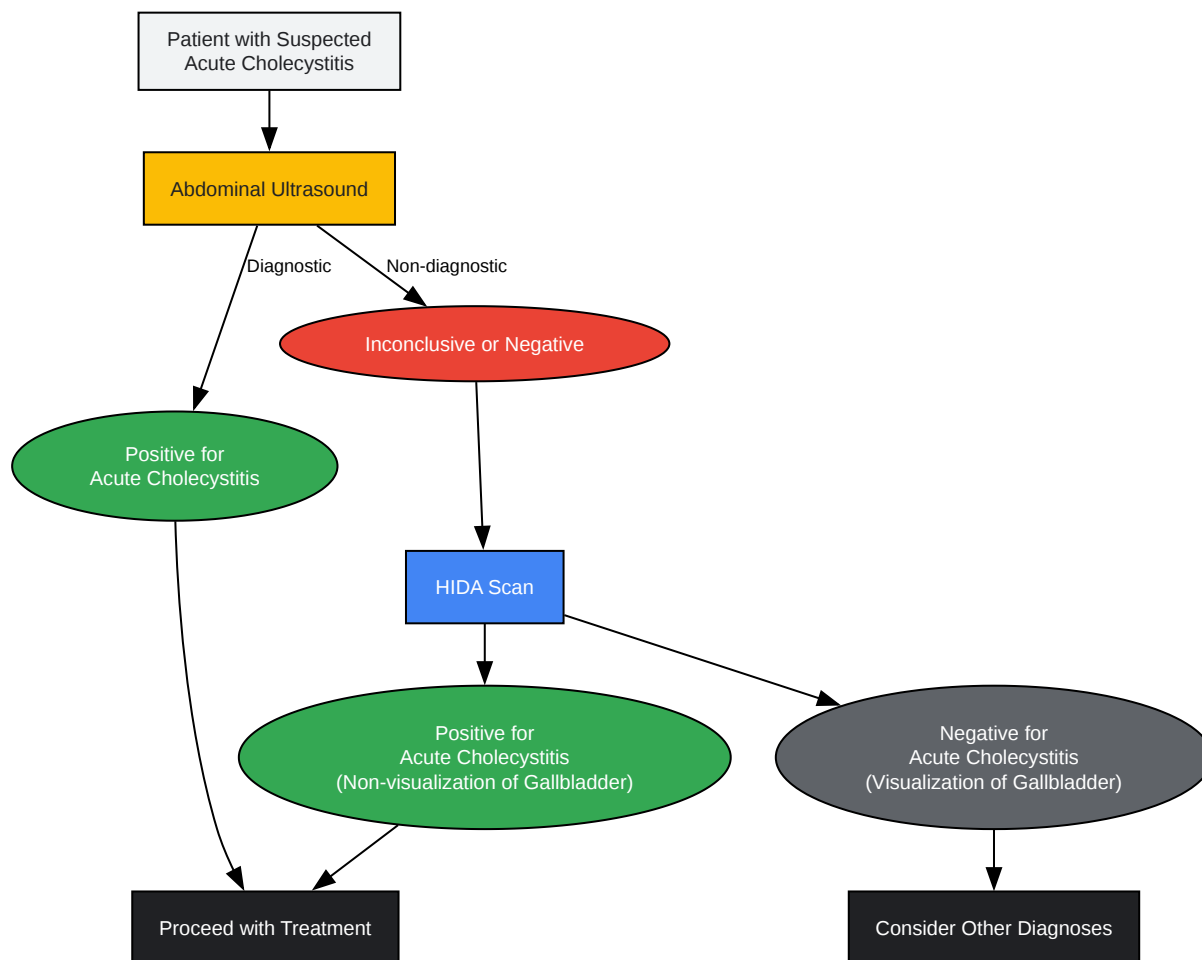

[Click to download full resolution via product page](#)

Diagnostic algorithm for acute cholecystitis.

In conclusion, while **Lidofenin** was a pivotal development in functional hepatobiliary imaging, it has been surpassed by newer IDA derivatives like disofenin and mebrofenin, which offer significantly improved performance, especially in challenging patient populations with hyperbilirubinemia. Cholescintigraphy, in its modern form, remains a highly sensitive tool for the diagnosis of acute cholecystitis, often used when ultrasound findings are inconclusive.

**Need Custom Synthesis?**

BenchChem offers custom synthesis for rare earth carbides and specific isotopic labeling.

Email: [info@benchchem.com](mailto:info@benchchem.com) or [Request Quote Online](#).

## References

- 1. tech.snmjournals.org [tech.snmjournals.org]
- 2. Hepatic, Biliary, and Splenic Scintigraphy | Radiology Key [radiologykey.com]
- 3. Acute Cholecystitis - StatPearls - NCBI Bookshelf [ncbi.nlm.nih.gov]
- 4. zerotofinals.com [zerotofinals.com]
- To cite this document: BenchChem. [A Comparative Guide to Lidofenin and Its Alternatives in Hepatobiliary Diagnostics]. BenchChem, [2025]. [Online PDF]. Available at: [https://www.benchchem.com/product/b1675315#benchmarking-lidofenin-performance-against-alternative-diagnostic-methods]

---

**Disclaimer & Data Validity:**

The information provided in this document is for Research Use Only (RUO) and is strictly not intended for diagnostic or therapeutic procedures. While BenchChem strives to provide accurate protocols, we make no warranties, express or implied, regarding the fitness of this product for every specific experimental setup.

**Technical Support:** The protocols provided are for reference purposes. Unsure if this reagent suits your experiment? [[Contact our Ph.D. Support Team for a compatibility check](#)]

**Need Industrial/Bulk Grade?** [Request Custom Synthesis Quote](#)

# BenchChem

Our mission is to be the trusted global source of essential and advanced chemicals, empowering scientists and researchers to drive progress in science and industry.

## Contact

Address: 3281 E Guasti Rd

Ontario, CA 91761, United States

Phone: (601) 213-4426

Email: [info@benchchem.com](mailto:info@benchchem.com)