

# A Comparative Guide to Histopathological Analysis Following Thiamylal Euthanasia

**Author:** BenchChem Technical Support Team. **Date:** December 2025

## Compound of Interest

Compound Name: *Thiamylal*

Cat. No.: *B1683129*

[Get Quote](#)

For researchers, scientists, and drug development professionals, the choice of euthanasia agent is a critical step that can significantly impact experimental outcomes. An ideal agent should not only ensure a humane death but also minimize artifacts in tissues intended for histopathological analysis. This guide provides a comparative analysis of **Thiamylal** and other common euthanasia methods, focusing on their histopathological implications.

## Comparison of Histopathological Findings

The selection of a euthanasia agent can introduce microscopic artifacts that may be misinterpreted as experimental findings. The following table summarizes the observed histopathological changes associated with **Thiamylal** and alternative euthanasia agents. It is important to note that direct comparative histopathological studies for **Thiamylal** are limited. The data presented for **Thiamylal** are largely inferred from biochemical markers and comparison with other barbiturates like pentobarbital, while the findings for other agents are from direct histological examinations.

Euthanasia Agent	Primary Histopathological Findings	Organs Affected	Species Studied	Reference
Thiamylal Sodium	Potential for renal and liver damage, as indicated by increased AST and ALT levels and decreased chloride and calcium. Ischemic conditions may occur in various organs.[1]	Liver, Kidneys	Mice	[1]
Anesthetic Overdose (e.g., Ketamine/Xylazine)	Congestion, diffuse hemorrhage, perivascular edema, and pulmonary edema. These changes are generally more pronounced than with physical methods.[2]	Lungs, Liver, Kidneys, Heart, Brain	Rats	[2]

Carbon Dioxide (CO <sub>2</sub> ) Inhalation	Severe pathologic alterations in the lungs.[3] Congestion in multiple organs and hepatic degeneration.[3]	Lungs, Liver, Kidneys, Brain, Adrenal Gland	Rats	[3]
Isoflurane Overexposure	Minimal to mild histopathological alterations compared to other methods.	Lungs, Liver, Kidneys, Brain, Adrenal Gland	Rats	[3]
Decapitation	Lowest incidence of lesions in most organs, but can cause significant pulmonary hemorrhage due to the traumatic nature of the procedure.[3]	Lungs	Rats	[3]
Pentobarbital Sodium	Emphysema and congestion in the lungs.[4] Circulatory changes in the kidney cortex.[4]	Lungs, Spleen, Kidneys	Mice, Rats, Guinea Pigs, Rabbits	[4]

## Experimental Protocols

Accurate and reproducible histopathological analysis relies on standardized procedures. Below are detailed methodologies for tissue processing and analysis following euthanasia.

## Euthanasia Protocol: Thiamylal Sodium (Intraperitoneal Injection)

- Preparation: **Thiamylal** sodium is reconstituted in sterile water to a desired concentration (e.g., 25 mg/mL).
- Dosage: A dose of 200 mg/kg or higher is administered intraperitoneally to mice.<sup>[1]</sup> For rats, 150 mg/kg has been shown to be effective.<sup>[5]</sup>
- Confirmation of Death: Death is confirmed by the absence of a heartbeat and respiration.

## Alternative Euthanasia Protocols

- Anesthetic Overdose (Ketamine/Xylazine): A combination of ketamine (e.g., 90 mg/kg) and xylazine (e.g., 10 mg/kg) is administered intraperitoneally at a lethal dose, typically three times the anesthetic dose.
- CO<sub>2</sub> Inhalation: The animal is placed in a chamber, and CO<sub>2</sub> is introduced at a controlled displacement rate (e.g., 10% to 30% of the chamber volume per minute) to induce narcosis before respiratory arrest.
- Isoflurane Overexposure: The animal is placed in a chamber with a high concentration of isoflurane (e.g., 5%) until cessation of respiration and heartbeat.
- Decapitation: This physical method is performed with a guillotine on sedated or anesthetized animals to minimize distress.

## Histopathological Processing and Staining

- Tissue Collection: Immediately following confirmation of death, the organs of interest (e.g., liver, kidneys, lungs, heart, brain) are carefully dissected.
- Fixation: Tissues are immersed in 10% neutral buffered formalin for at least 24 hours to preserve their morphology. The formalin-to-tissue volume ratio should be at least 10:1.
- Dehydration: The fixed tissues are dehydrated through a series of graded ethanol solutions (e.g., 70%, 80%, 95%, and 100%).

- **Clearing:** Tissues are cleared using an agent like xylene to remove the alcohol.
- **Infiltration and Embedding:** Tissues are infiltrated with and embedded in paraffin wax to form a solid block.
- **Sectioning:** The paraffin blocks are sectioned into thin slices (e.g., 4-5  $\mu\text{m}$ ) using a microtome.
- **Staining:** The tissue sections are mounted on glass slides and stained, most commonly with Hematoxylin and Eosin (H&E), to visualize cellular structures.
- **Microscopic Examination:** The stained slides are examined under a light microscope by a qualified pathologist to identify and characterize any histopathological changes.

## Visualizing Cellular Impact: A Potential Signaling Pathway

While direct evidence for **Thiamylal**-induced signaling pathways leading to histopathological changes is not yet established, studies on other barbiturates like pentobarbital suggest a possible mechanism. High doses of barbiturates can lead to respiratory suppression and subsequent ischemia in organs like the liver and kidneys. This hypoxia can trigger a cascade of cellular events leading to apoptosis. The following diagram illustrates a potential signaling pathway involved in this process.

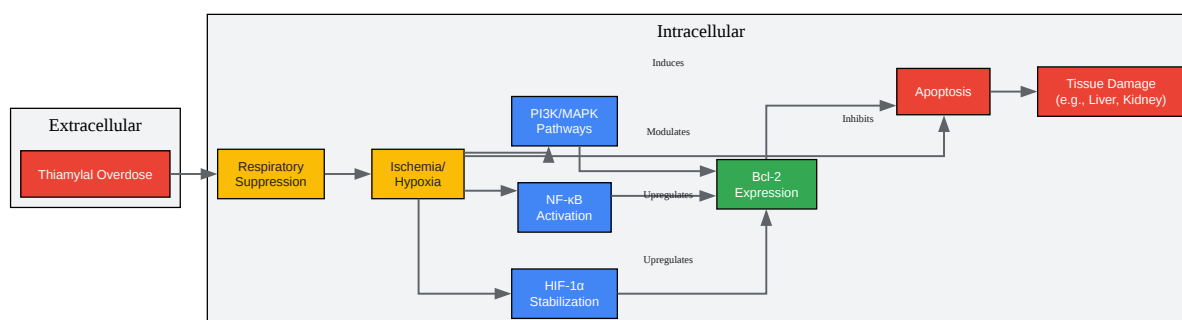

[Click to download full resolution via product page](#)

Caption: Potential signaling pathway of barbiturate-induced tissue damage.

## Experimental Workflow for Comparative Histopathological Analysis

To rigorously compare the histopathological effects of different euthanasia agents, a well-controlled experimental workflow is essential. The following diagram outlines the key steps in such a study.



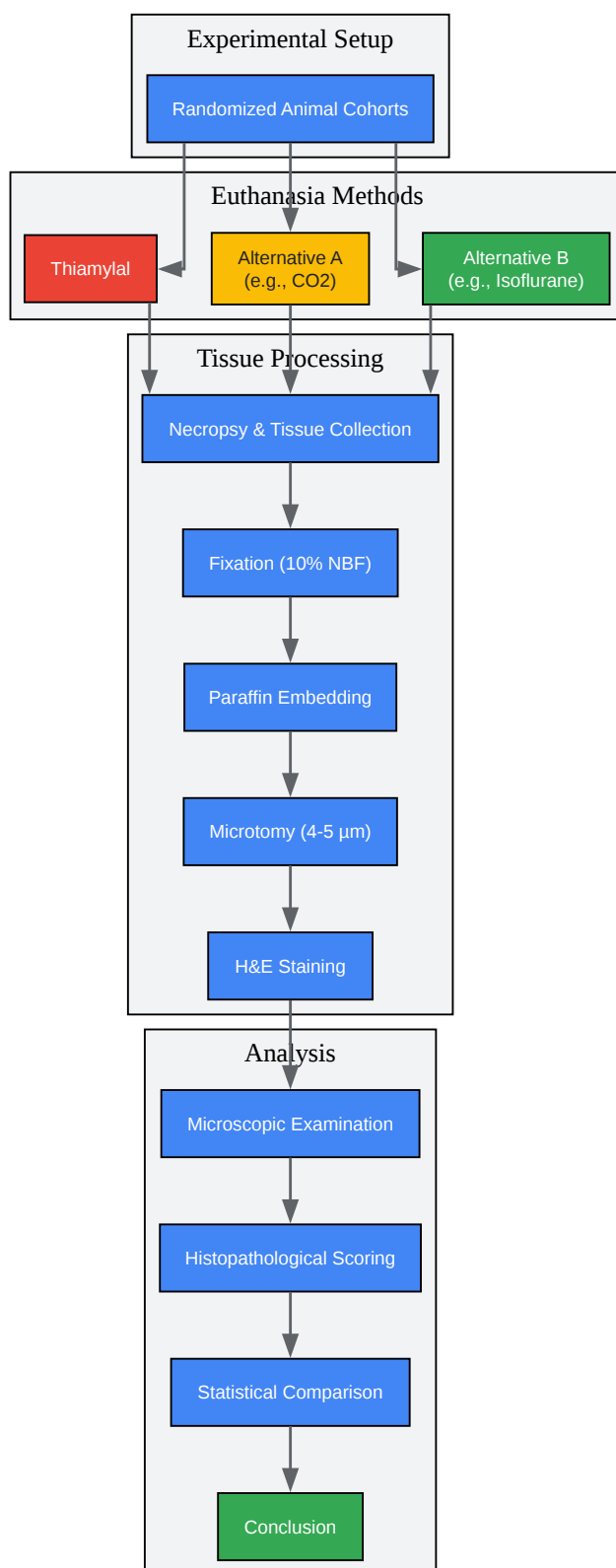

[Click to download full resolution via product page](#)

**Need Custom Synthesis?**

BenchChem offers custom synthesis for rare earth carbides and specific isotopic labeling.

Email: [info@benchchem.com](mailto:info@benchchem.com) or [Request Quote Online](#).

## References

- 1. Assessment of thiamylal sodium as a euthanasia drug in mice - PMC [pmc.ncbi.nlm.nih.gov]
- 2. veterinarymedicinejournal.usamv.ro [veterinarymedicinejournal.usamv.ro]
- 3. Histological Alterations in the Internal Organs of Wistar Han Rats (Rattus norvegicus) Euthanized by Five Different Methods - PubMed [pubmed.ncbi.nlm.nih.gov]
- 4. ccac.ca [ccac.ca]
- 5. Euthanasia efficacy and plasma biochemical implications of intraperitoneal thiamylal sodium in three rat strains - PubMed [pubmed.ncbi.nlm.nih.gov]
- To cite this document: BenchChem. [A Comparative Guide to Histopathological Analysis Following Thiamylal Euthanasia]. BenchChem, [2025]. [Online PDF]. Available at: [https://www.benchchem.com/product/b1683129#histopathological-analysis-after-thiamylal-euthanasia]

---

**Disclaimer & Data Validity:**

The information provided in this document is for Research Use Only (RUO) and is strictly not intended for diagnostic or therapeutic procedures. While BenchChem strives to provide accurate protocols, we make no warranties, express or implied, regarding the fitness of this product for every specific experimental setup.

**Technical Support:** The protocols provided are for reference purposes. Unsure if this reagent suits your experiment? [[Contact our Ph.D. Support Team for a compatibility check](#)]

**Need Industrial/Bulk Grade?** [Request Custom Synthesis Quote](#)



# BenchChem

Our mission is to be the trusted global source of essential and advanced chemicals, empowering scientists and researchers to drive progress in science and industry.

## Contact

Address: 3281 E Guasti Rd

Ontario, CA 91761, United States

Phone: (601) 213-4426

Email: [info@benchchem.com](mailto:info@benchchem.com)