

# A Comparative Guide: EHIDA vs. MRCP for Bile Duct Obstruction

**Author:** BenchChem Technical Support Team. **Date:** December 2025

## Compound of Interest

Compound Name: *Ehida*

Cat. No.: *B1195364*

[Get Quote](#)

For researchers, scientists, and drug development professionals investigating biliary tract disorders, selecting the optimal imaging modality is paramount for accurate diagnosis and effective therapeutic development. This guide provides an objective comparison of two key diagnostic techniques for bile duct obstruction: the functional imaging modality, Hepatobiliary Iminodiacetic Acid (HIDA) scan, also known as **EHIDA** or cholescintigraphy, and the anatomical imaging modality, Magnetic Resonance Cholangiopancreatography (MRCP).

## Principle of Modalities

**EHIDA** (HIDA Scan) is a nuclear medicine imaging technique that provides functional information about the hepatobiliary system. It utilizes a radioactive tracer, which is injected intravenously, taken up by hepatocytes, and excreted into the biliary system. A gamma camera tracks the flow of this tracer from the liver, through the bile ducts, into the gallbladder, and on to the small intestine. Obstructions in the bile ducts can be identified by observing delays or blockages in the tracer's path.<sup>[1][2][3]</sup>

MRCP is a non-invasive imaging technique that uses magnetic resonance imaging (MRI) to visualize the biliary and pancreatic ducts.<sup>[4][5]</sup> It relies on heavily T2-weighted sequences that highlight static or slow-moving fluids, such as bile, providing detailed anatomical images of the ductal system.<sup>[6]</sup> This allows for the direct visualization of obstructions, such as gallstones or strictures.

## Diagnostic Performance for Bile Duct Obstruction

The choice between **EHIDA** and MRCP often depends on the specific clinical question and the suspected underlying cause of the obstruction. While **EHIDA** excels in assessing the functional aspects of the biliary system, particularly in cases of acute cholecystitis, MRCP offers superior anatomical detail for identifying the cause and location of an obstruction.<sup>[7]</sup>

## Quantitative Data Summary

The following tables summarize the diagnostic performance of **EHIDA** and MRCP in detecting bile duct obstruction, primarily focusing on choledocholithiasis (gallstones in the common bile duct), a common cause of obstruction. The data is compiled from various studies and meta-analyses.

Table 1: Diagnostic Accuracy of **EHIDA** for Bile Duct Obstruction

Study/Analysis	Patient Population	Reference Standard	Sensitivity	Specificity	Diagnostic Accuracy
Johnson H Jr, Cooper B (1995)[8]	122 consecutive patients undergoing HIDA scans	Surgical confirmation	94% (for cholecystitis)	36% (for cholecystitis)	Not Reported

Note: This study highlights high sensitivity for cholecystitis, a condition often causing functional bile duct obstruction, but low specificity. The study also noted that only 20% of suspected common bile duct obstructions on HIDA could be surgically confirmed.[8]

Table 2: Diagnostic Accuracy of MRCP for Bile Duct Obstruction (Choledocholithiasis)

Study/Analysis	Patient Population	Reference Standard	Sensitivity	Specificity	Diagnostic Accuracy
Guibaud et al. (1995)[4]	126 patients with suspected bile duct obstruction	ERCP	81%	98%	Not Reported
Varghese et al.[9][10]	191 patients referred for diagnostic ERCP	Direct Cholangiography (ERCP, IOC, PTC)	91%	98%	97%
Guarise et al. [11]	170 consecutive patients undergoing MRCP then ERCP	ERCP	90%	88%	89%
Meta-analysis (PubMed)[12]	12 studies	Not specified	85%	90%	Not Reported
Study on 111 patients[5]	Patients evaluated for cholestasis/R UQ pain	ERCP	77.4%	100%	80.5%
Prospective study on 120 patients[13]	Patients with clinical suspicion of biliary obstruction	ERCP/Surgery/Histopathology	94.1%	91.9%	94.8%
Study on 50 cases[14]	Clinically diagnosed obstructive jaundice	Surgical findings/ERCP	96.65%	Not Reported	94.50%

# Experimental Protocols

## EHIDA (HIDA Scan) Protocol

The following is a generalized protocol for an **EHIDA** scan for suspected bile duct obstruction.

- Patient Preparation:
  - Fasting for a minimum of 2-4 hours prior to the scan is required to ensure gallbladder filling.[\[2\]](#)
  - Patients should inform the physician of any medications they are taking, as some, like morphine, can interfere with the results.
  - Pregnant or breastfeeding individuals should notify the medical staff.
- Radiotracer Administration:
  - A small amount of a radioactive tracer, typically a Technetium-99m (99mTc) labeled iminodiacetic acid derivative (e.g., mebrofenin), is injected intravenously.[\[15\]](#)
- Imaging Acquisition:
  - The patient lies supine on an imaging table.
  - A gamma camera is positioned over the abdomen to acquire a series of images.[\[1\]](#)
  - Dynamic imaging is performed for approximately 1 hour to visualize the tracer's uptake by the liver and its passage through the bile ducts and into the small intestine.
  - Delayed imaging at 2 to 4 hours, or even 24 hours, may be necessary if the gallbladder or small intestine is not visualized initially.[\[15\]](#)
- Pharmacological Intervention (Optional):
  - Morphine: If the gallbladder is not visualized within 60 minutes, a small dose of morphine may be administered intravenously. Morphine constricts the sphincter of Oddi, increasing pressure within the common bile duct and facilitating the filling of the gallbladder if the cystic duct is patent.[\[2\]](#)

- Cholecystikinin (CCK): To assess gallbladder function (ejection fraction), CCK can be administered to stimulate gallbladder contraction. This is more relevant for diagnosing acalculous cholecystitis rather than a complete obstruction.

## MRCP Protocol

The following is a generalized protocol for an MRCP study for suspected bile duct obstruction.

- Patient Preparation:
  - Patients are required to fast for at least 4 hours prior to the examination to reduce gastroduodenal secretions and promote gallbladder distension.[\[6\]](#)
- Patient Positioning and Coil Selection:
  - The patient is positioned supine on the MRI table.
  - A torso phased-array coil is used to improve signal-to-noise ratio and image quality.[\[16\]](#)
- MRI Sequences:
  - The core of the MRCP protocol consists of heavily T2-weighted sequences. Common sequences include:
    - Single-Shot Fast Spin-Echo (SSFSE) or Half-Fourier Acquisition Single-Shot Turbo Spin-Echo (HASTE): These are rapid sequences that can acquire images in a single breath-hold, minimizing motion artifacts.[\[16\]](#)[\[17\]](#)
    - 3D Fast Spin-Echo (FSE) or Turbo Spin-Echo (TSE): These sequences provide high-resolution images of the biliary tree and allow for multiplanar reformations.[\[17\]](#)
  - Axial T2-weighted images of the entire liver and pancreas are also acquired to assess for other pathologies.[\[16\]](#)
  - The imaging planes are typically coronal and oblique, aligned with the common bile duct.[\[16\]](#)[\[17\]](#)
- Image Post-processing:

- Maximum Intensity Projection (MIP) and multiplanar reformations (MPR) are often used to create cholangiographic images from the 3D data sets, providing a comprehensive view of the biliary tree.

## Visualizing the Diagnostic Workflows

The following diagrams illustrate the typical workflows and logical relationships in the diagnosis of bile duct obstruction using **EHIDA** and MRCP.



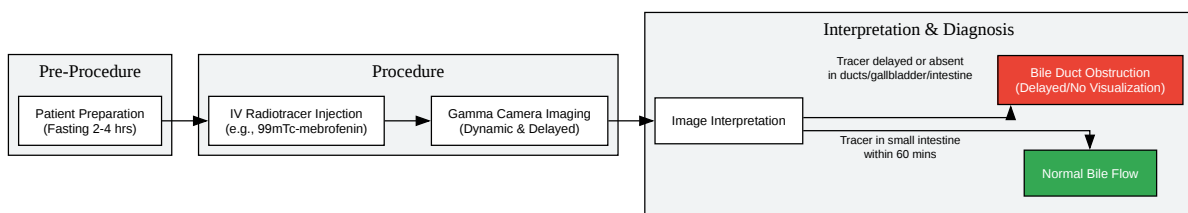

[Click to download full resolution via product page](#)

Caption: A simplified workflow diagram for an **EHIDA** (HIDA) scan.



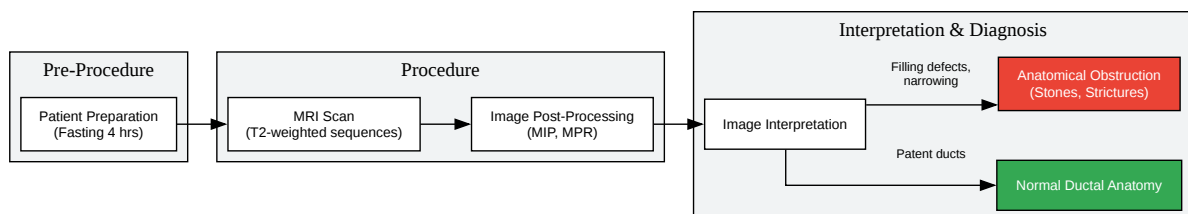

[Click to download full resolution via product page](#)

Caption: A simplified workflow diagram for an MRCP procedure.



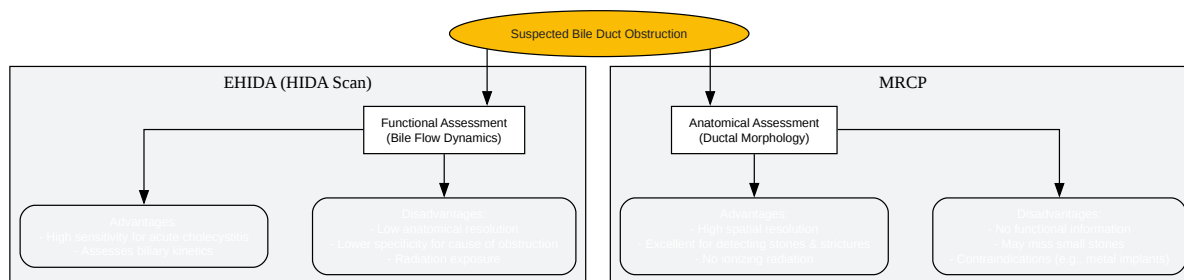

[Click to download full resolution via product page](#)

### Need Custom Synthesis?

BenchChem offers custom synthesis for rare earth carbides and specific isotopic labeling.

Email: [info@benchchem.com](mailto:info@benchchem.com) or [Request Quote Online](#).

## References

- 1. HIDA Scan: Results, Side Effects, (+ Procedure Preparation) [hoag.org]
- 2. HIDA scan - Mayo Clinic [mayoclinic.org]
- 3. my.clevelandclinic.org [my.clevelandclinic.org]
- 4. 2minutemedicine.com [2minutemedicine.com]
- 5. Accuracy of magnetic resonance cholangiography compared to operative endoscopy in detecting biliary stones, a single center experience and review of literature - PMC [pmc.ncbi.nlm.nih.gov]
- 6. Magnetic resonance cholangiopancreatography: the ABC of MRCP - PMC [pmc.ncbi.nlm.nih.gov]
- 7. my.clevelandclinic.org [my.clevelandclinic.org]



- 8. The value of HIDA scans in the initial evaluation of patients for cholecystitis - PubMed [pubmed.ncbi.nlm.nih.gov]
- 9. The diagnostic accuracy of magnetic resonance cholangiopancreatography and ultrasound compared with direct cholangiography in the detection of choledocholithiasis - PubMed [pubmed.ncbi.nlm.nih.gov]
- 10. pure.johnshopkins.edu [pure.johnshopkins.edu]
- 11. Diagnostic accuracy of MRCP in choledocholithiasis - PubMed [pubmed.ncbi.nlm.nih.gov]
- 12. Magnetic resonance cholangiopancreatography versus endoscopic ultrasound for diagnosis of choledocholithiasis: an updated systematic review and meta-analysis - PubMed [pubmed.ncbi.nlm.nih.gov]
- 13. Diagnostic Performance of Ultrasonography Versus Magnetic Resonance Cholangiopancreatography in Biliary Obstruction - PubMed [pubmed.ncbi.nlm.nih.gov]
- 14. Accuracy of Magnetic Resonance Cholangiopancreatography in Case of Biliary Obstruction Comparing Post-operative Findings: A Study of 50 Cases - PubMed [pubmed.ncbi.nlm.nih.gov]
- 15. radiology.wisc.edu [radiology.wisc.edu]
- 16. MRCP Protocol [pre.weill.cornell.edu]
- 17. mrimaster.com [mrimaster.com]
- To cite this document: BenchChem. [A Comparative Guide: EHIDA vs. MRCP for Bile Duct Obstruction]. BenchChem, [2025]. [Online PDF]. Available at: [https://www.benchchem.com/product/b1195364#ehida-compared-to-mrcp-for-bile-duct-obstruction]

---

#### Disclaimer & Data Validity:

The information provided in this document is for Research Use Only (RUO) and is strictly not intended for diagnostic or therapeutic procedures. While BenchChem strives to provide accurate protocols, we make no warranties, express or implied, regarding the fitness of this product for every specific experimental setup.

**Technical Support:** The protocols provided are for reference purposes. Unsure if this reagent suits your experiment? [[Contact our Ph.D. Support Team for a compatibility check](#)]

**Need Industrial/Bulk Grade?** [Request Custom Synthesis Quote](#)

# BenchChem

Our mission is to be the trusted global source of essential and advanced chemicals, empowering scientists and researchers to drive progress in science and industry.

## Contact

Address: 3281 E Guasti Rd

Ontario, CA 91761, United States

Phone: (601) 213-4426

Email: [info@benchchem.com](mailto:info@benchchem.com)